# Soirée Anatomie

Petit Bassin - Atelier Wooclap

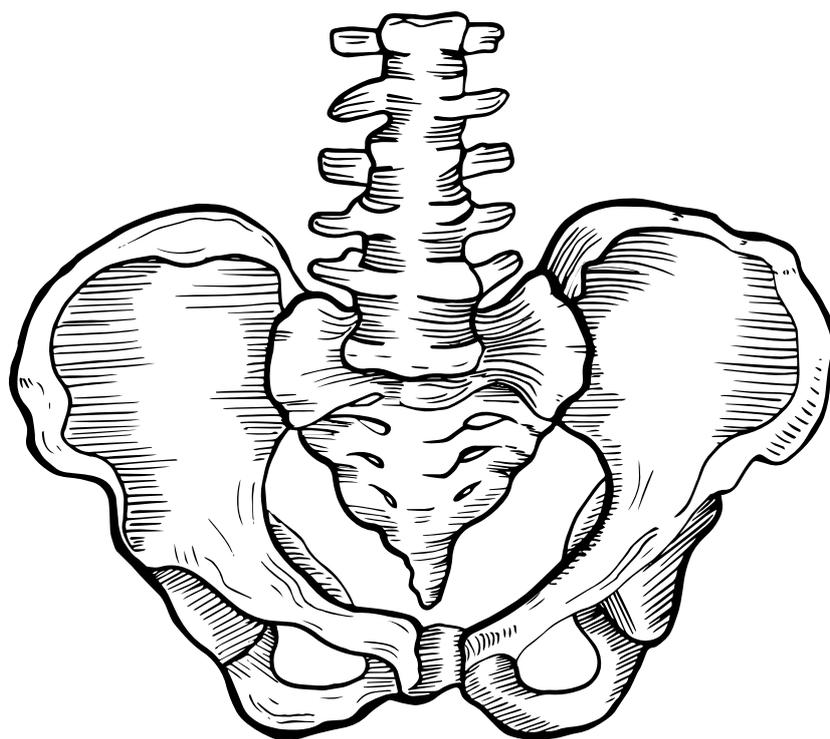

# VUE LATÉRALE DE L'OS COXAL



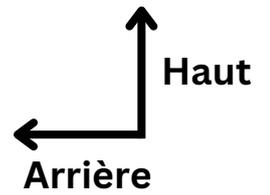

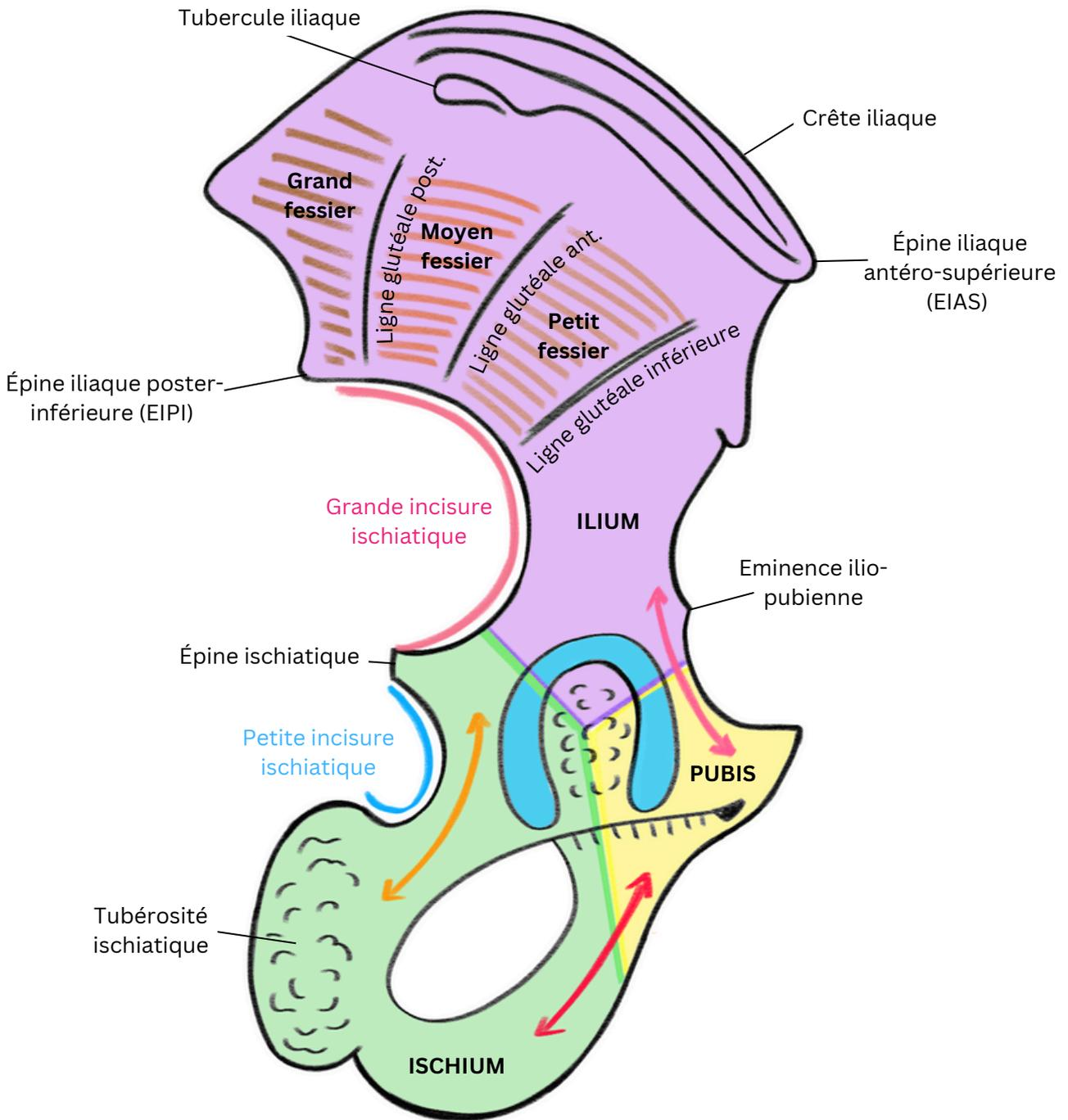

- ↔ Branche ischio-pubienne
- ↔ Branche ilio-pubienne
- ↔ Branche ilio-ischiatique

# VUE FRONTALE DU TESTICULE

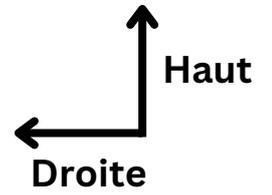

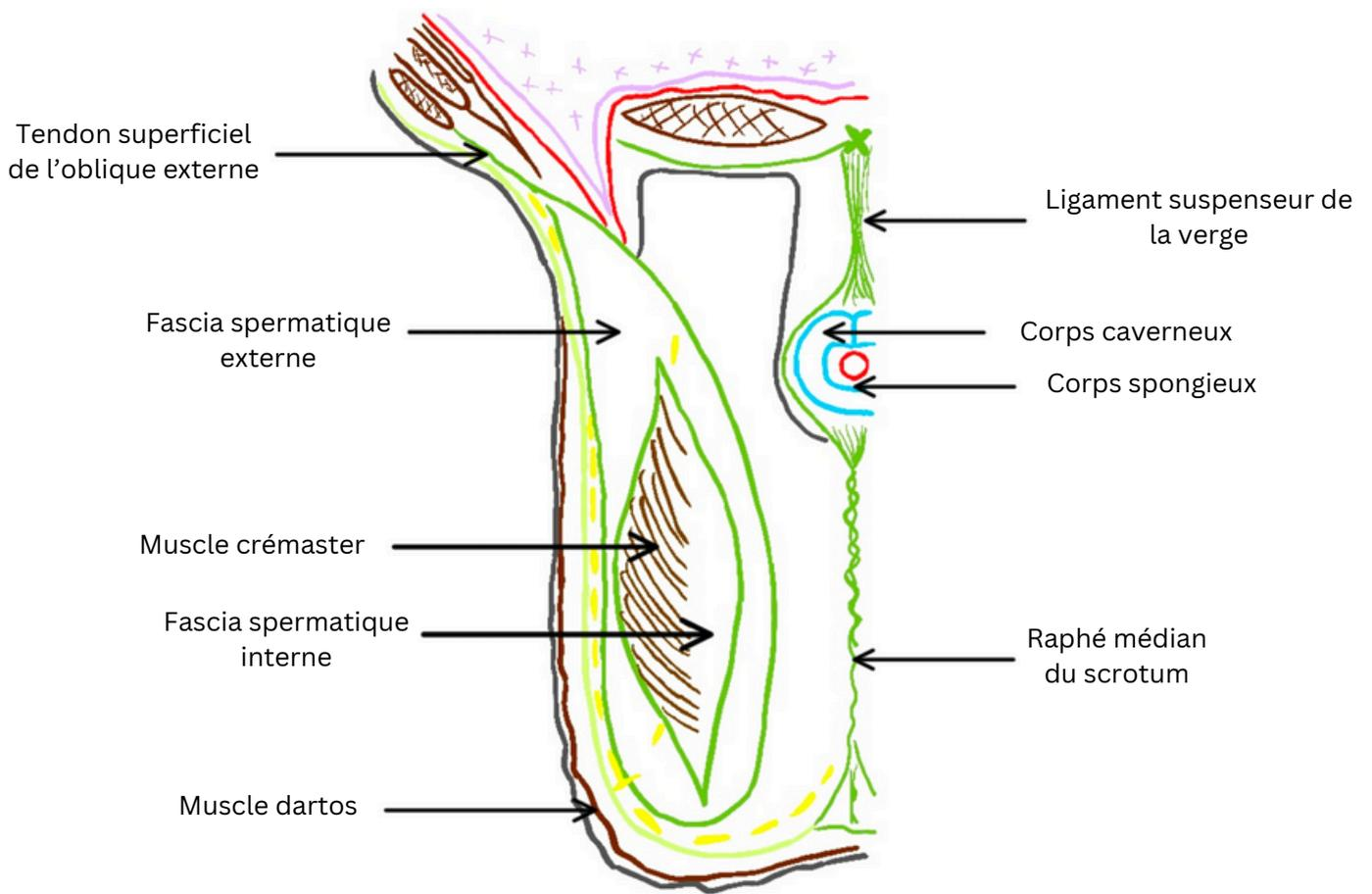

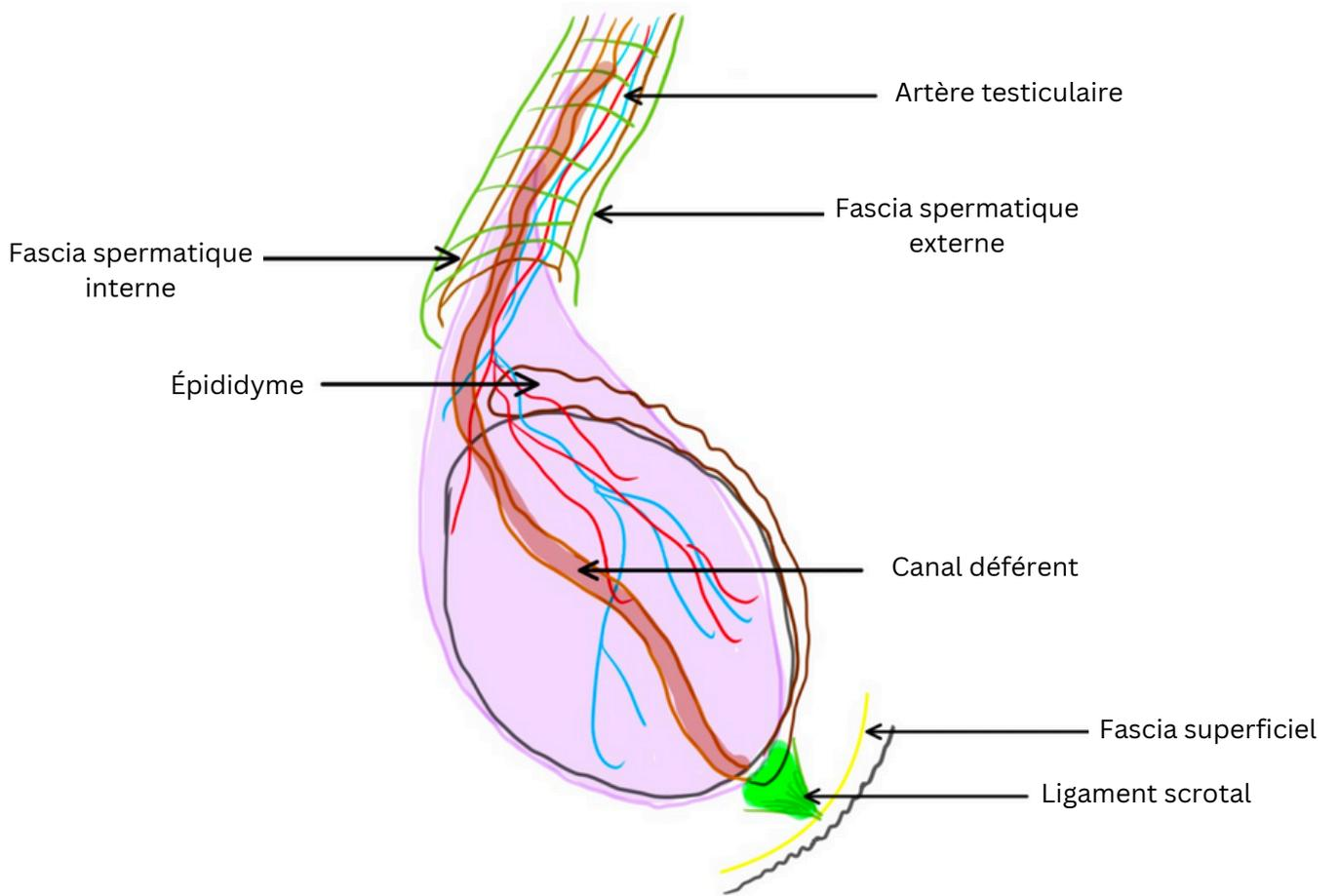

# VUE FRONTALE DE LA VASCULARISATION DE L'UTÉRUS ET DU VAGIN



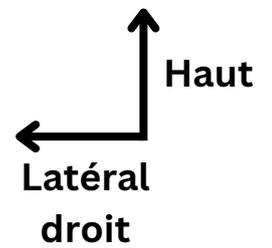

## VUE ANTÉRIEURE



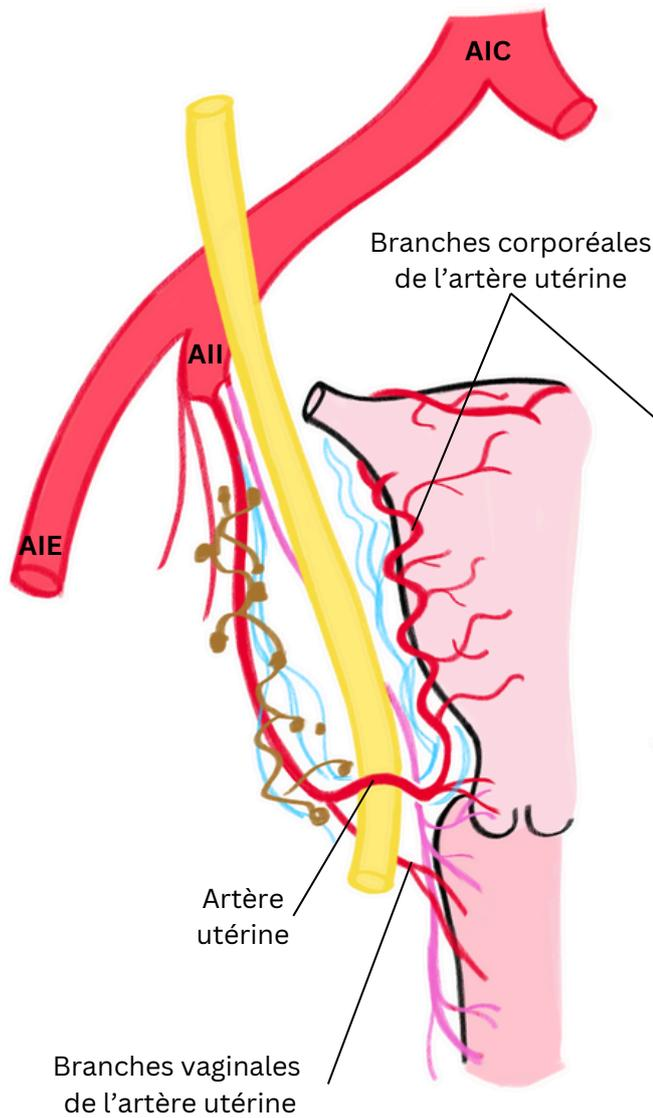

## VUE POSTÉRIEURE

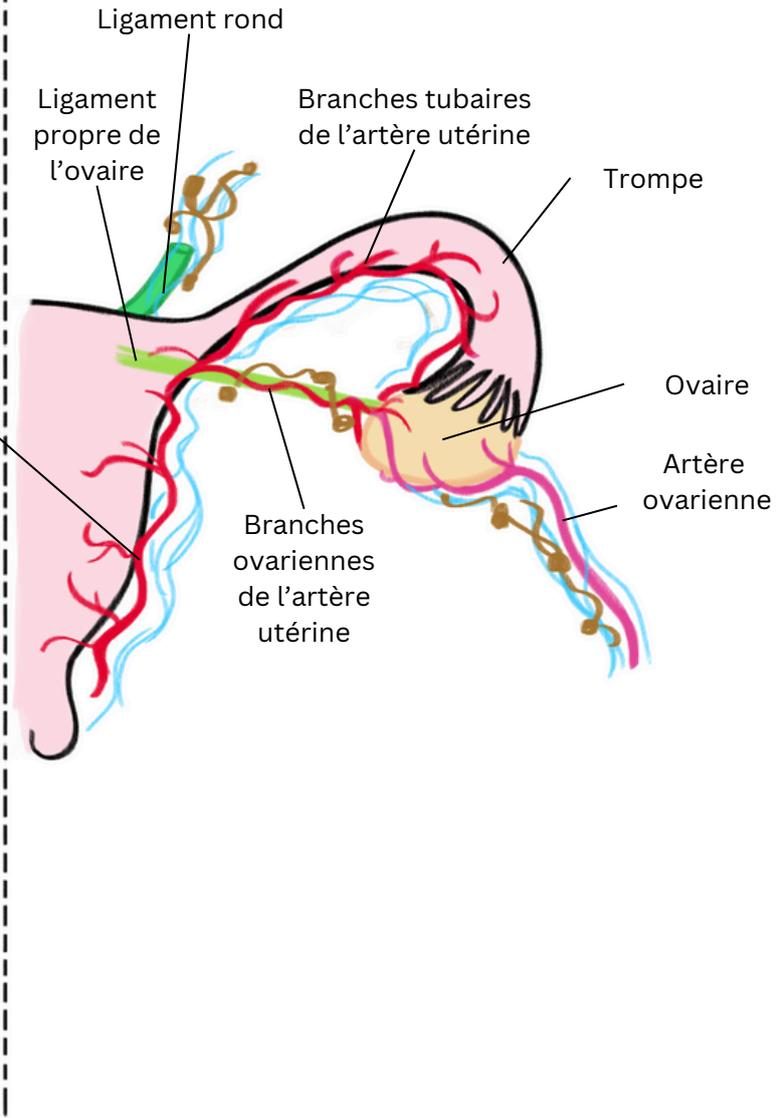

# VUE SUPÉRIEURE DU BASSIN

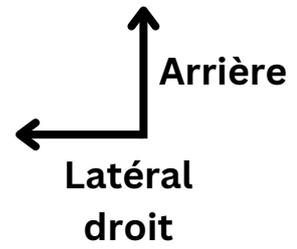

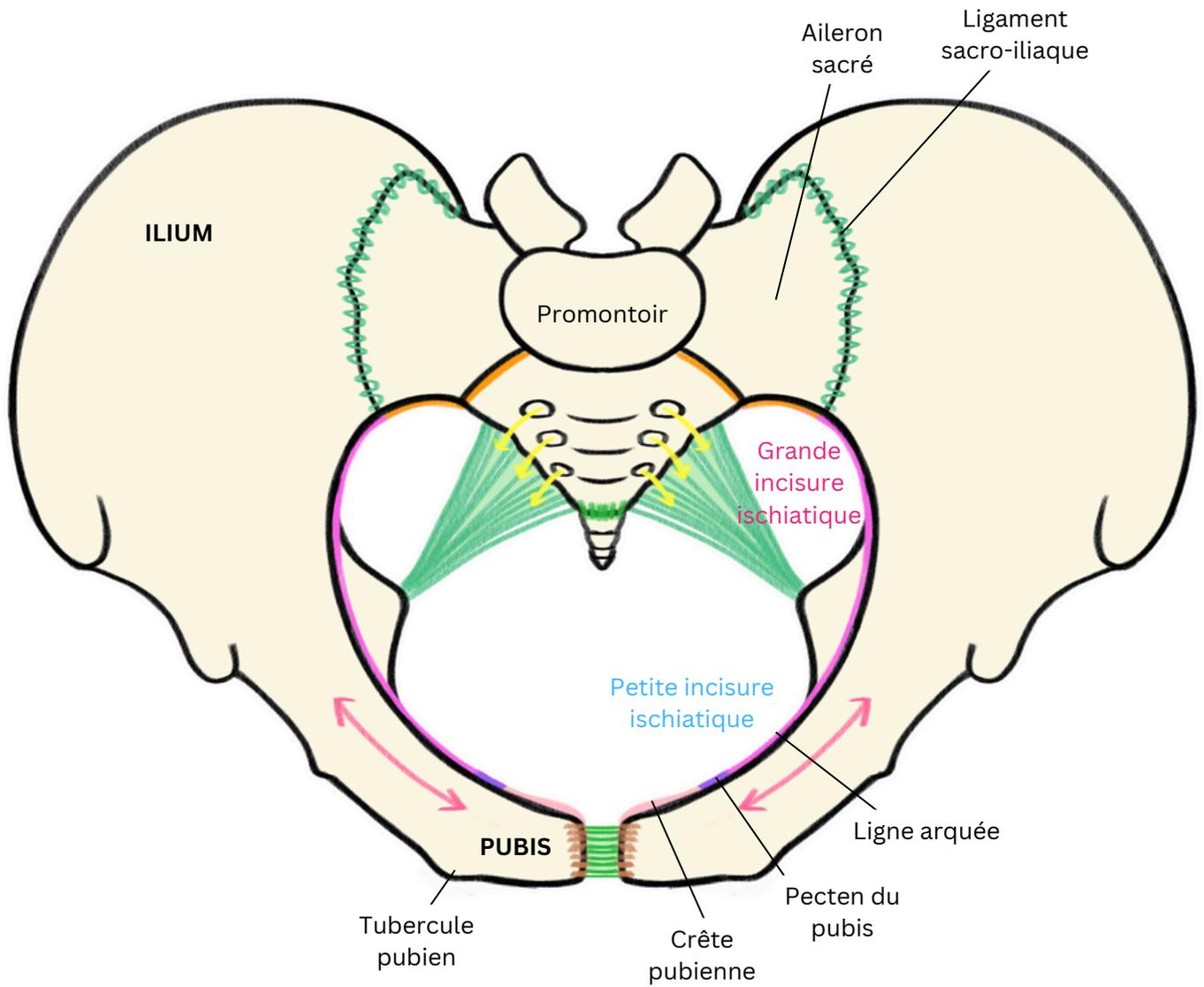

← Branche ilio-pubienne →

# VUE LATÉRALE MÉDIÉE DES MUSCLES DU PETIT BASSIN



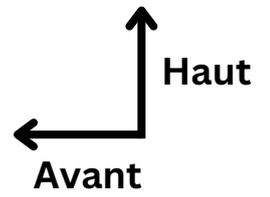

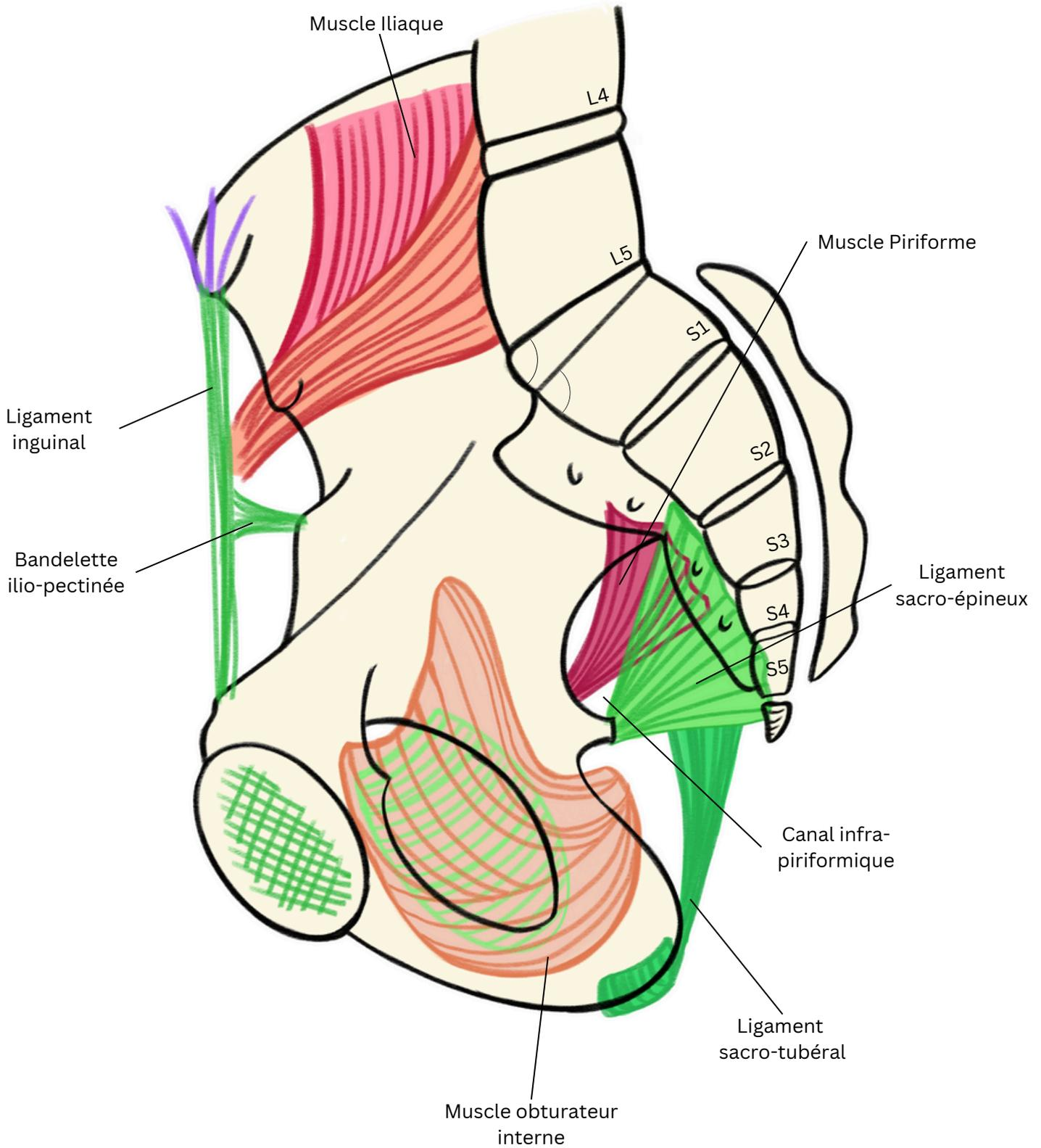

# MORPHOLOGIE INTERNE DE LA GLANDE MAMMAIRE



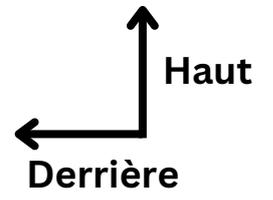

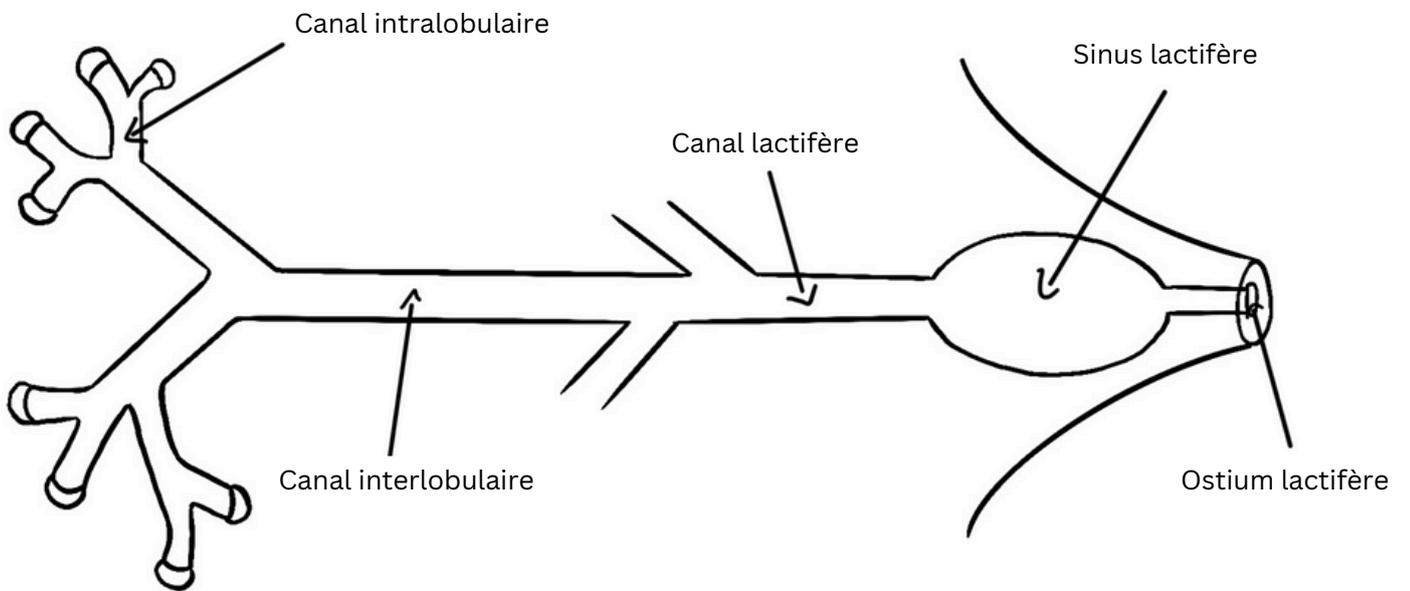

# VUE LATÉRALE MÉDIALE DE L'INNERVATION DU PETIT BASSIN



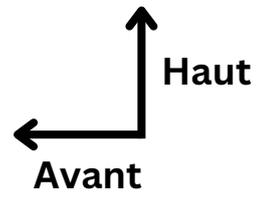

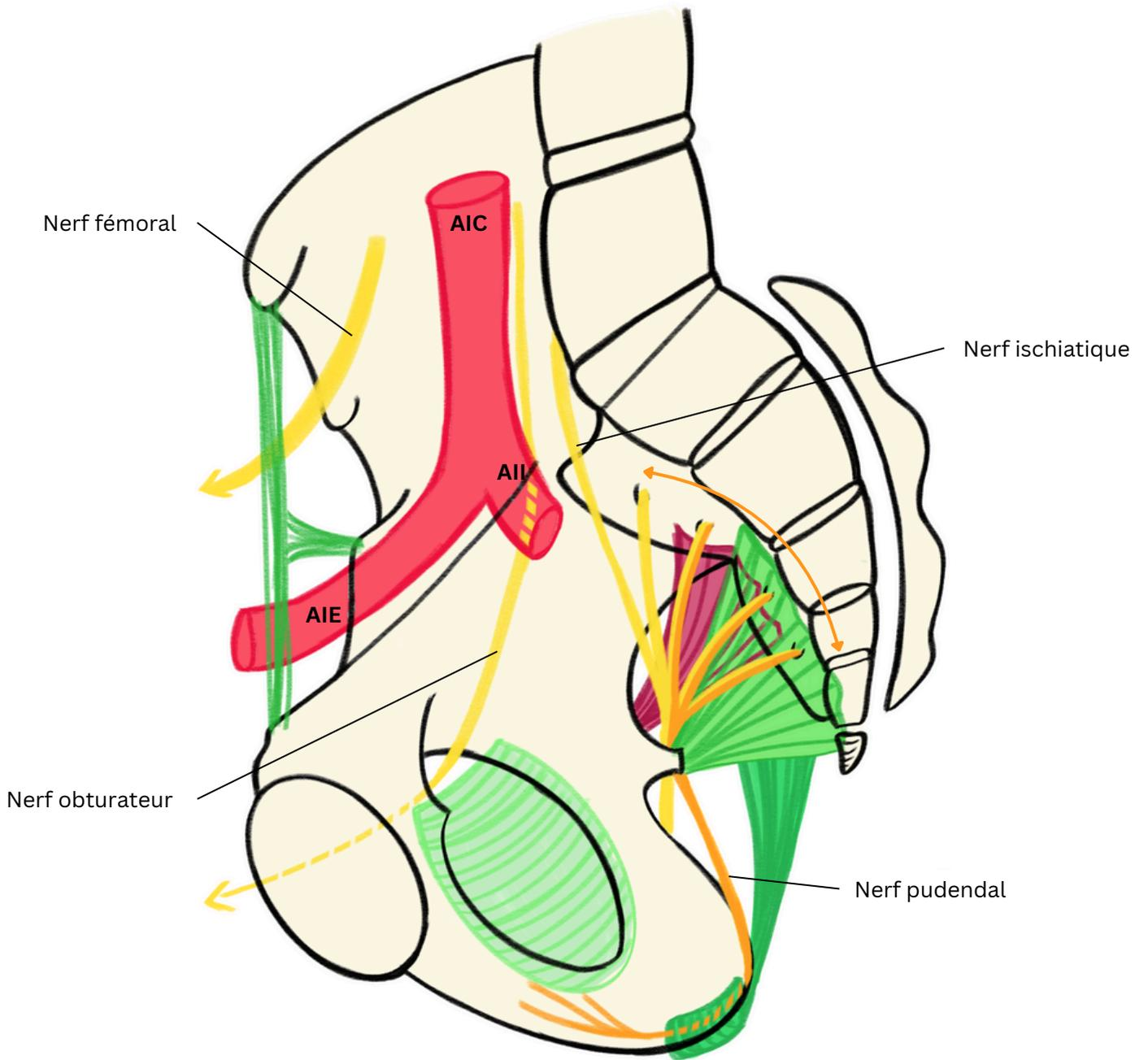

# VUE MÉDIALE DE LA VASCULARISATION DU PETIT BASSIN



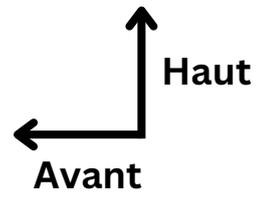

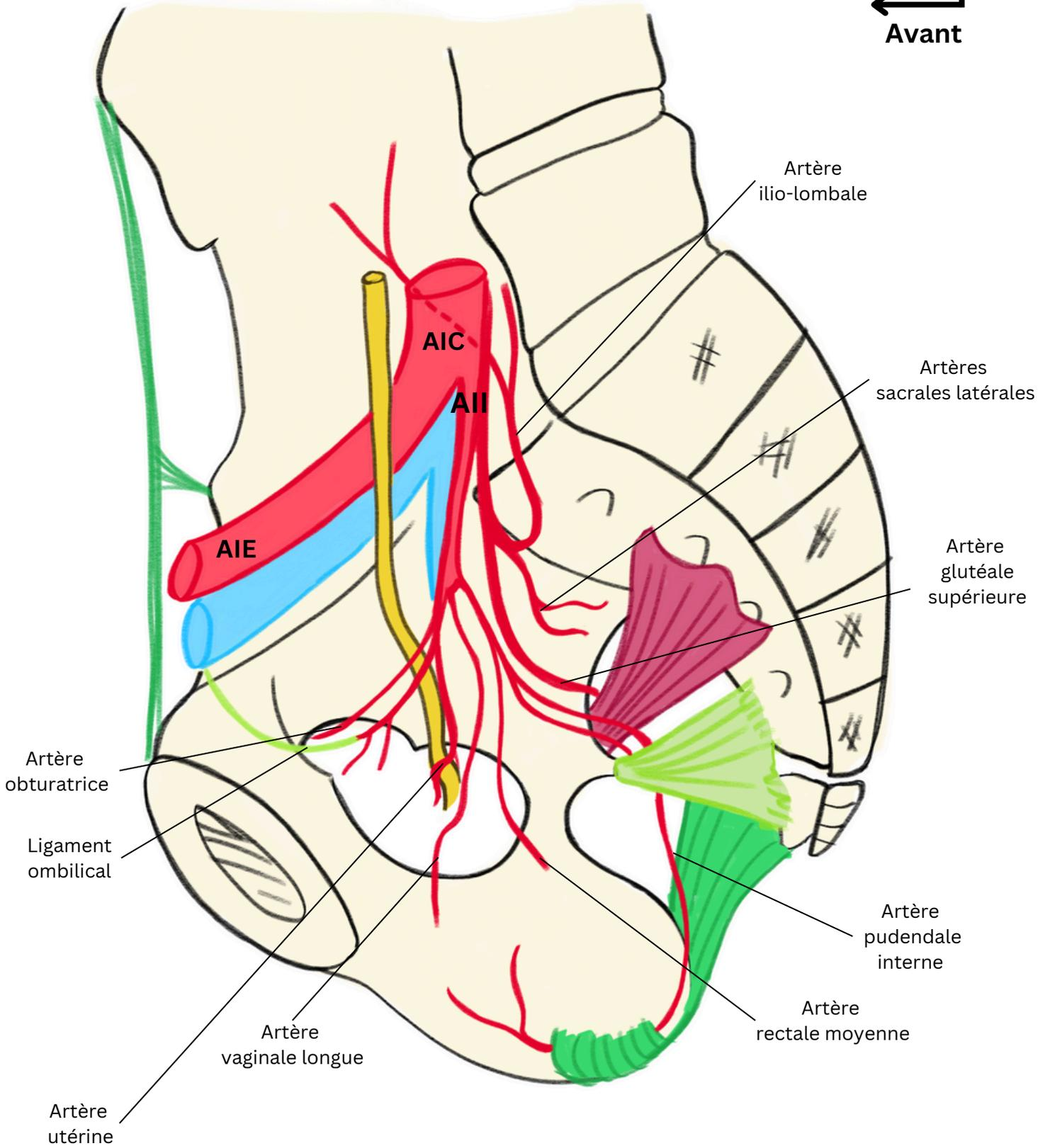

## VUE MÉDIALE DU PETIT BASSIN MASCULIN



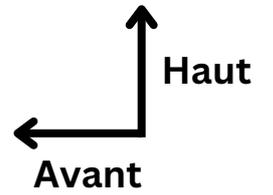

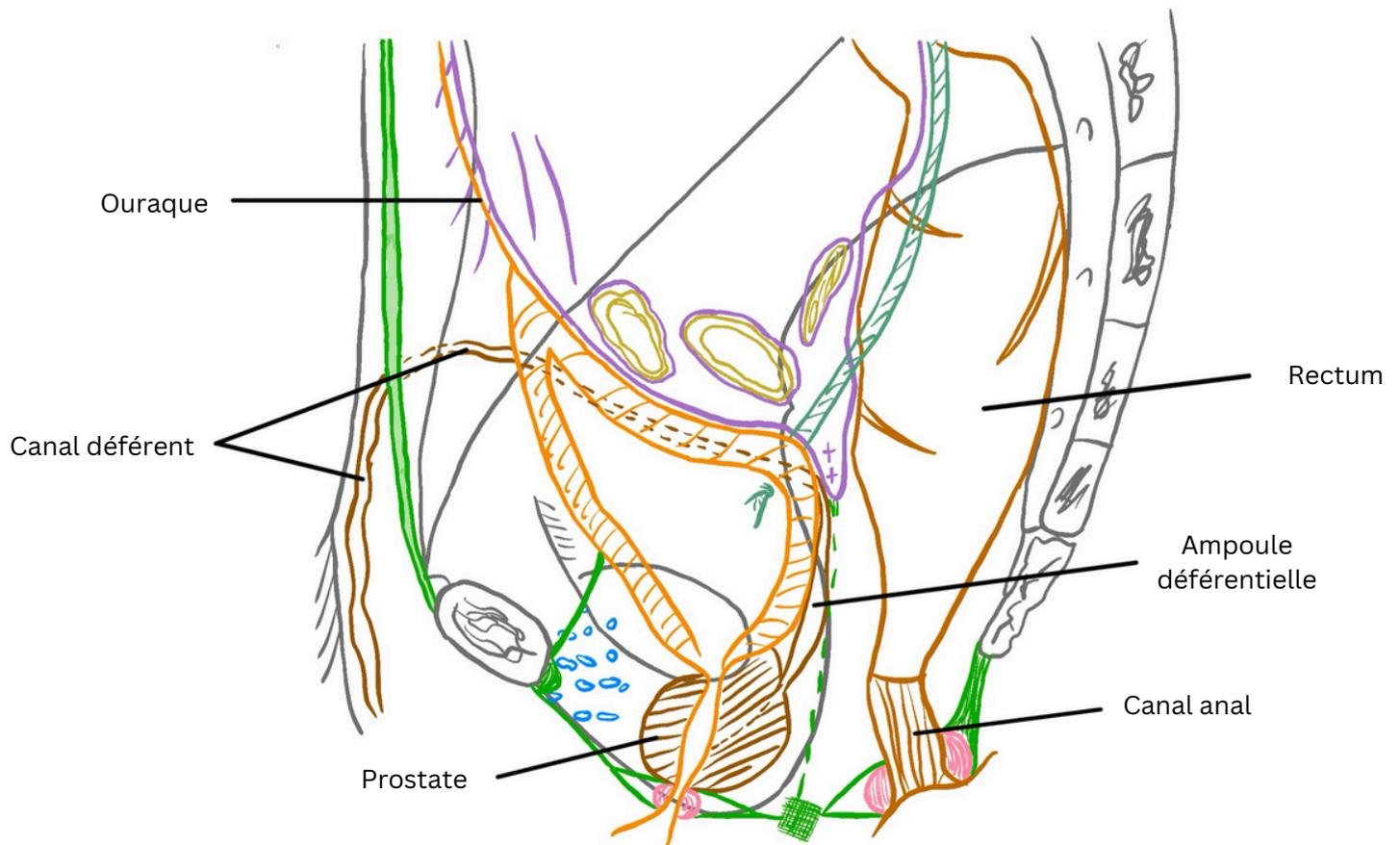

# VUE MÉDIALE DES MUSCLES DU PETIT BASSIN (MEA)



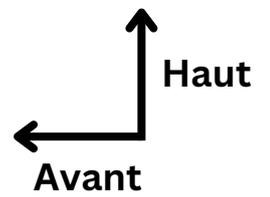

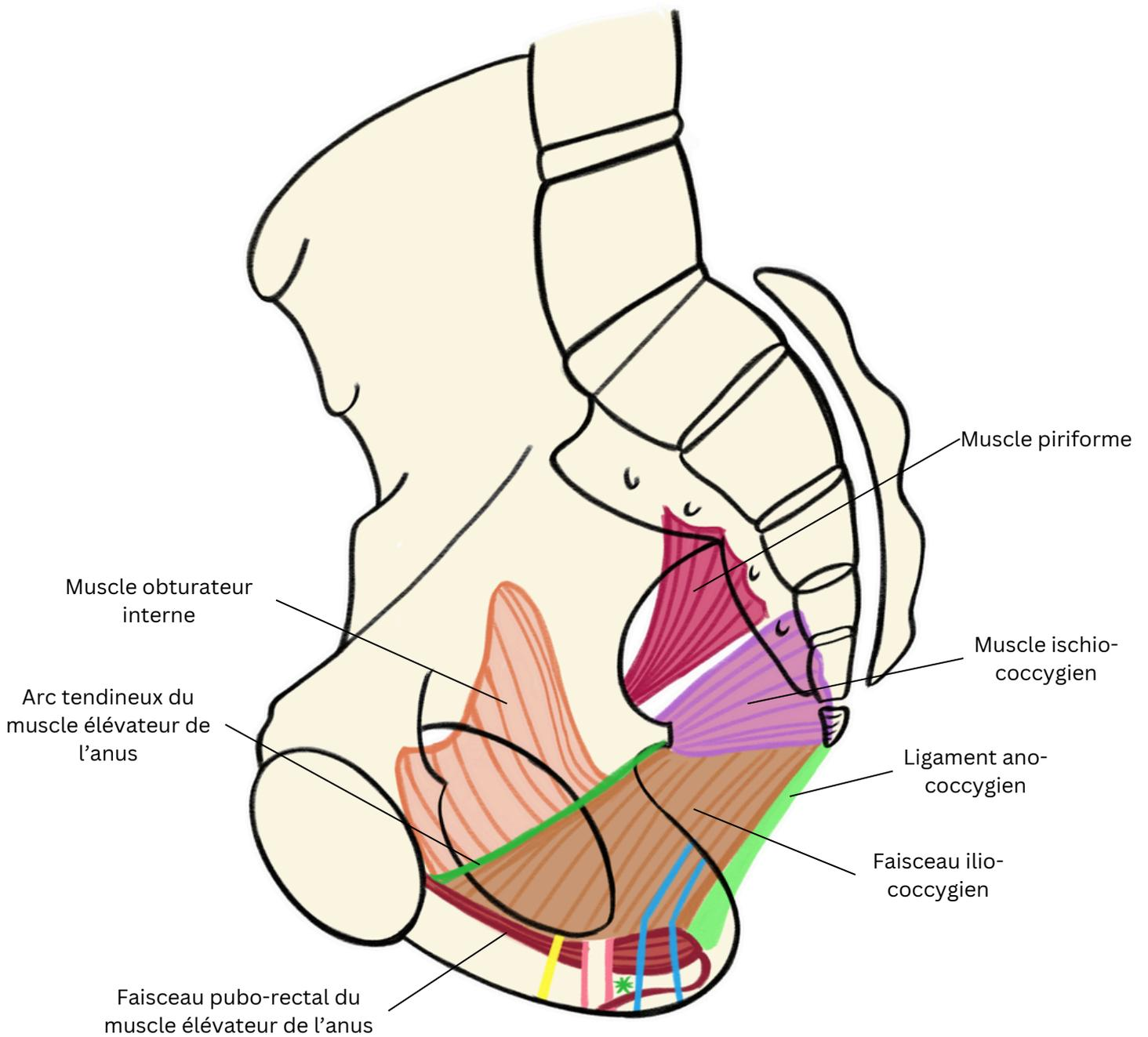

# VUE FRONTALE DES RAPPORTS DE LA VESSIE



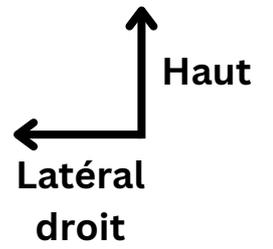

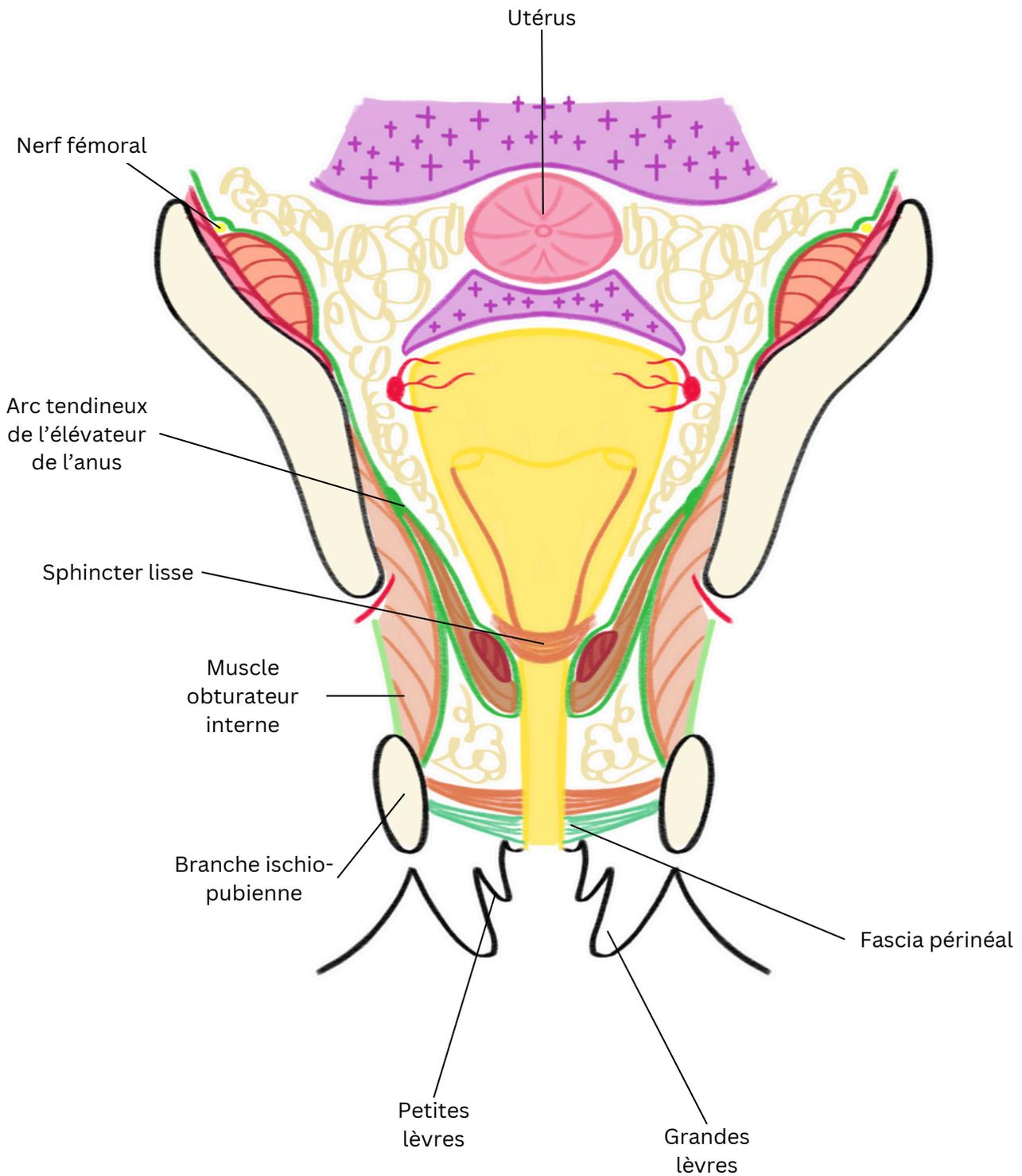

# VUE SAGITTALE DES ORGANES DU PETIT-BASSIN



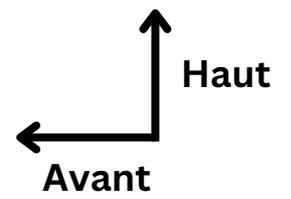

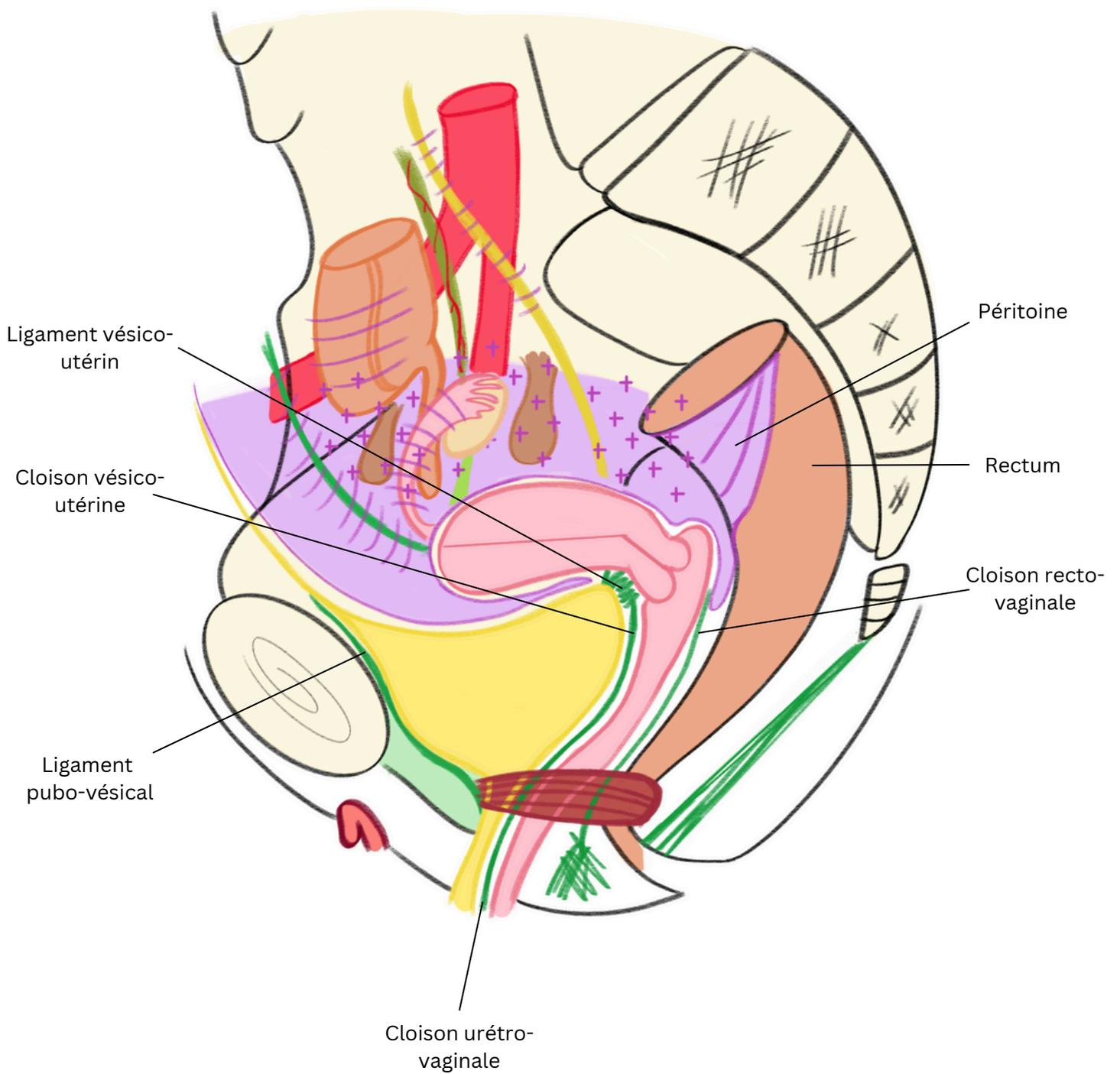

# MORPHOLOGIE MUSCULAIRE DE L'UTÉRUS



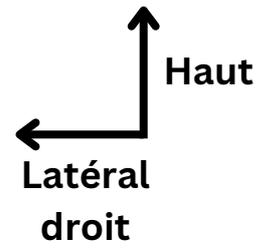

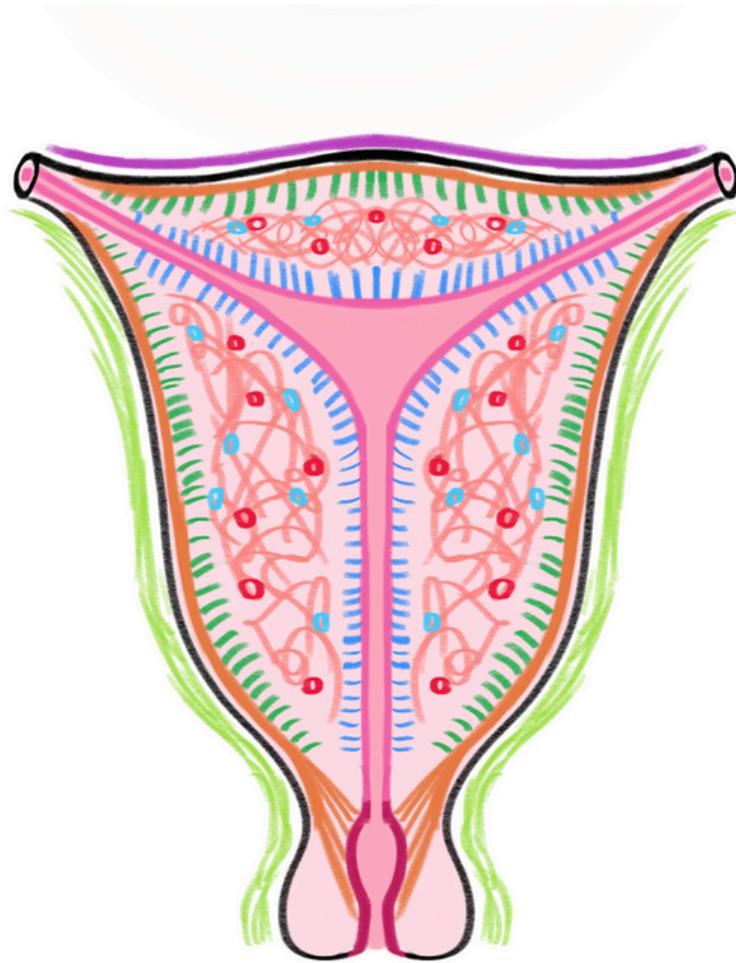

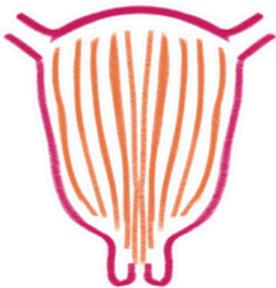

Sous-séreuse longitudinale externe



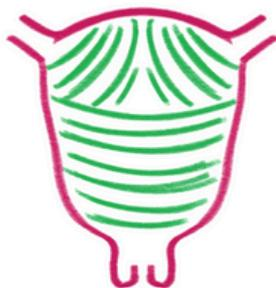

Supra-vasculaire circulaire externe



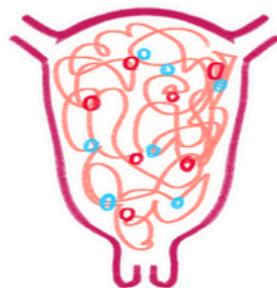

Vasculaire plexiforme/ fibres entrecroisées

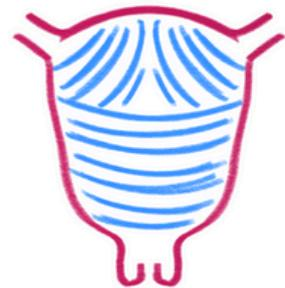

Sous-muqueuse circulaire interne

EXTÉRIEUR

INTÉRIEUR

**VUE DORSALE DE LA PROSTATE**



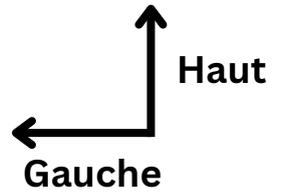

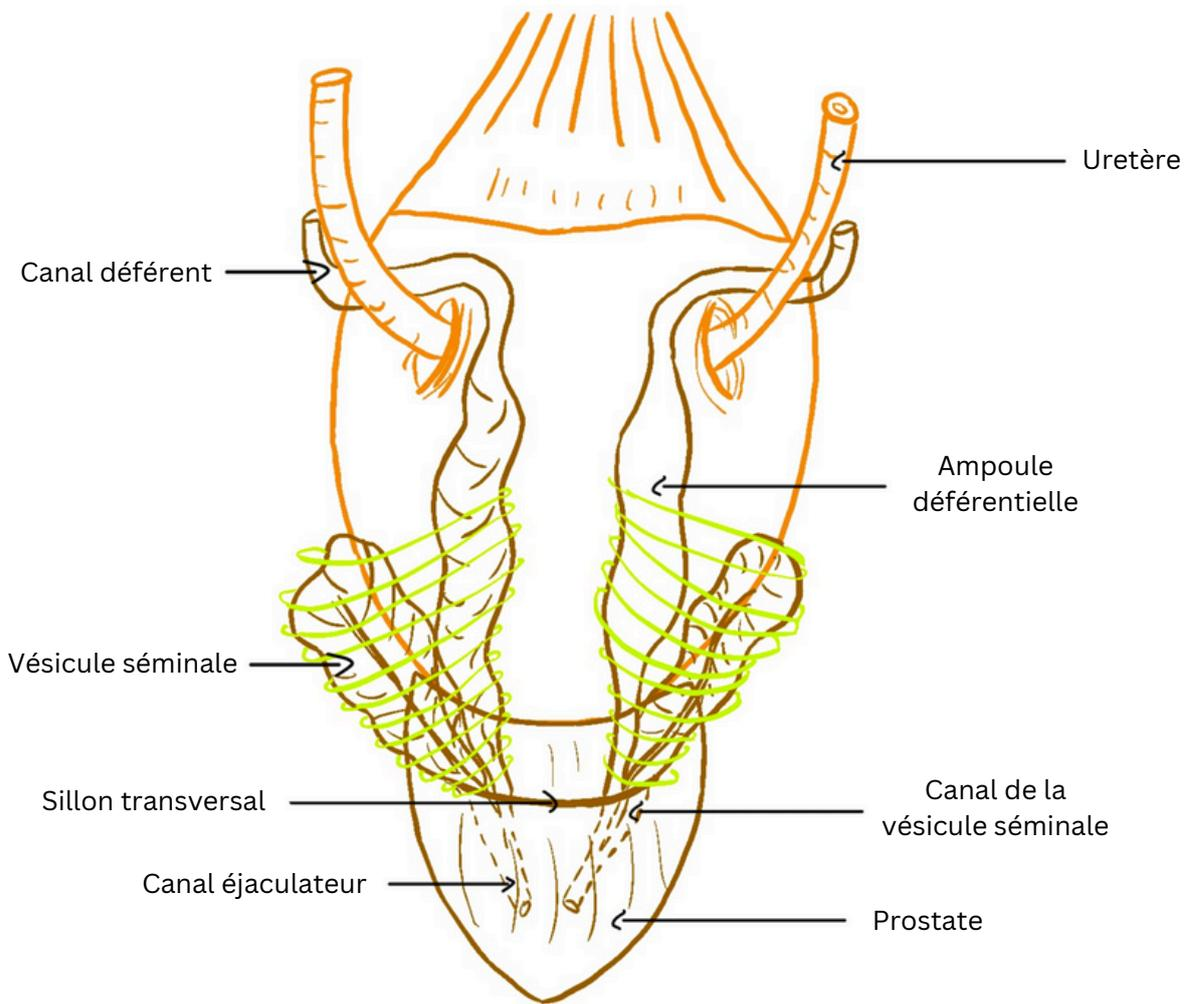

# VUE ANTERO-SUPERIEURE DES RAPPORTS DE LA VESSIE

