Carnet d'Anatomie

UE4



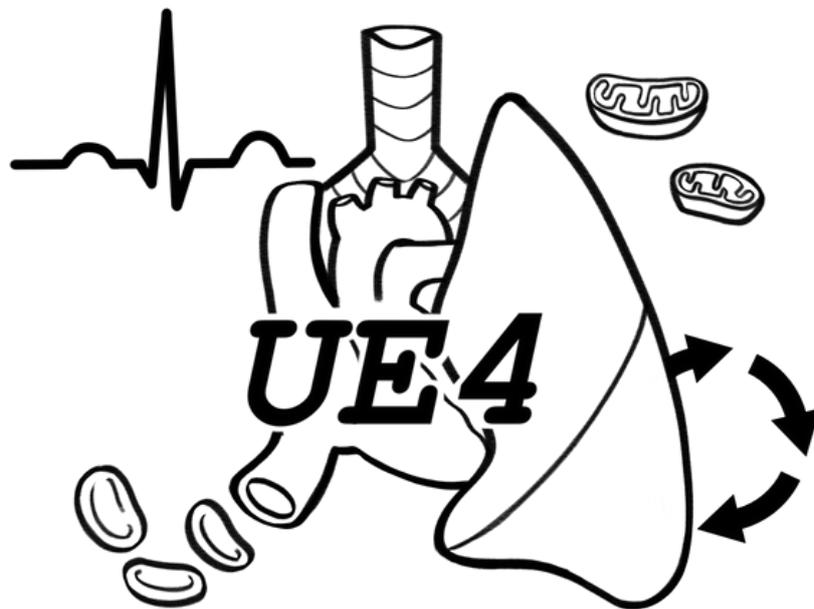

Sommaire:

- VUE LATÉRALE DE LA CAVITE PERITONEALE (p3)
- COUPE LATÉRALE DU REIN (p5)
- COUPE HORIZONTALE DE LA REGION RETROPERITONEALE (p7)
- COUPE AXIALE DE LA REGION RETROPERITONEALE (p9)
- VUE ANTERIEURE DE LA REGION RETROPERITONEALE (p11)
- SECTION DE LA VESSIE (p13)
- COUPE SAGGITALE DU BASSIN MASCULIN (p15)
- COUPE SAGGITALE DU BASSIN FEMININ (p17)
- VUE ANTERIEURE DES LIMITES EXTERNES DE LA CAVITE ABDOMINALE (p19)
- VUE ANTERIEURE DE LA REGION ABDOMINALE (p21)
- VUE ANTERIEURE DES COUPES ANATOMIQUES (p23)
- COUPE SAGGITALE DE LA DIVISION DU TRONC (p25)
- COUPE AXIALE DE LA DIVISION DU THORAX (p27)
- COUPE AXIALE DE LA DIVISION DE L'ABDOMEN (p29)
- VUE ANTERIEURE DU THORAX (p31)
- VUE ANTERIEURE DE LA DIVISION DE LA CAVITE ABDOMINALE (LIGNES) (p33)
- VUE ANTERIEURE DES ORGANES SELON LA DIVISION DE LA CAVITE ABDOMINALE (p35)
- VUE ANTERIEURE DE LA REGION RETROPERITONEALE (P37)

VUE DE LA



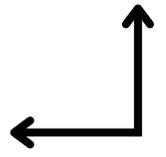

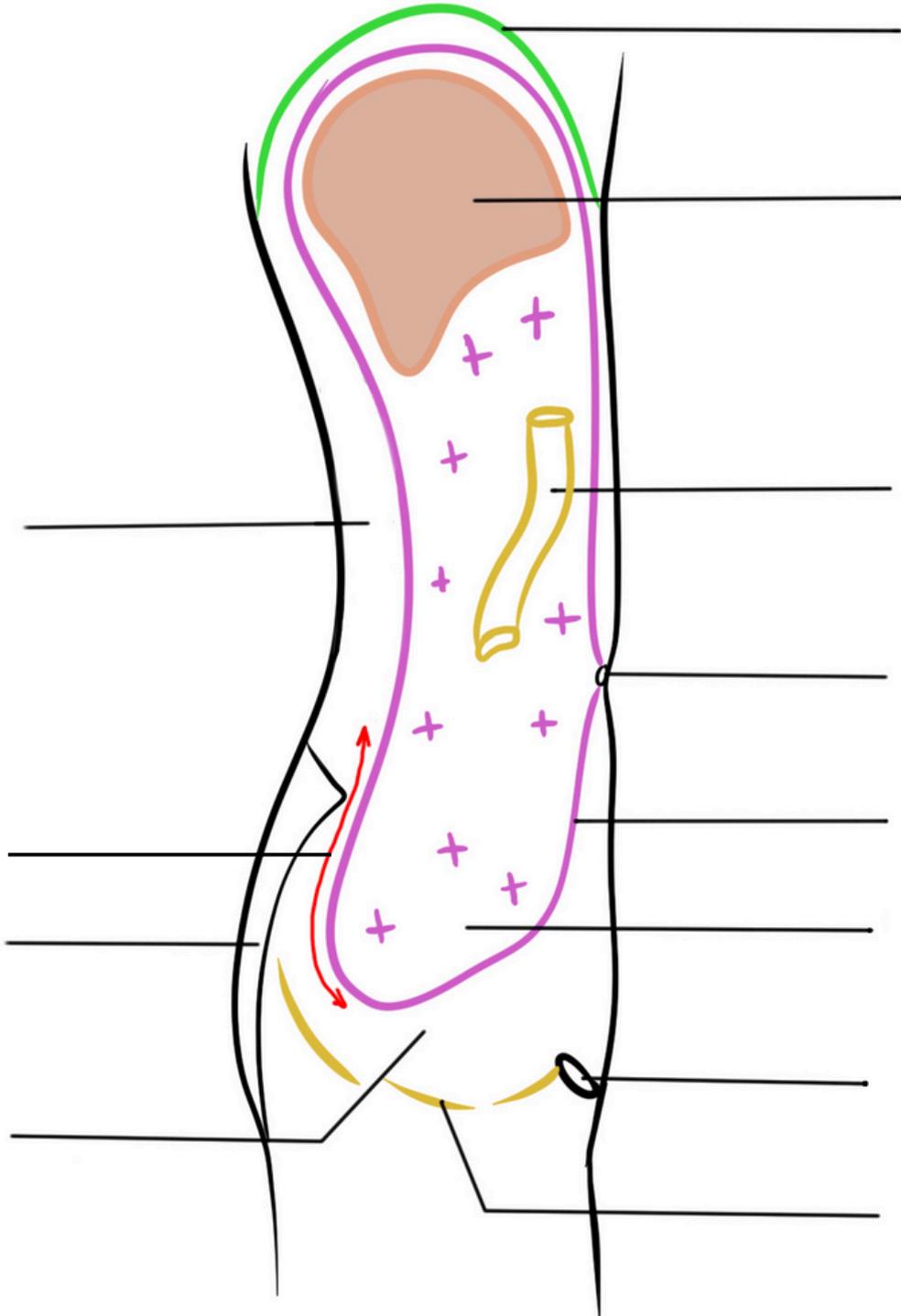

VUE LATÉRALE DE LA CAVITE PERITONEALE



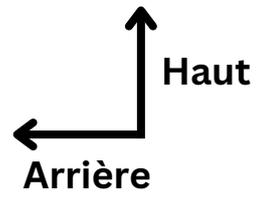

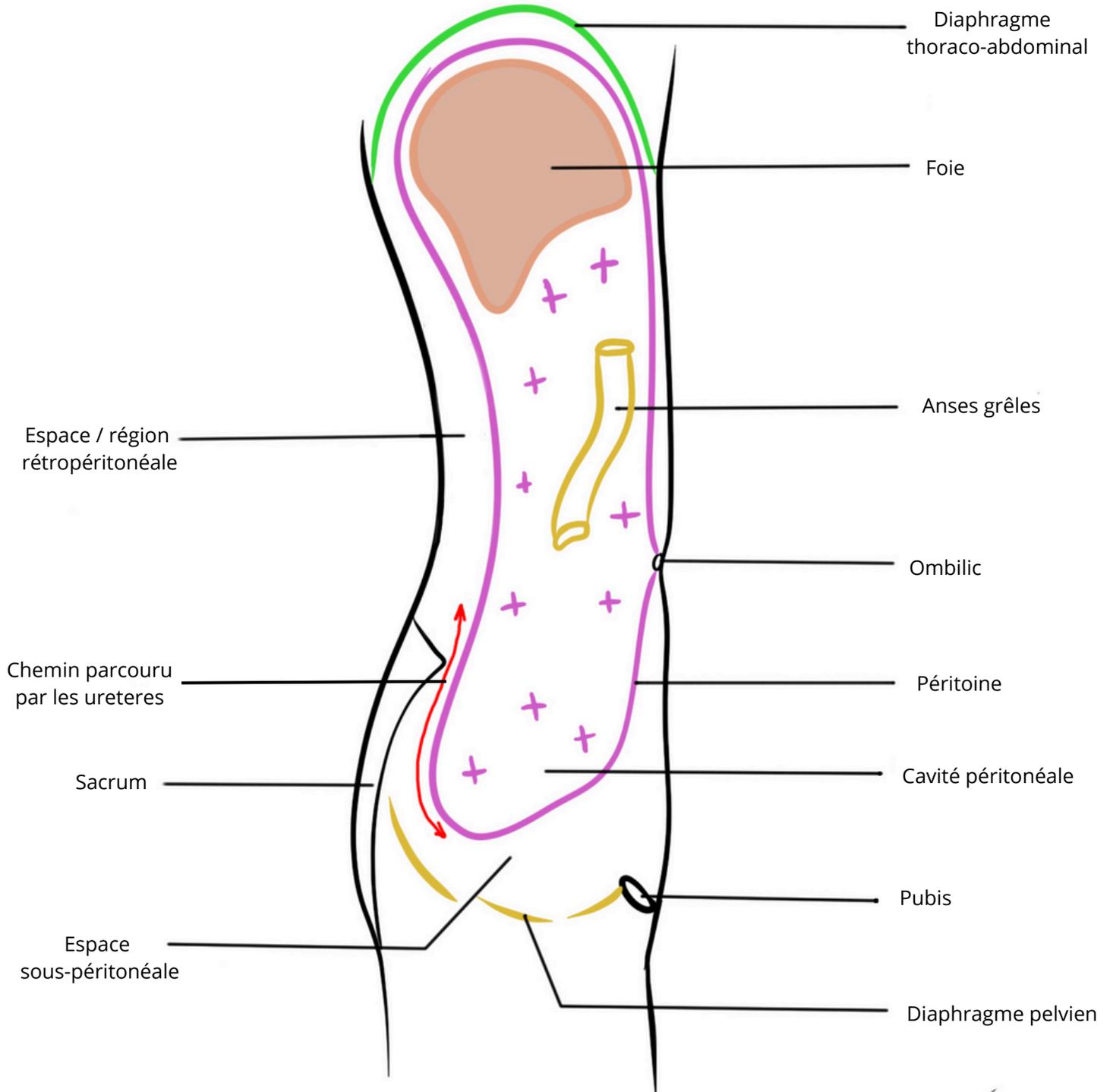

COUPE..... DU.....



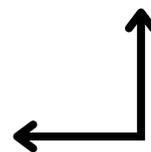

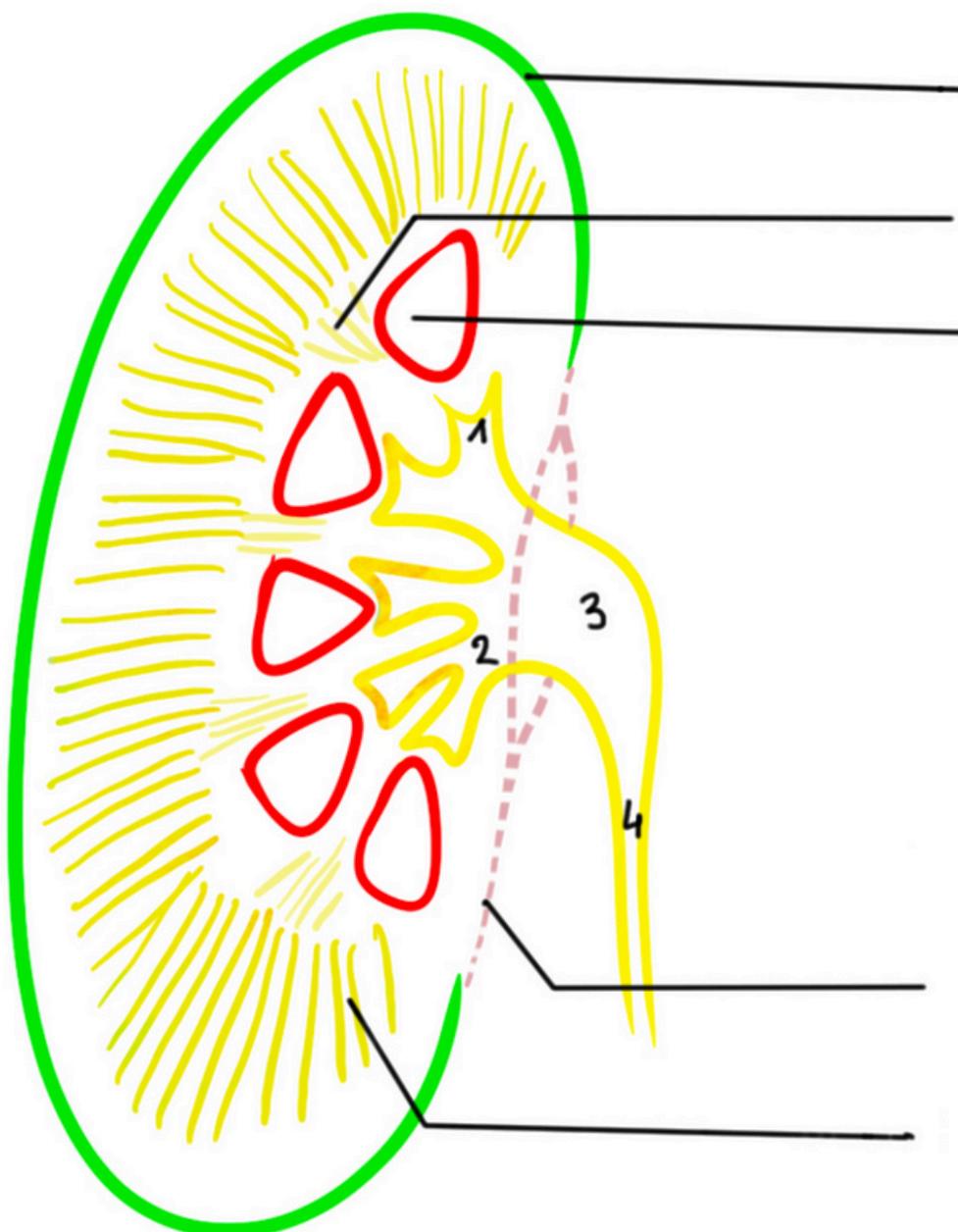

COUPE LATÉRALE DU REIN



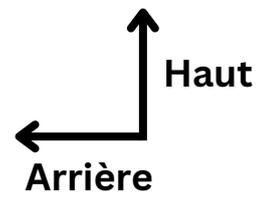

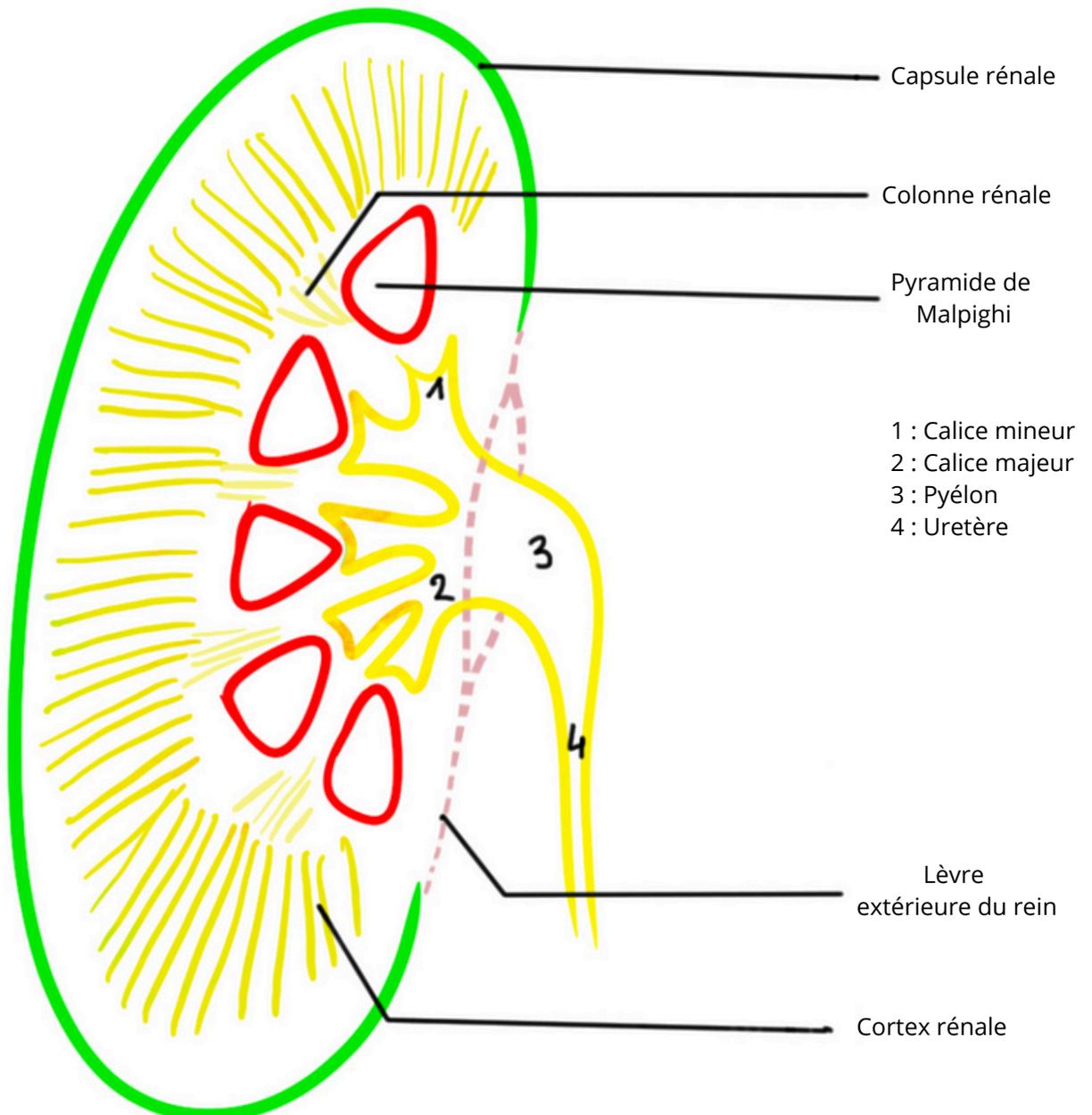

COUPE AXIALE DE LA REGION RETROPERITONEALE



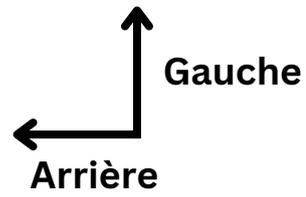

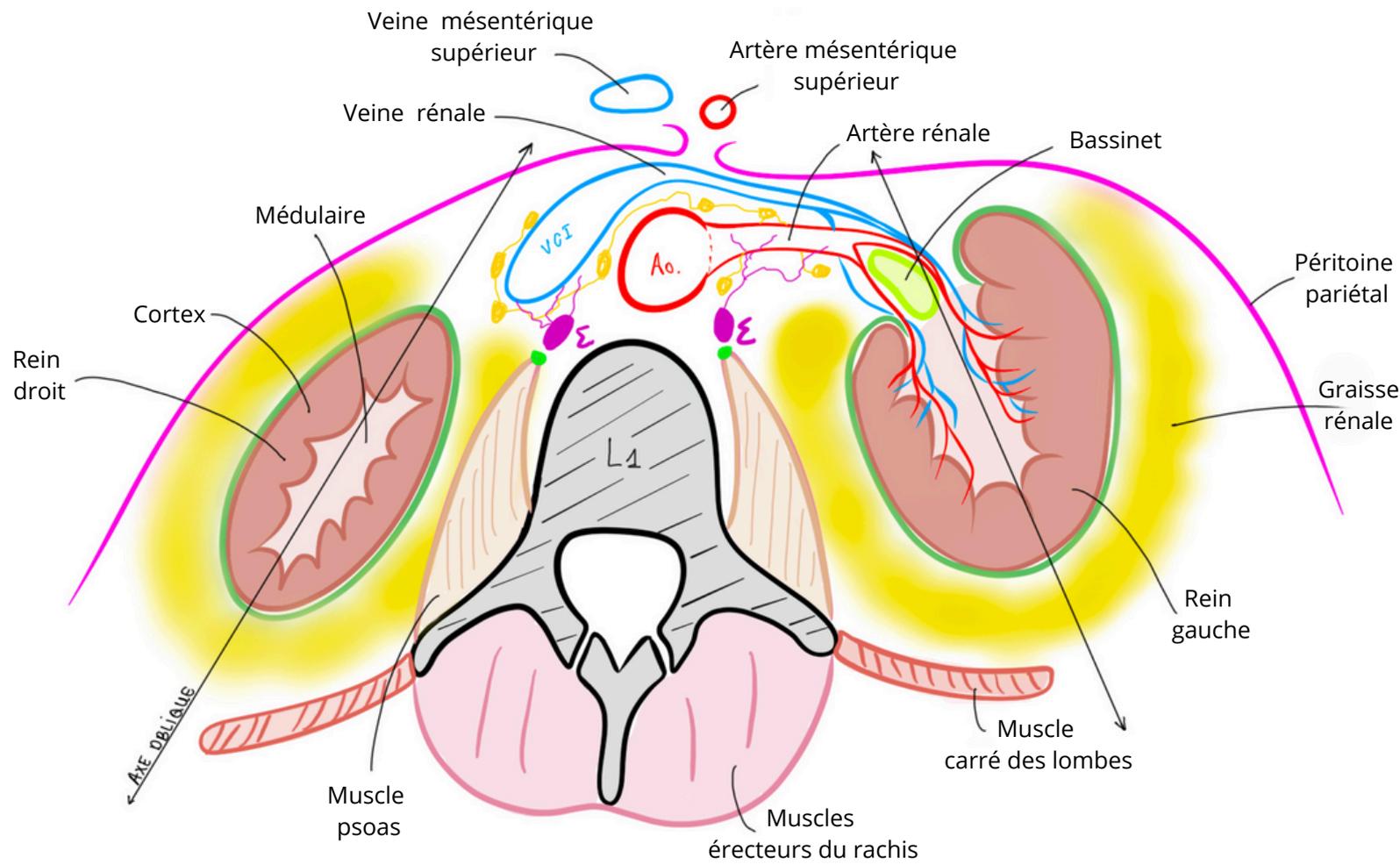

COUPE DU



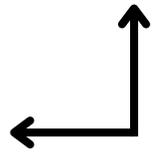

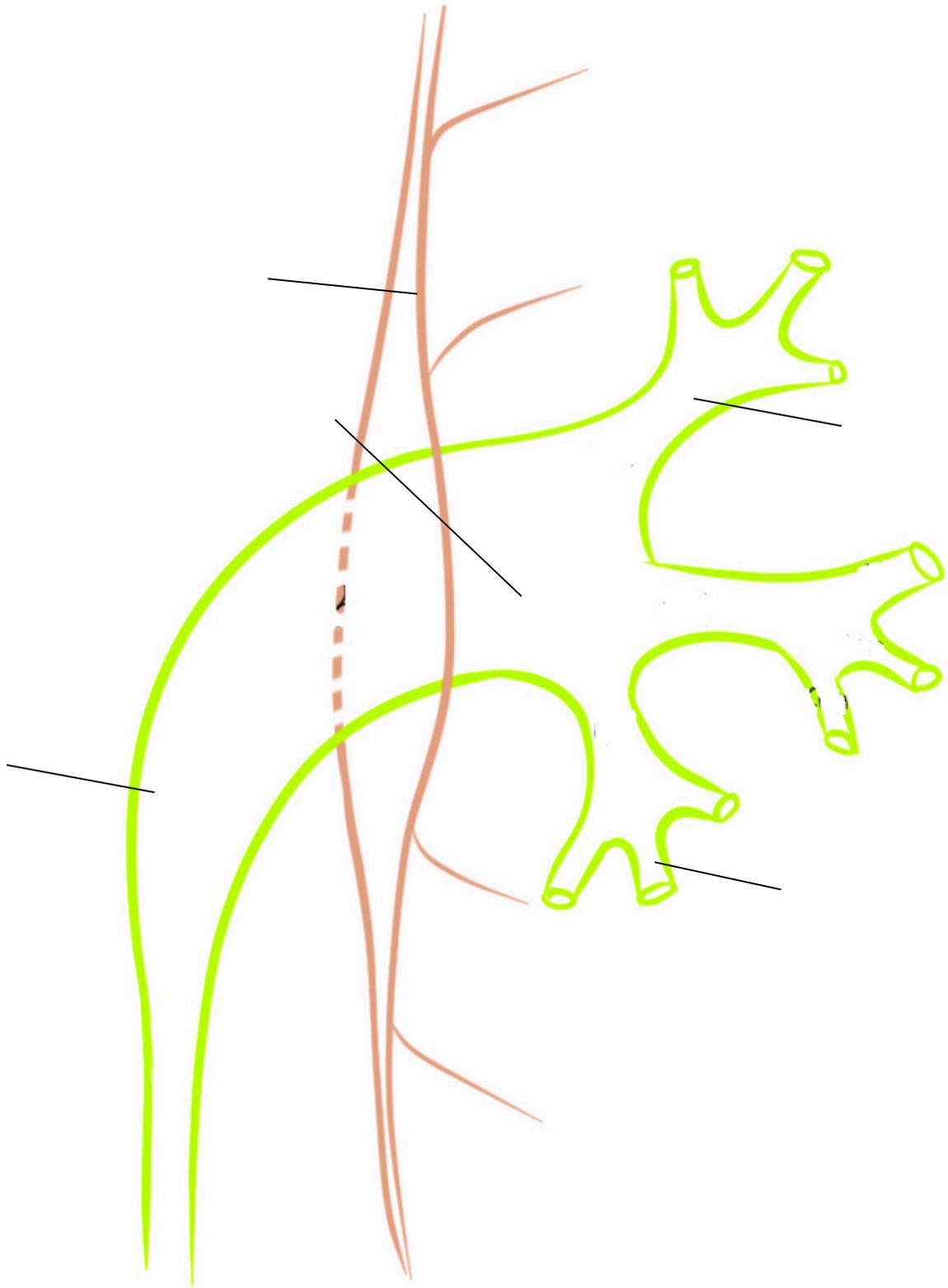

COUPE FRONTALE DU REIN

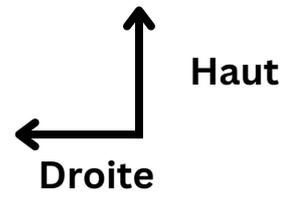

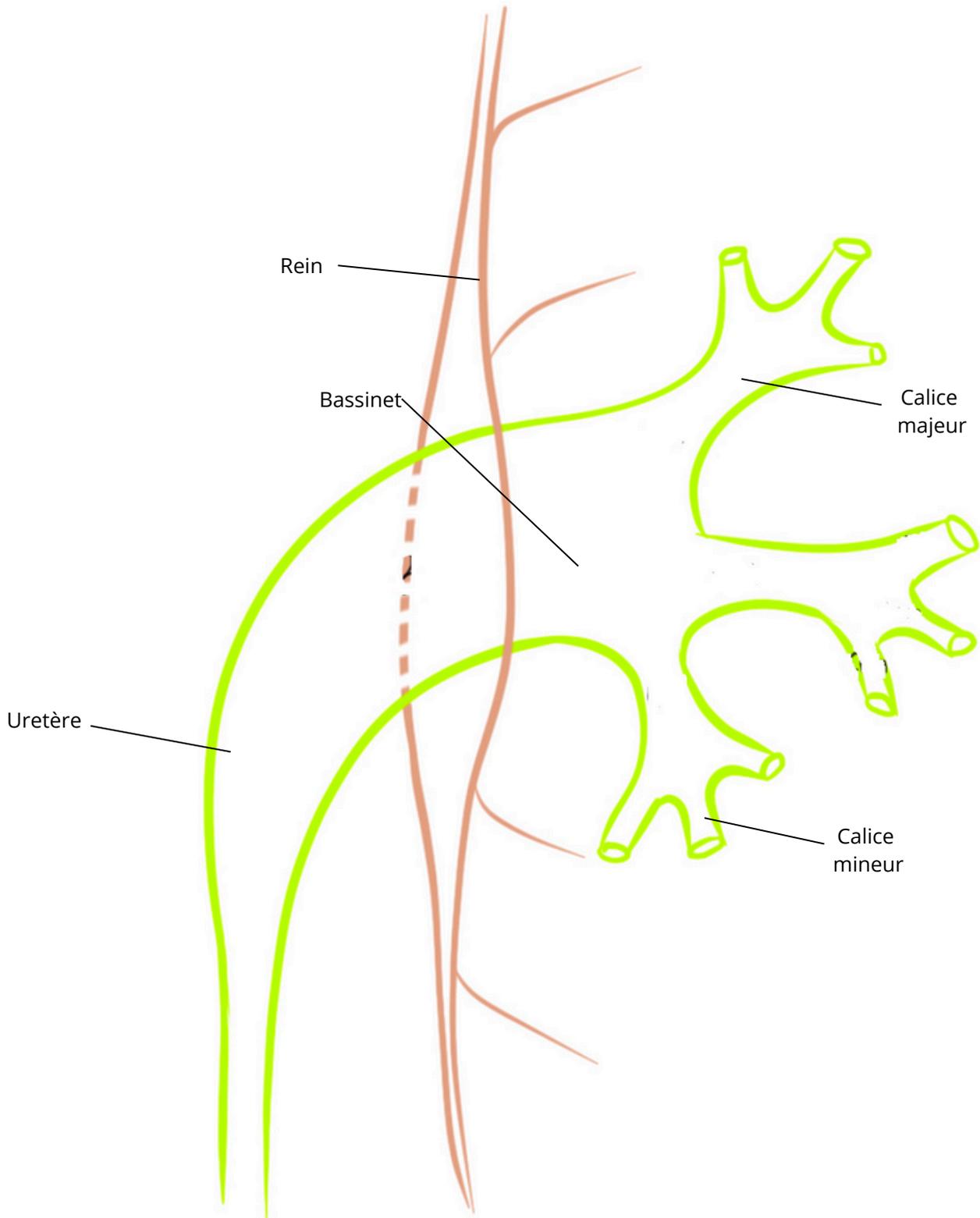

VUE ANTÉRIEURE DE LA RÉGION RÉTROPÉRITONÉALE

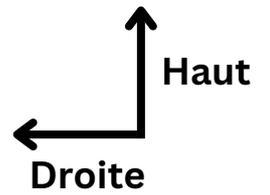

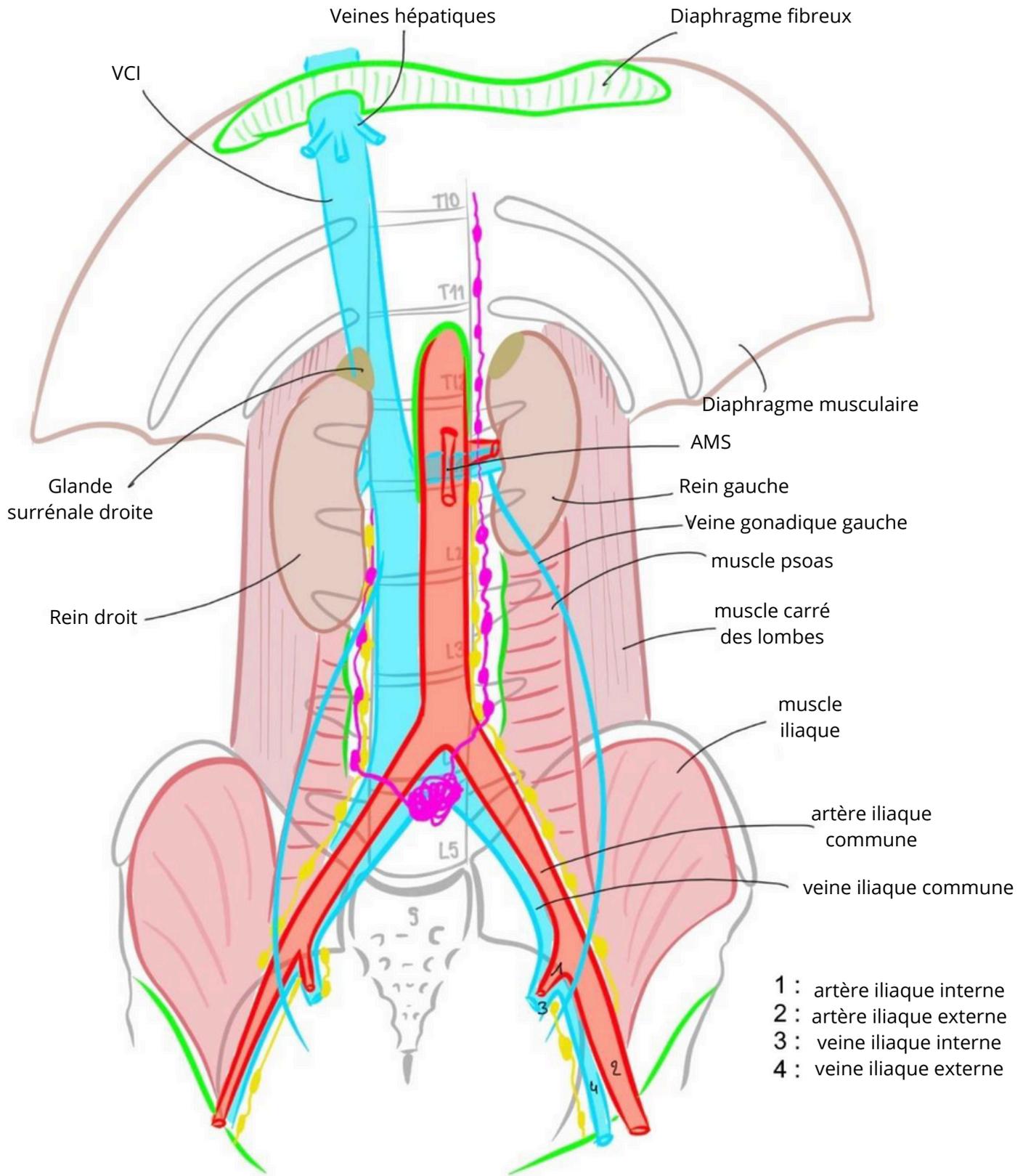

: Nœuds lymphatiques
 : Chaîne sympathique

SECTION DE (.....)



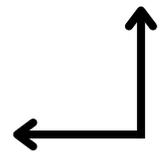

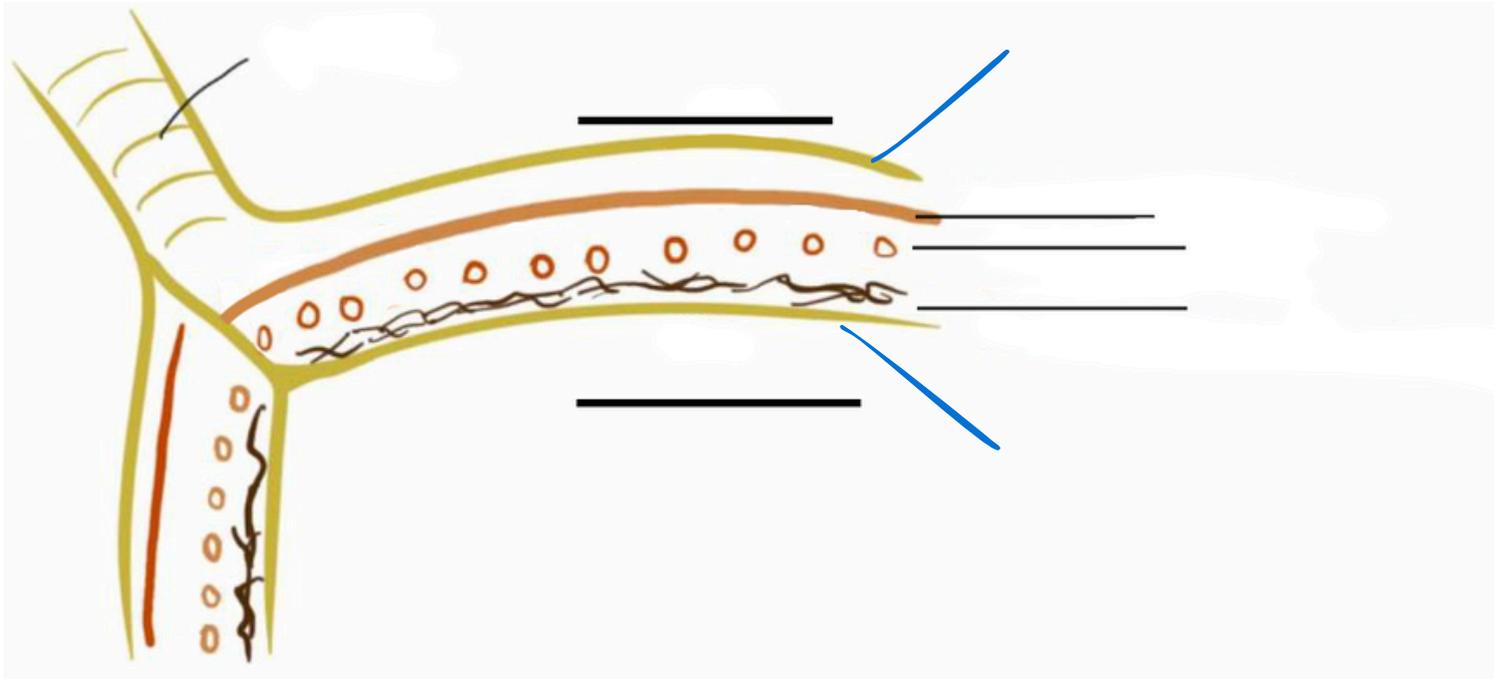

SECTION DE LA VESSIE (EPAISSEUR)



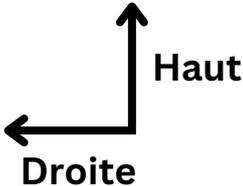

Uretère

Extérieur

Adventice

Intérieur

Muqueuse et sous muqueuse

Longitudinale
externe
Circulaire
interne/moyenne
Couche plexuelle
(= détrusor)

Musculaire



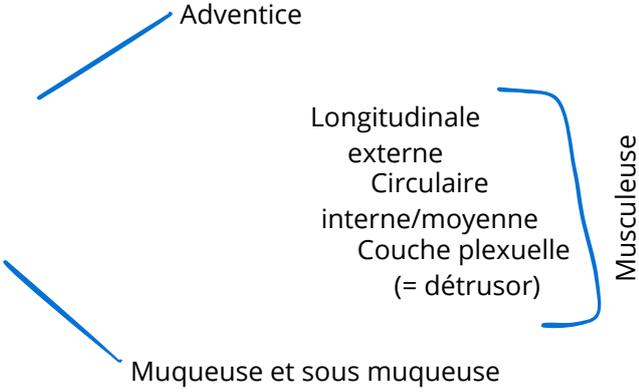

COUPE DU



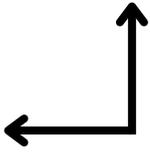

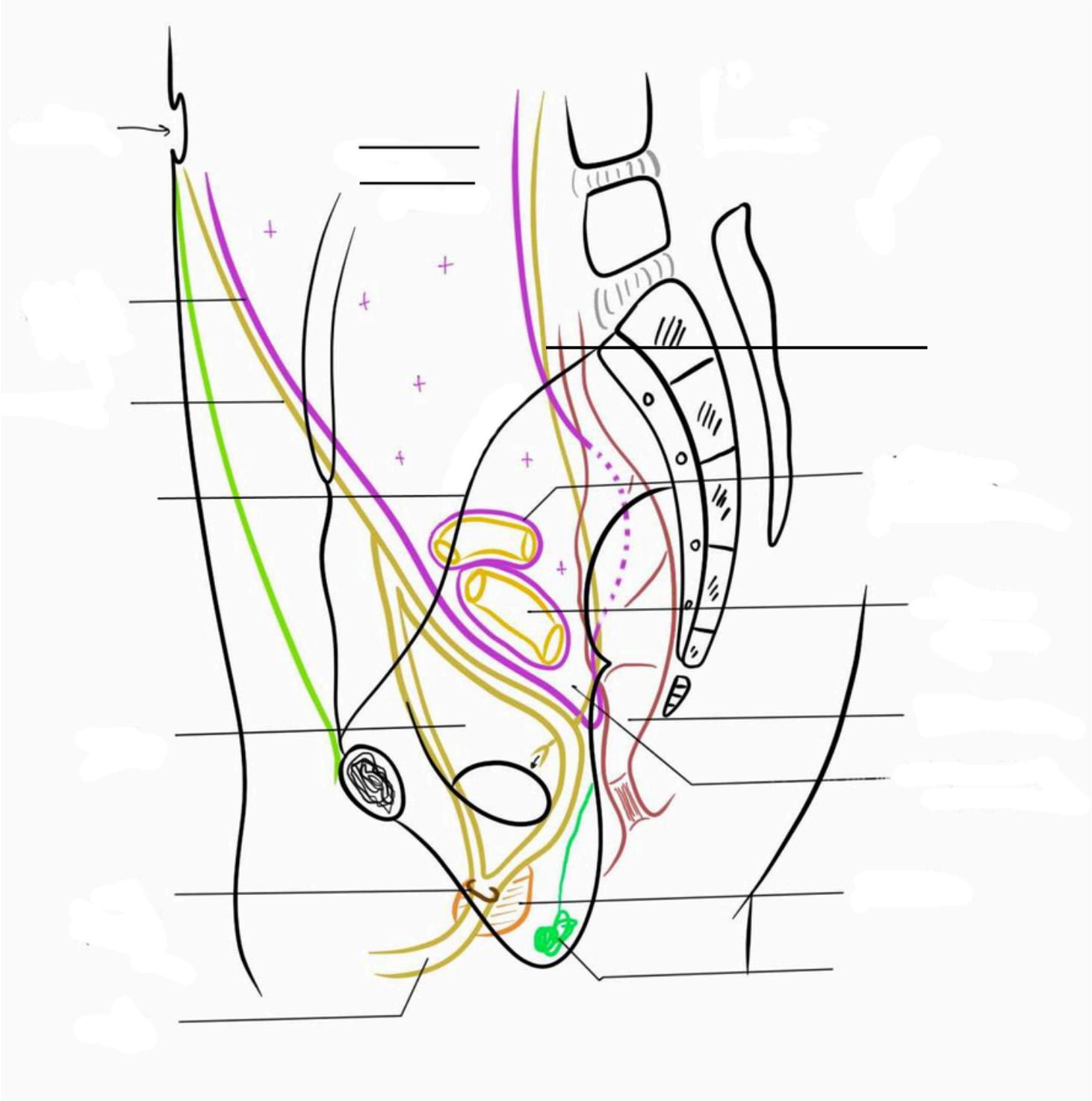

COUPE SAGITTALE DU BASSIN MASCULIN



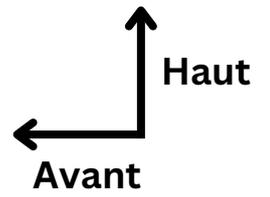

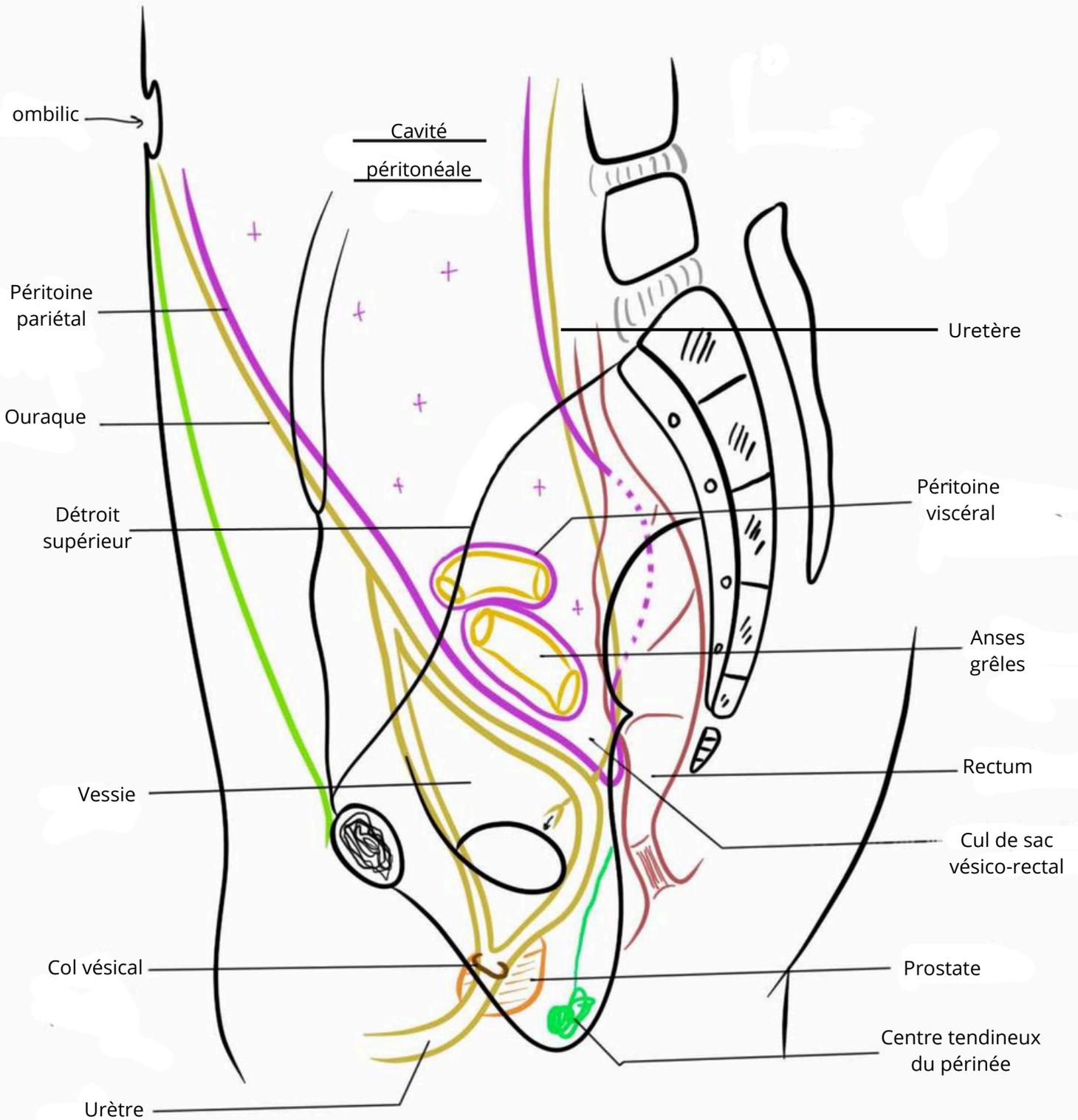

COUPE DU



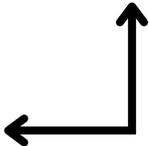

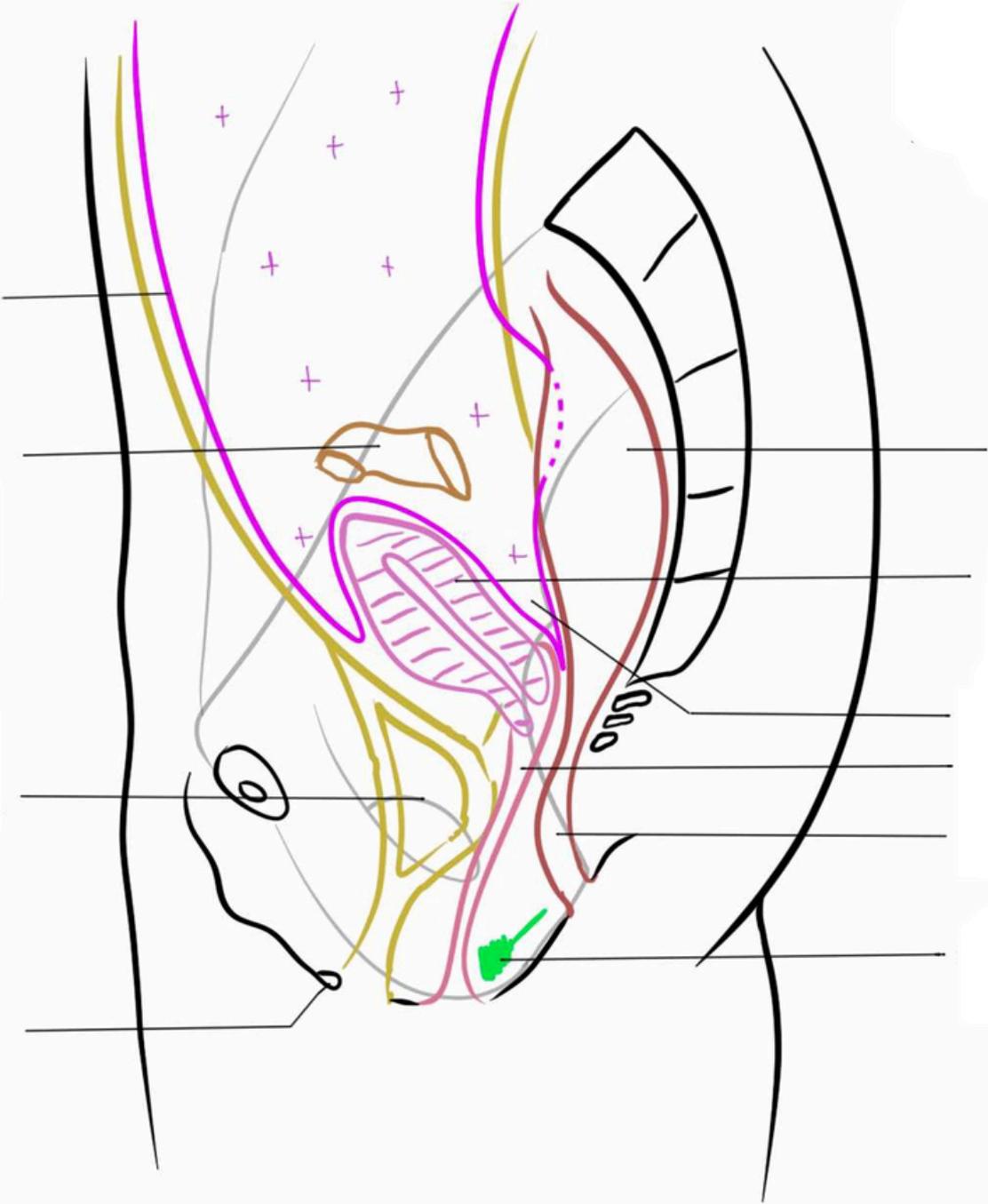

COUPE SAGITTALE DU BASSIN FEMININ



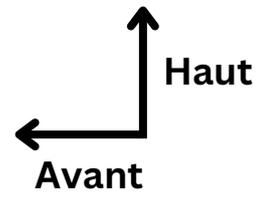

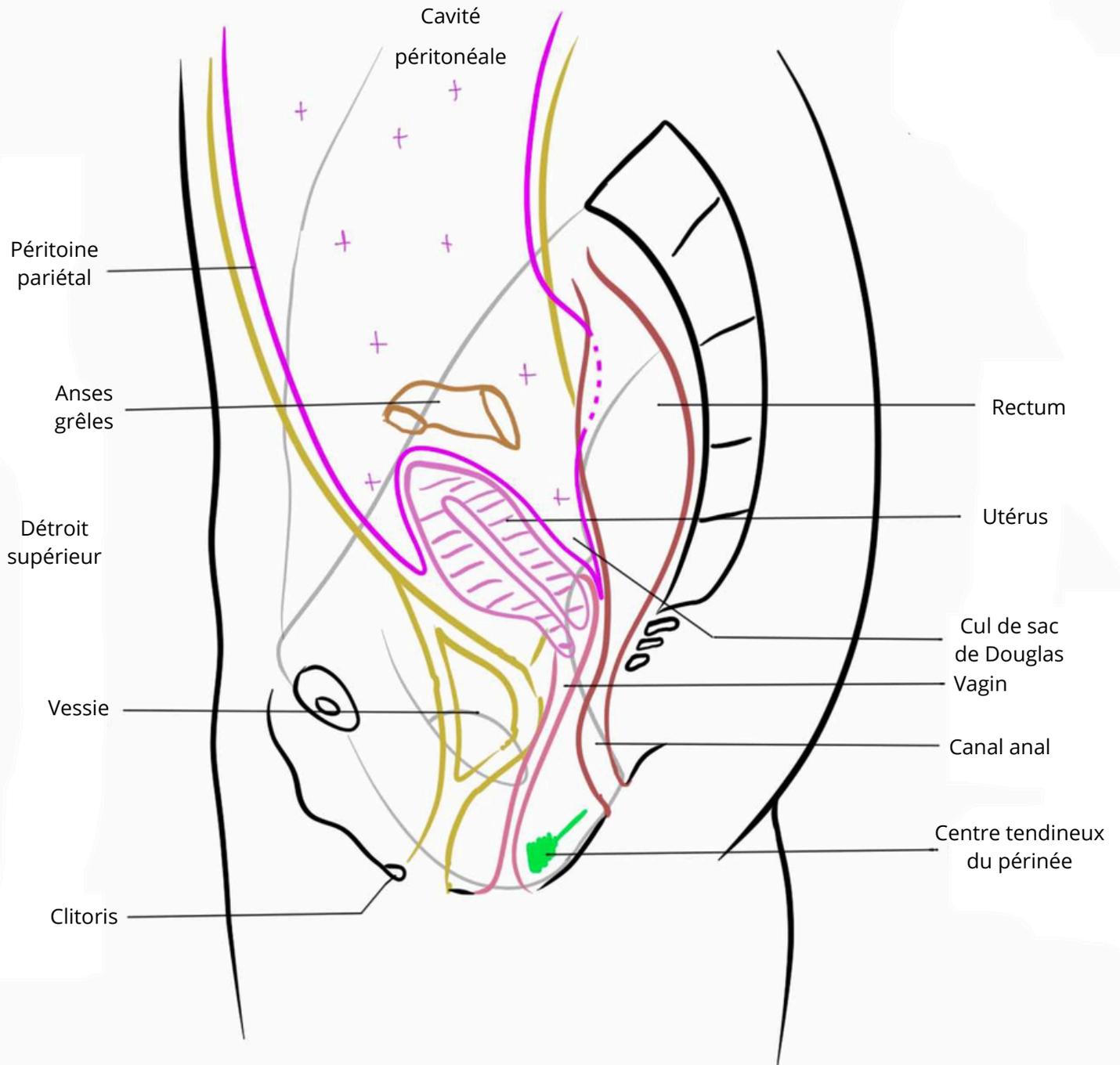

VUE DES.....



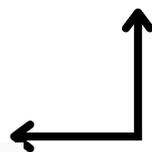

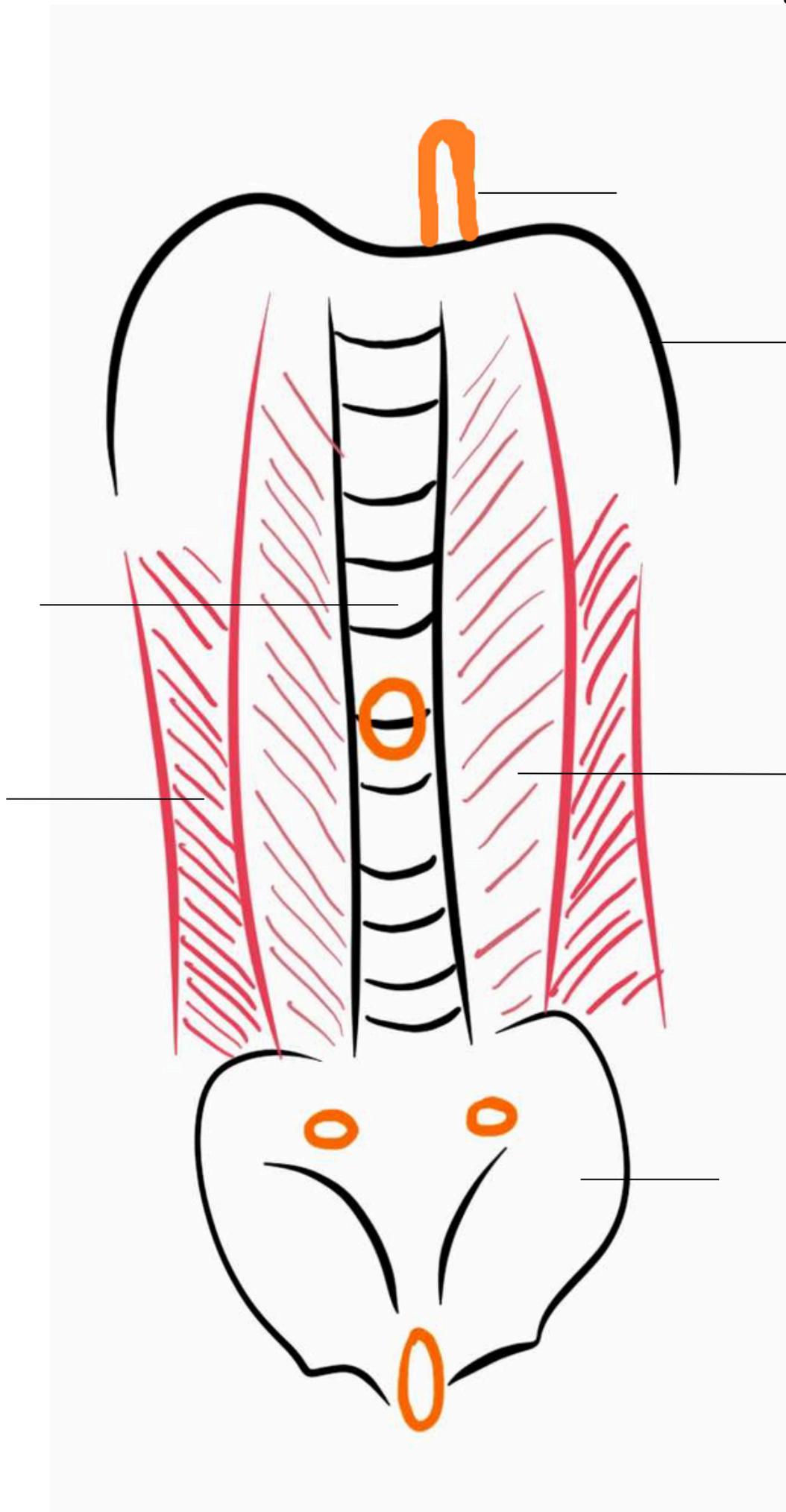

VUE ANTERIEURE DES LIMITES DE LA CAVITE ABDOMINALE



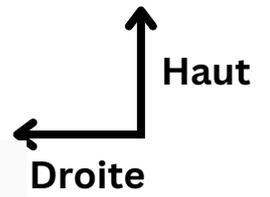

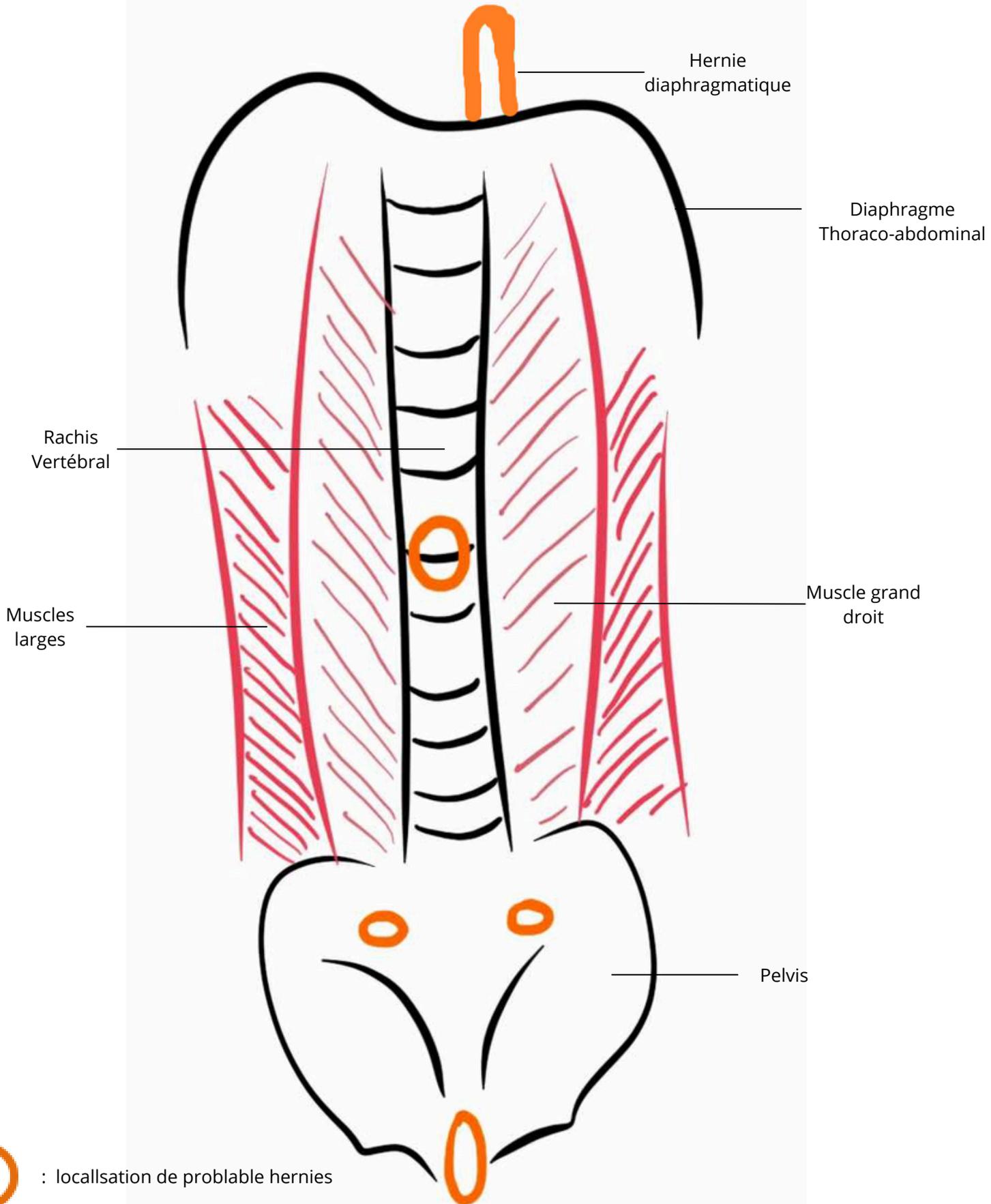

VUE DE LA.....



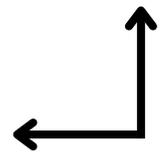

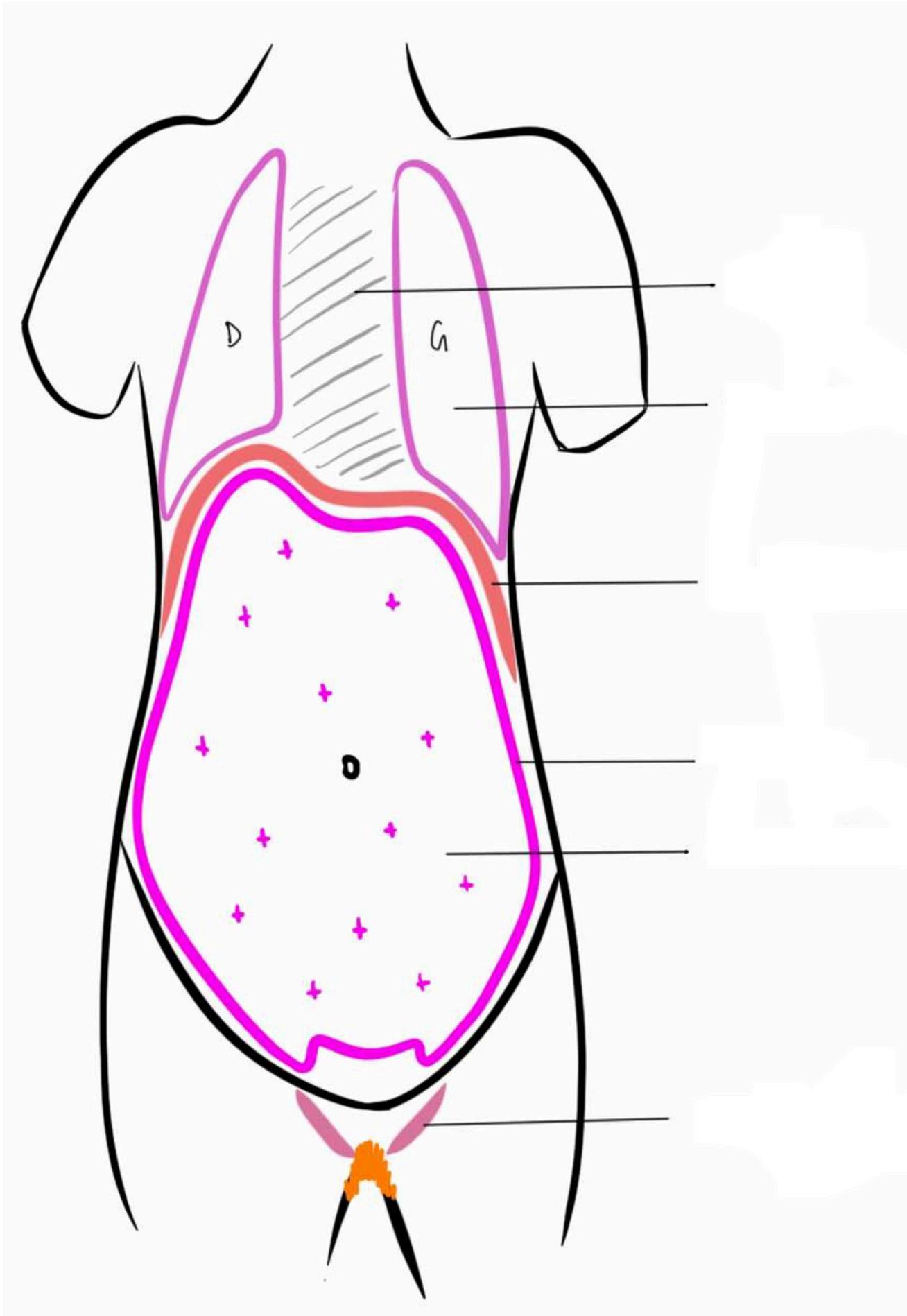

VUE ANTERIEURE DE LA REGION ABDOMINALE



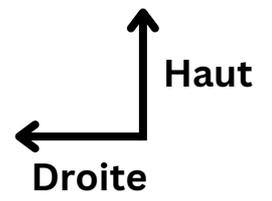

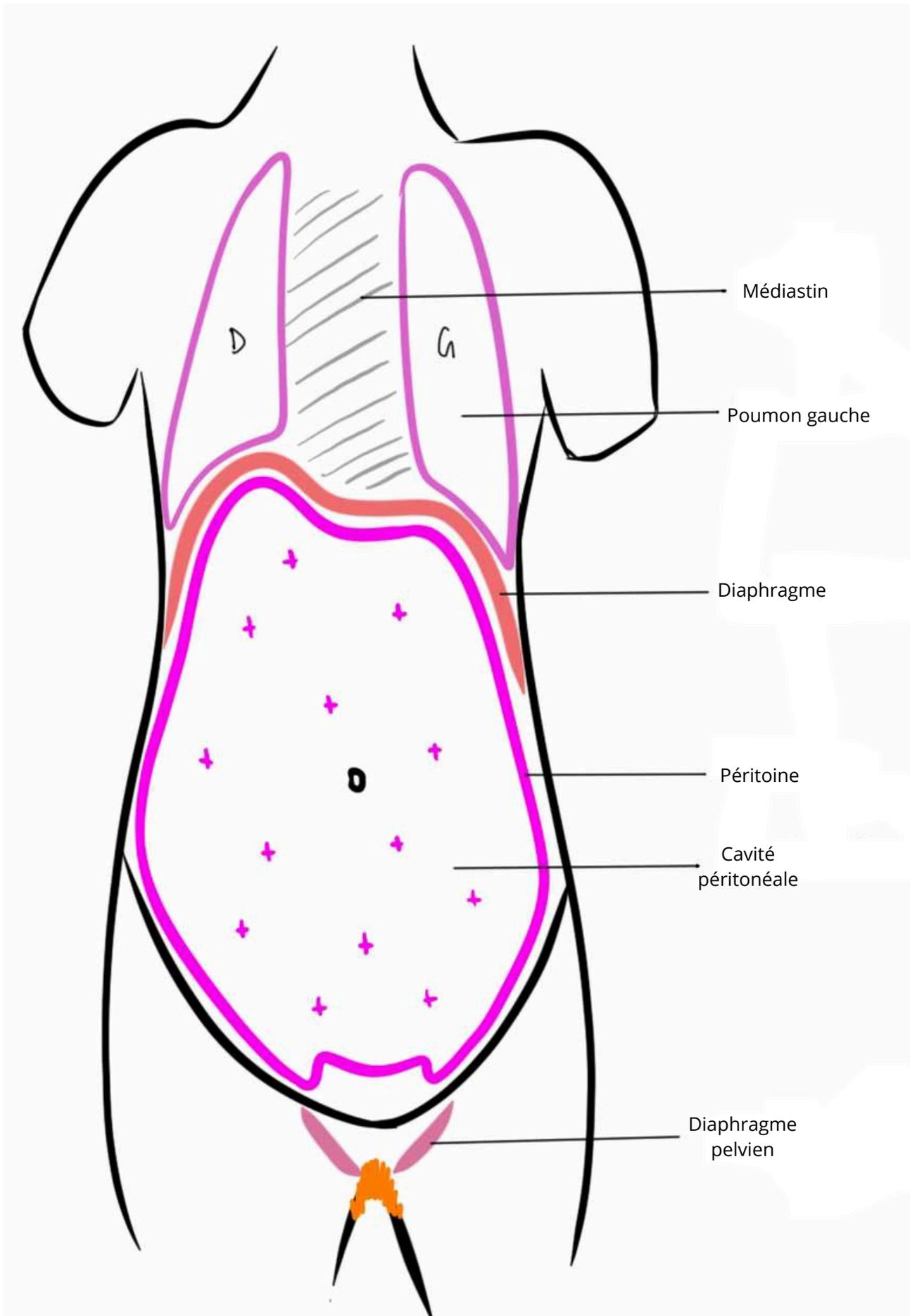

VUE DES



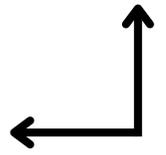

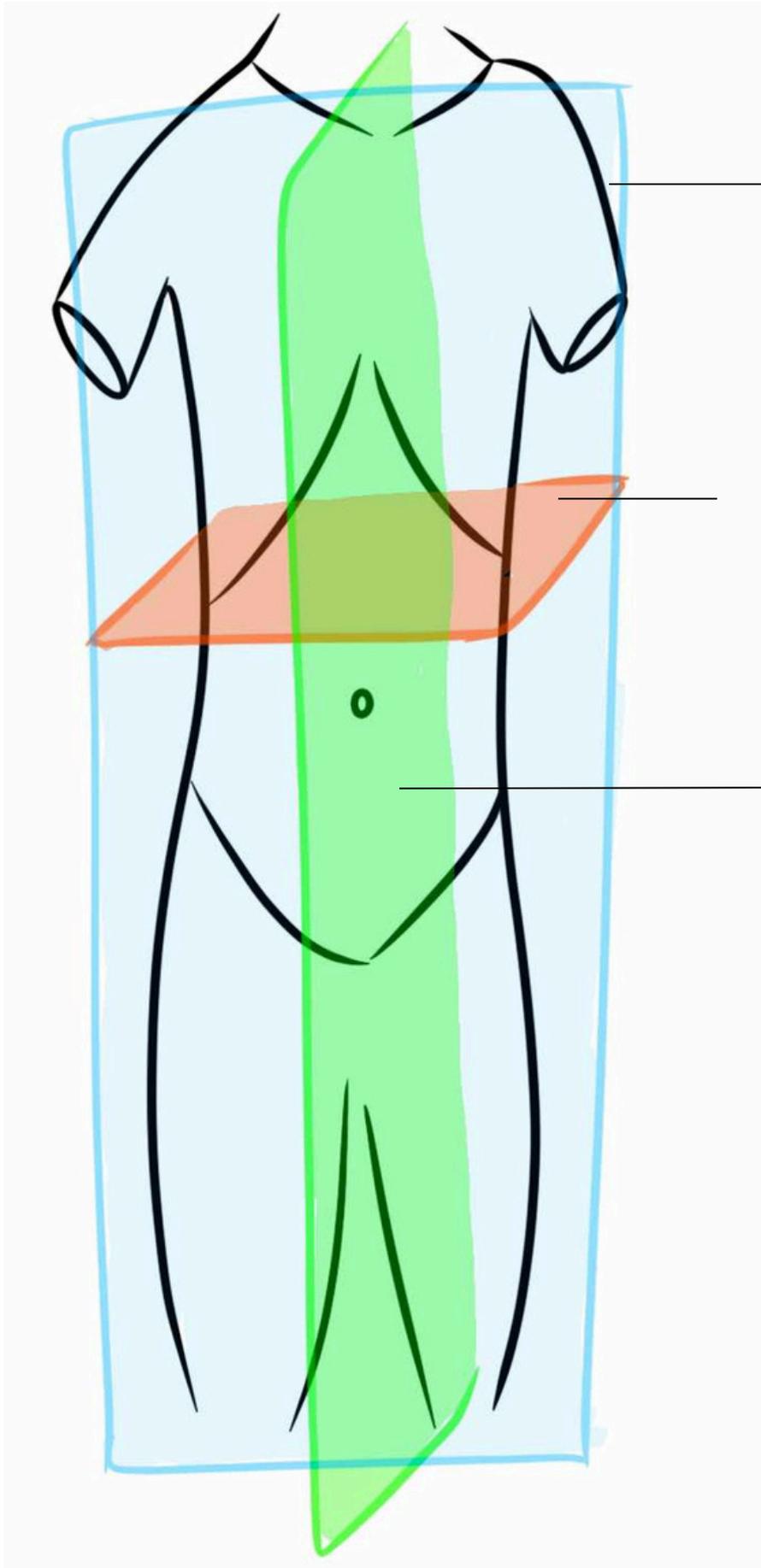

VUE ANTERIEURE DES COUPES ANATOMIQUES



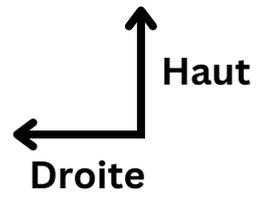

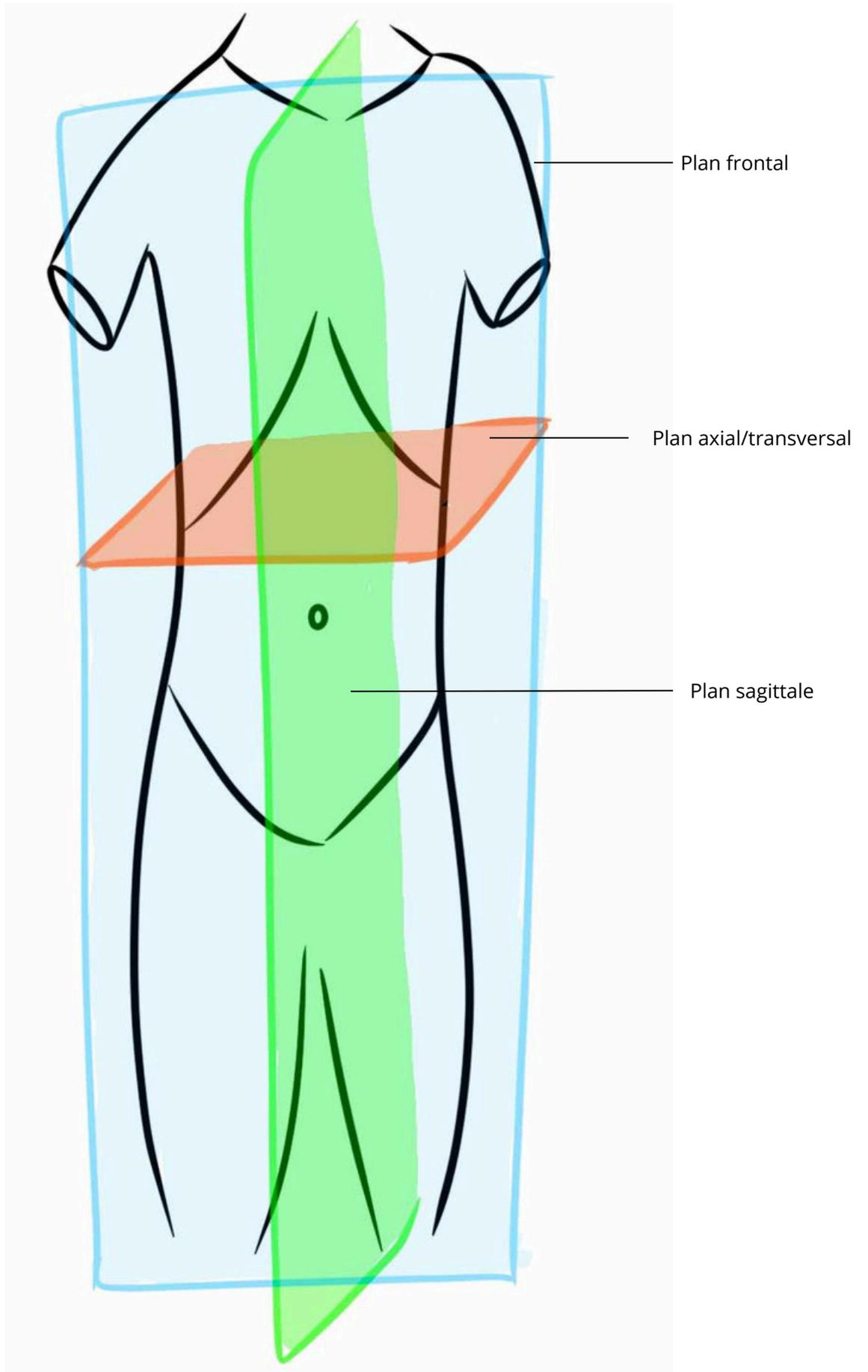

COUPE DE LA



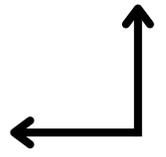

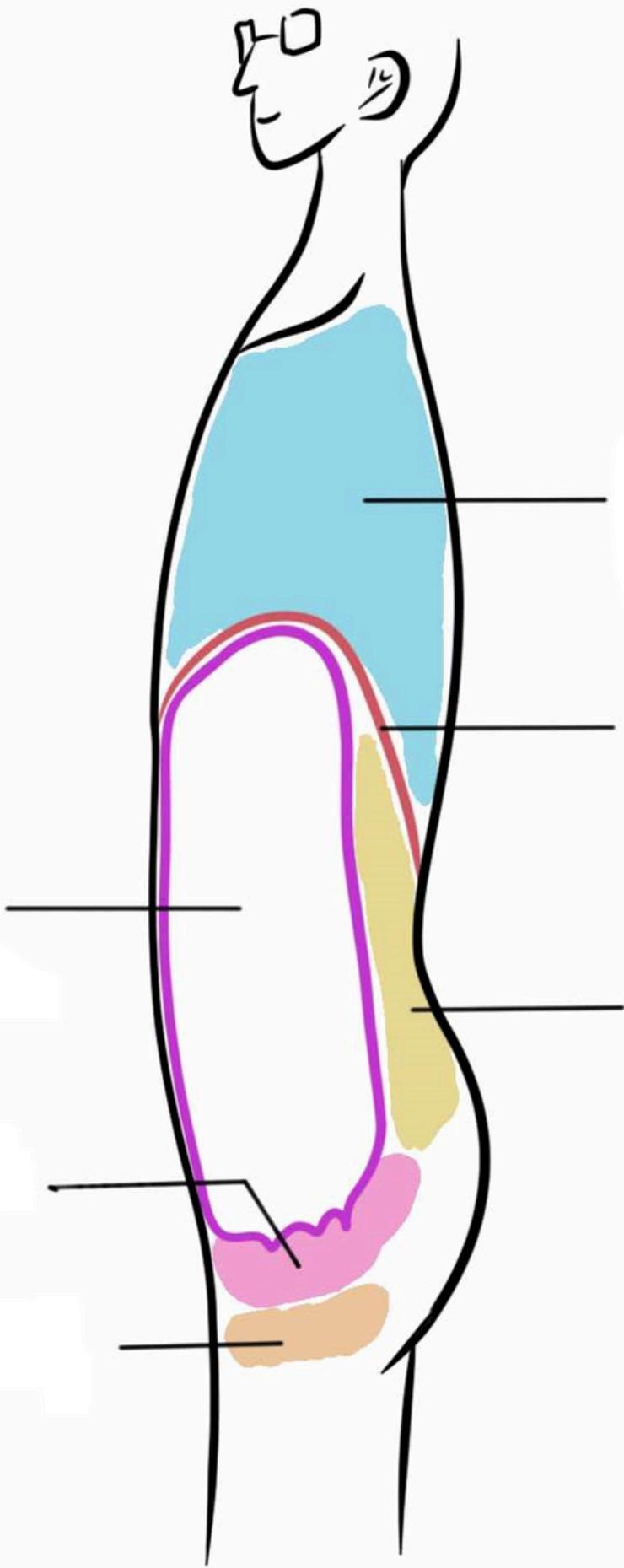

COUPE SAGITTALE DE LA DIVISION DU TRONC



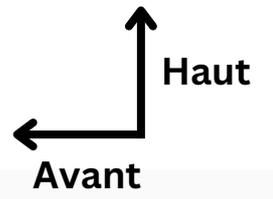

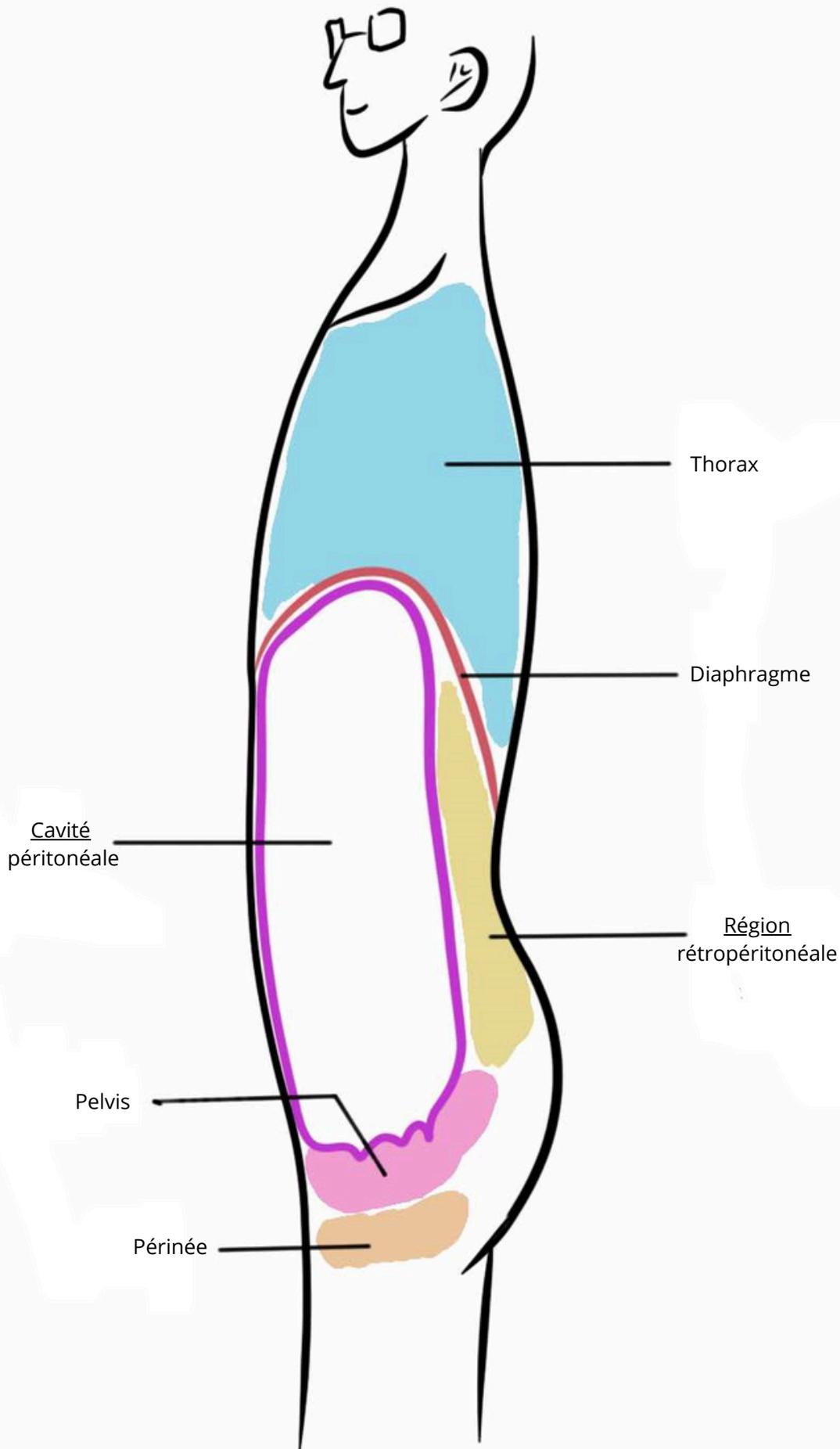

COUPE DE LA



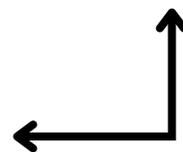

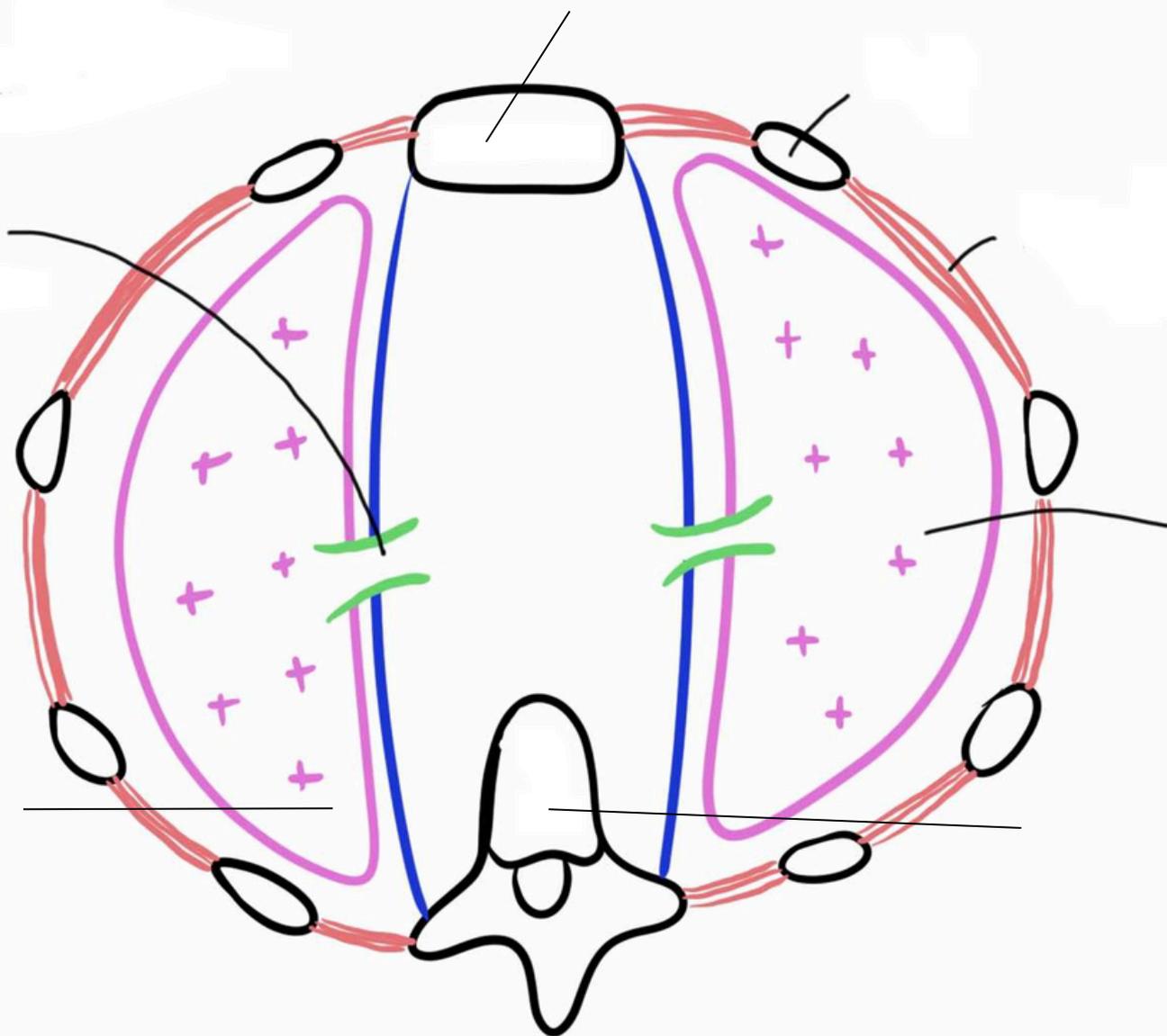

COUPE AXIALE DE LA DIVISION DU THORAX



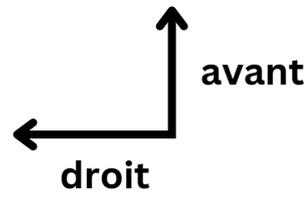

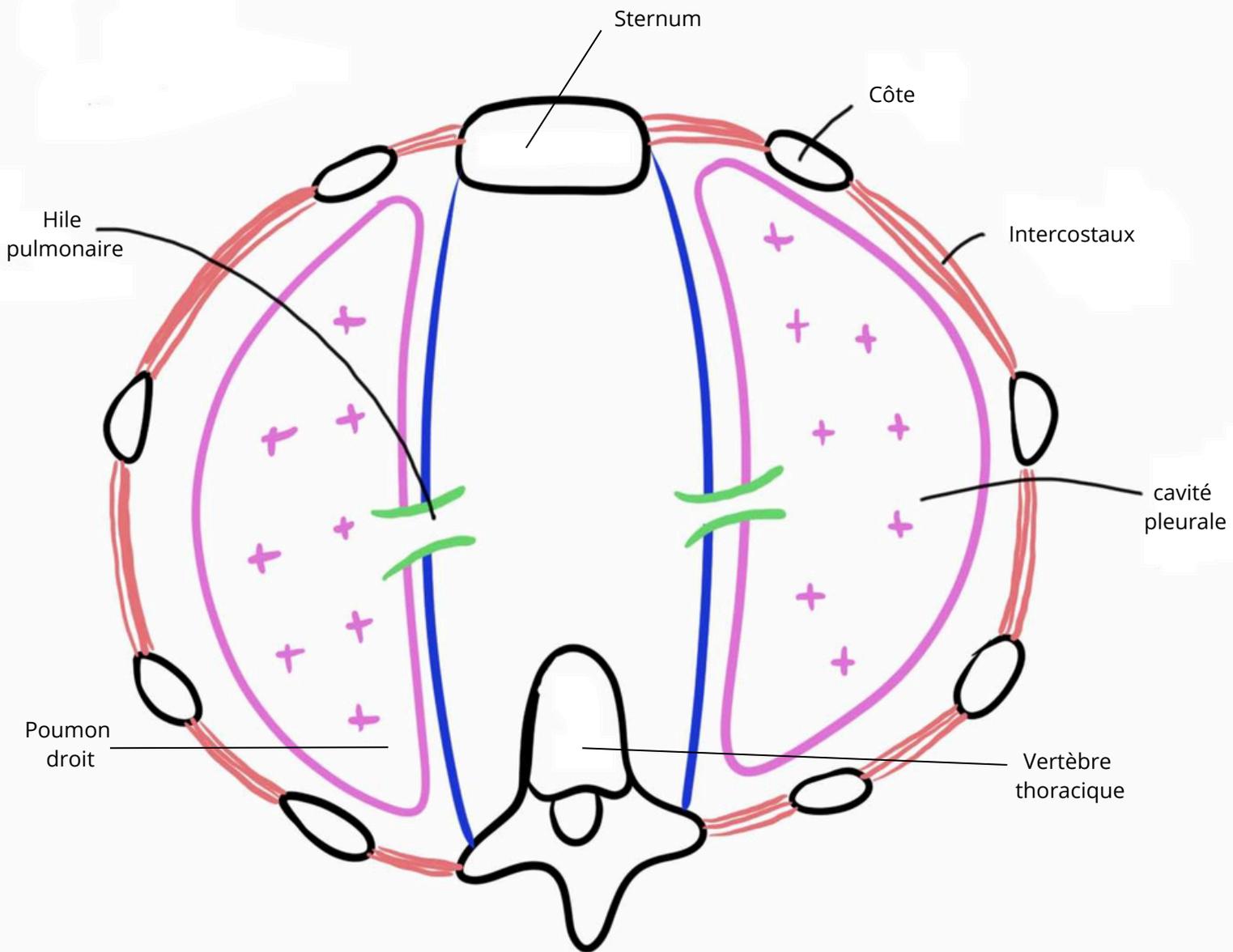

COUPE DE LA



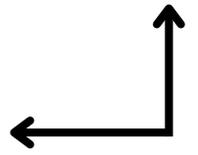

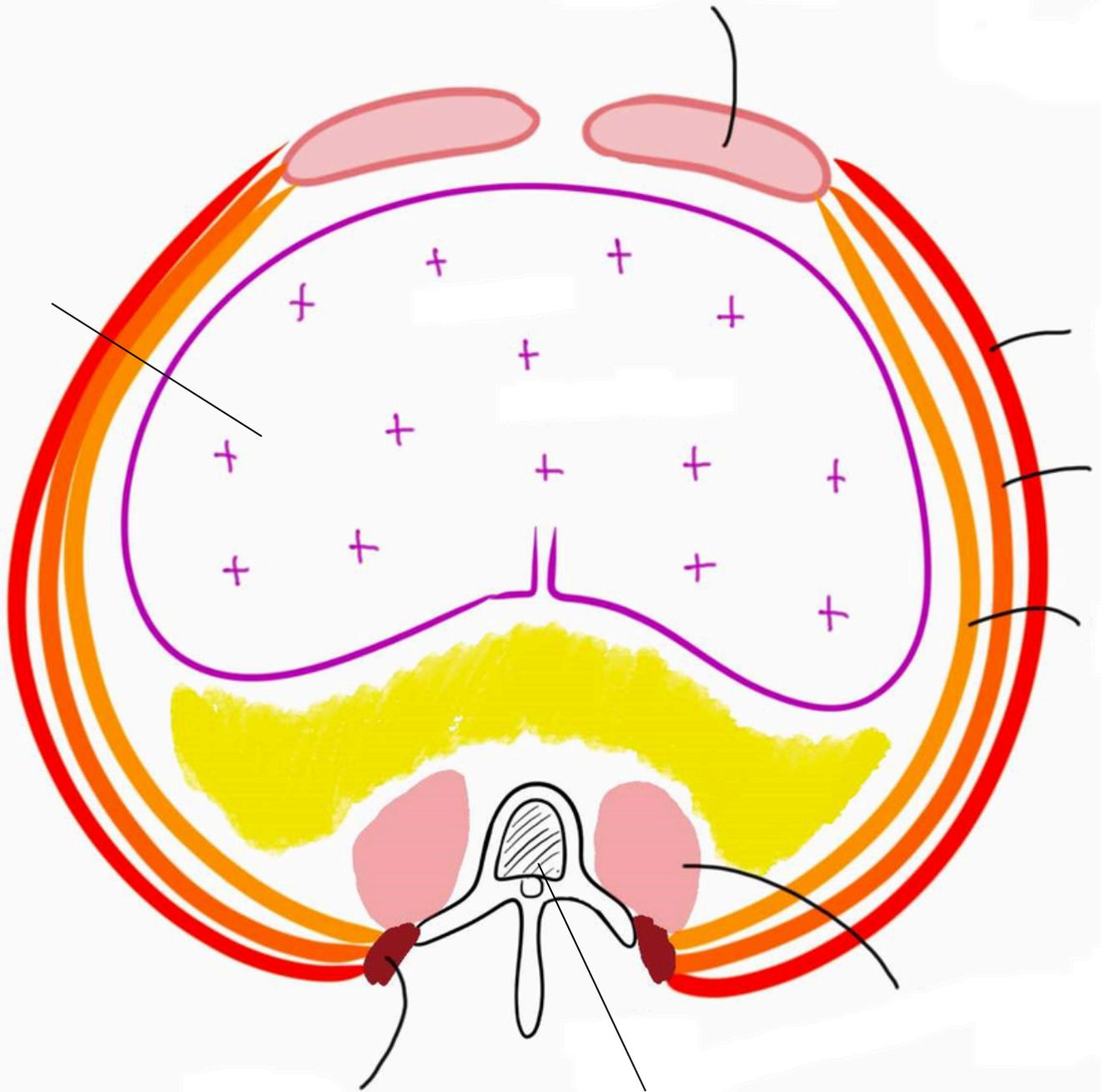

COUPE AXIALE DE LA DIVISION DE L'ABDOMEN



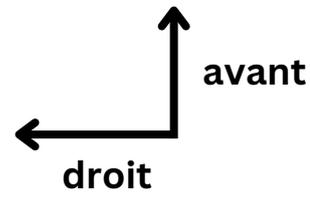

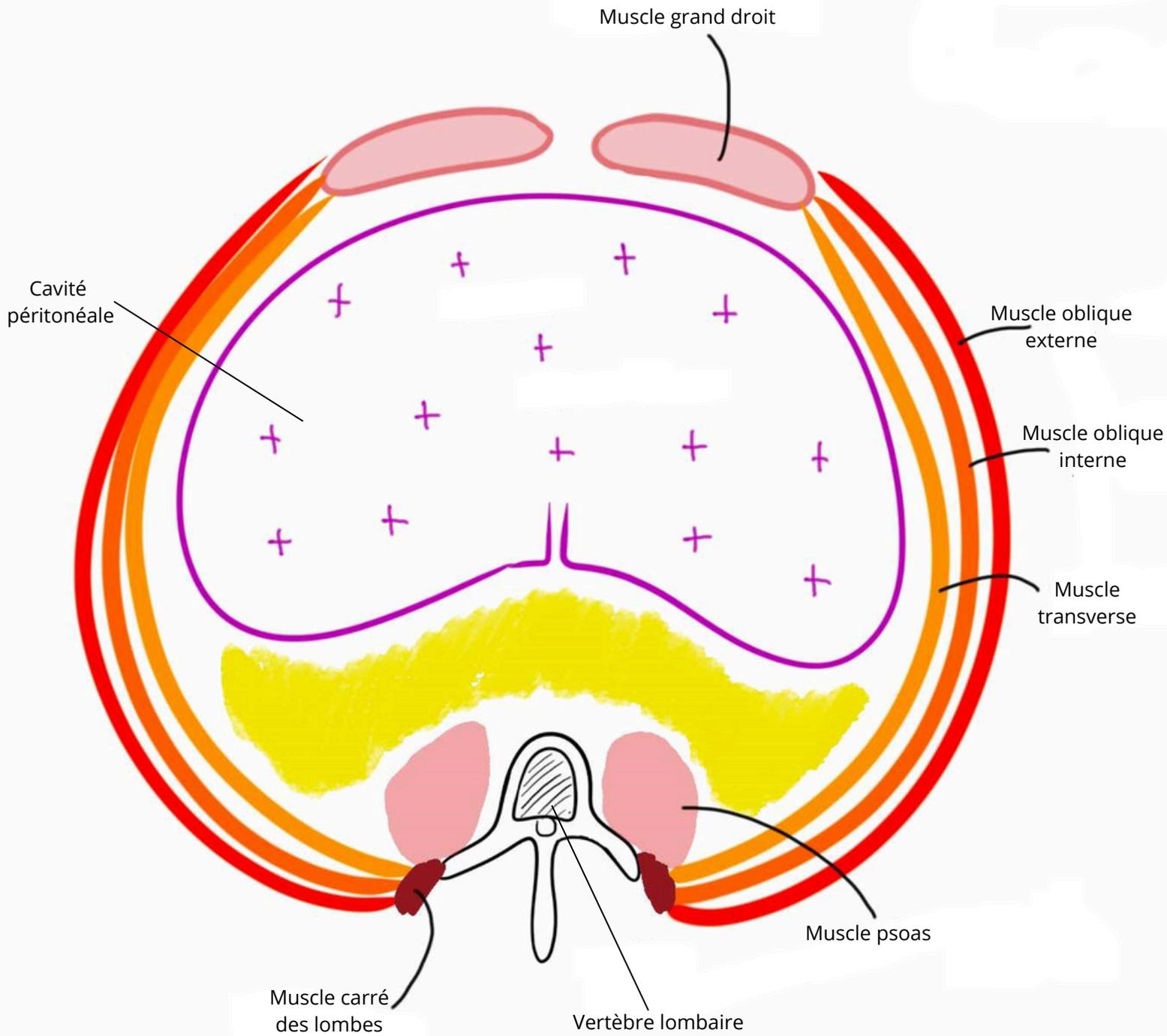

VUE.....DU.....



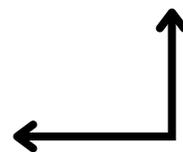

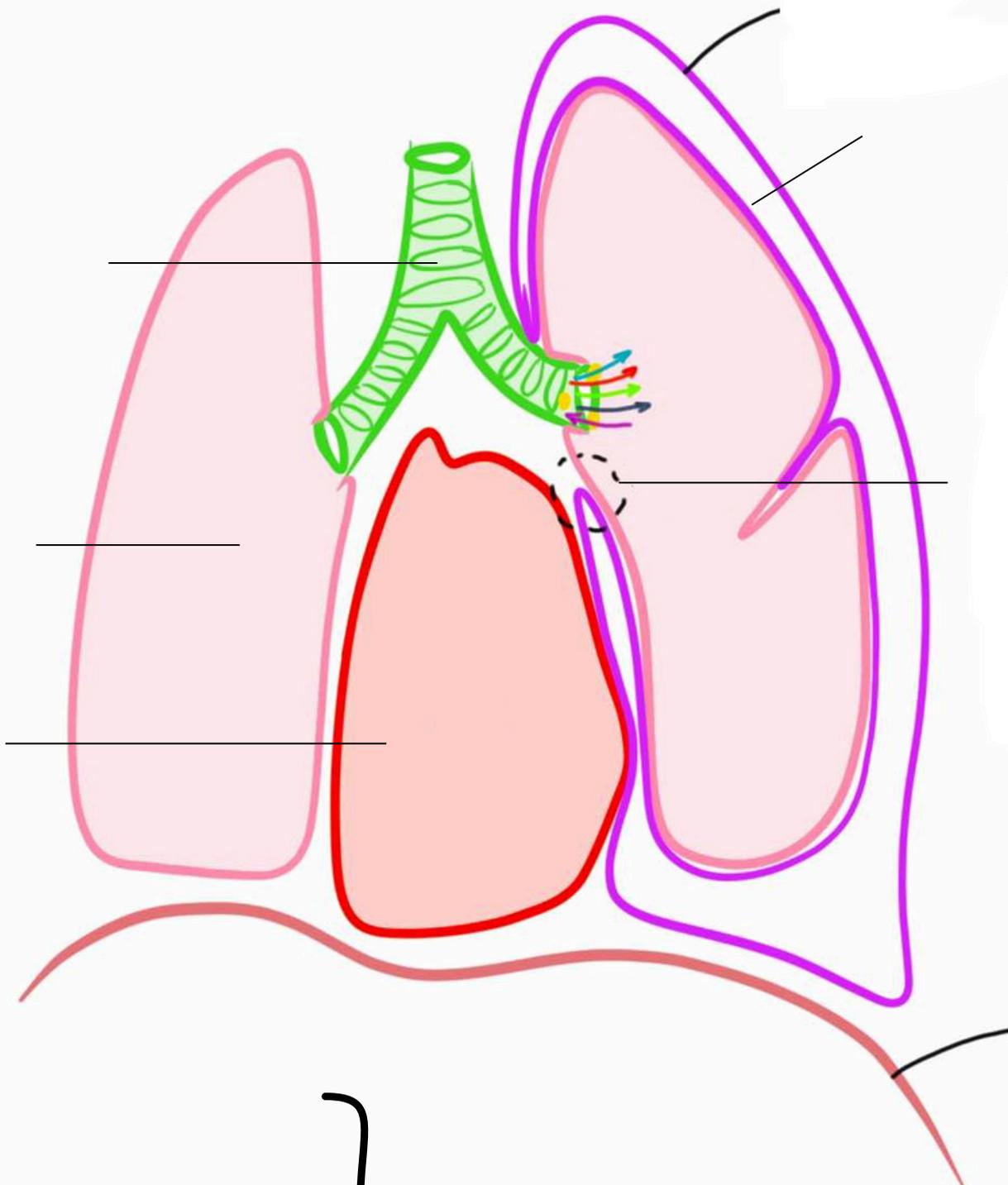

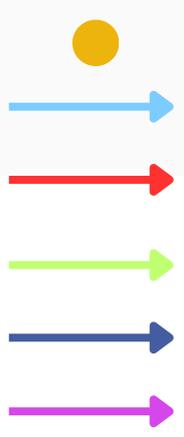

VUE ANTERIEURE DU THORAX



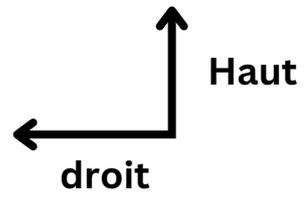

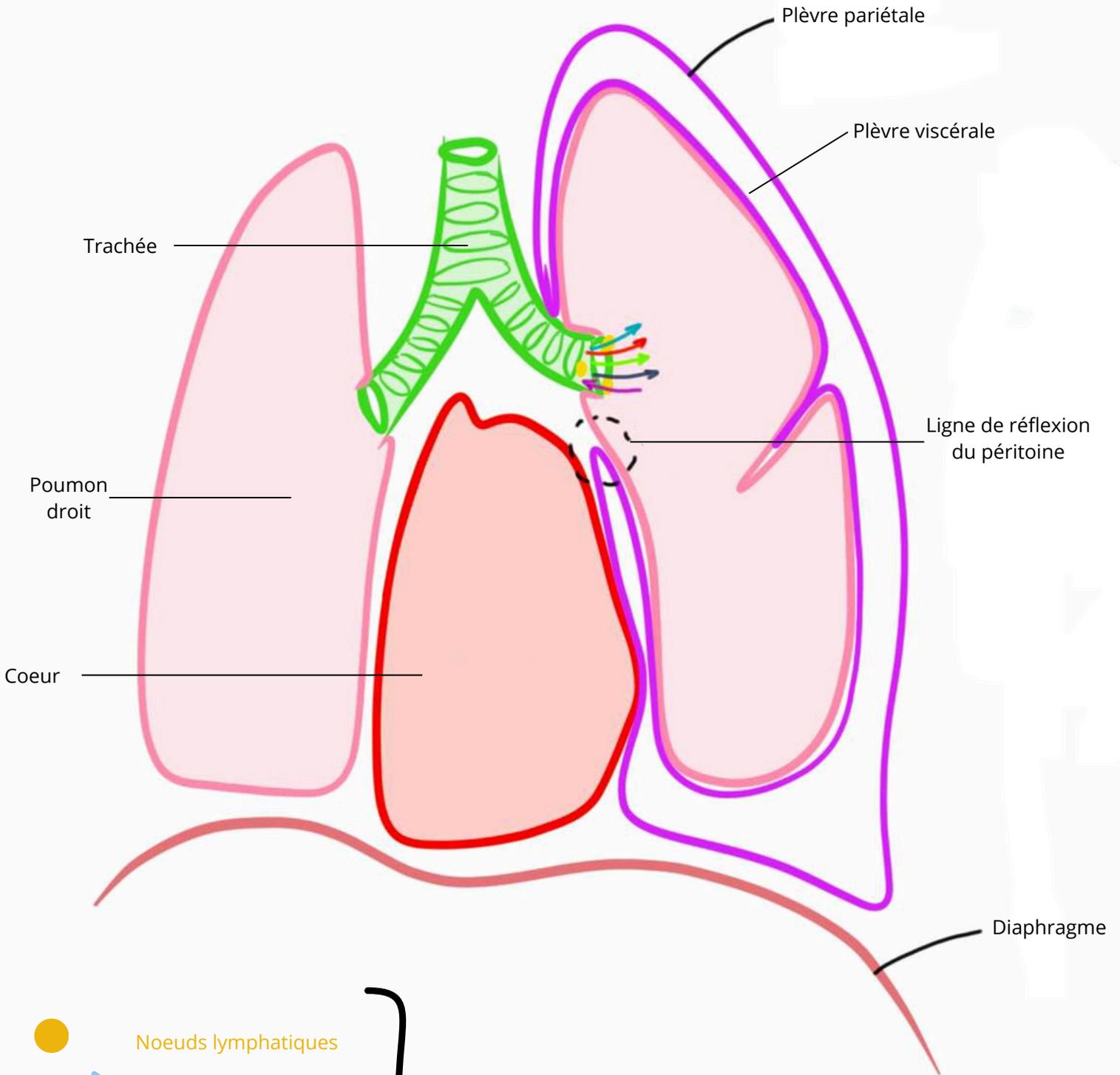

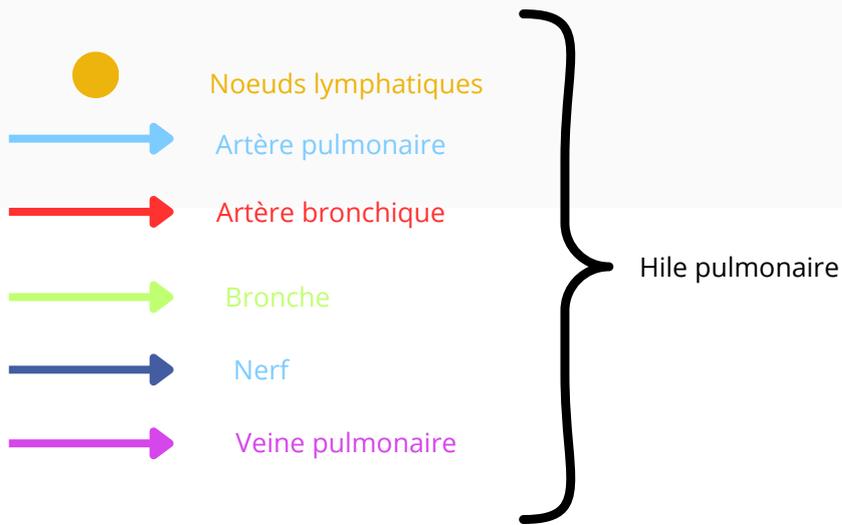

VUE DE LA



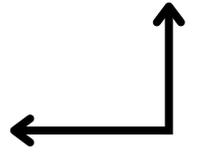

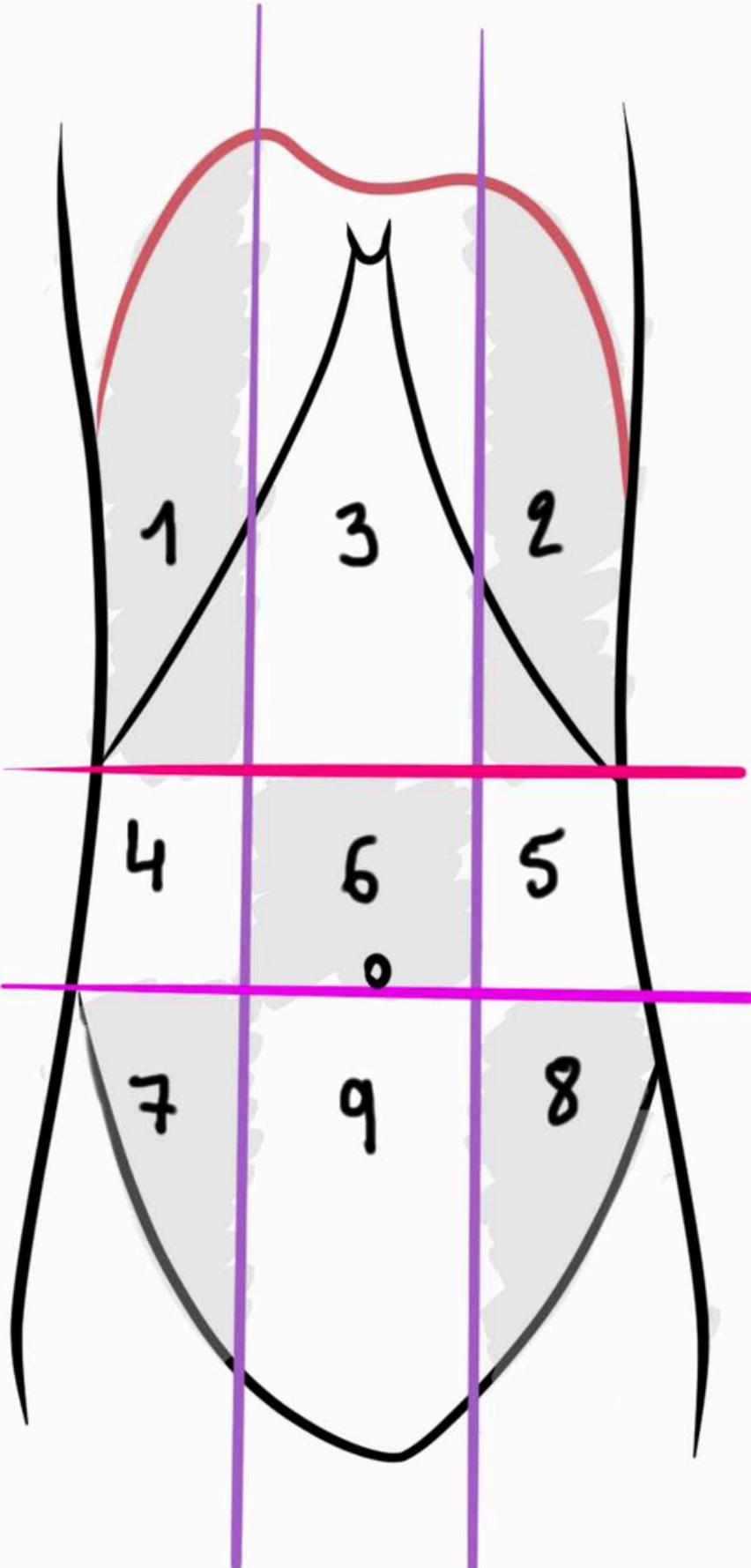

- 1.
- 2.
- 3.

- 4.
- 5.
- 6.

- 7.
- 8.
- 9.



VUE ANTERIEURE DE LA DIVISION DE LA CAVITE
ABDOMINALE



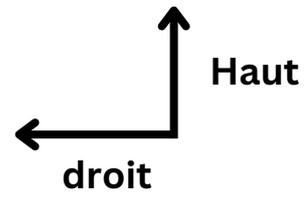

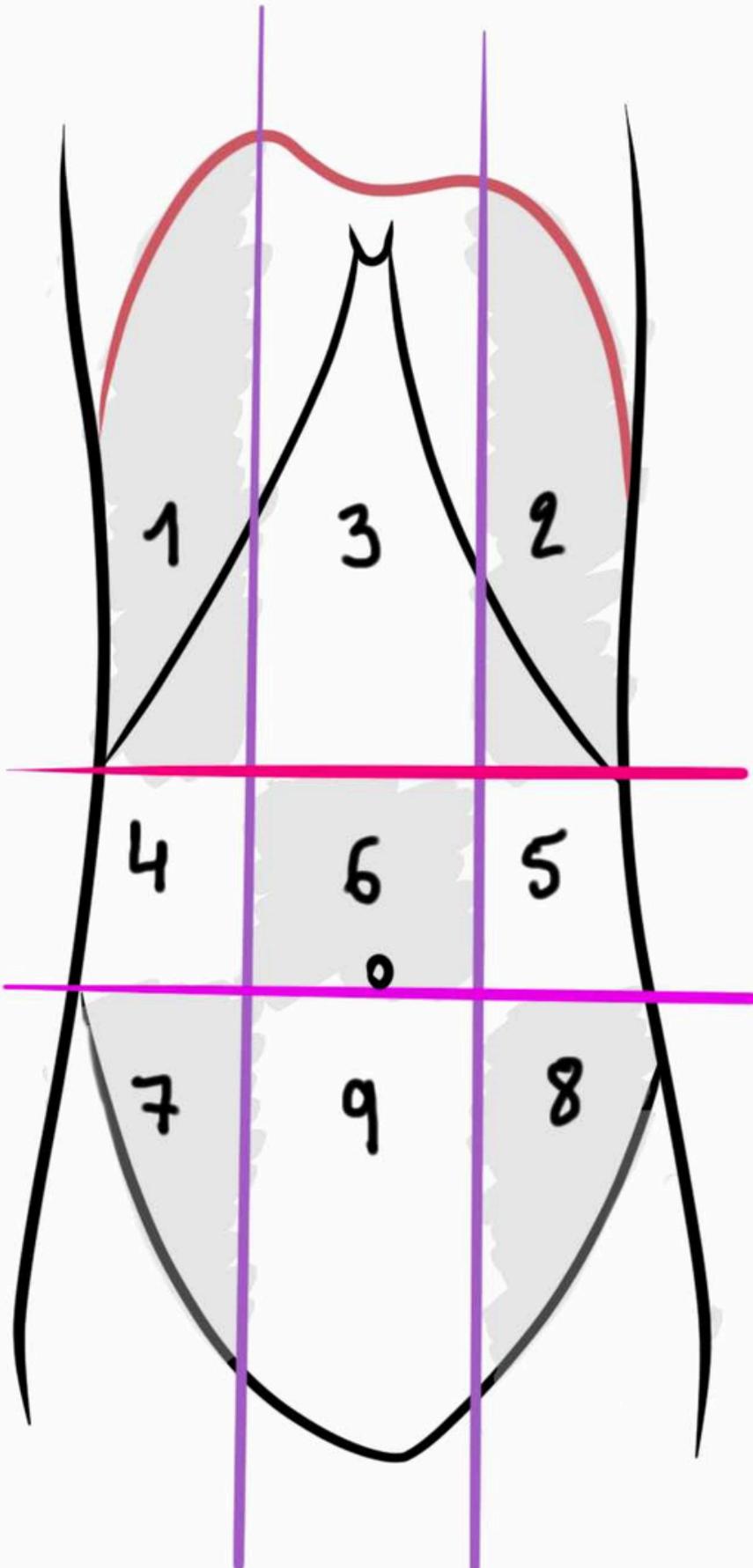

- 1. Hypochondre droit
- 2. Hypochondre gauche
- 3. Région épigastrique

Ligne subcostale

- 4. Flan droit
- 5. Flan gauche
- 6. Région périombilicale

Ligne interépineuse

- 7. Fosse iliaque droite
- 8. Fosse iliaque gauche
- 9. Région hypogastrique

Ligne médioclaviculaire

VUE.....DES.....



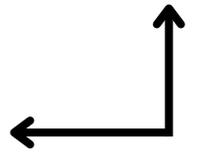

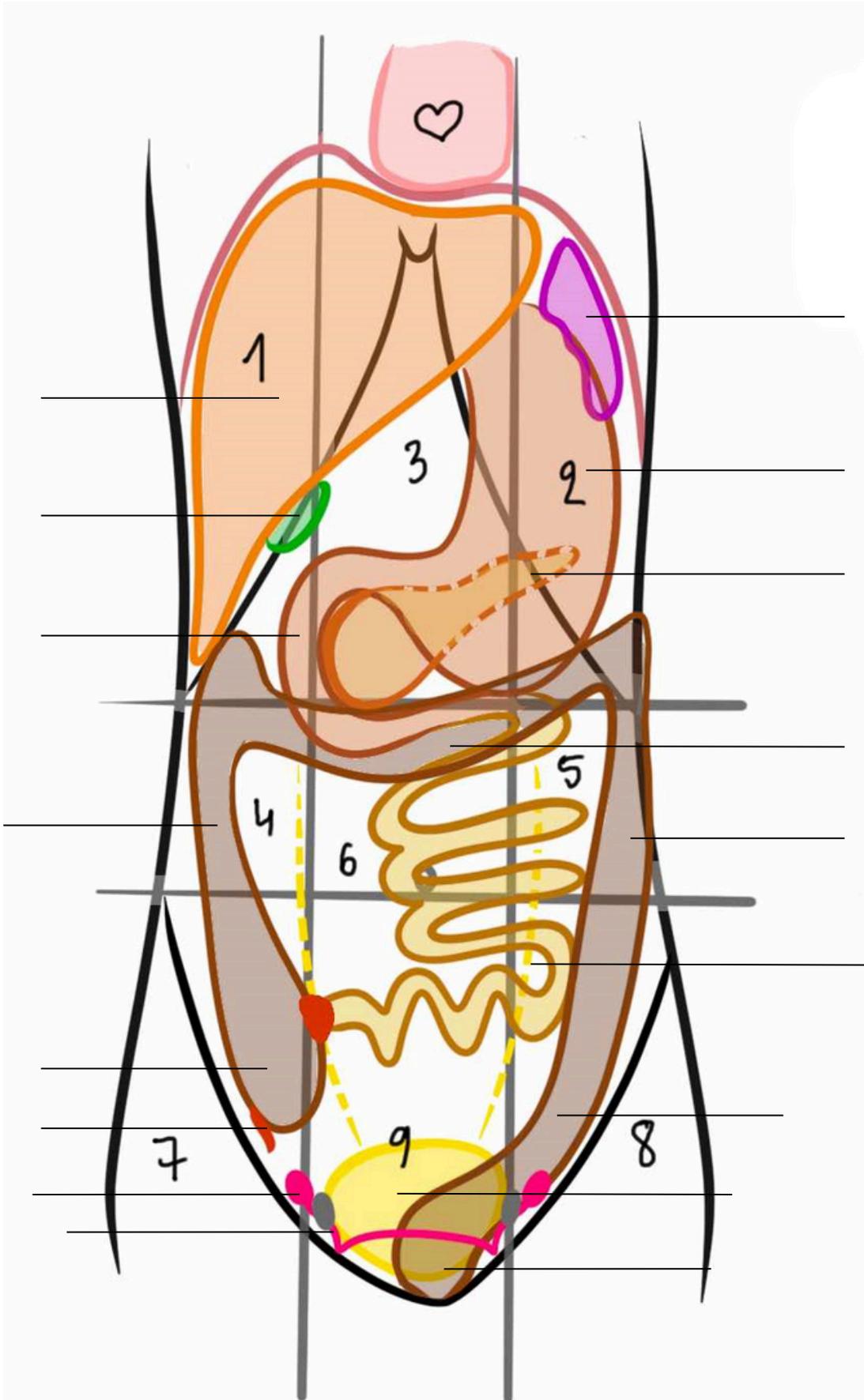

VUE ANTERIEURE DES ORGANES SELON LA DIVISION DE LA CAVITE ABDOMINALE



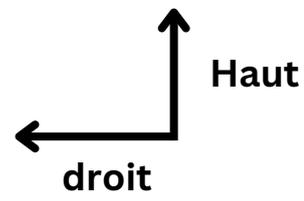

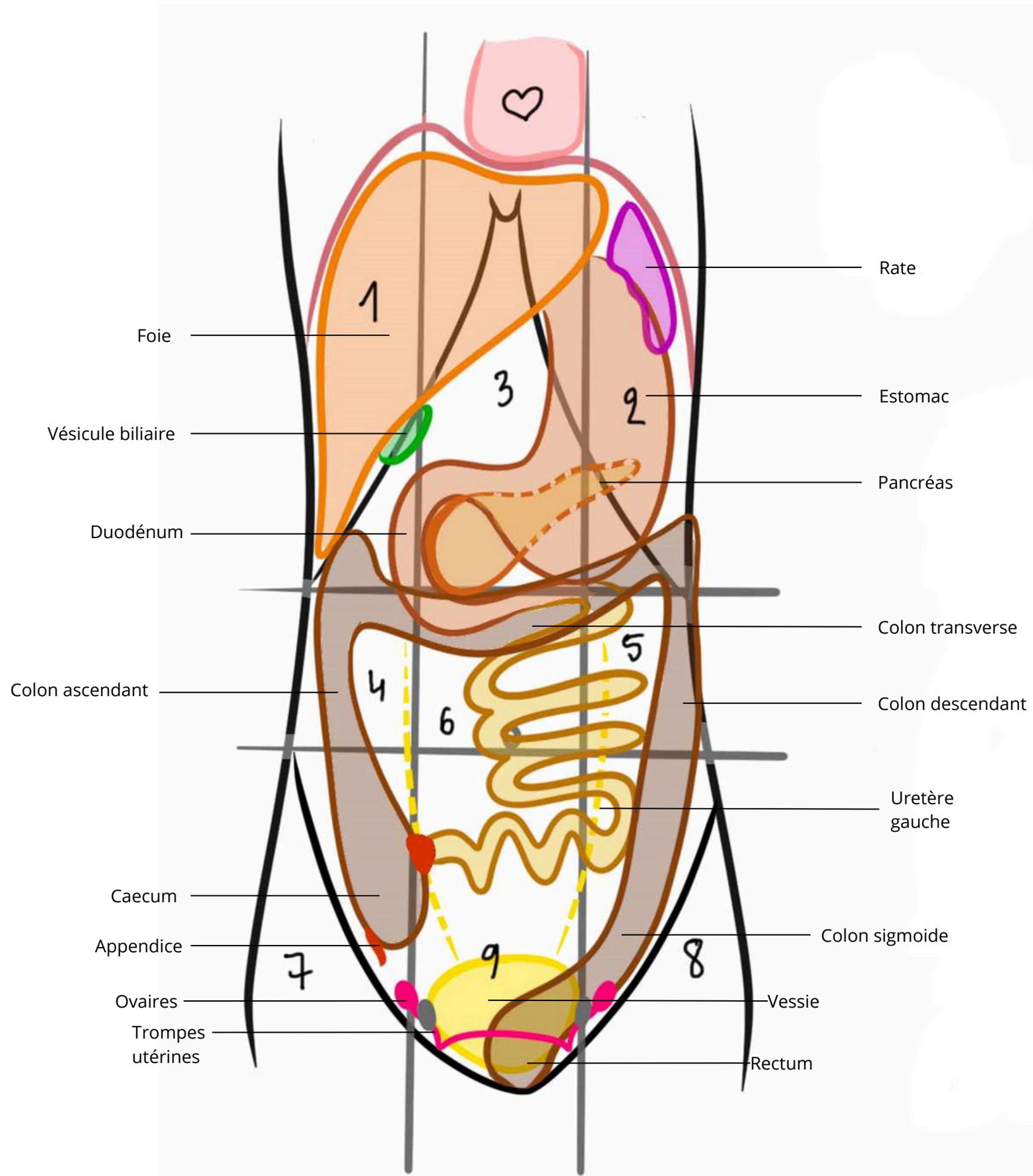

VUE DE LA



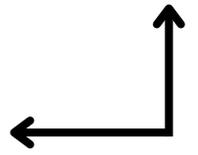

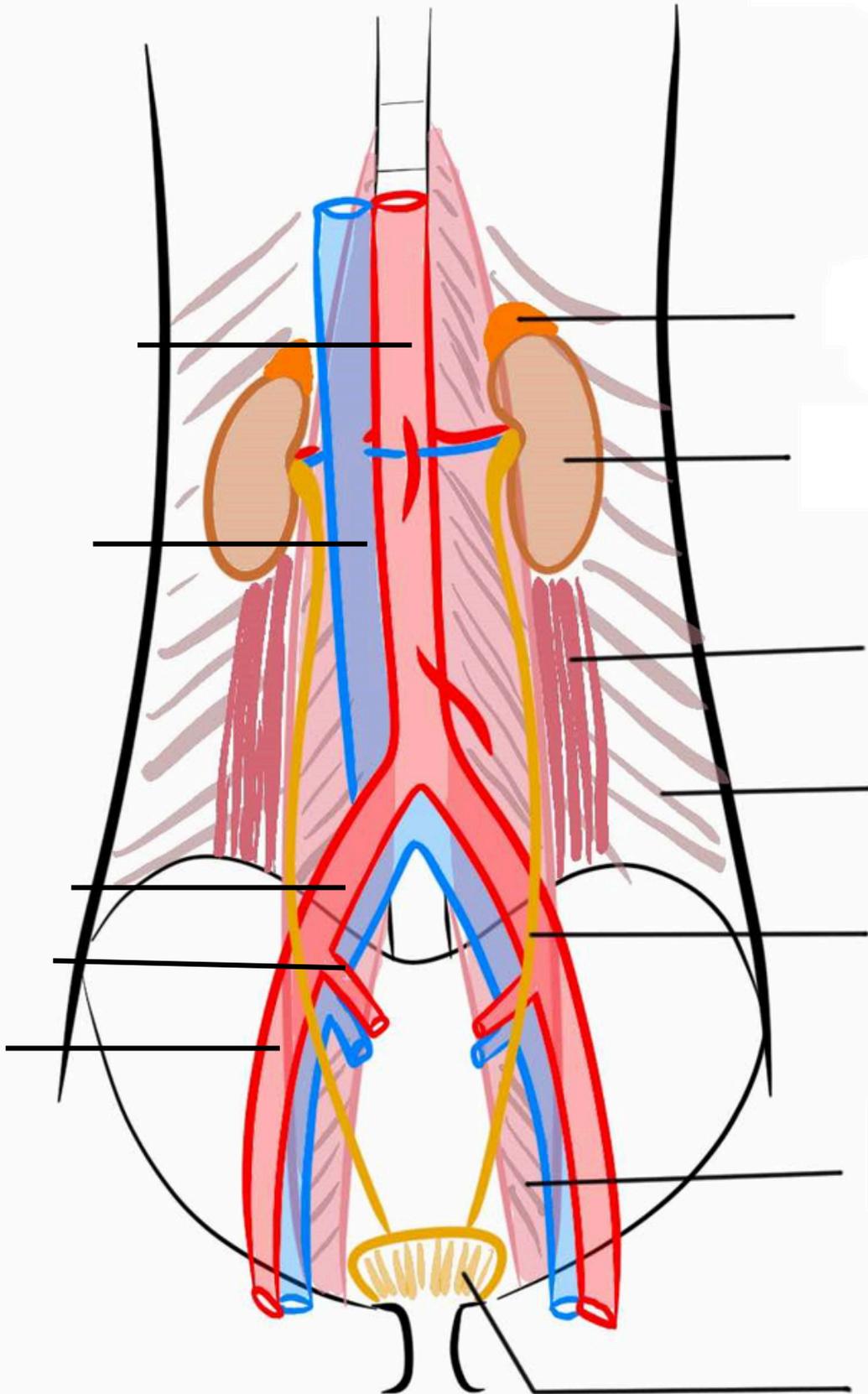

VUE ANTERIEURE DE LA REGION RETROPERITONEALE





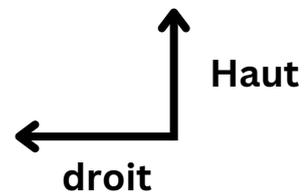

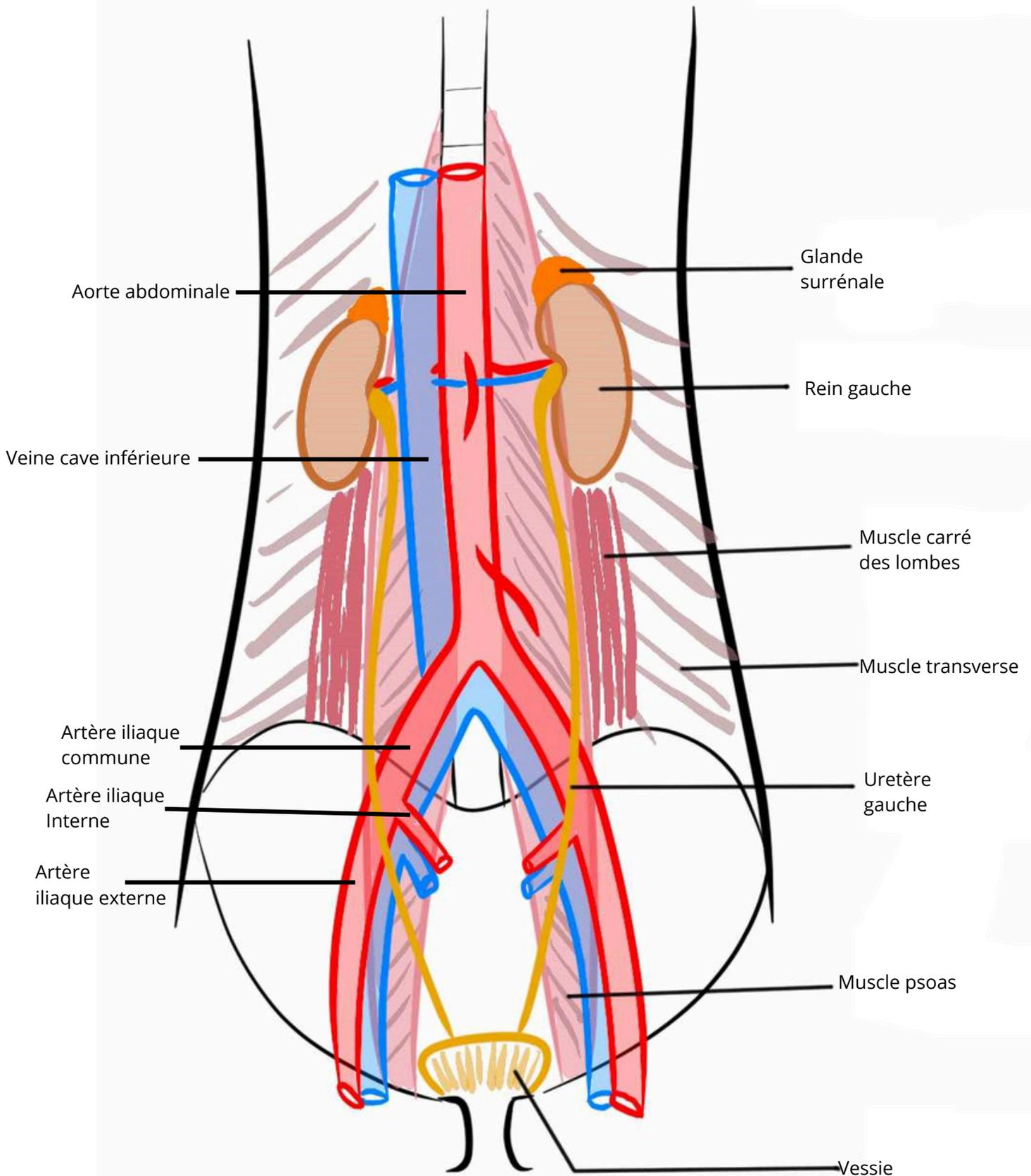

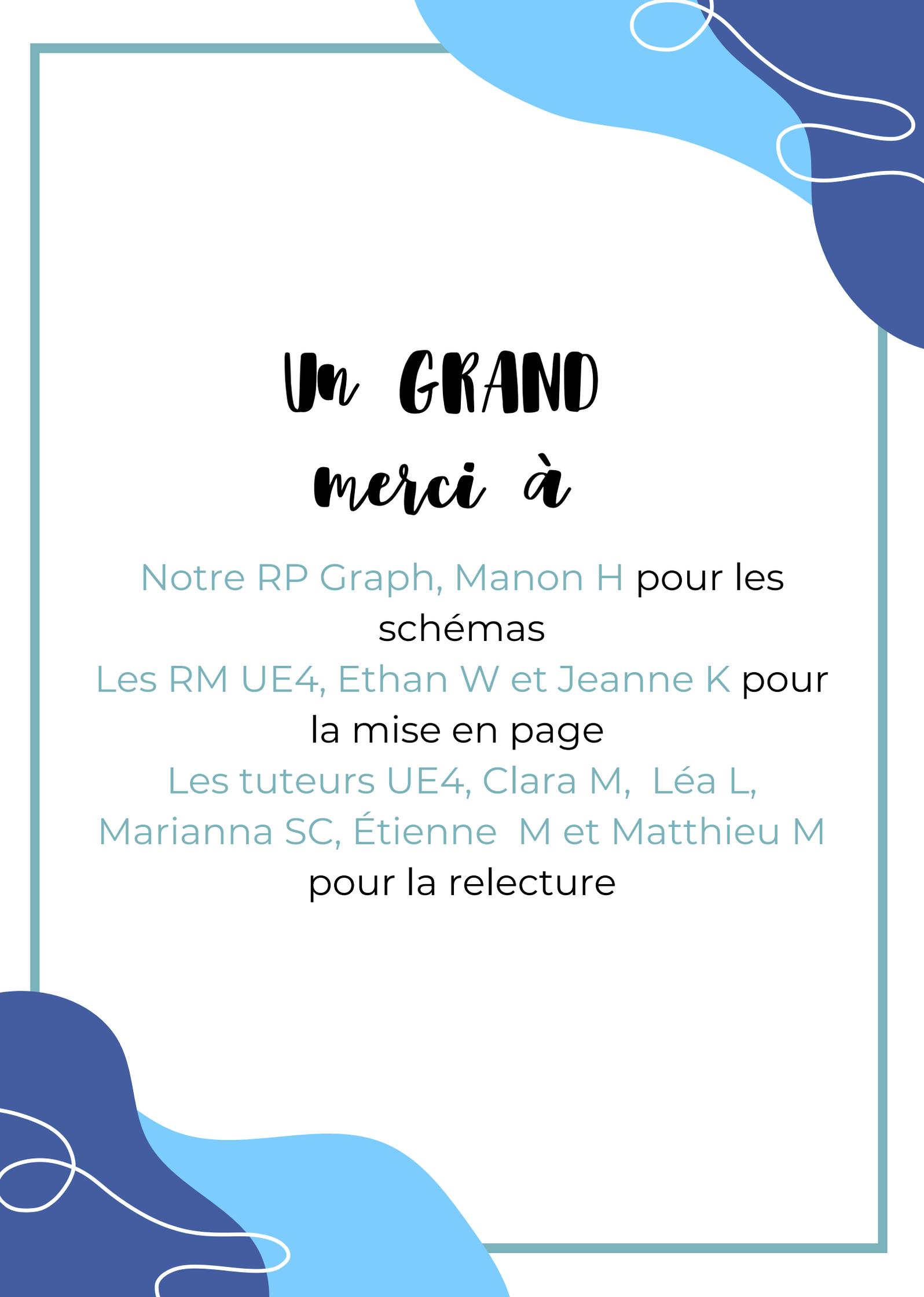

Un GRAND
merci à

Notre RP Graph, Manon H pour les
schémas

Les RM UE4, Ethan W et Jeanne K pour
la mise en page

Les tuteurs UE4, Clara M, Léa L,
Marianna SC, Étienne M et Matthieu M
pour la relecture