Carnet d'Anatomie

Petit Bassin



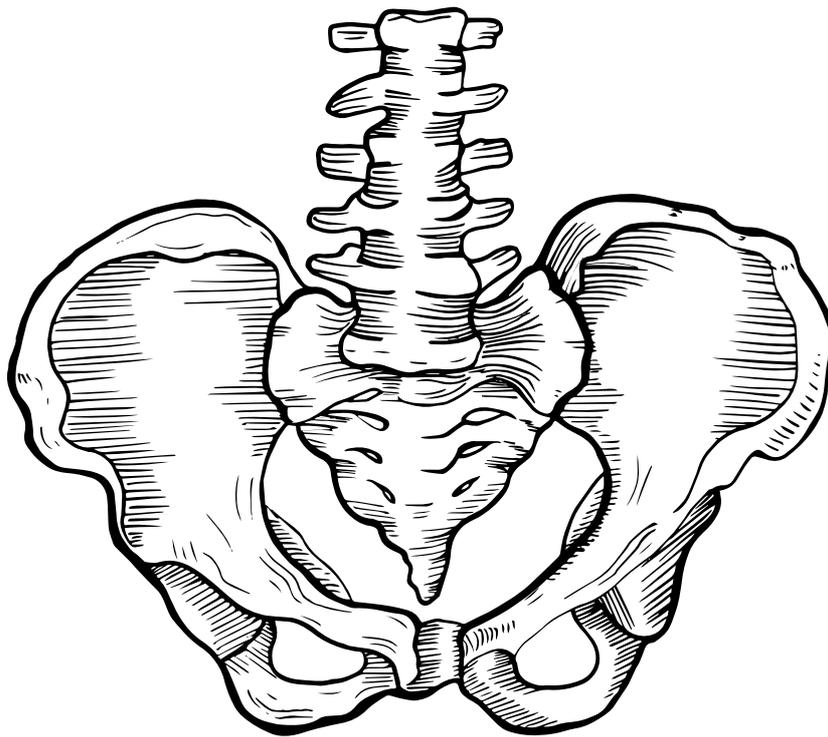

Sommaire:

- VUE GYNÉCOLOGIQUE DU PÉRINÉE (p3)
 - VUE GYNÉCOLOGIQUE DU PÉRINÉE (p5)
 - VUE FRONTALE DES OS DU PETIT BASSIN (p7)
 - VUE GYNÉCOLOGIQUE DU PÉRINÉE (MUSCLES ET CORPS ÉRECTILES) (p9)
 - VUE FRONTALE DE LA SCARPA (p11)
 - VUE GYNÉCOLOGIQUE (p13)
 - VUE ANTÉRO-SUPÉRIEUR DU BASSIN (p15)
 - VUE INFÉRIEURE D'UNE VERTÈBRE (p17)
 - VUE MÉDIALE DE LA MORPHOLOGIE DU VAGIN (p19)
 - VUE POSTÉRIEURE DE LA PAROI ANTÉRIEURE DU VAGIN (p21)
 - COUPE DE LA CLOISON RECTO-VAGINAL (p23)
 - VUE ANTÉRIEURE DE L'UTÉRUS (p25)
 - DIFFÉRENTES POSITIONS DE L'UTÉRUS (p27)
 - MORPHOLOGIE EXTERNE DES TROMPES (p29)
 - MORPHOLOGIE INTERNE DES TROMPES (p31)
 - DIFFÉRENTES POSITIONS DE L'OVAIRE (p33)
 - MORPHOLOGIE INTERNE DE L'OVAIRE (p35)
 - MOYENS DE SUSPENSION DE L'OVAIRE (p37)
 - MOYENS DE FIXITÉ DE L'OVAIRE (p39)
 - VUE POSTÉRIEURE DE LA MIGRATION DES SPERMATOZOÏDES (p41)
 - MORPHOLOGIE EXTERNE DE LA GLANDE MAMMAIRE (p43)
 - MORPHOLOGIE INTERNE DE LA GLANDE MAMMAIRE (p45)
 - VUE ANTÉRIEURE DE LA VASCULARISATION DE LA GLANDE MAMMAIRE (p47)
 - VUE ANTÉRIEURE DES MUSCLES DU THORAX (p49)
 - VUE LATÉRALE DE LA GLANDE MAMMAIRE (p51)
 - VUE LATÉRALE DU PETIT BASSIN MASCULIN (p53)
 - VUE POSTÉRIEURE DE LA VESSIE (p55)
 - VUE FRONTALE DE LA PROSTATE (p57)
 - COUPE FRONTALE DES BOURSES (p59)
 - MORPHOLOGIE INTERNE DU TESTICULE (p61)
 - COUPE SAGITTALE DE LA VERGE (p63)
 - VUE INFÉRIEURE DU PÉNIS (p65)
- 

VUE DU



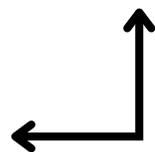

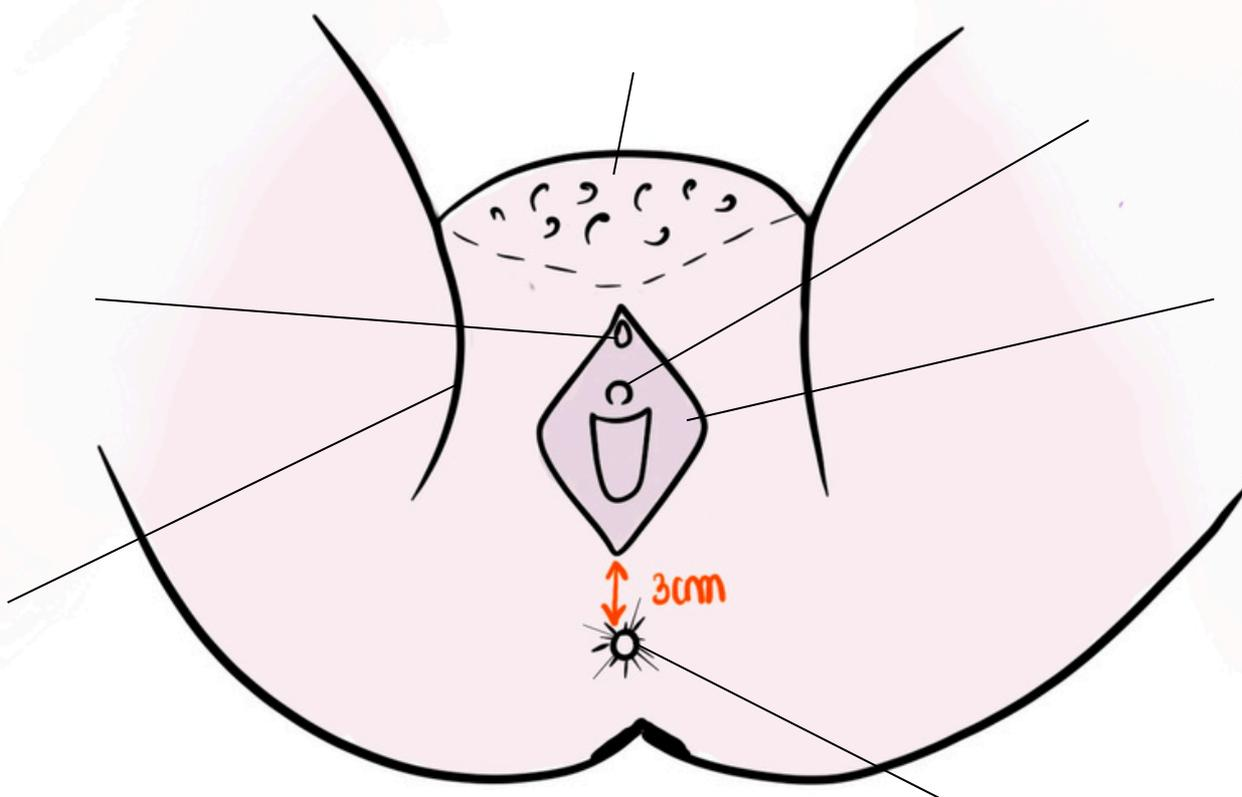

VUE GYNÉCOLOGIQUE DU PÉRINÉE



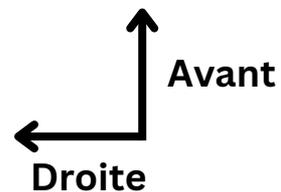

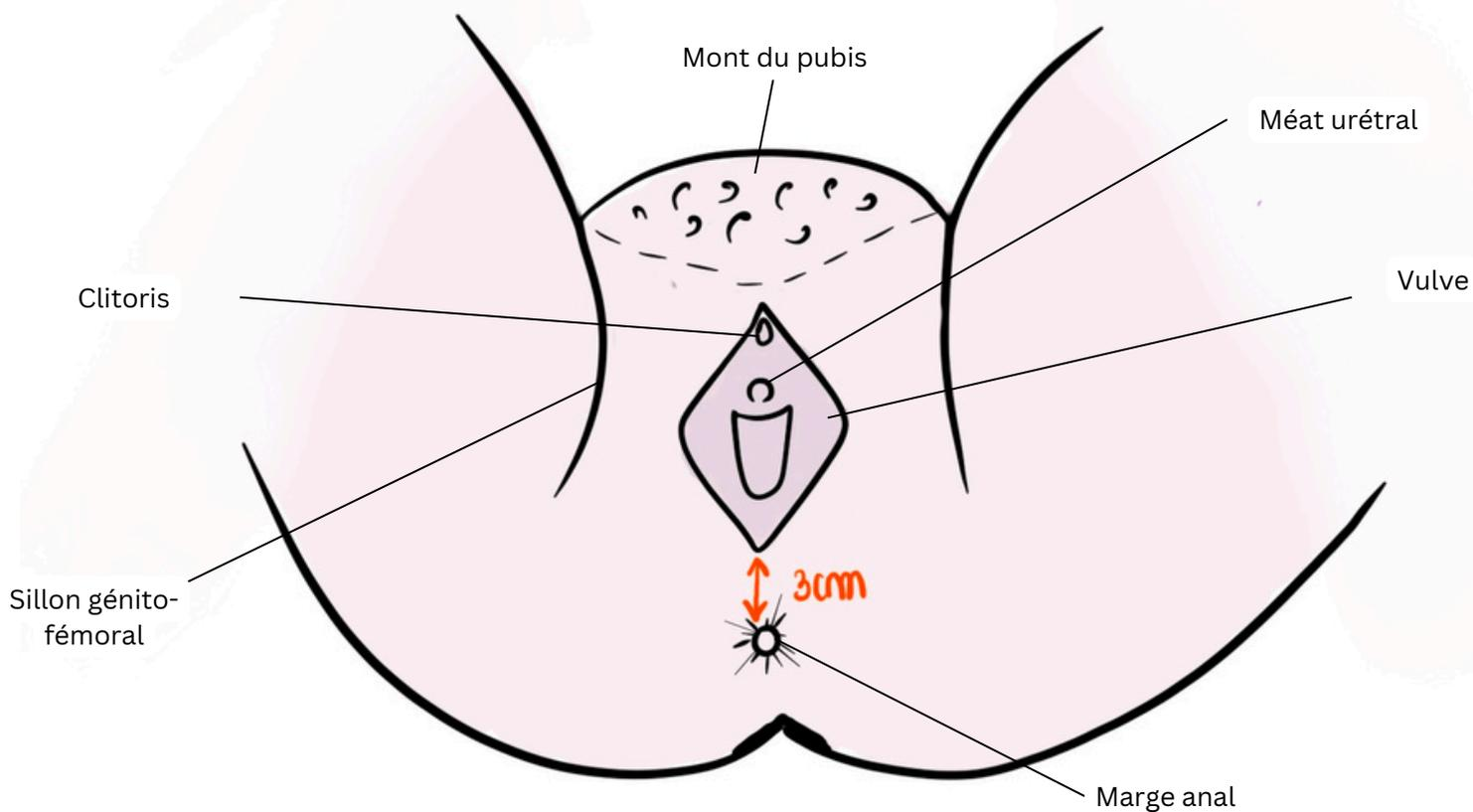

VUE DU



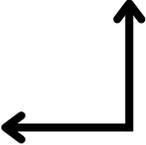

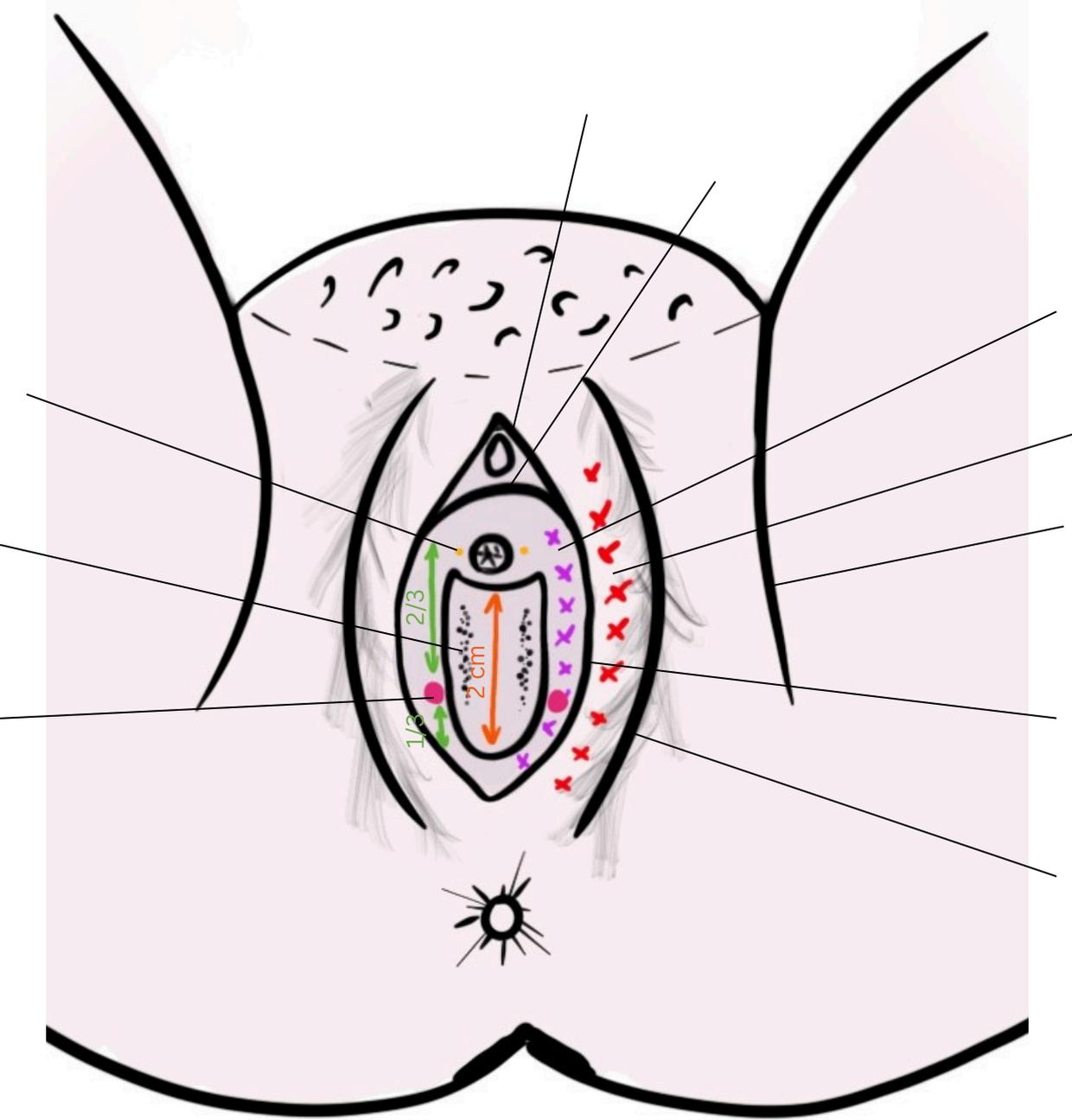

VUE GYNÉCOLOGIQUE DU PÉRINÉE



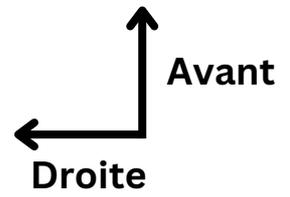

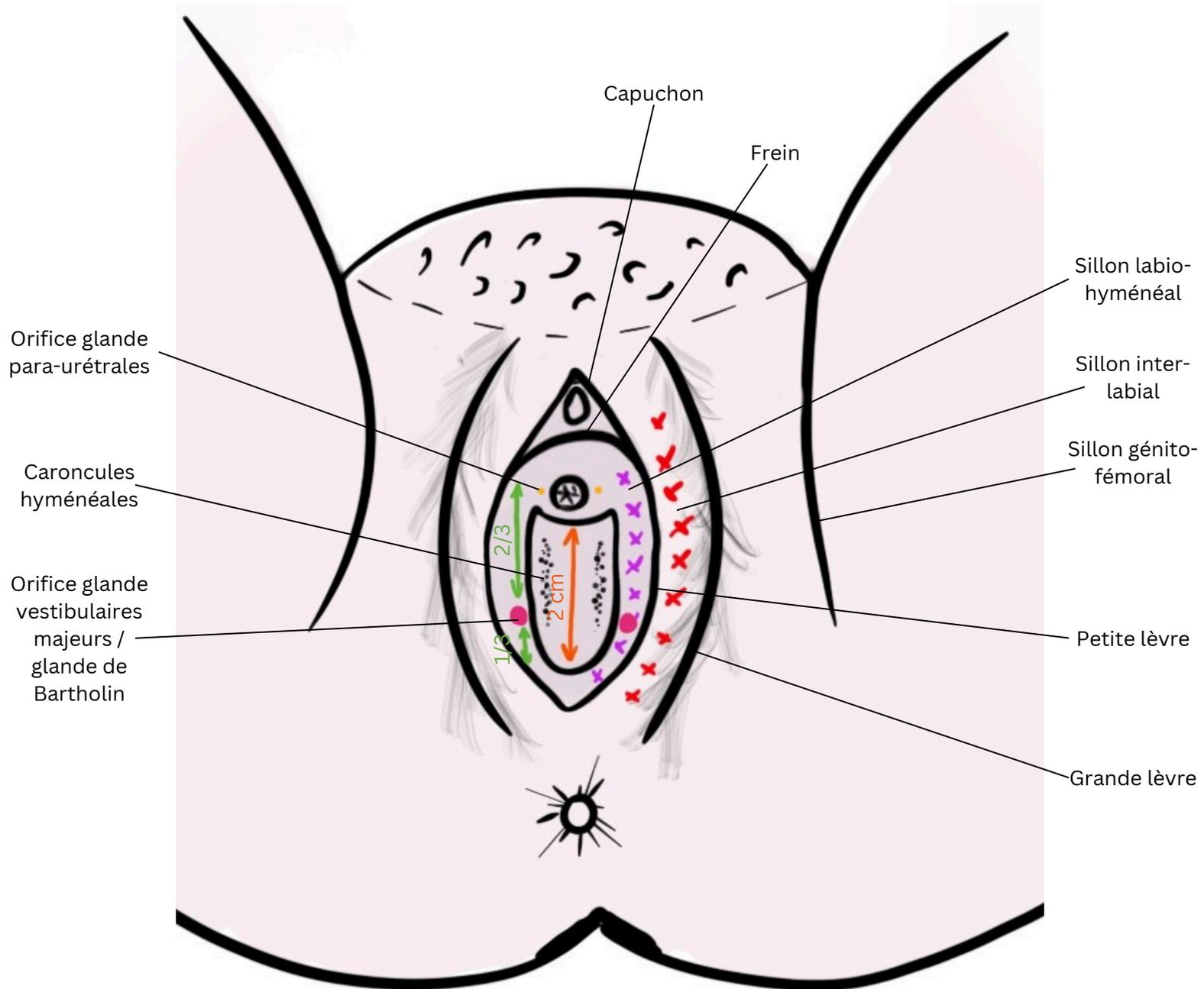

VUEDES



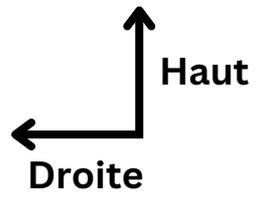

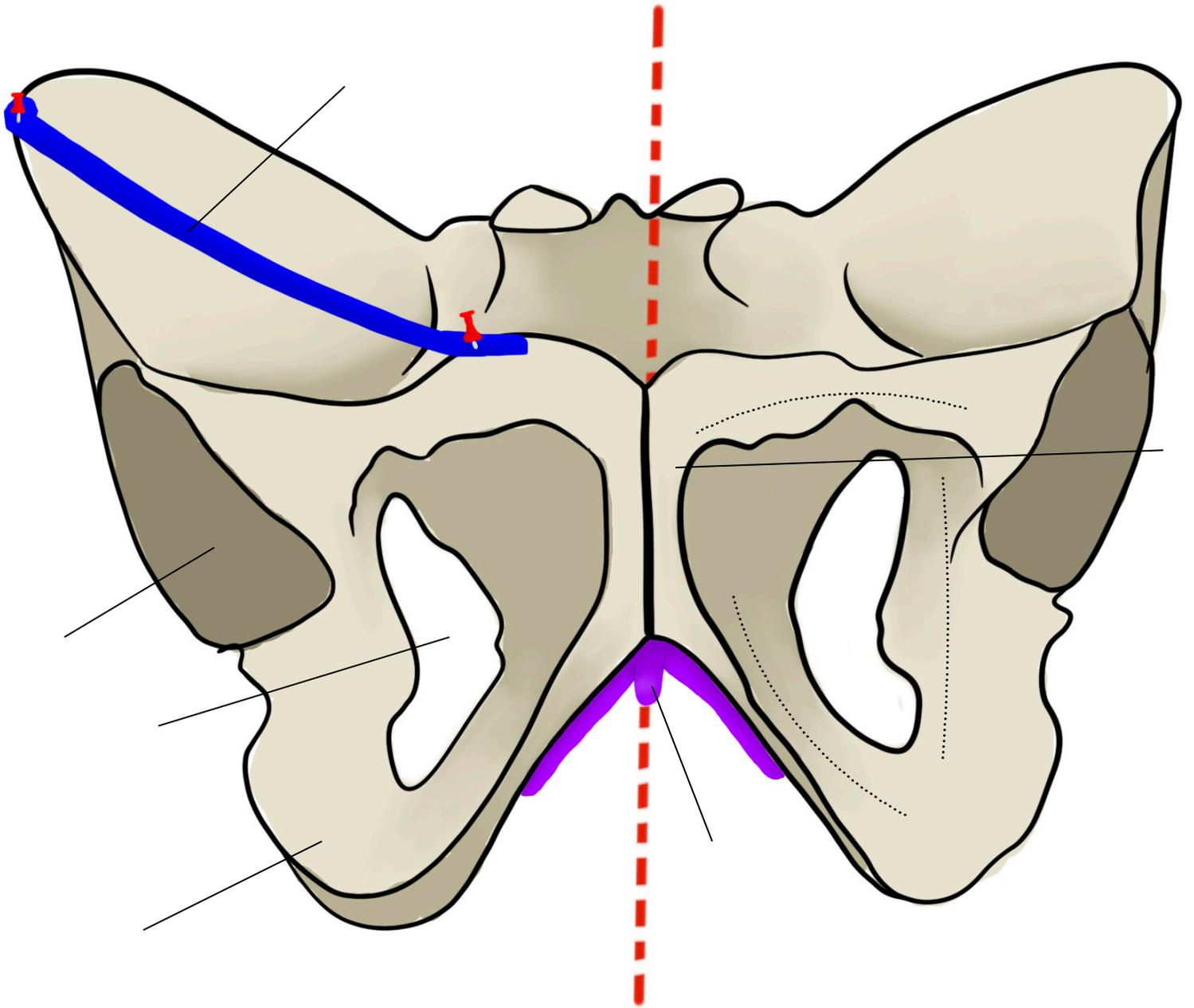

VUE FRONTALE DES OS DU PETIT BASSIN



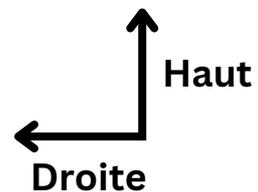

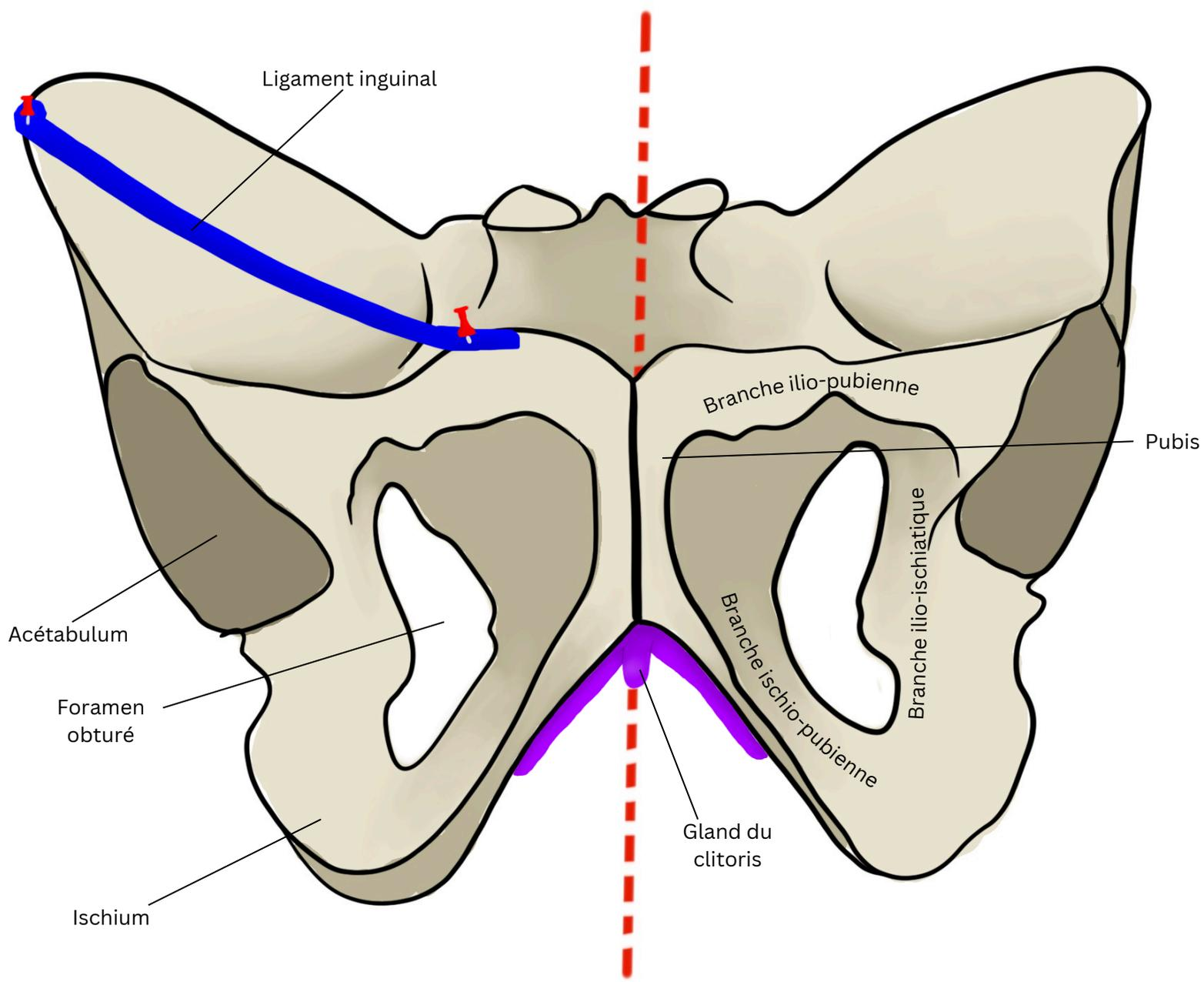

VUE DU PÉRINÉE (..... ET
.....)



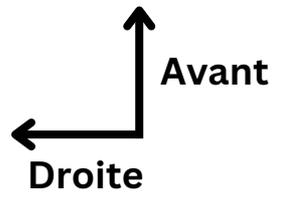

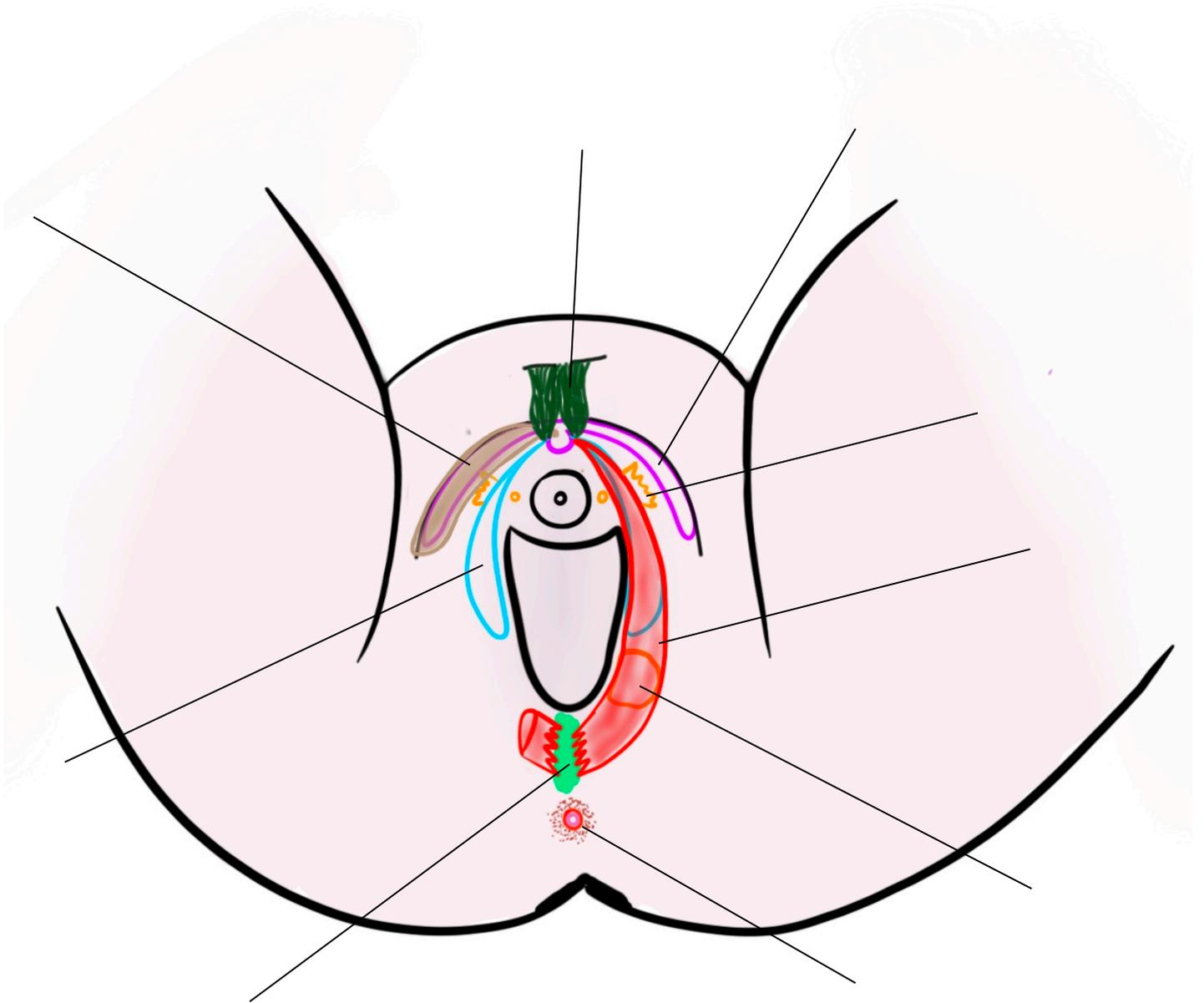

VUE GYNÉCOLOGIQUE DU PÉRINÉE (MUSCLES ET CORPS ÉRECTILES)



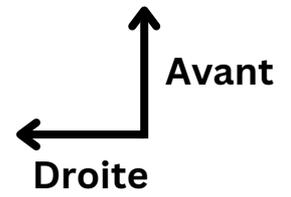

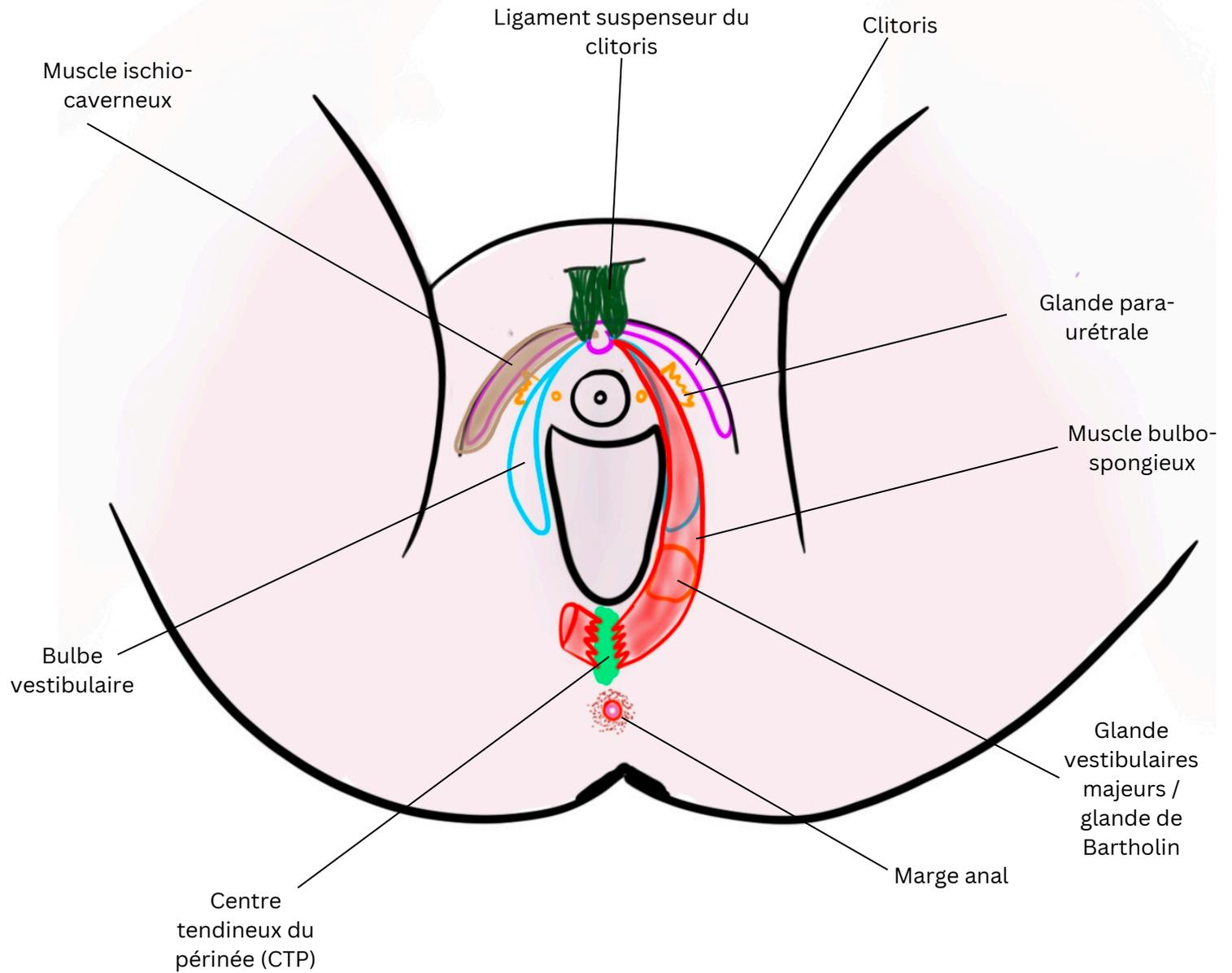

VUEDE LA



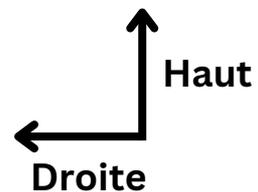

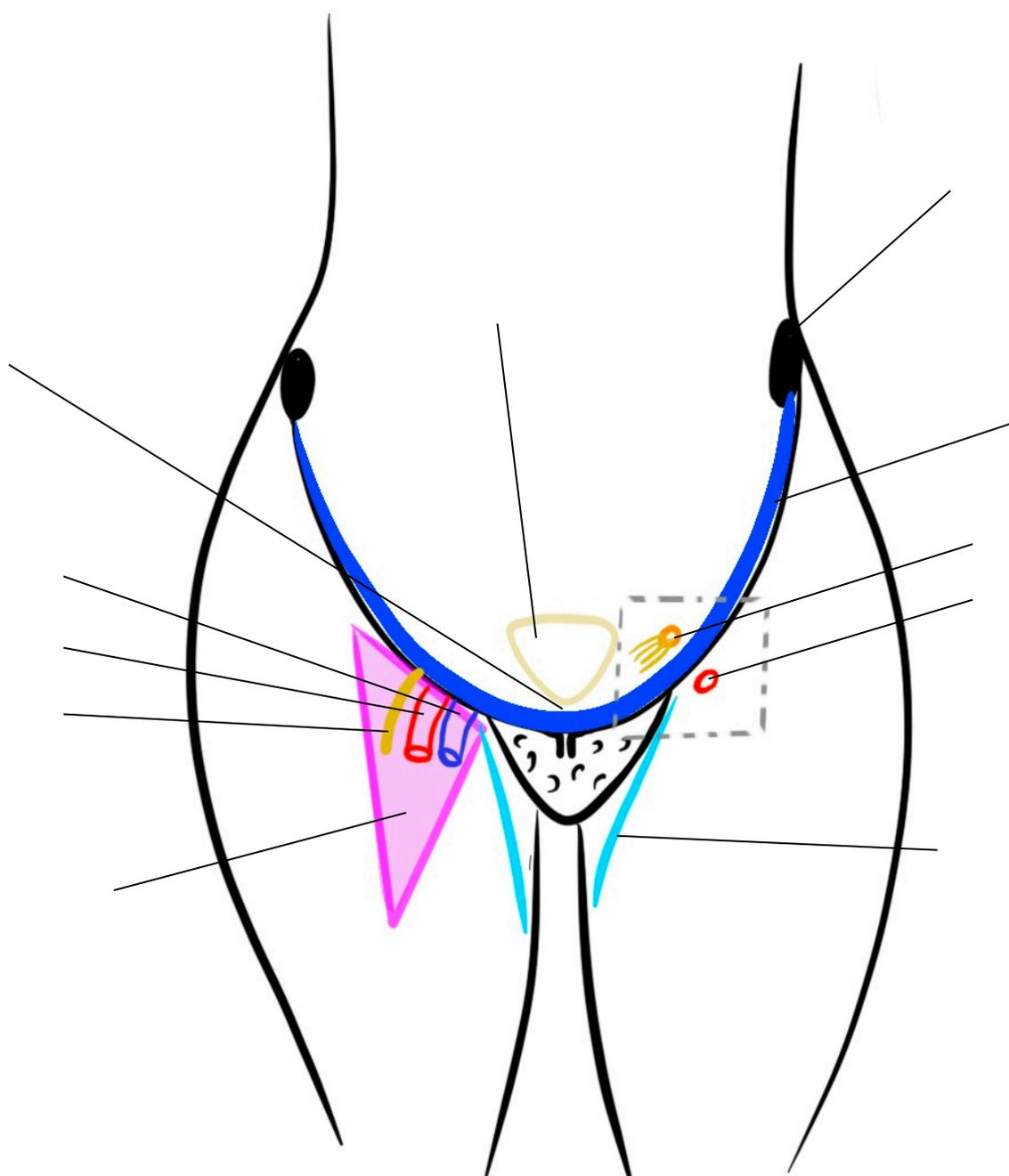

VUE FRONTALE DE LA SCARPA



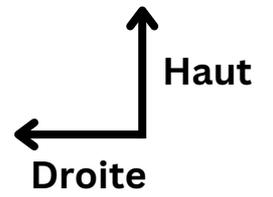

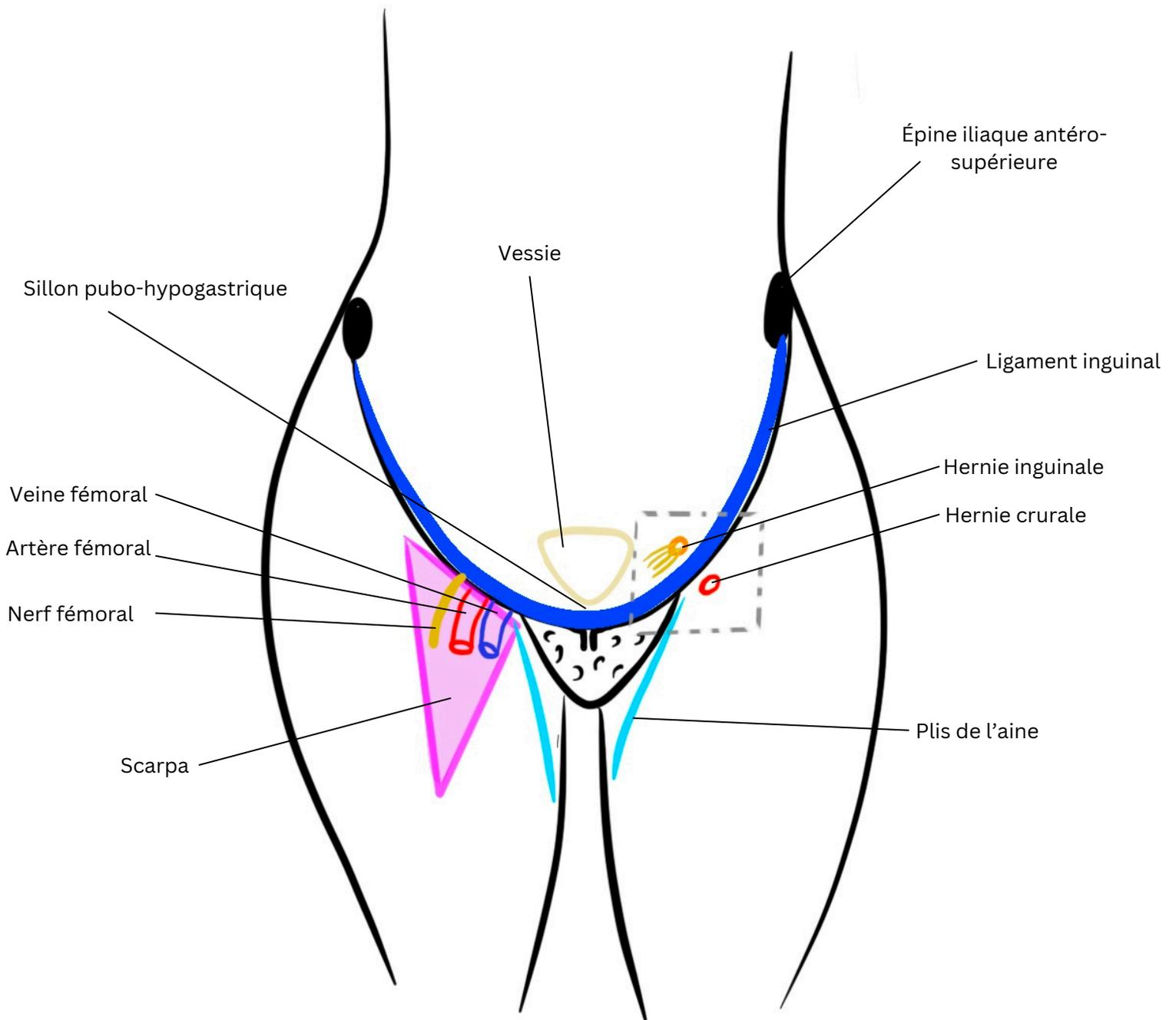

VUE



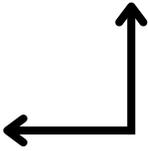

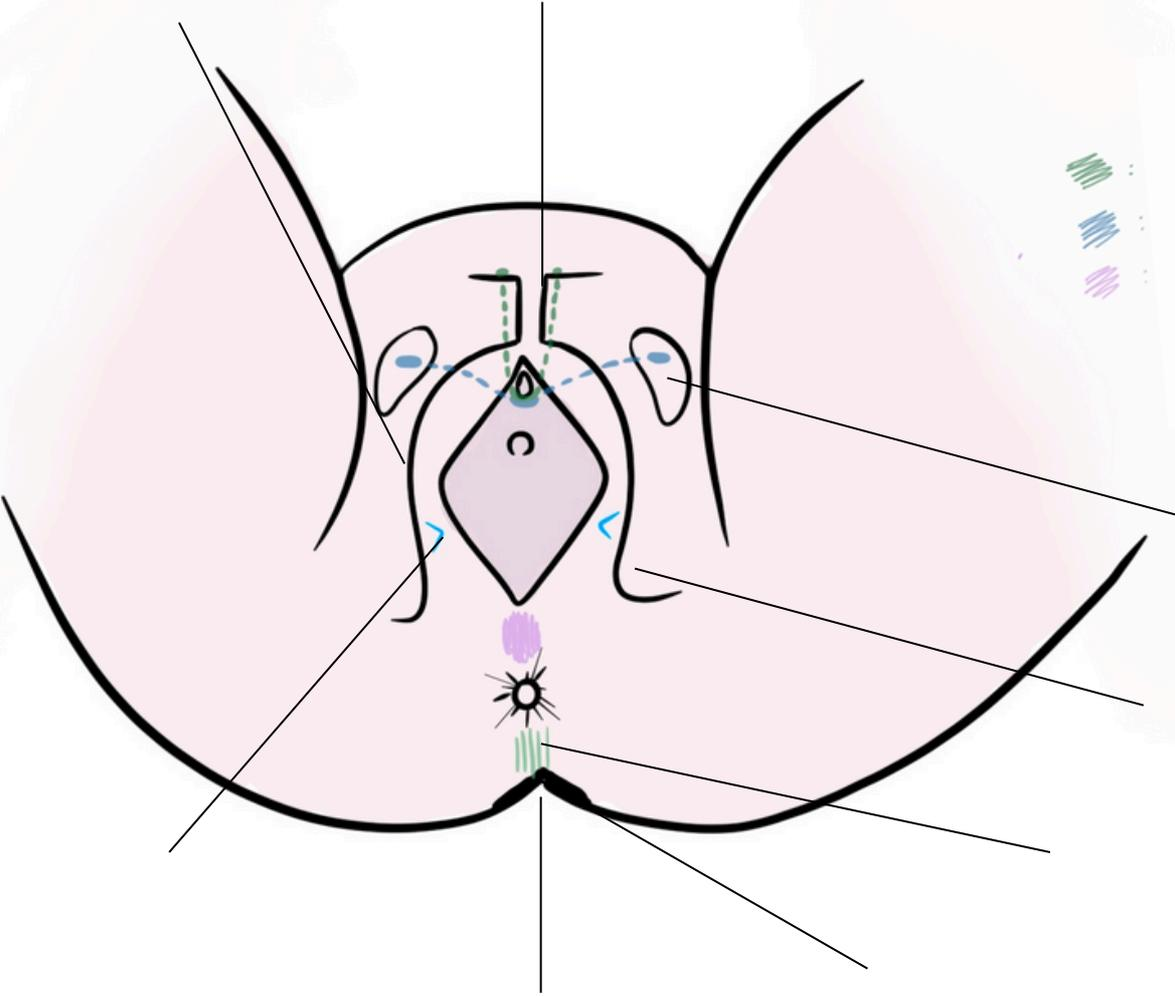

VUE GYNÉCOLOGIQUE

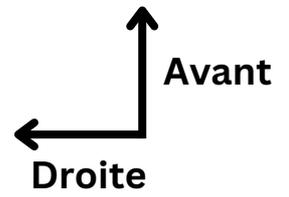

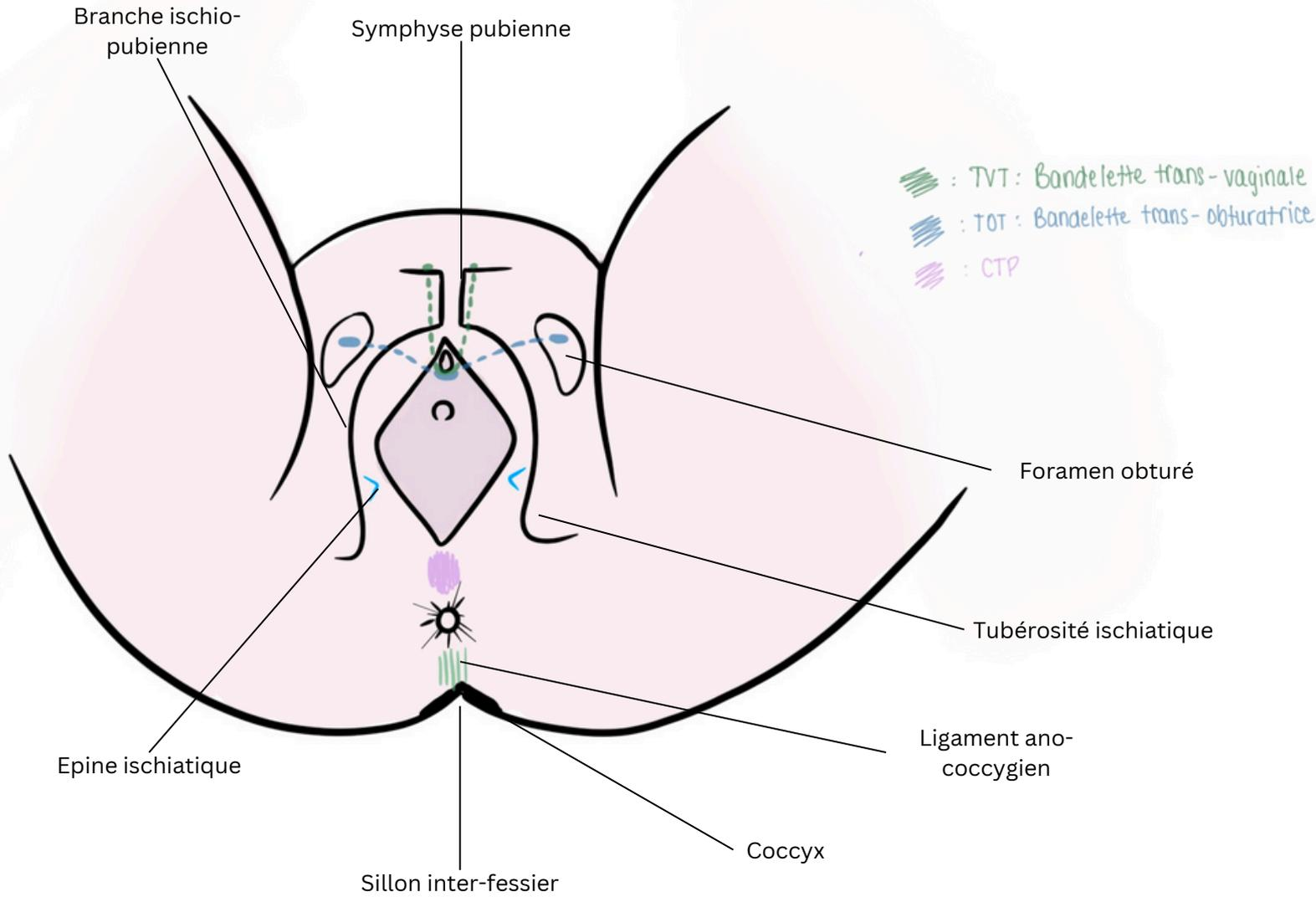

VUE DU BASSIN



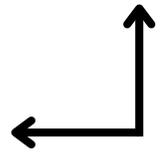

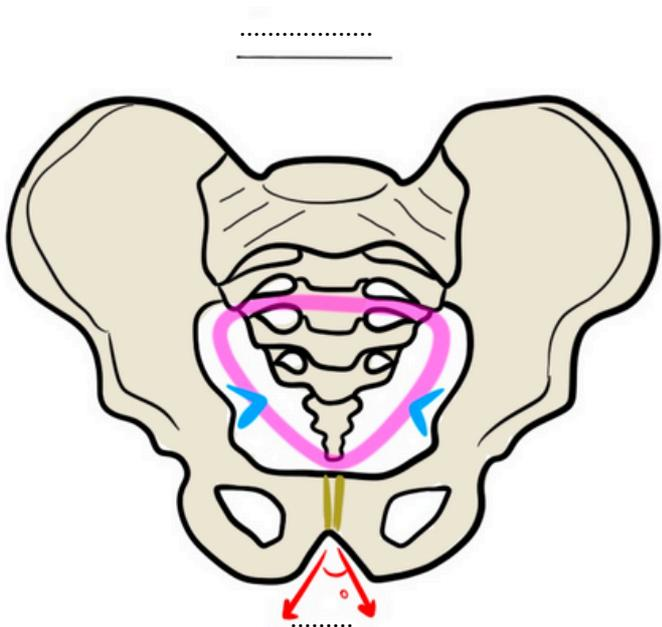

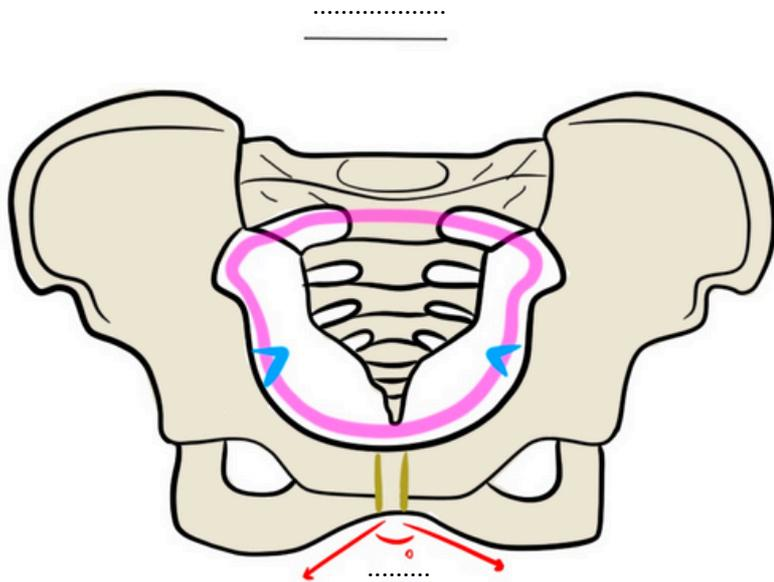

-   ≠ du petit bassin
(.....)
-   ≠ entre et la
..... (..... >.....)
-   Δ Projection..... + chez
..... que chez

VUE ANTÉRO-SUPÉRIEUR DU BASSIN



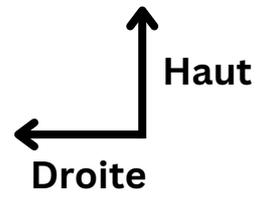

Homme ♂

Femme ♀

 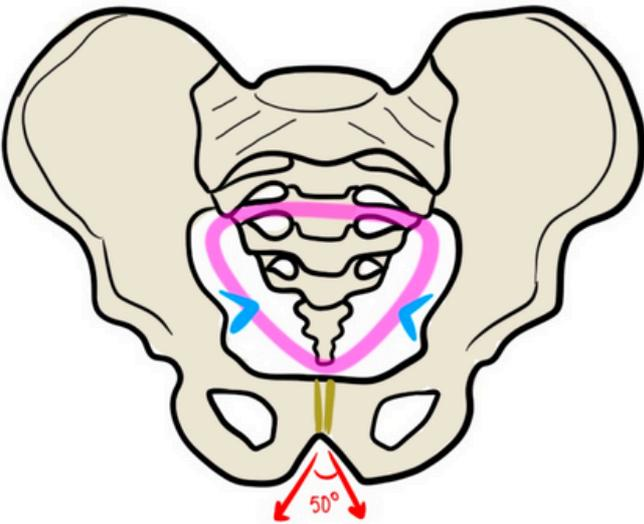 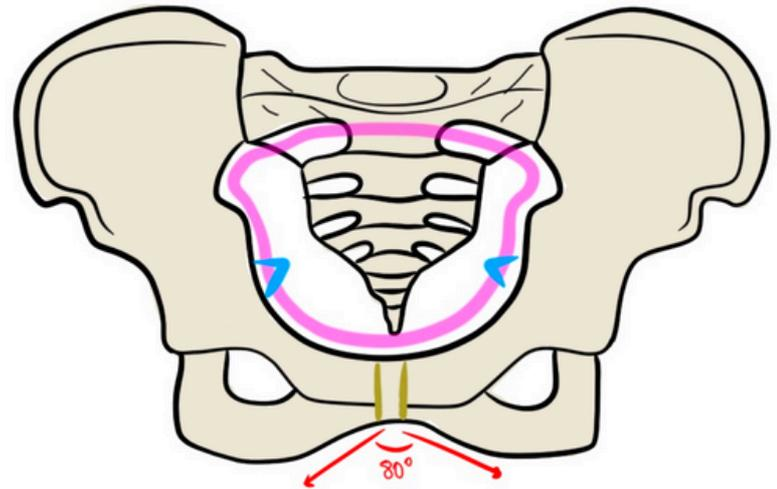  ≠ forme de l'orifice supérieur du petit bassin (déroit supérieur)

  ≠ Angle arcade pubienne entre l'homme et la femme (♀ > ♂)

  ≙ Projection épine ischiatique + médiale chez l'homme que chez la femme

VUED'UNE



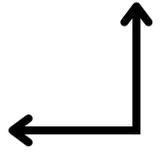

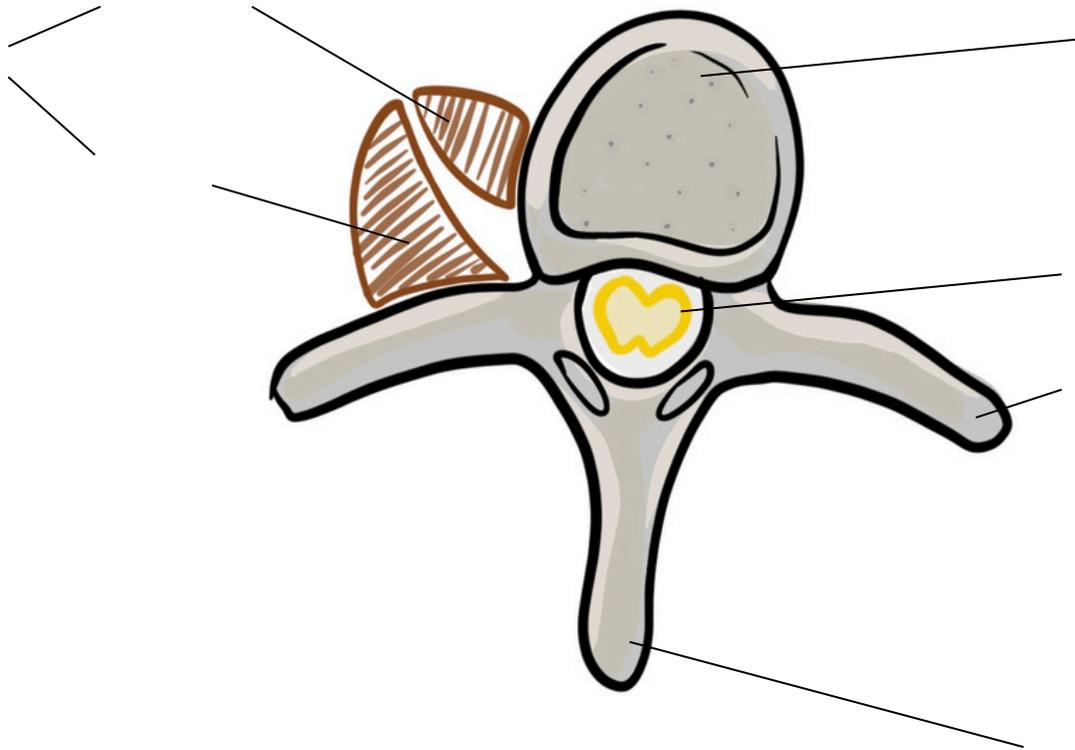

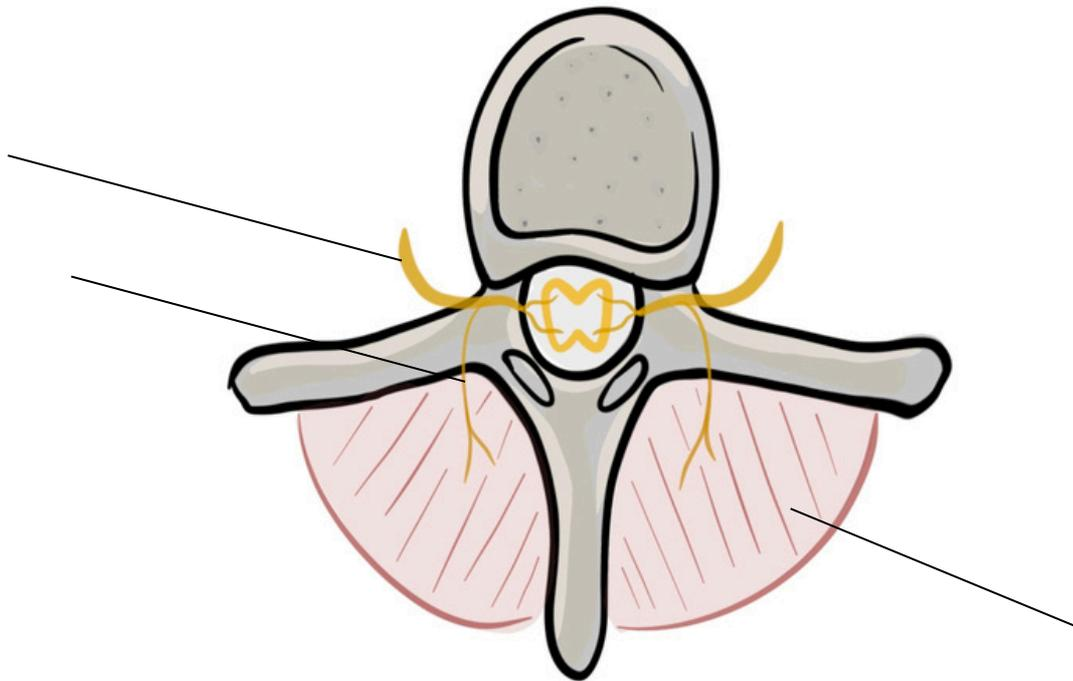

VUE INFÉRIEURE D'UNE VERTÈBRE



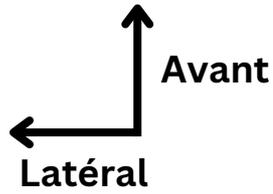

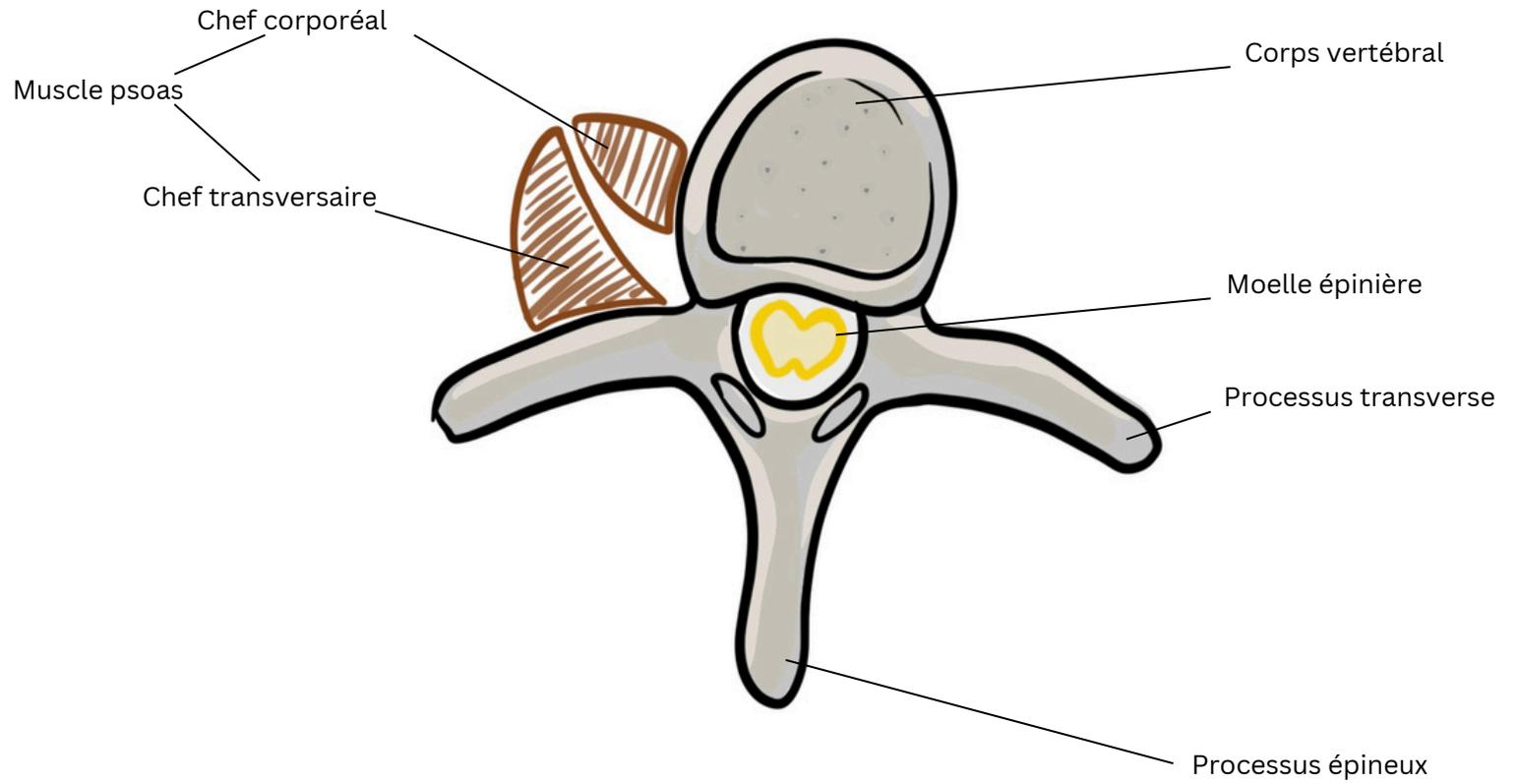

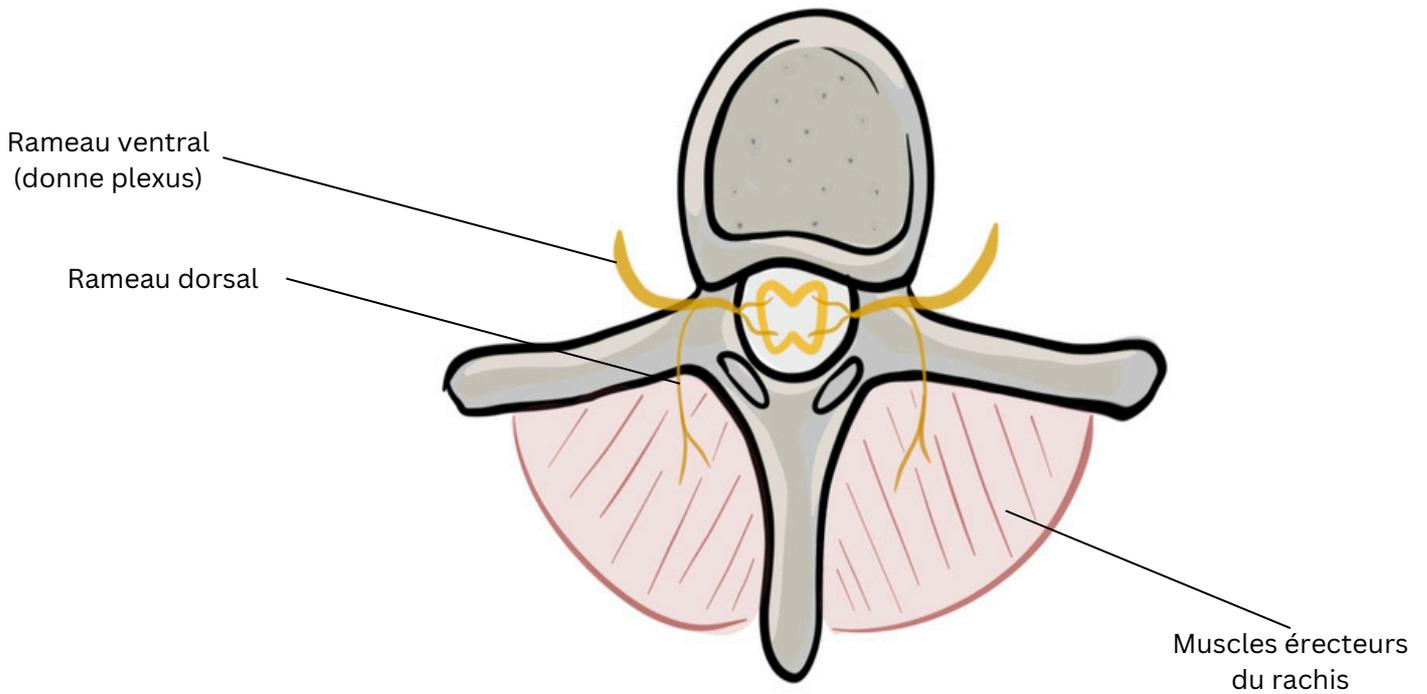

VUEDE LADU

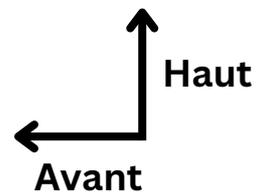

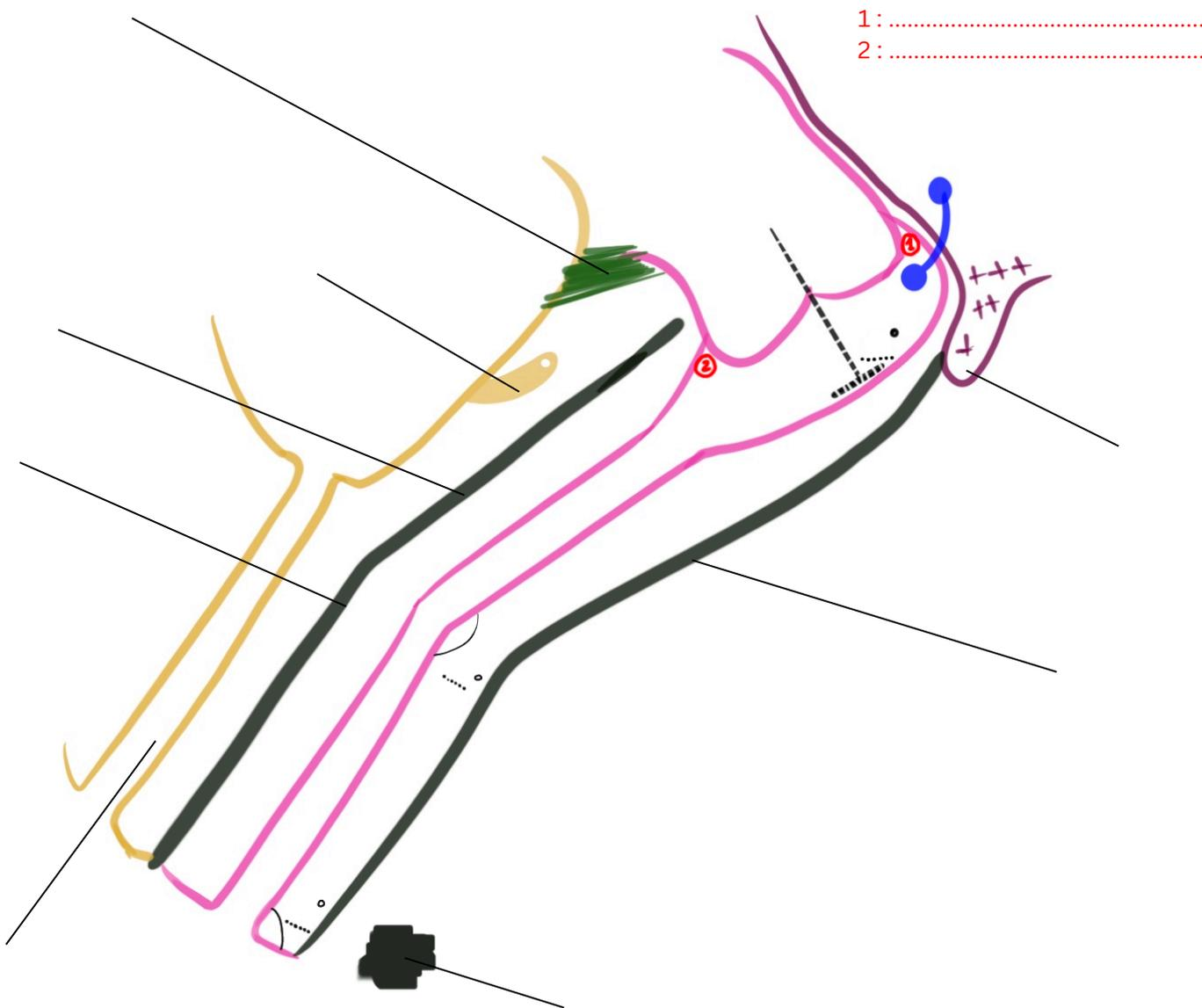

VUE MÉDIALE DE LA MORPHOLOGIE DU VAGIN

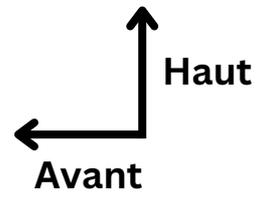

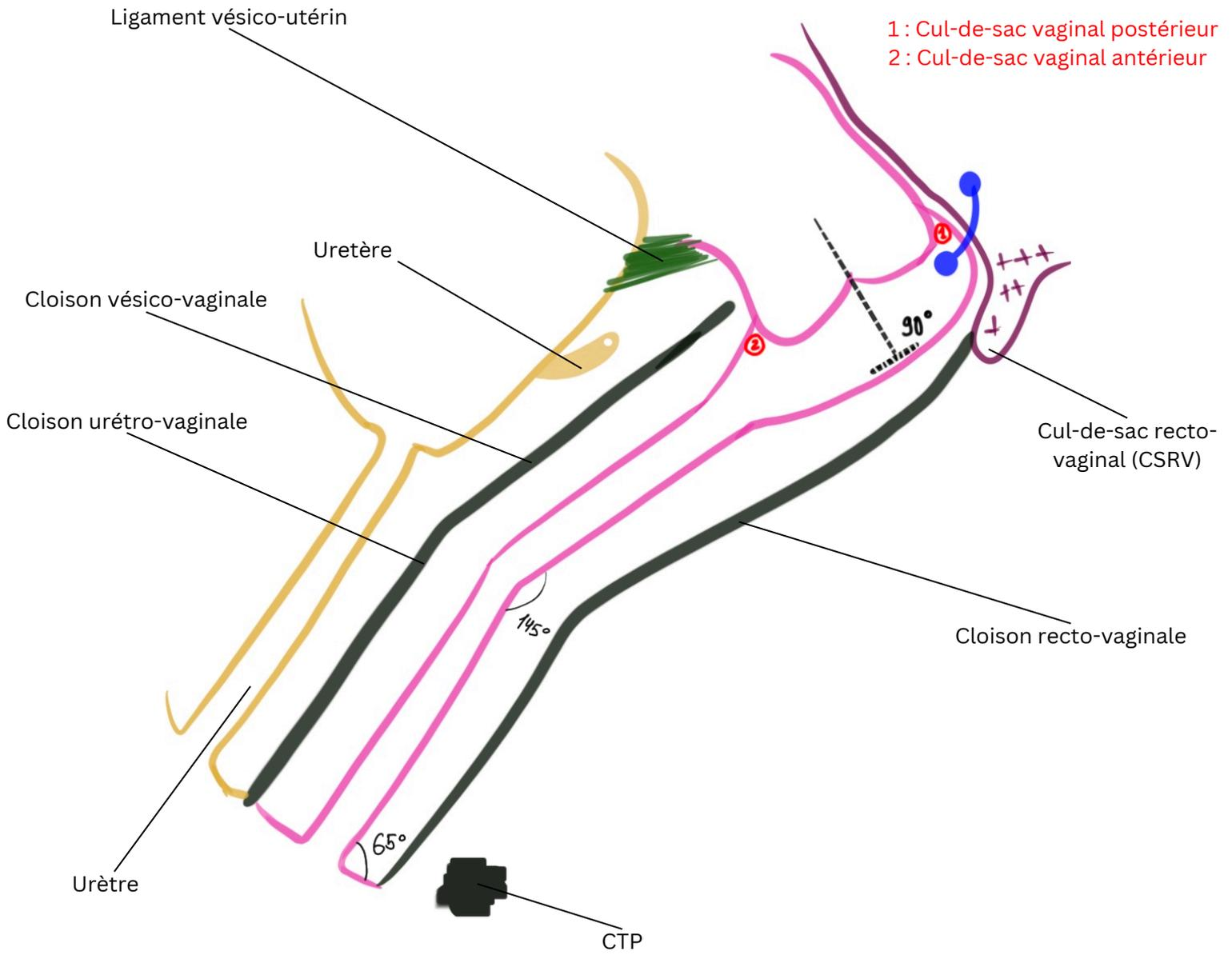

VUEDE LA PAROIDU

.....



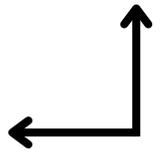

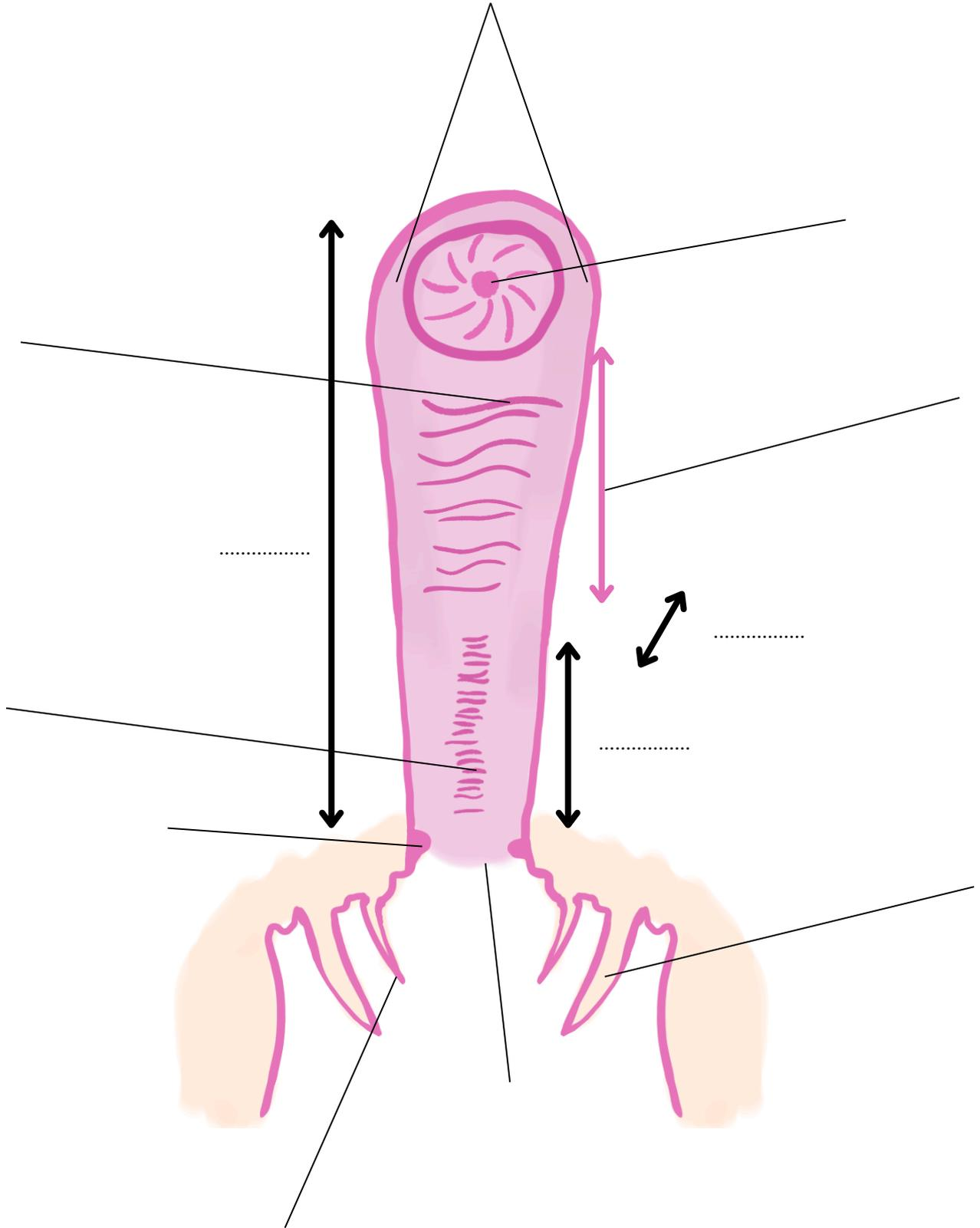

VUE POSTÉRIEURE DE LA PAROI ANTÉRIÈRE DU VAGIN



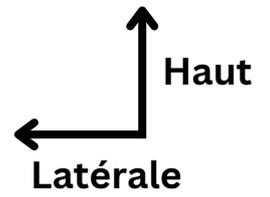

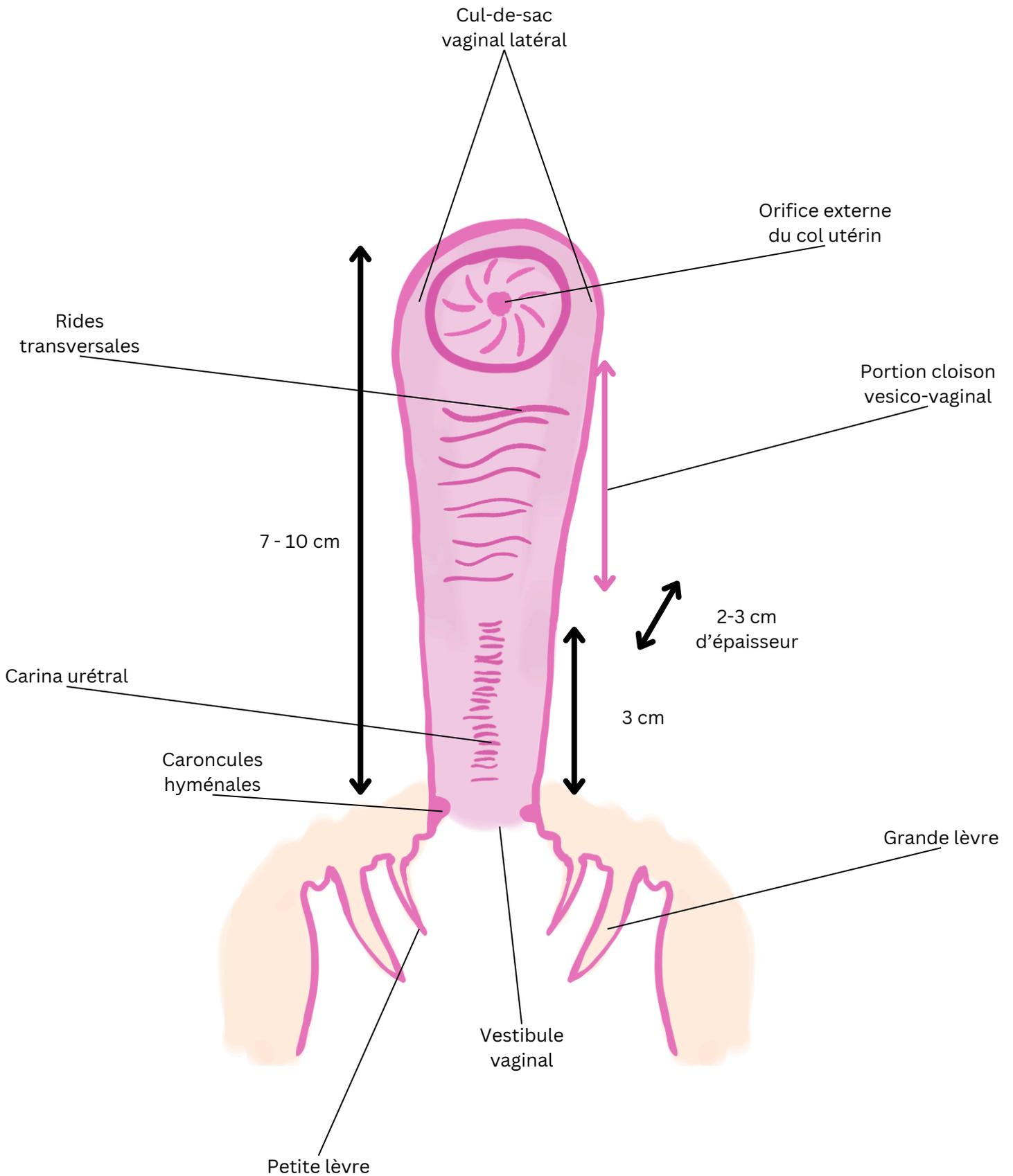

COUPE DE LA



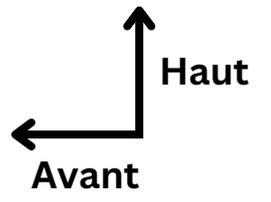

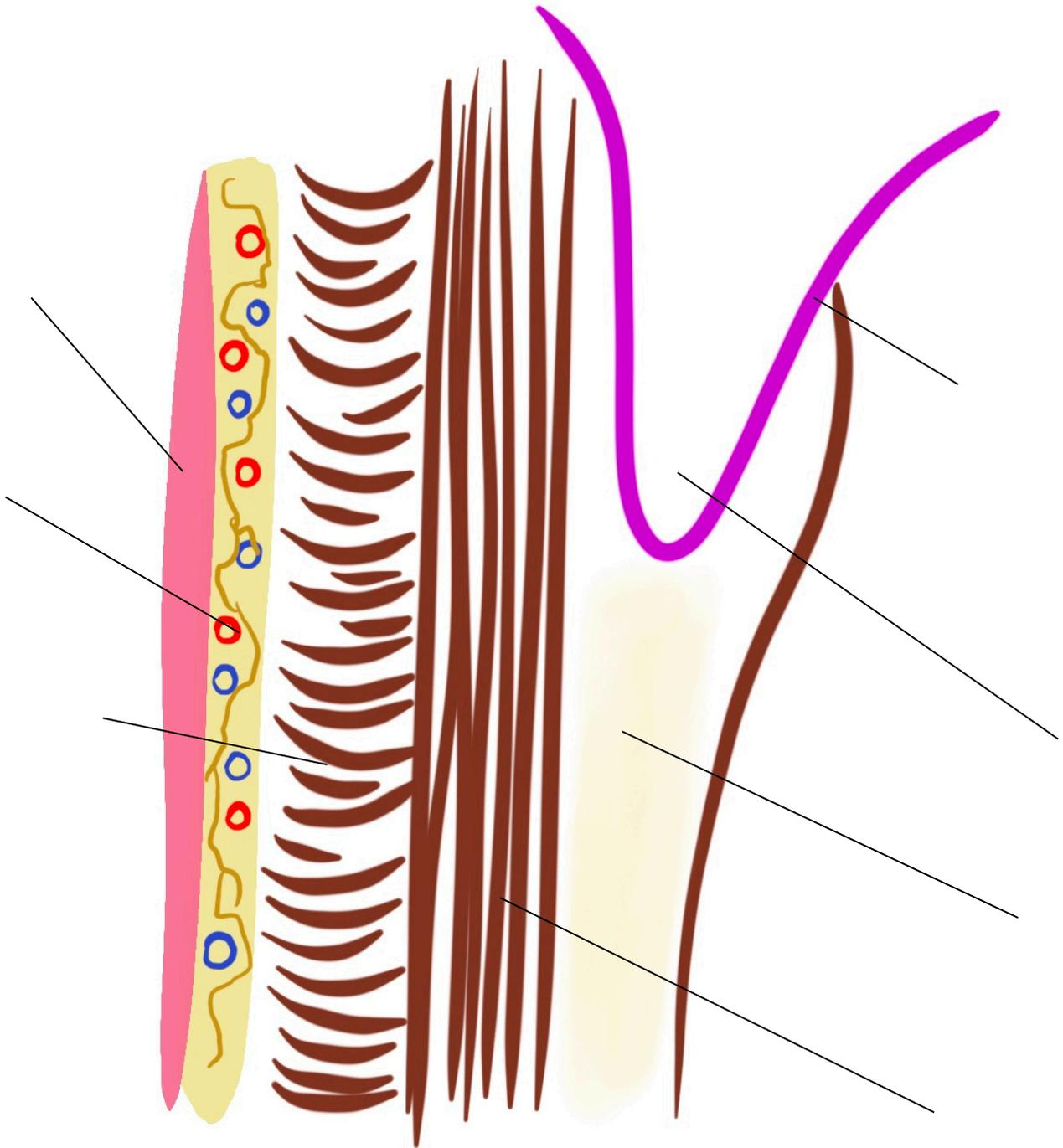

COUPE DE LA CLOISON RECTO-VAGINAL



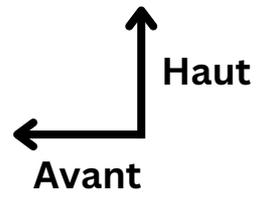

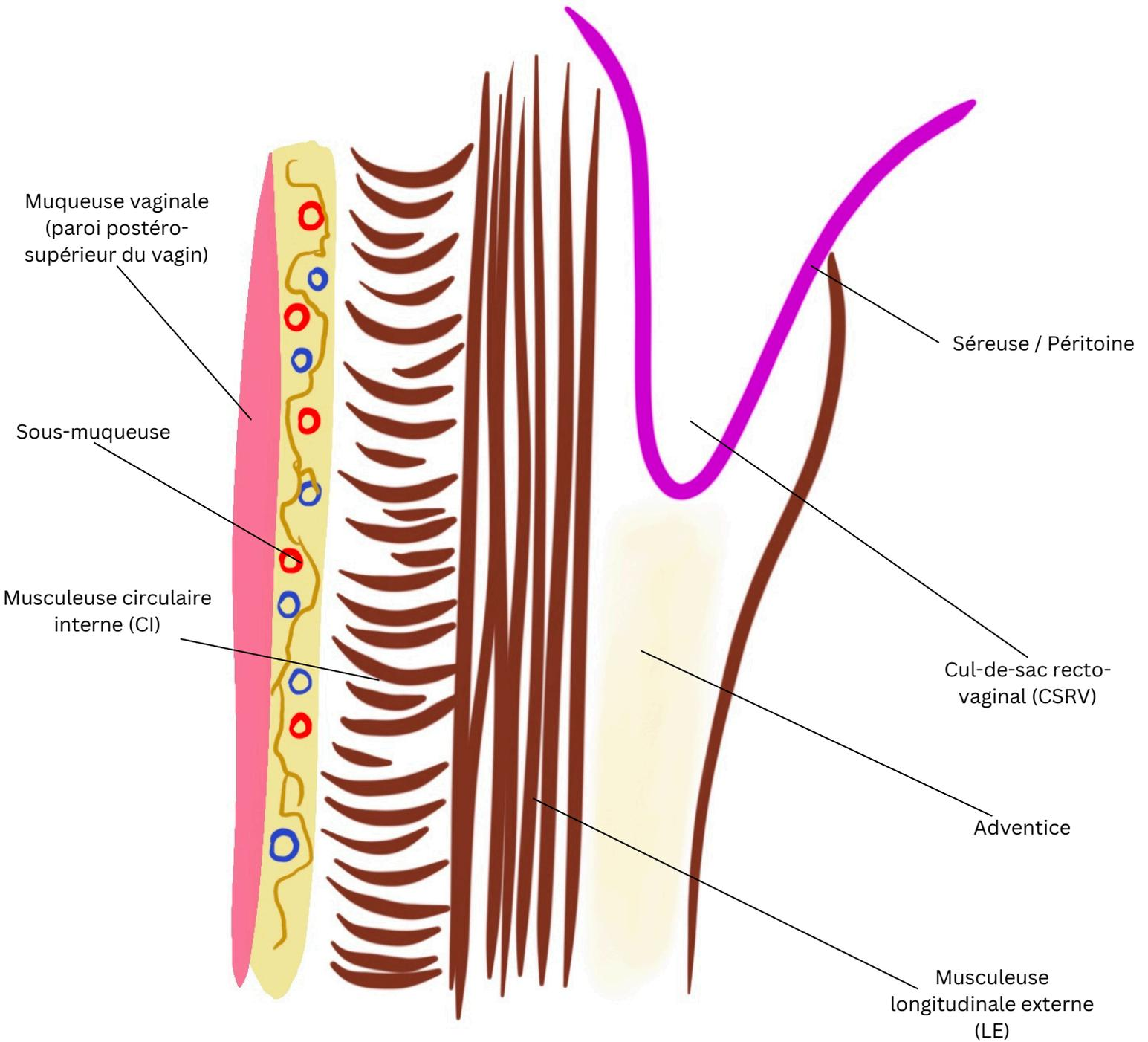

VUEDE



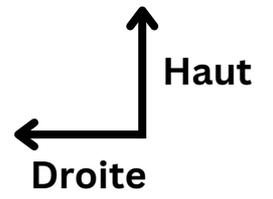

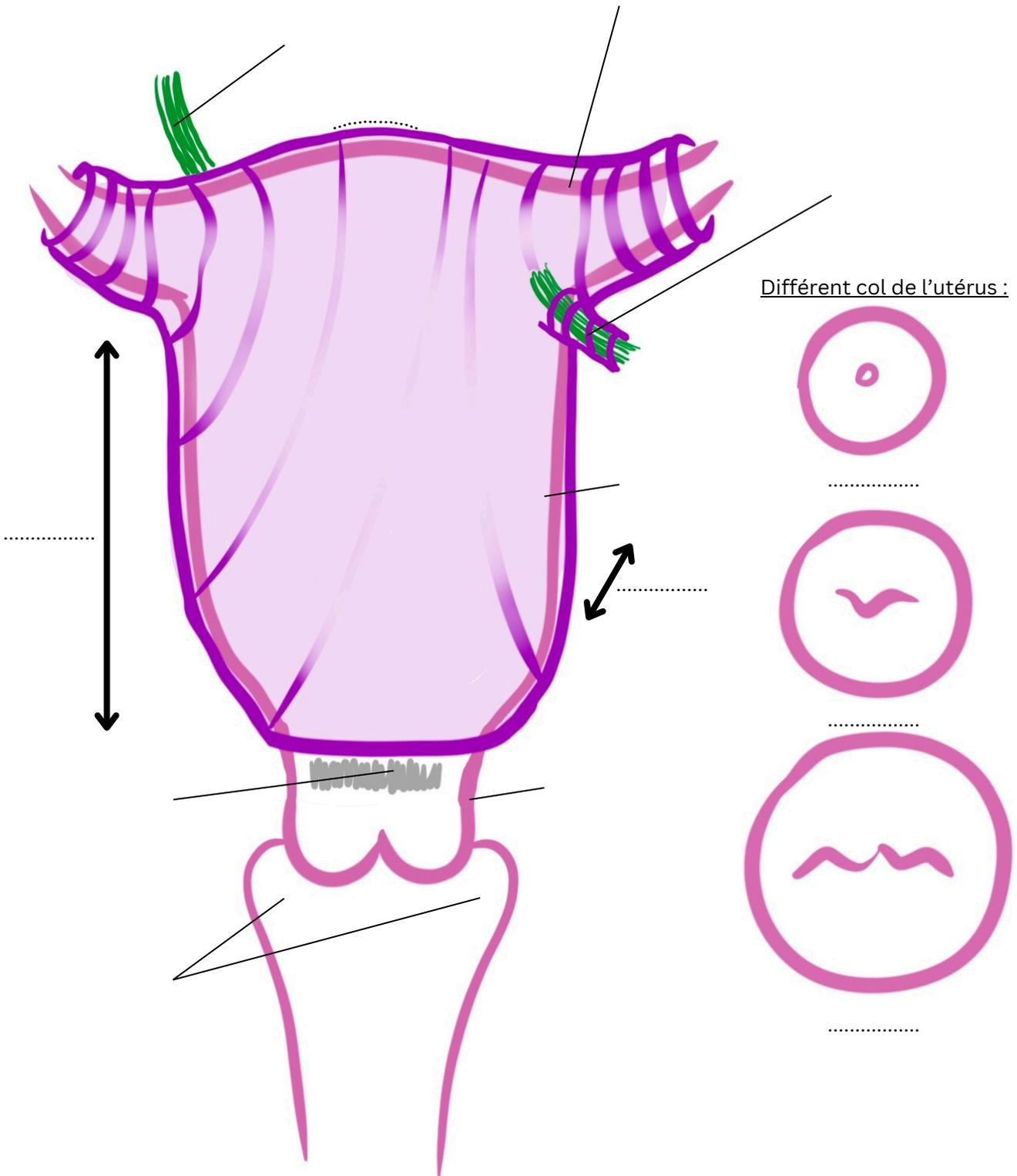

VUE ANTÉRIEURE DE L'UTÉRUS

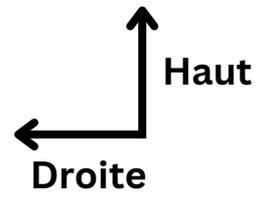

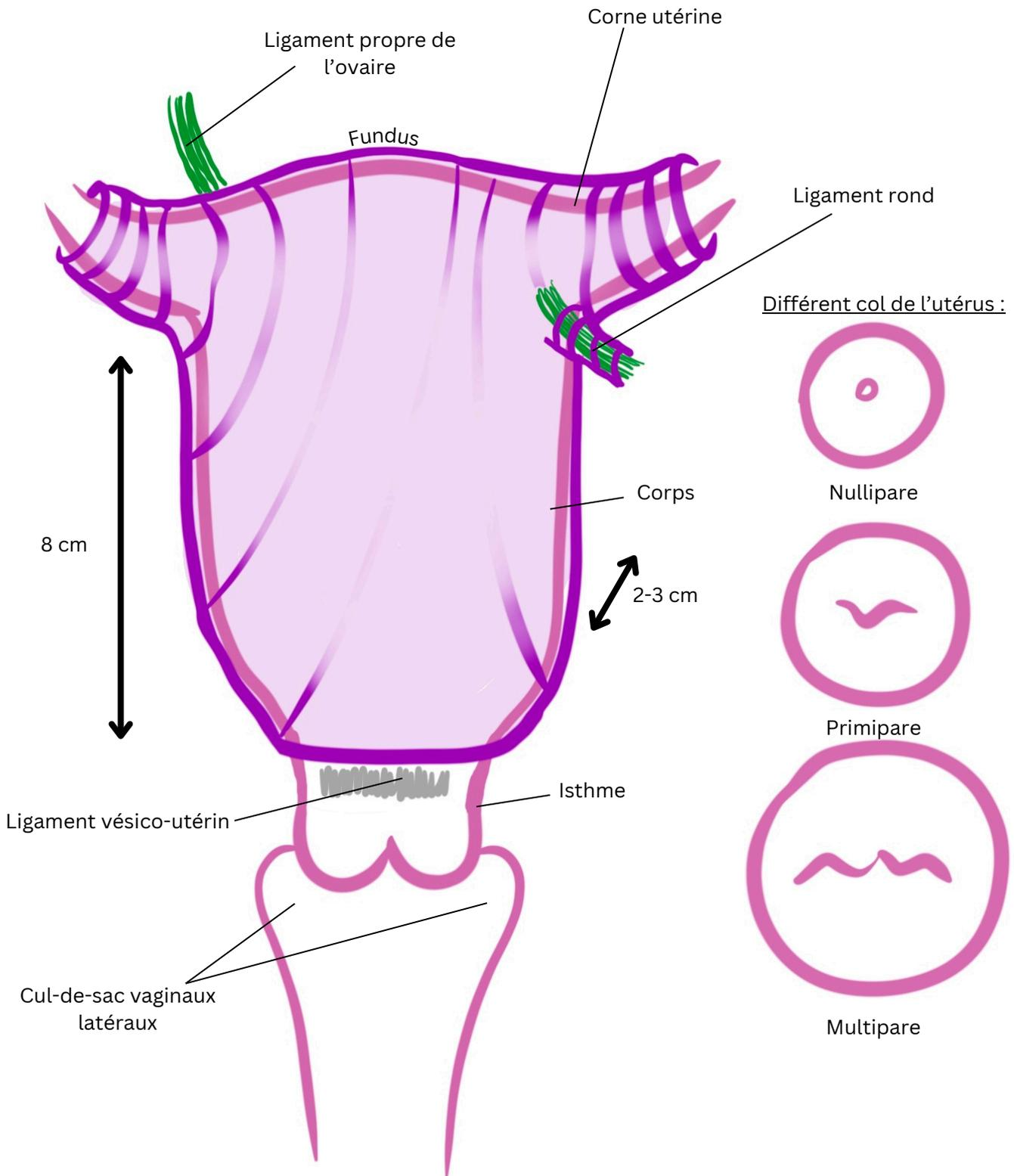

DIFFÉRENTESDE



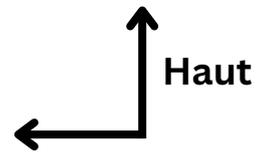

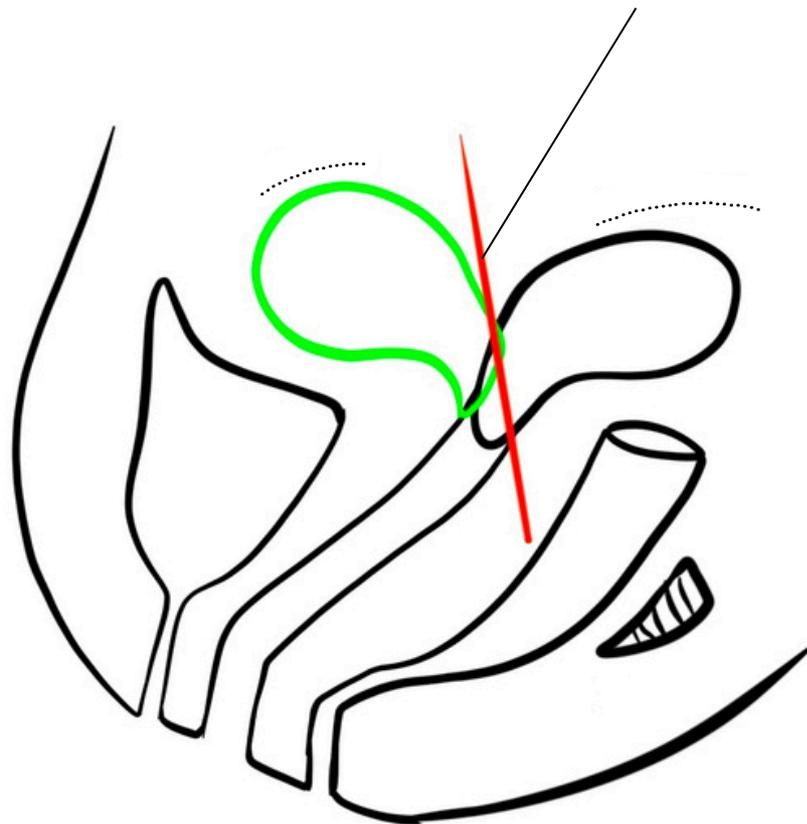

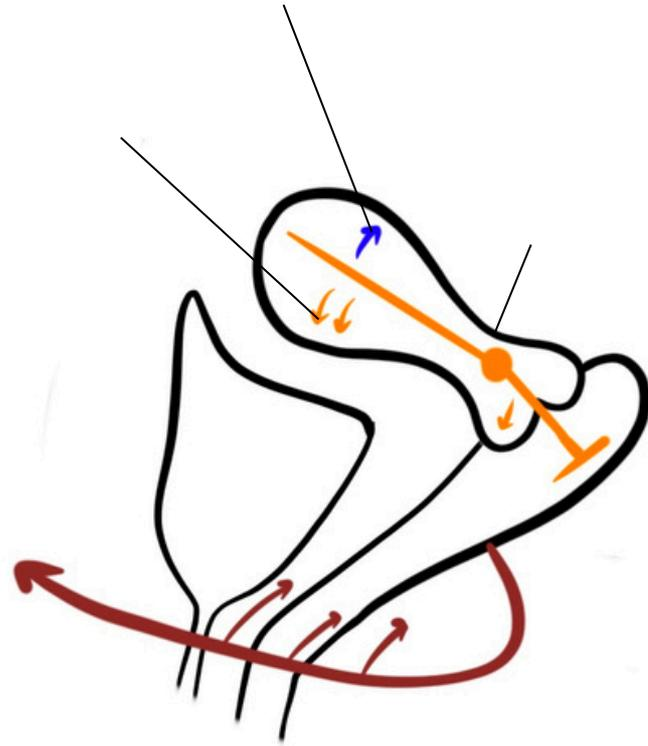

Utérus normal :et

DIFFÉRENTES POSITIONS DE L'UTÉRUS

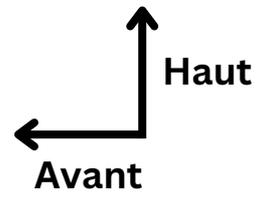

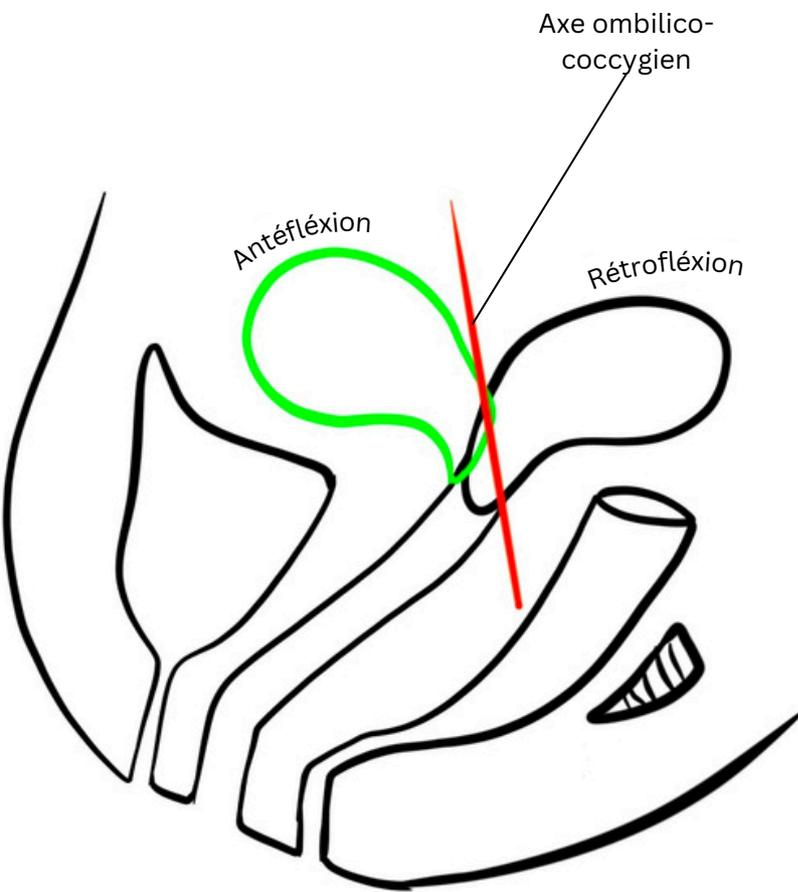

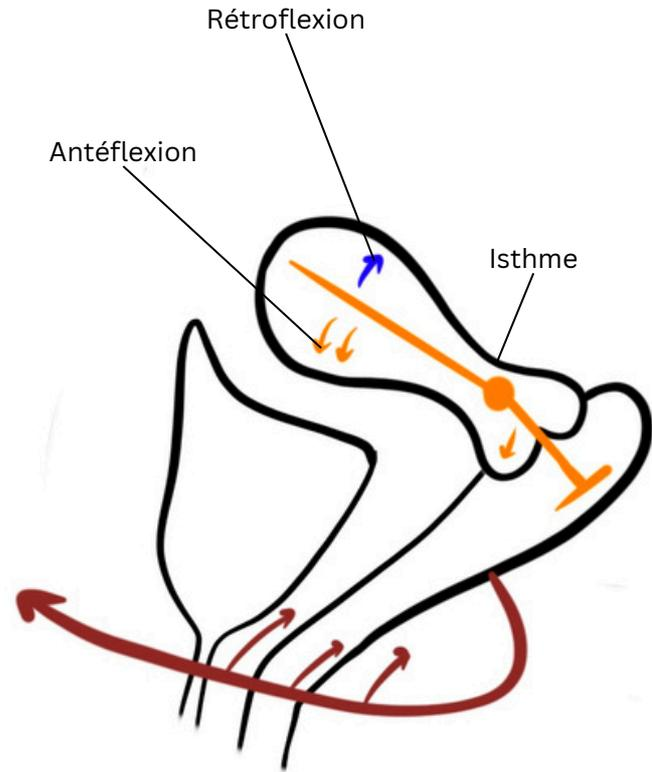

Utérus normal : Antéversé et antéfléchi

MORPHOLOGIEDES



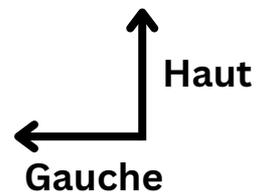

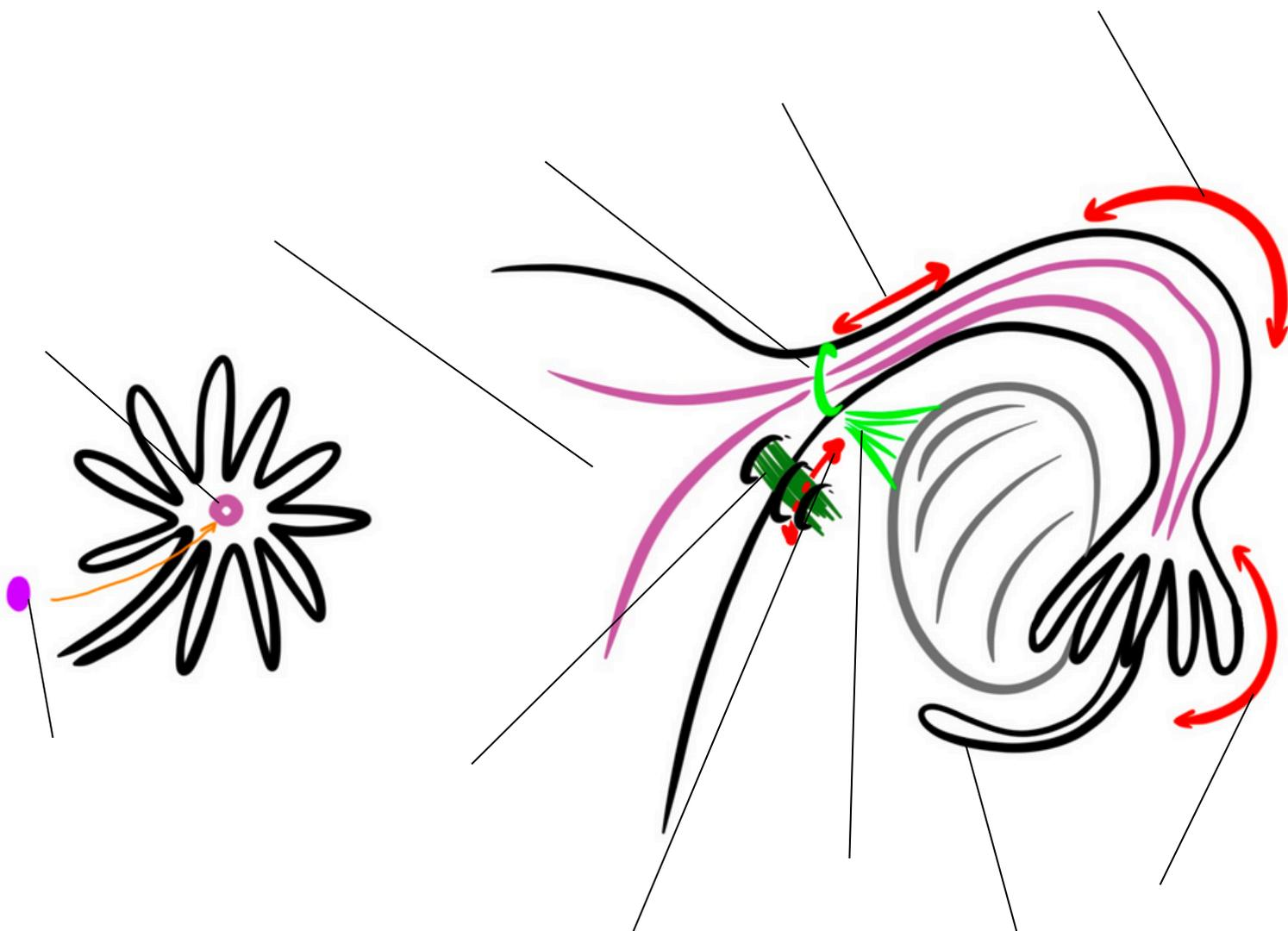

MORPHOLOGIE EXTERNE DES TROMPES



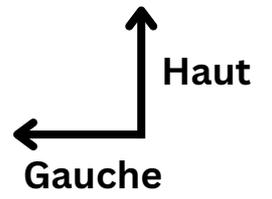

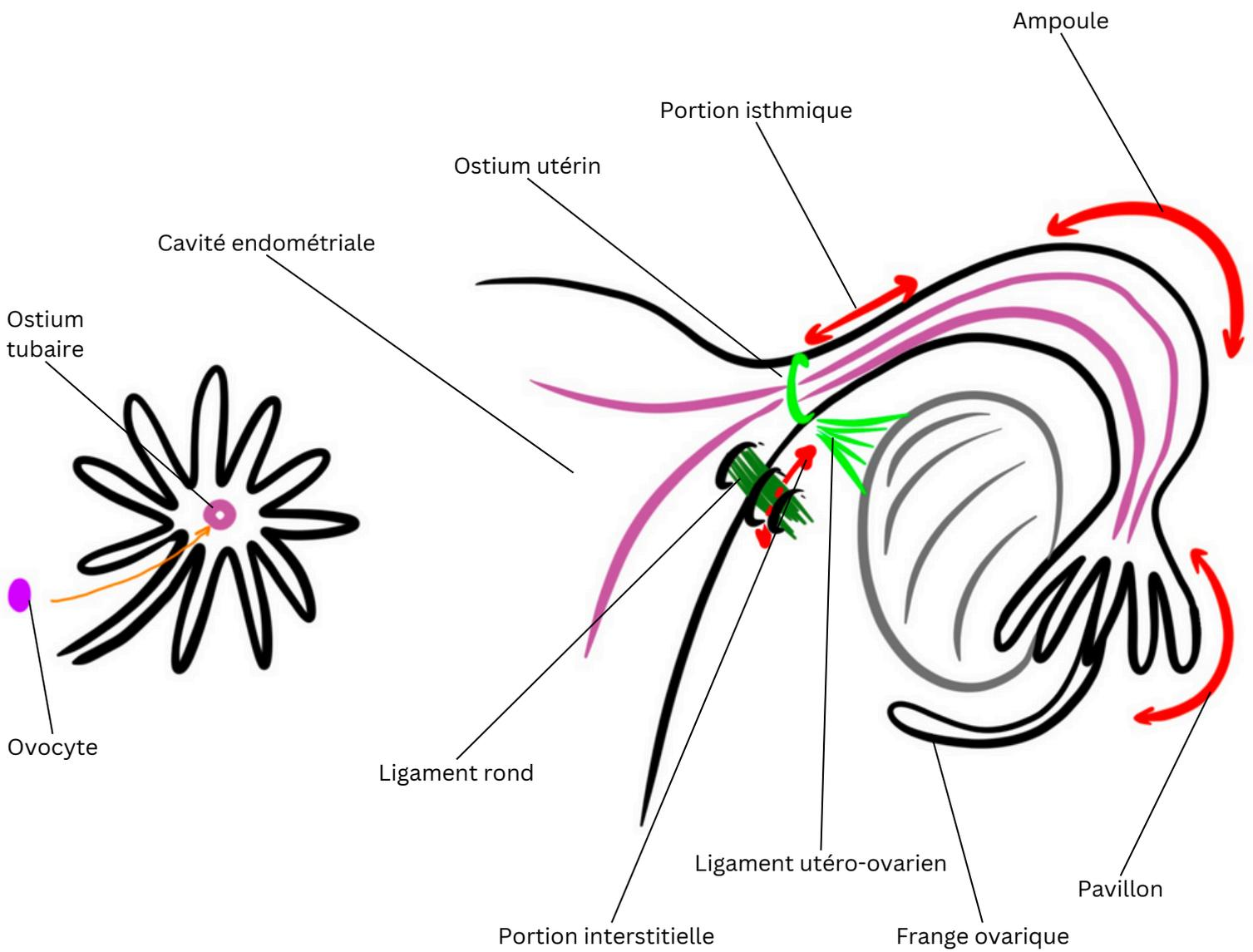

MORPHOLOGIEDES



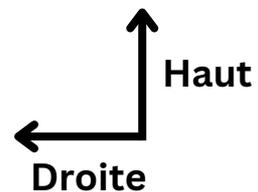

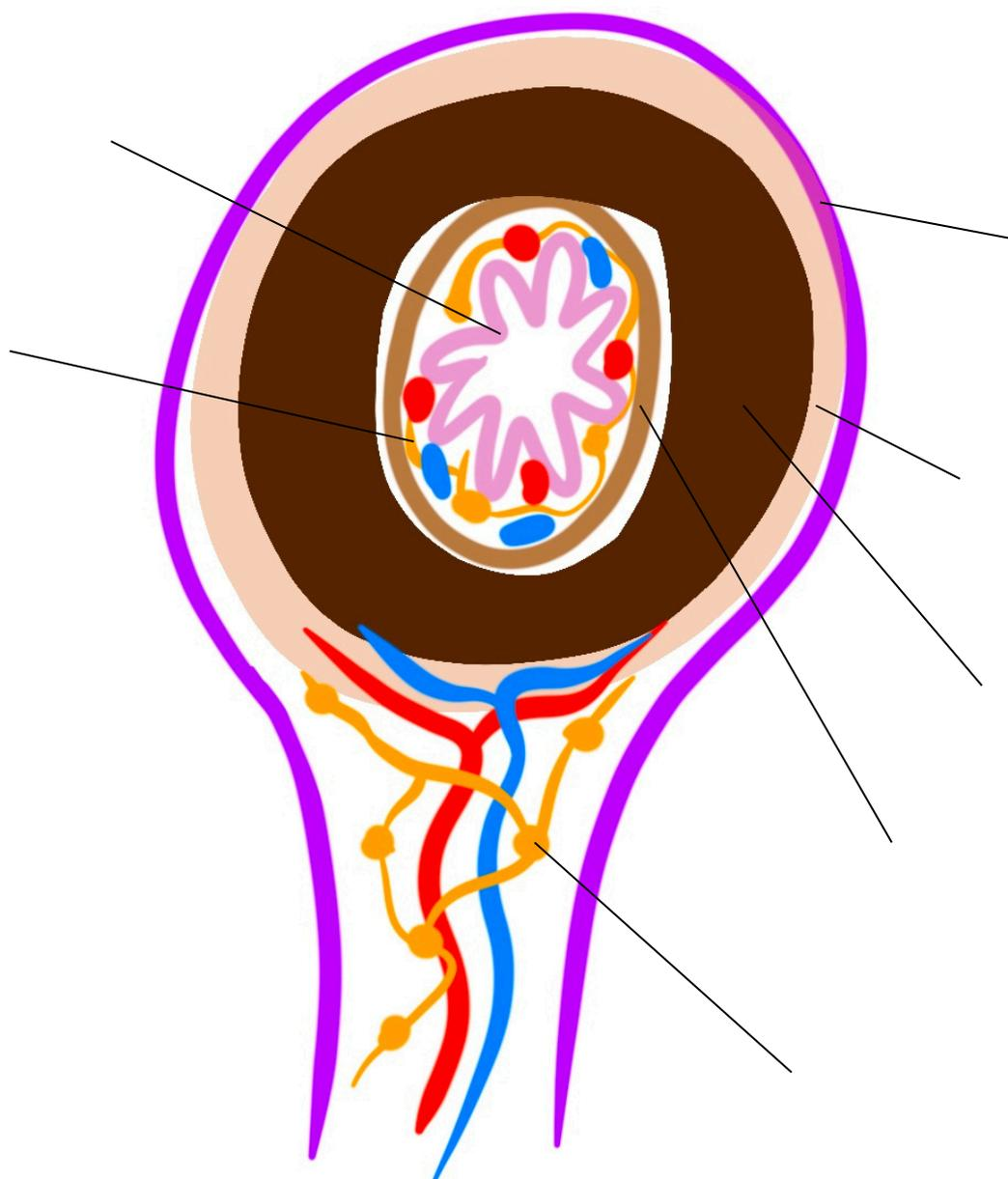

MORPHOLOGIE INTERNE DES TROMPES



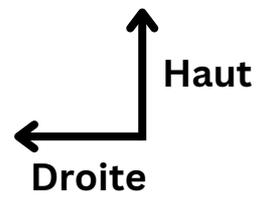

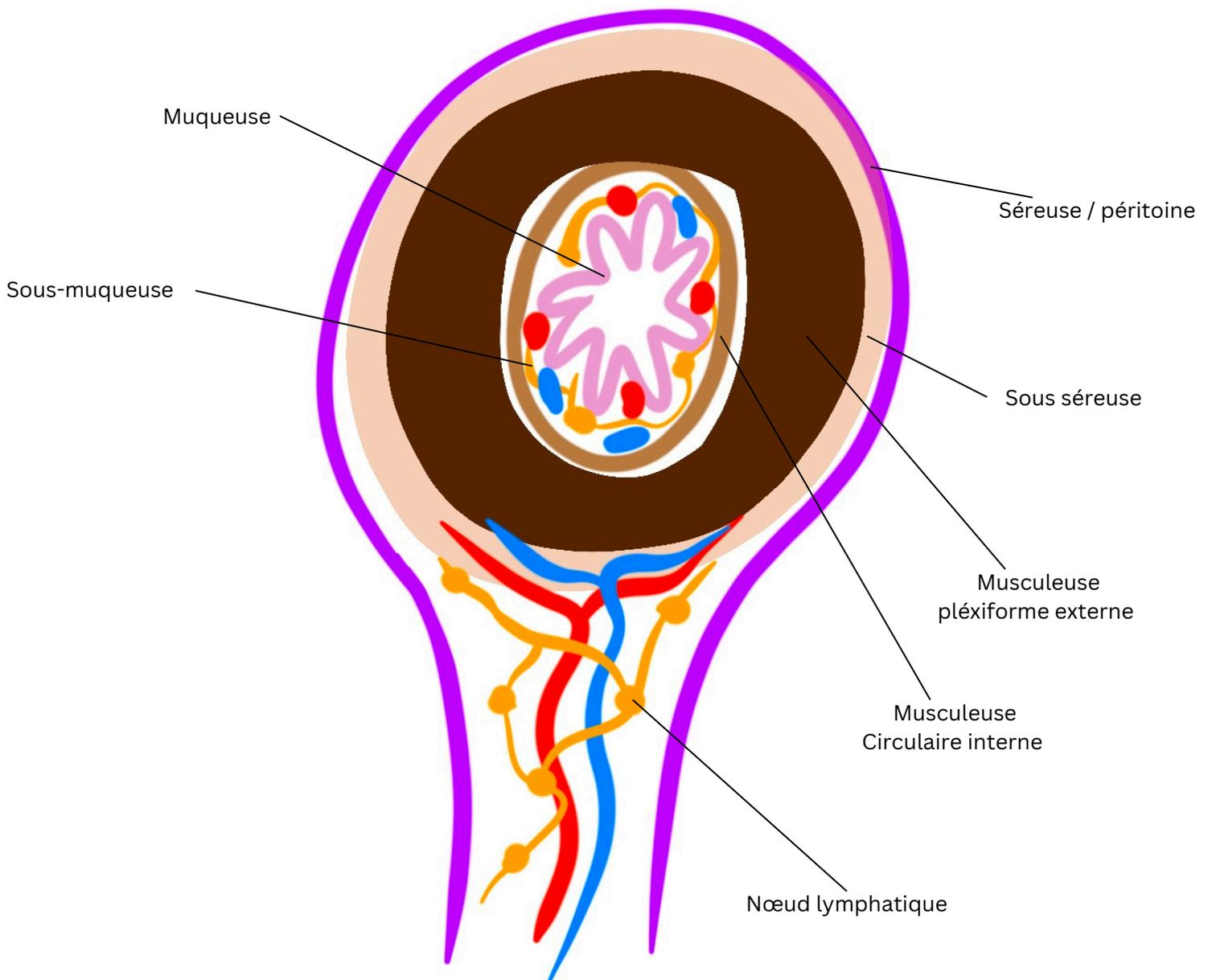

DIFFÉRENTESDE



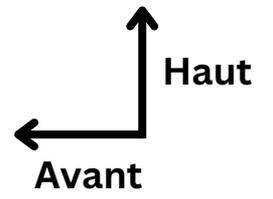

Fosse
(.....)



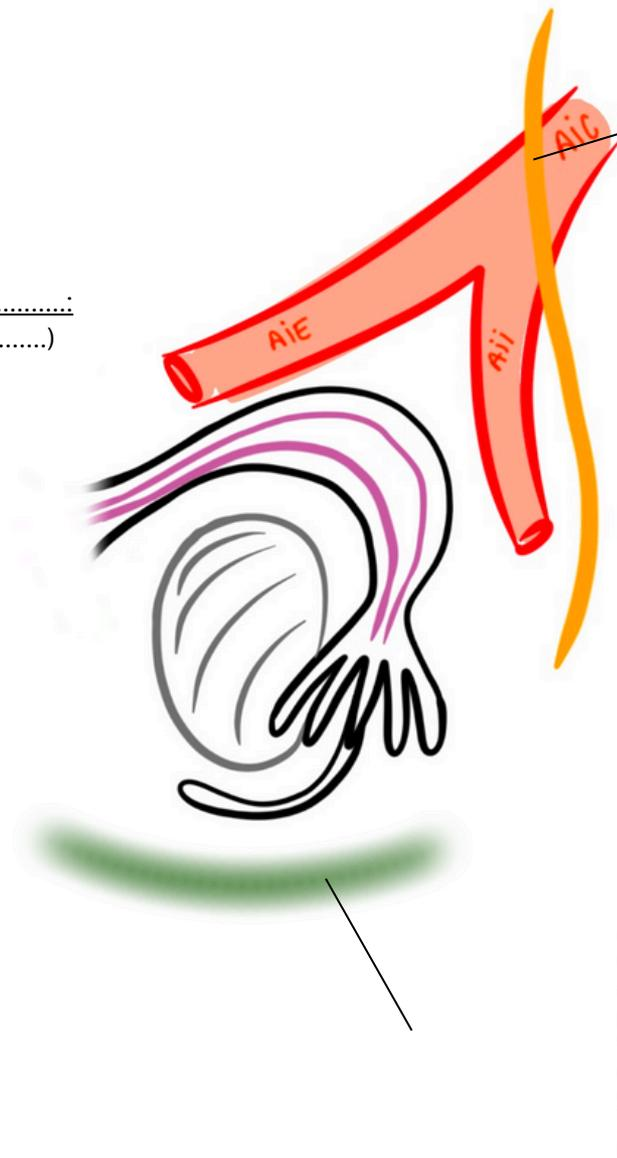

Fosse



DIFFÉRENTES POSITIONS DE L'OVAIRE



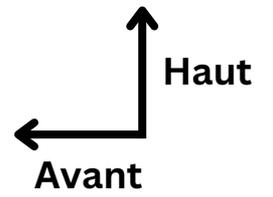

Fosse ovarique :
(Chez nullipare)



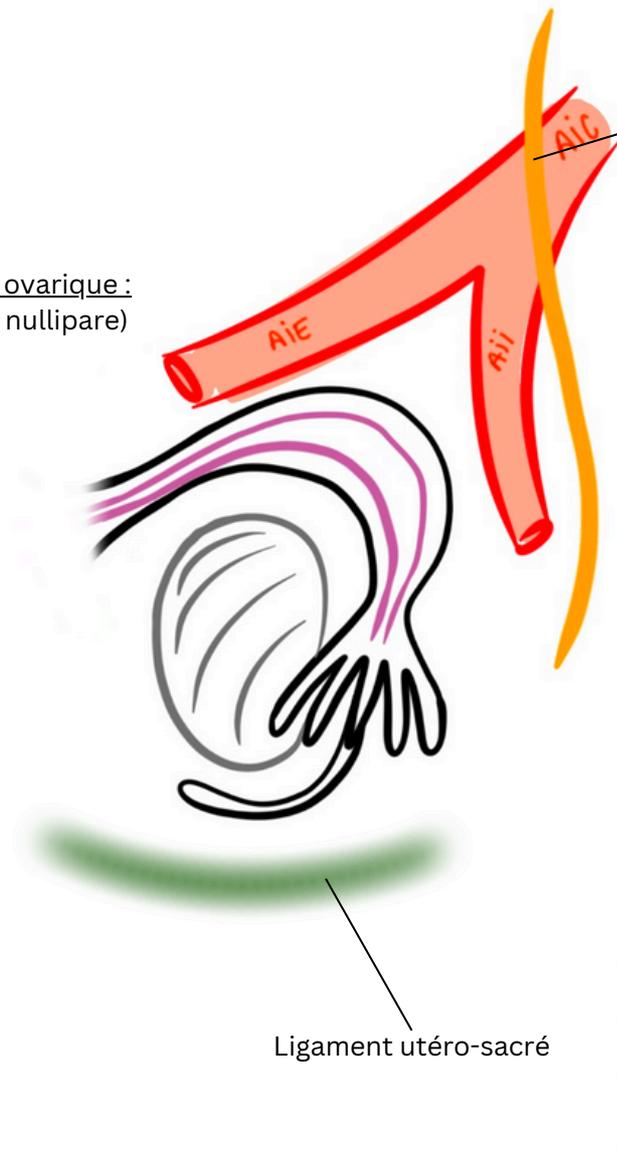

Fosse infra-ovarique :



MORPHOLOGIEDE



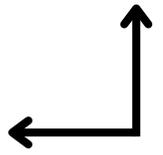

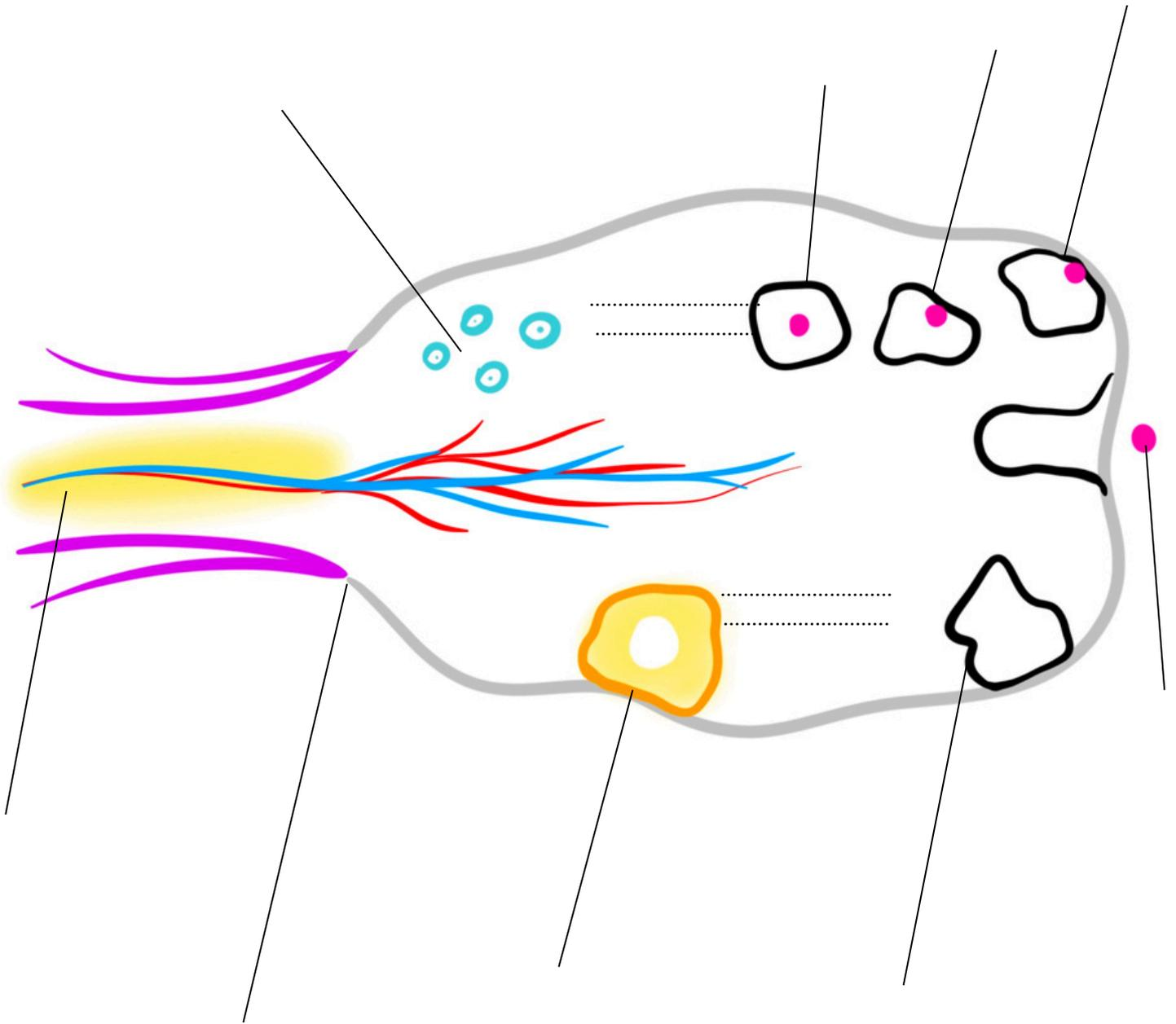

MORPHOLOGIE INTERNE DE L'OVAIRE



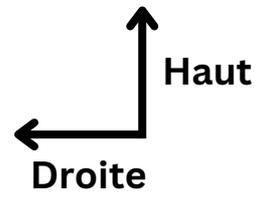

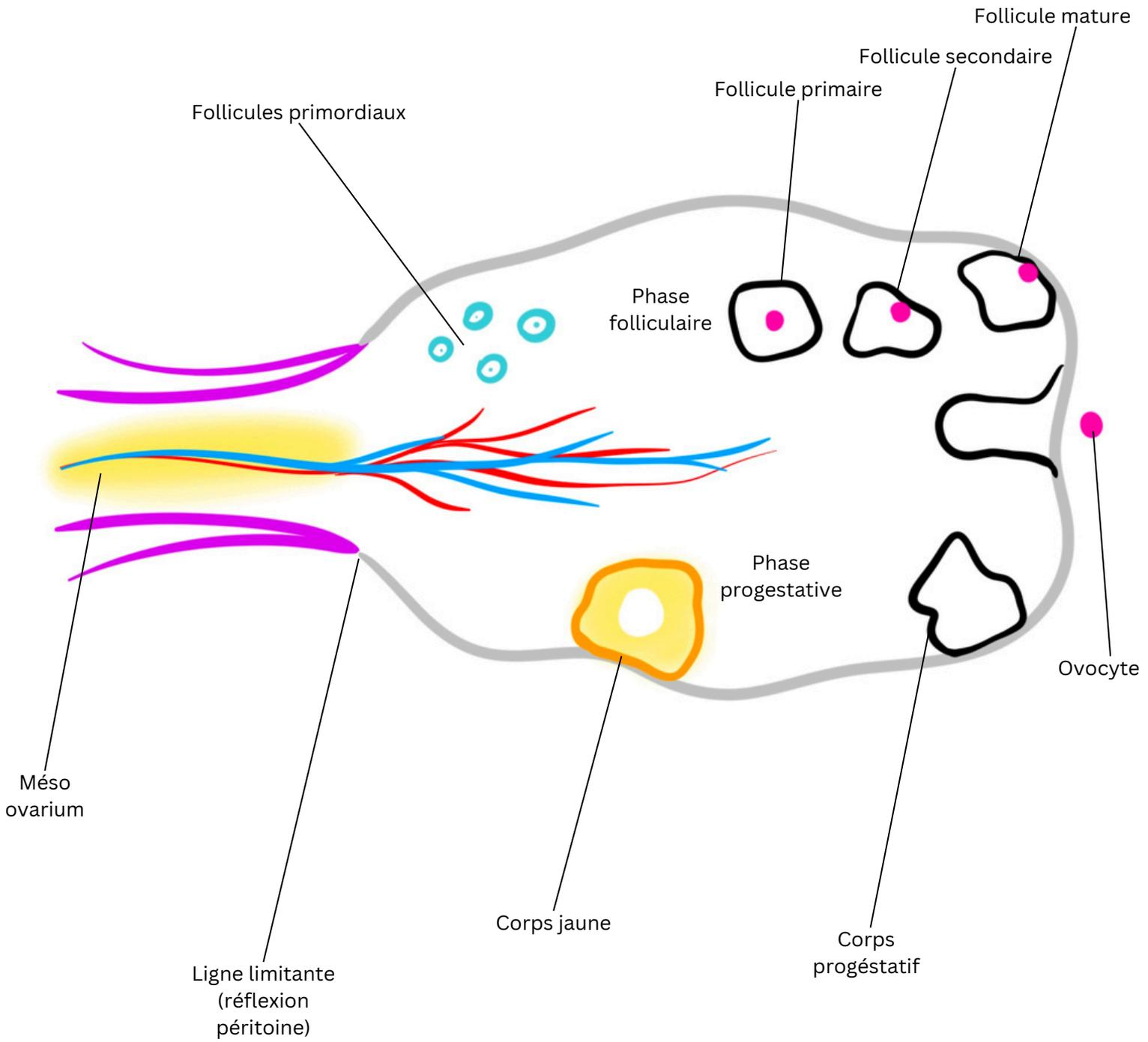

MOYENS DEDE



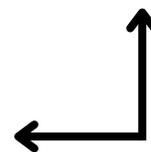

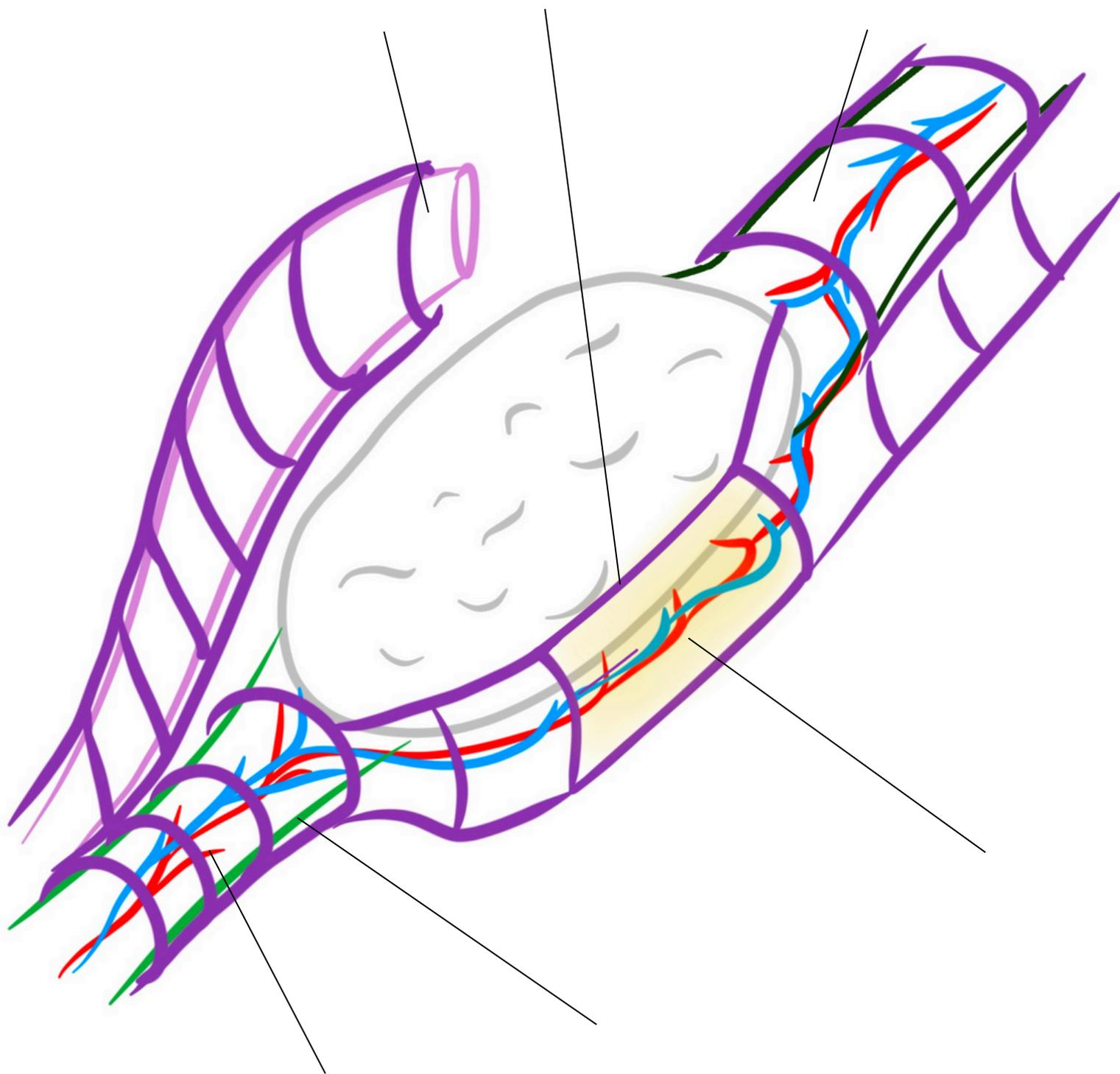

MOYENS DE SUSPENSION DE L'OVAIRE



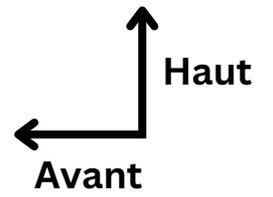

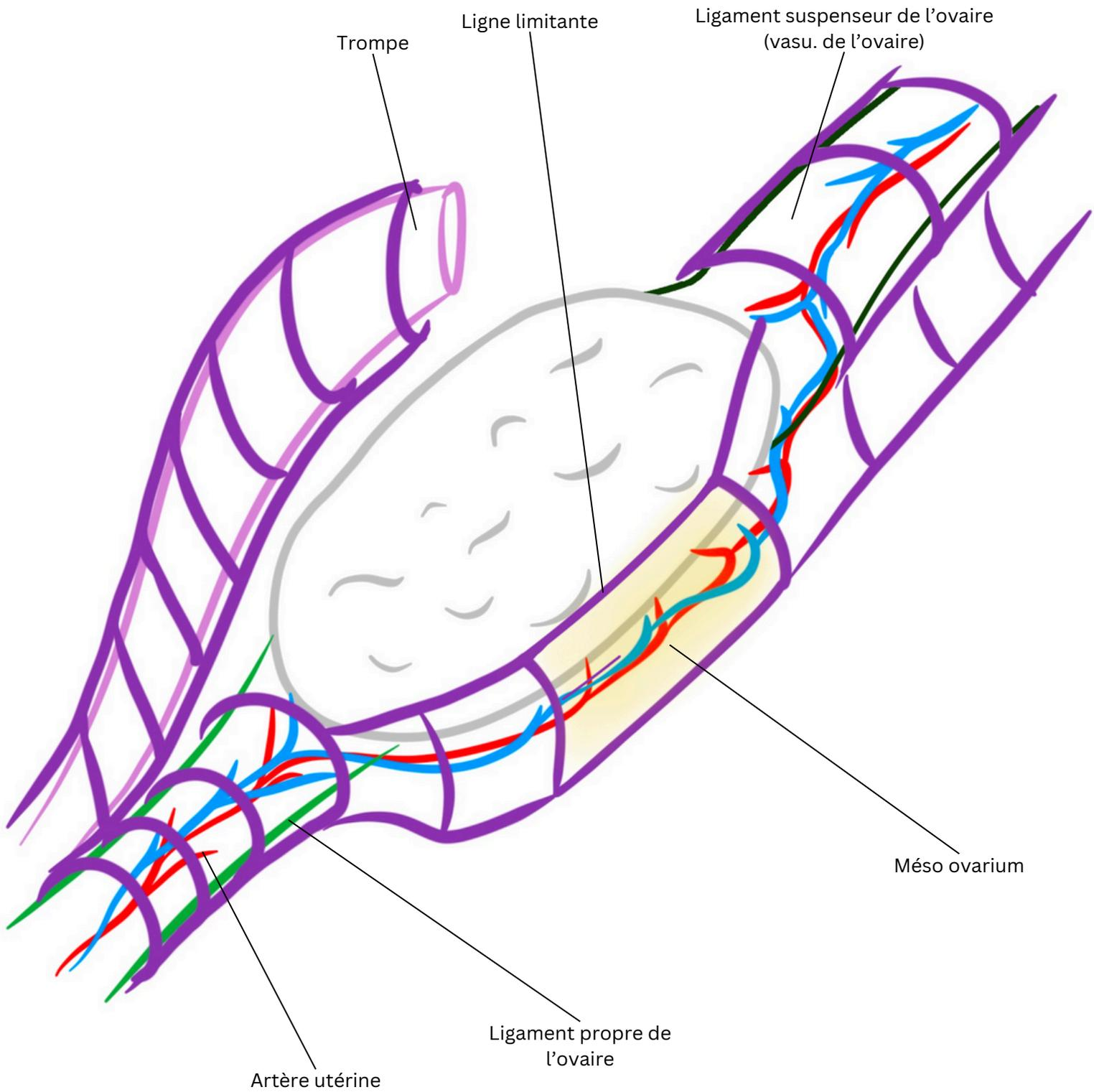

MOYENS DEDE



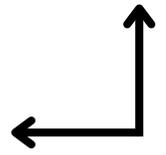

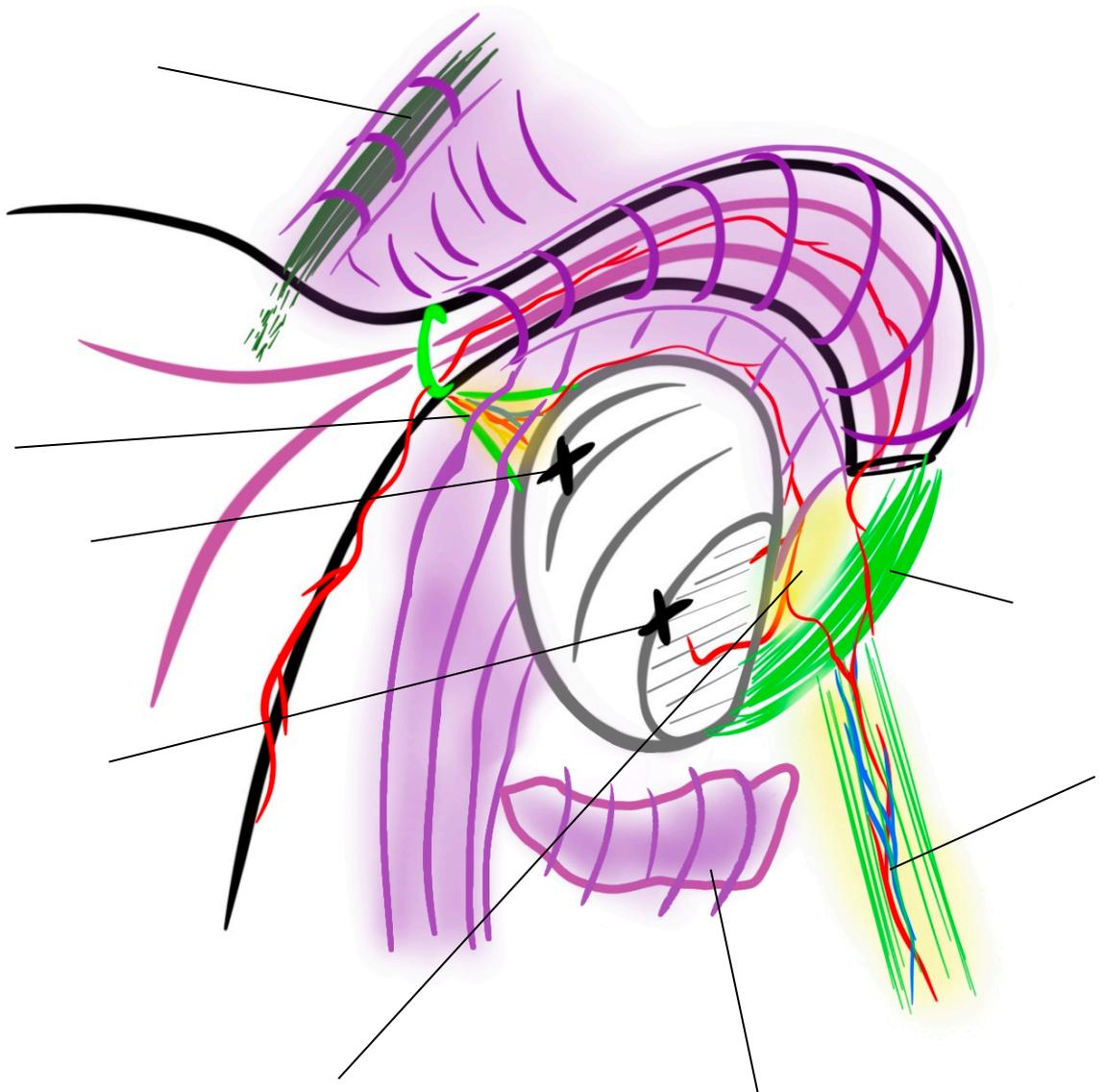

MOYENS DE FIXITÉ DE L'OVAIRE



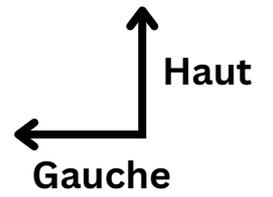

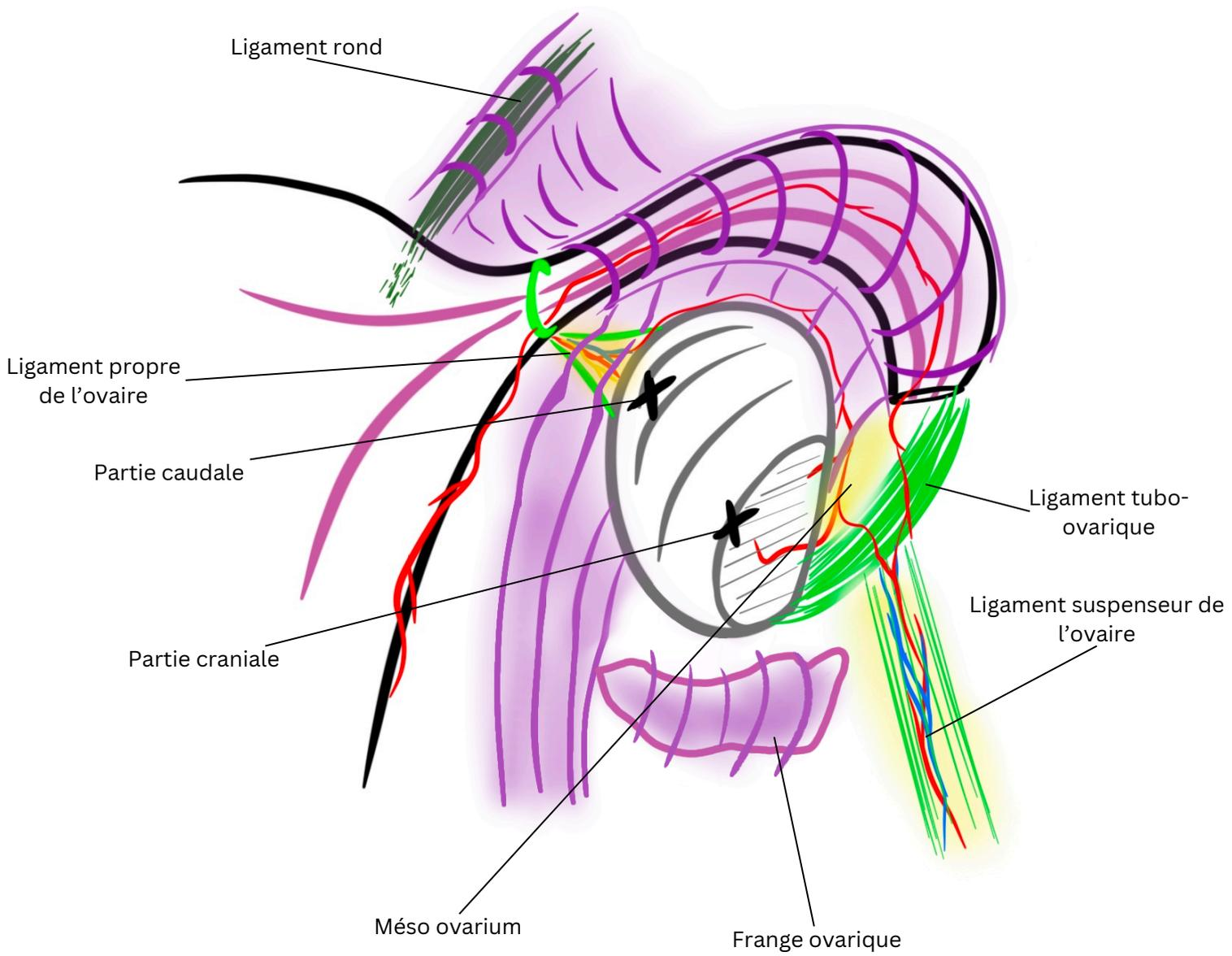

VUEDE LADES

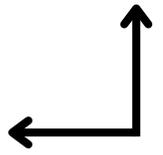

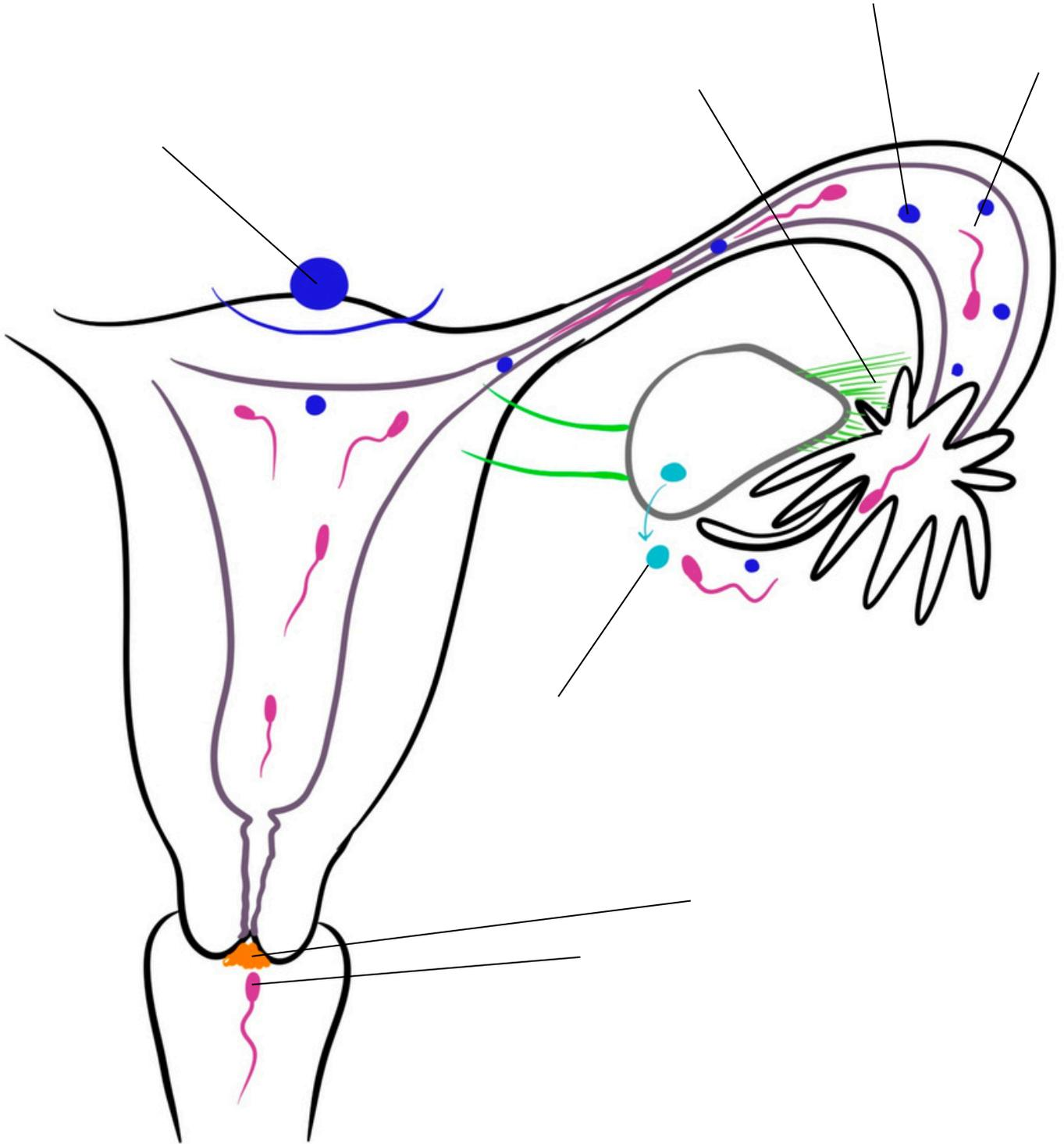

VUE POSTÉRIEURE DE LA MIGRATION DES SPERMATOZOÏDES



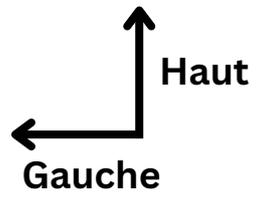

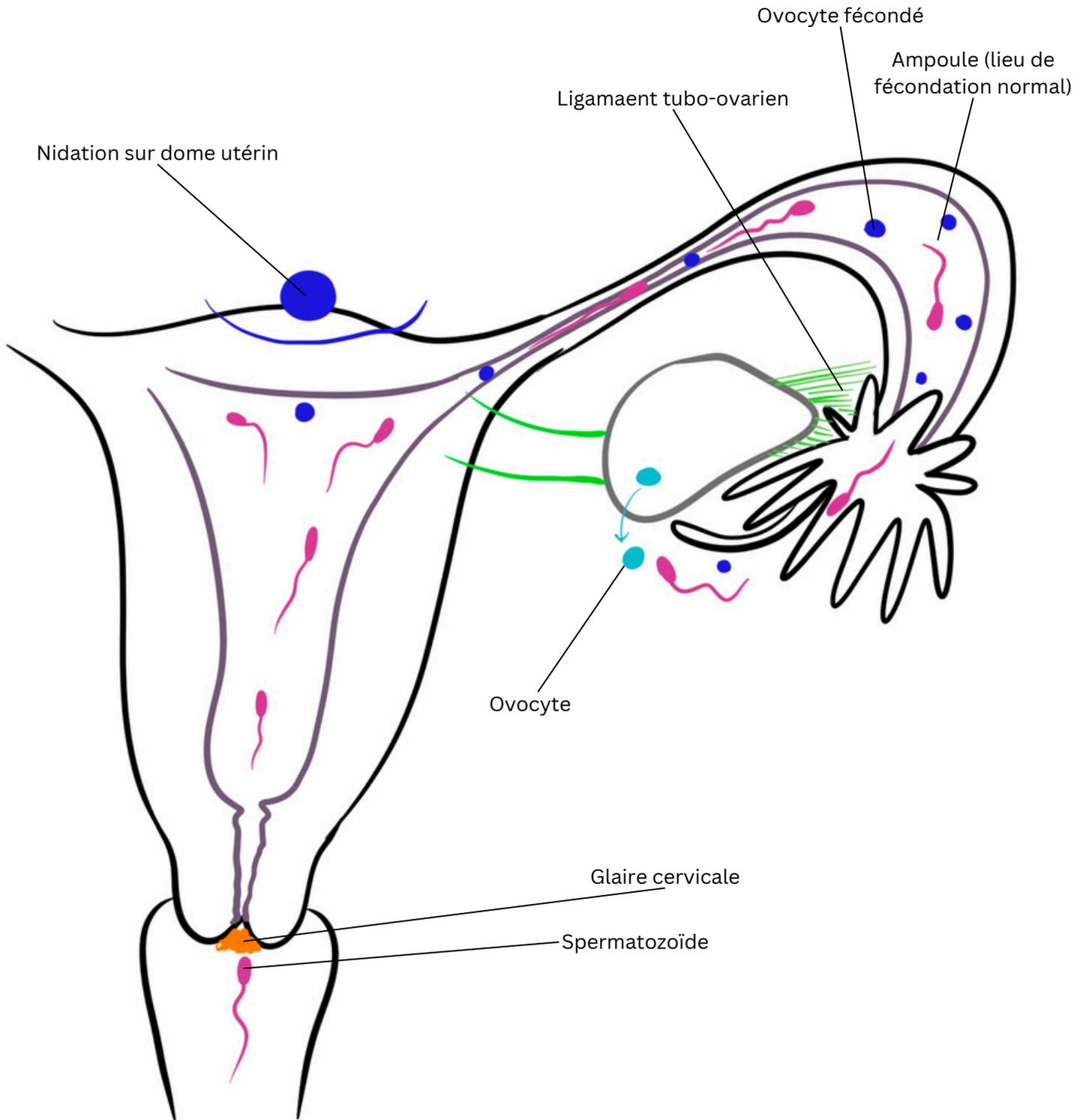

MORPHOLOGIEDE

.....



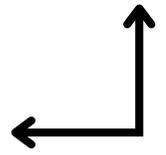

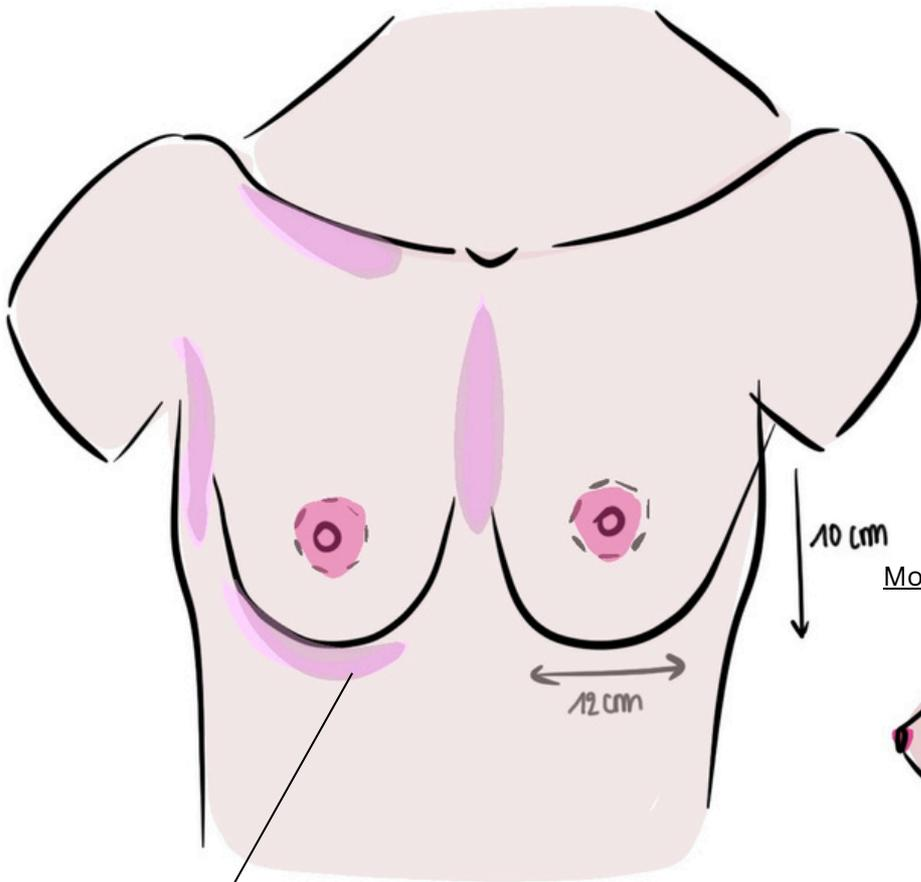

Relief muscle pectoral

Morphologie:



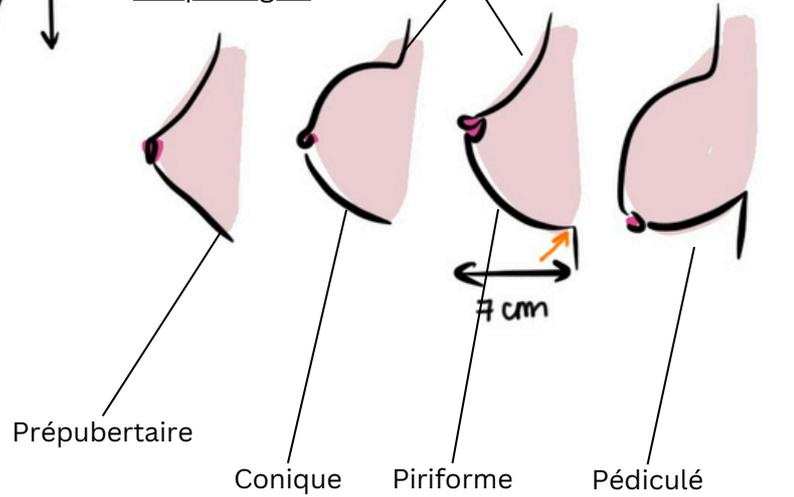

Prépubertaire

Conique

Piriforme

Pédiculé

MORPHOLOGIE EXTERNE DE LA GLANDE MAMMAIRE



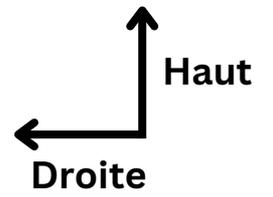

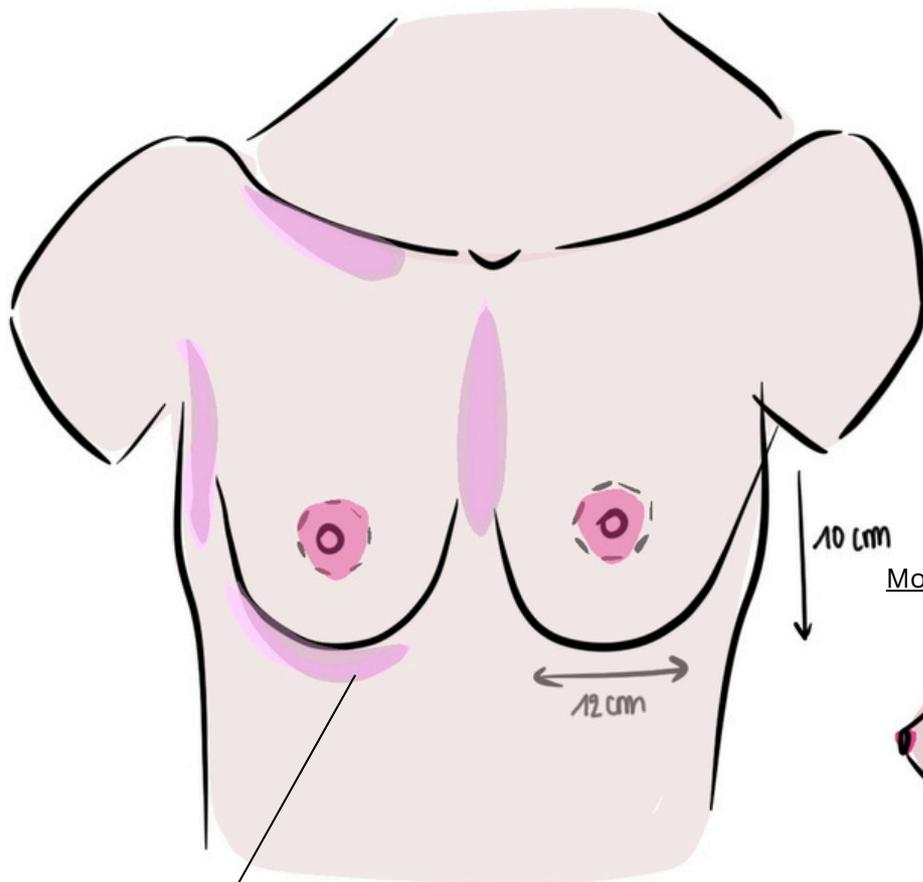

Relief muscle pectoral

Morphologie:

Prépubertaire

Conique

Piriforme

Pédiculé

Activité génitale



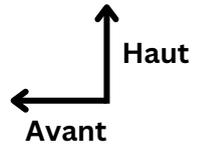

7 cm

MORPHOLOGIEDE

.....

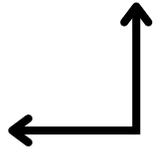

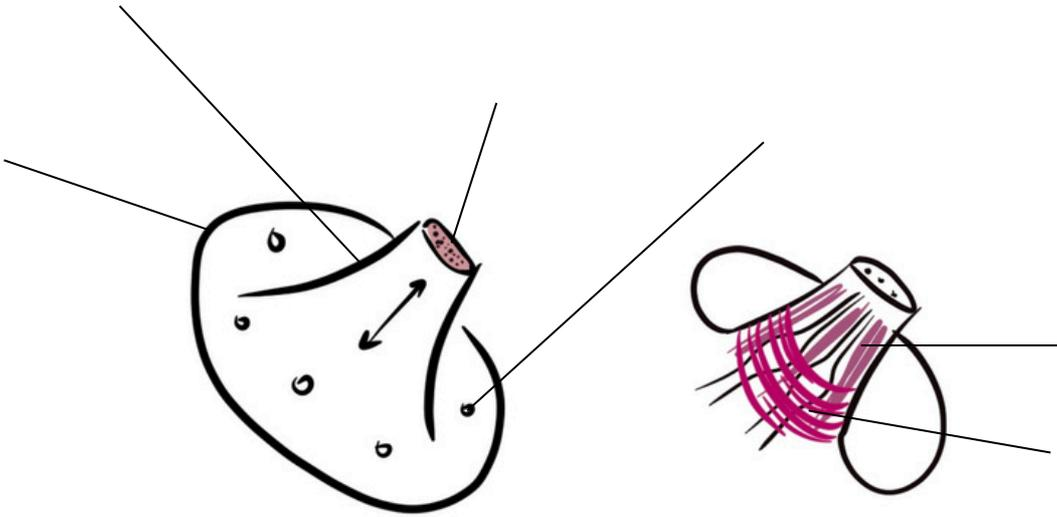

.....

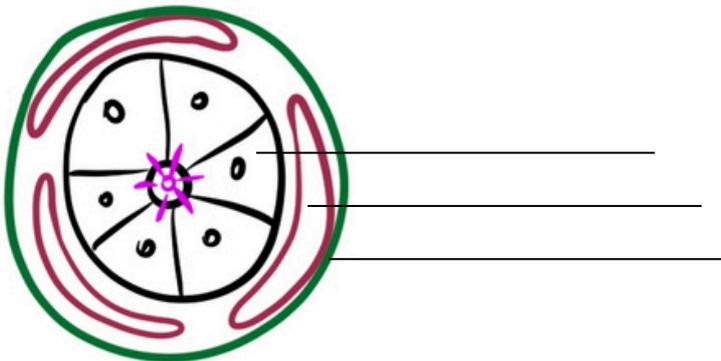

MORPHOLOGIE INTERNE DE LA GLANDE

MAMMAIRE



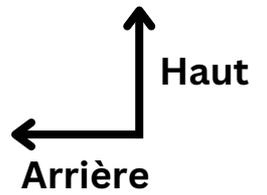

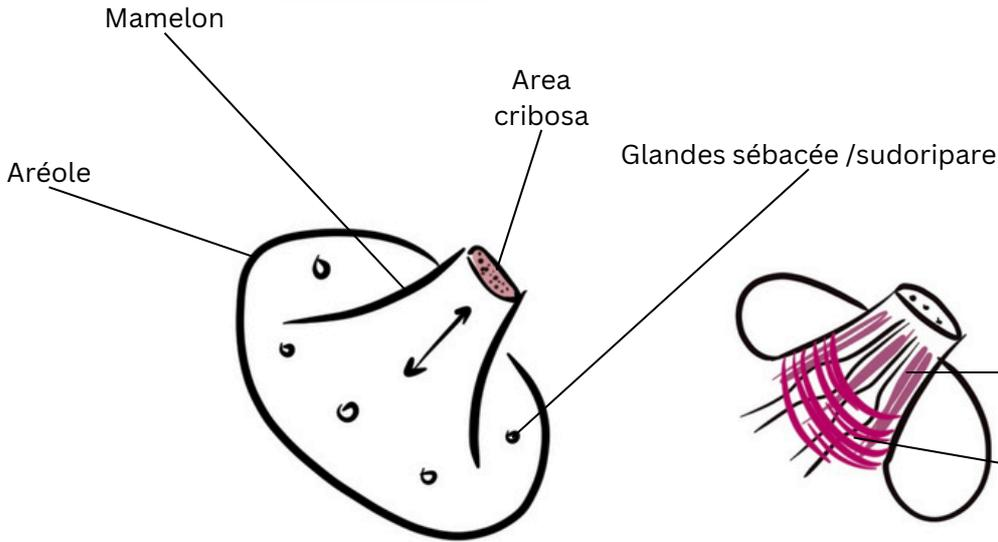

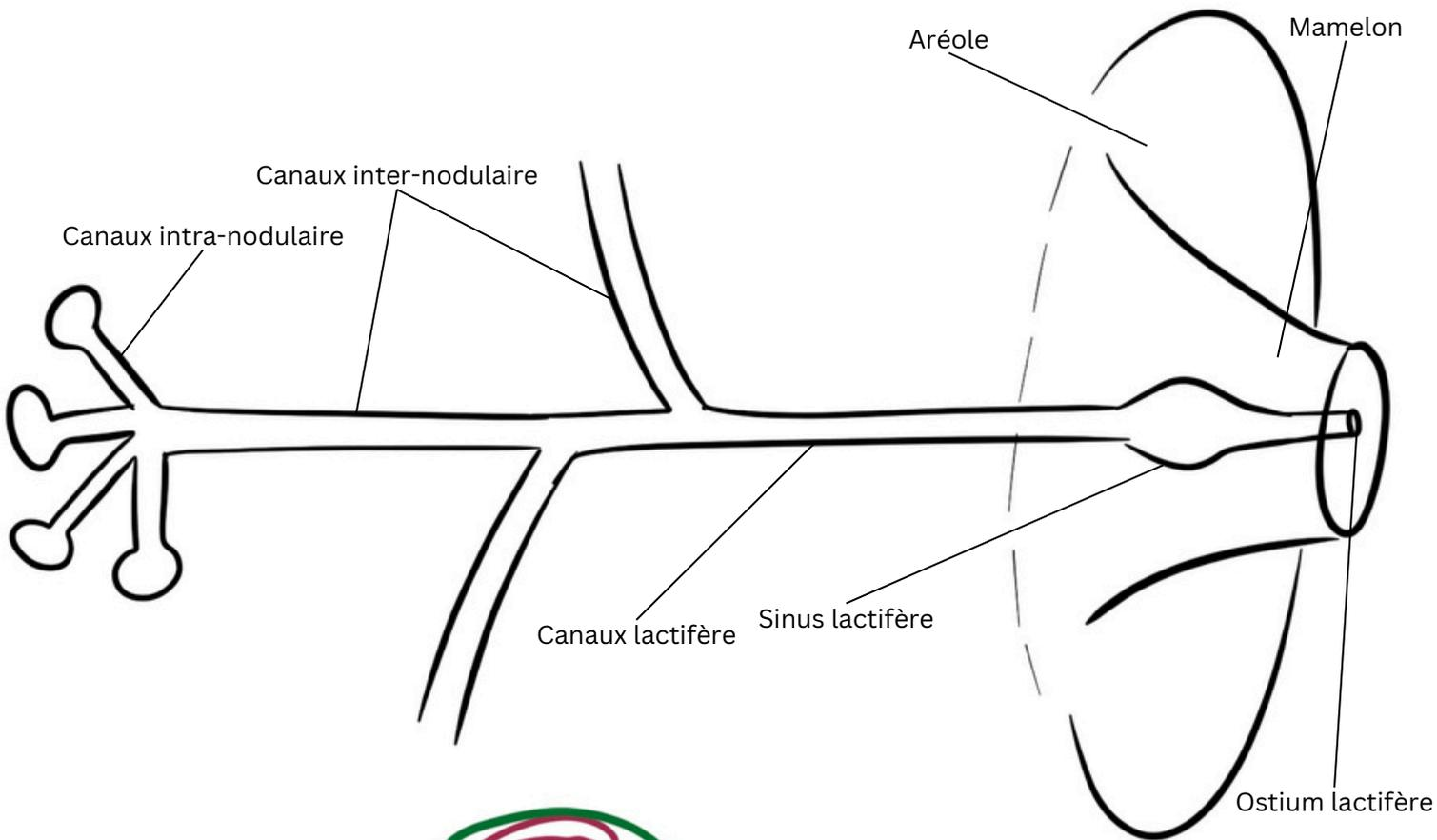

Acini :



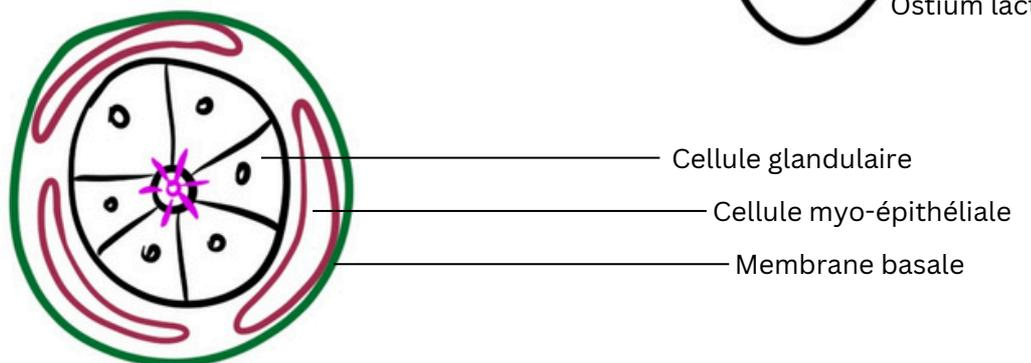

VUEDE LADE



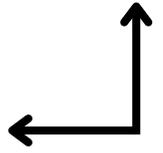

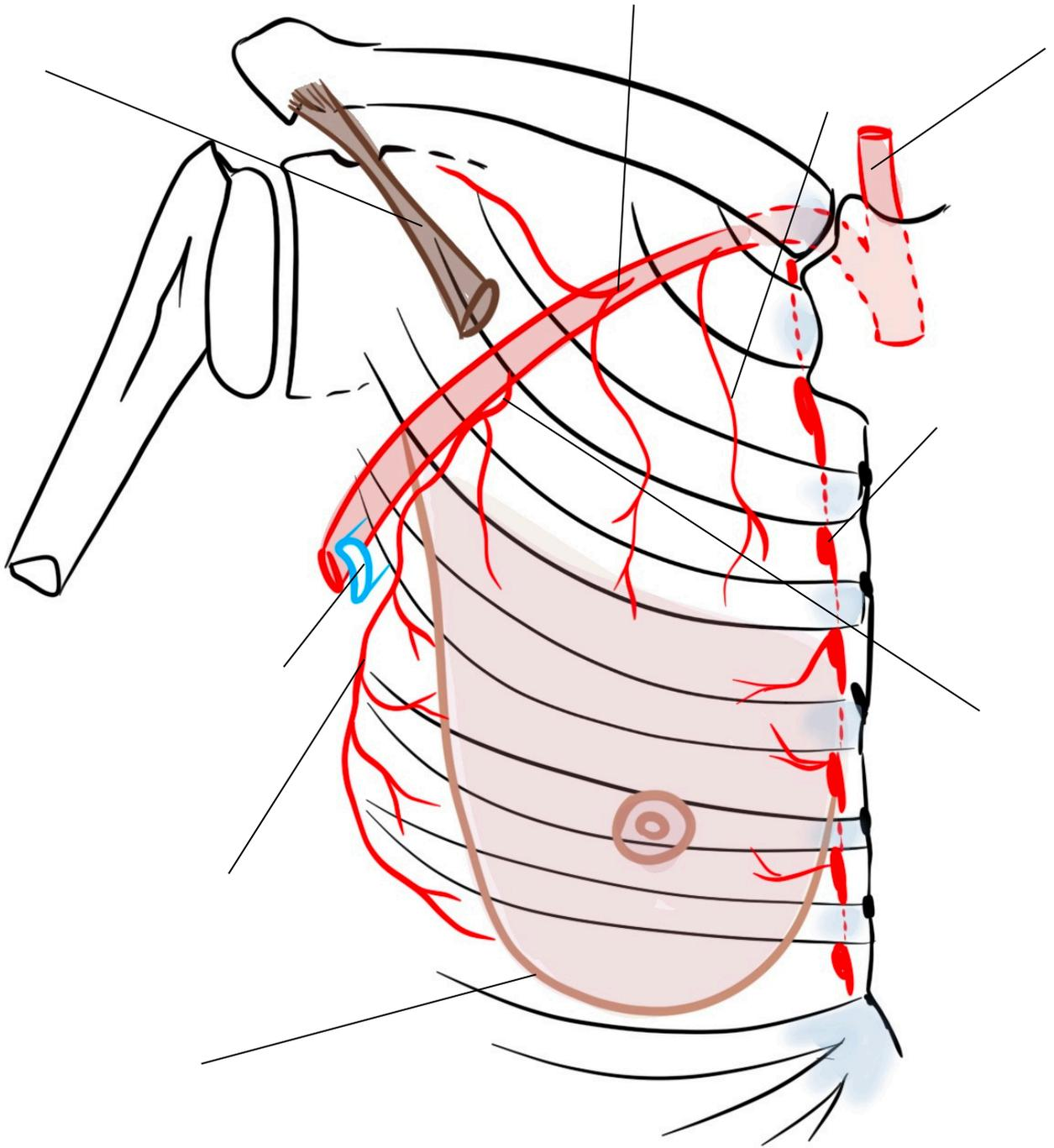

VUE ANTÉRIEURE DE LA VASCULARISATION DE LA GLANDE MAMMAIRE



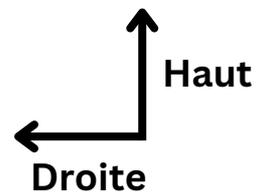

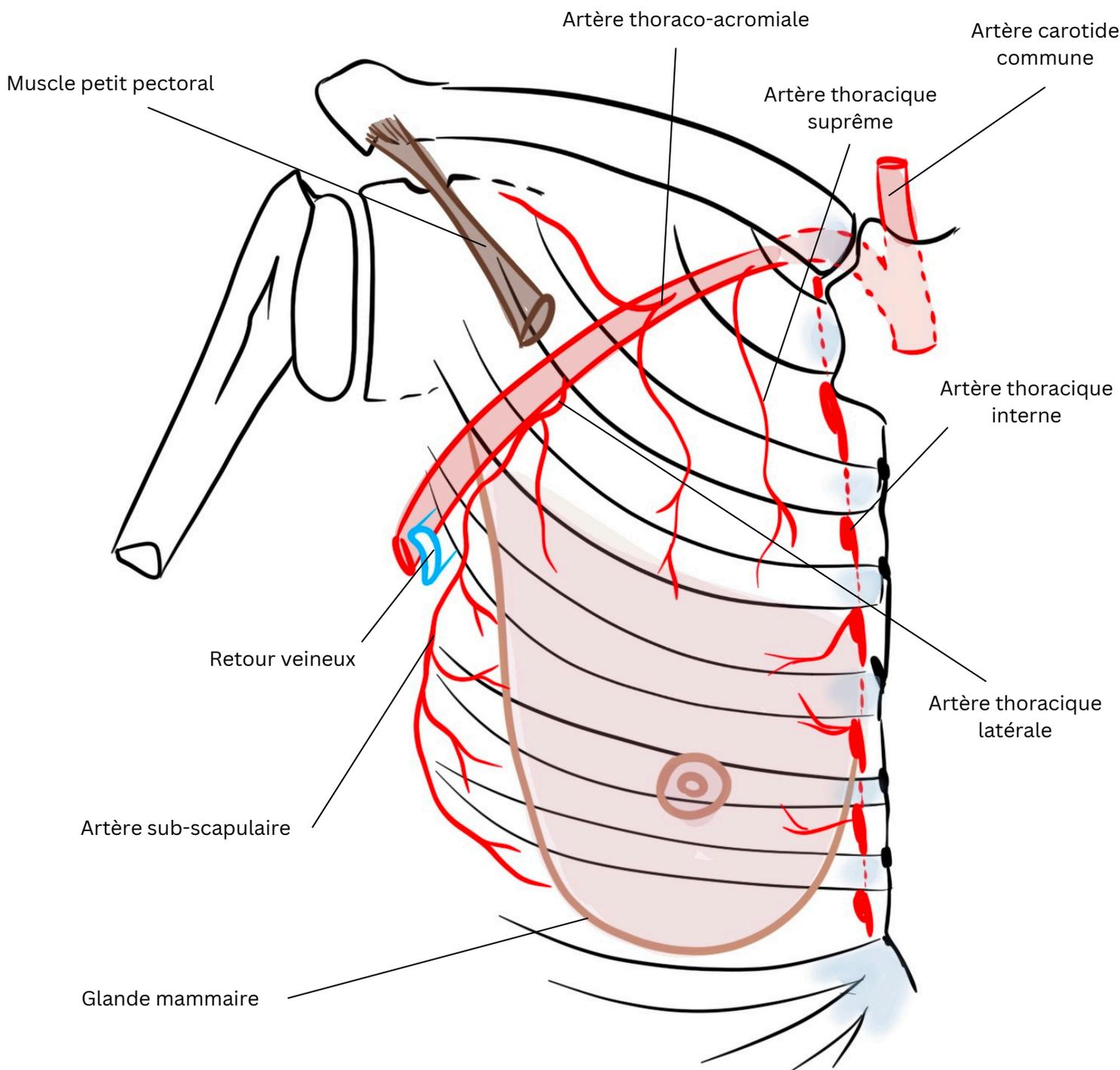

VUEDESDU



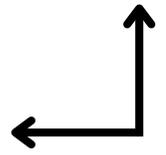

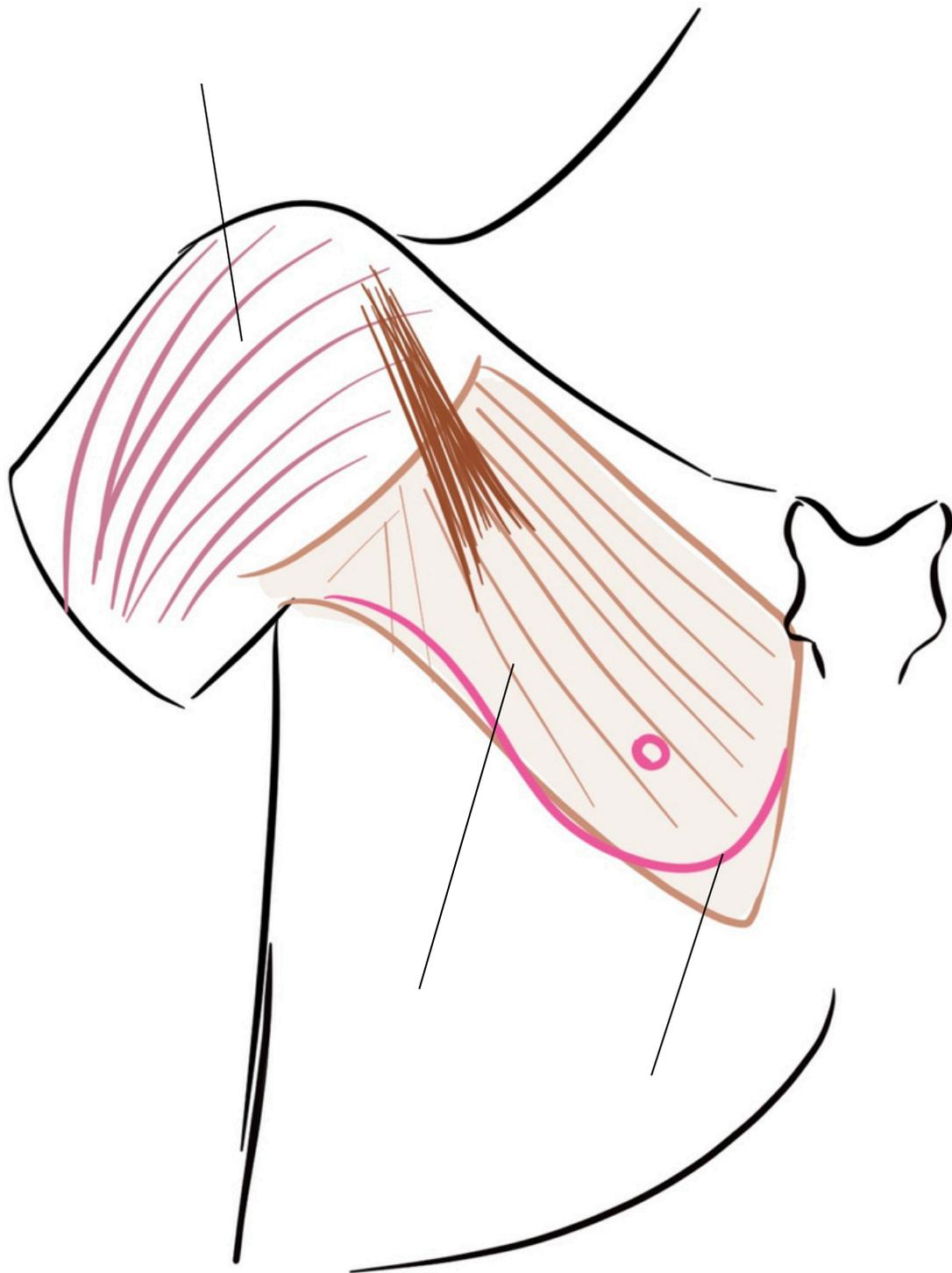

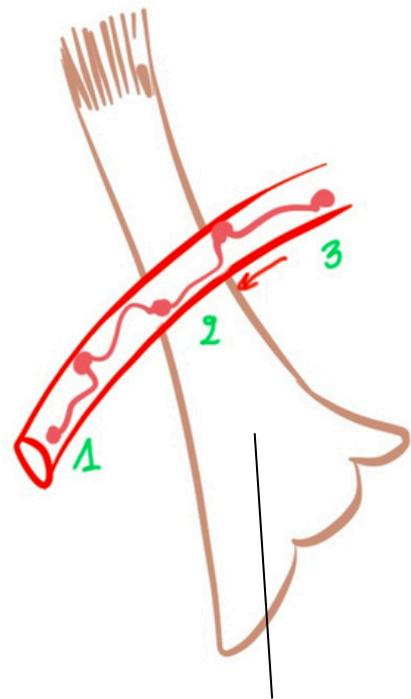

Étages de :

- 1.....
- 2.....
- 3.....

VUE ANTÉRIEURE DES MUSCLES DU THORAX



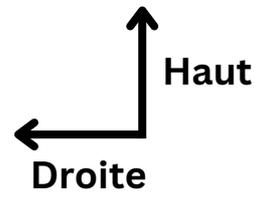

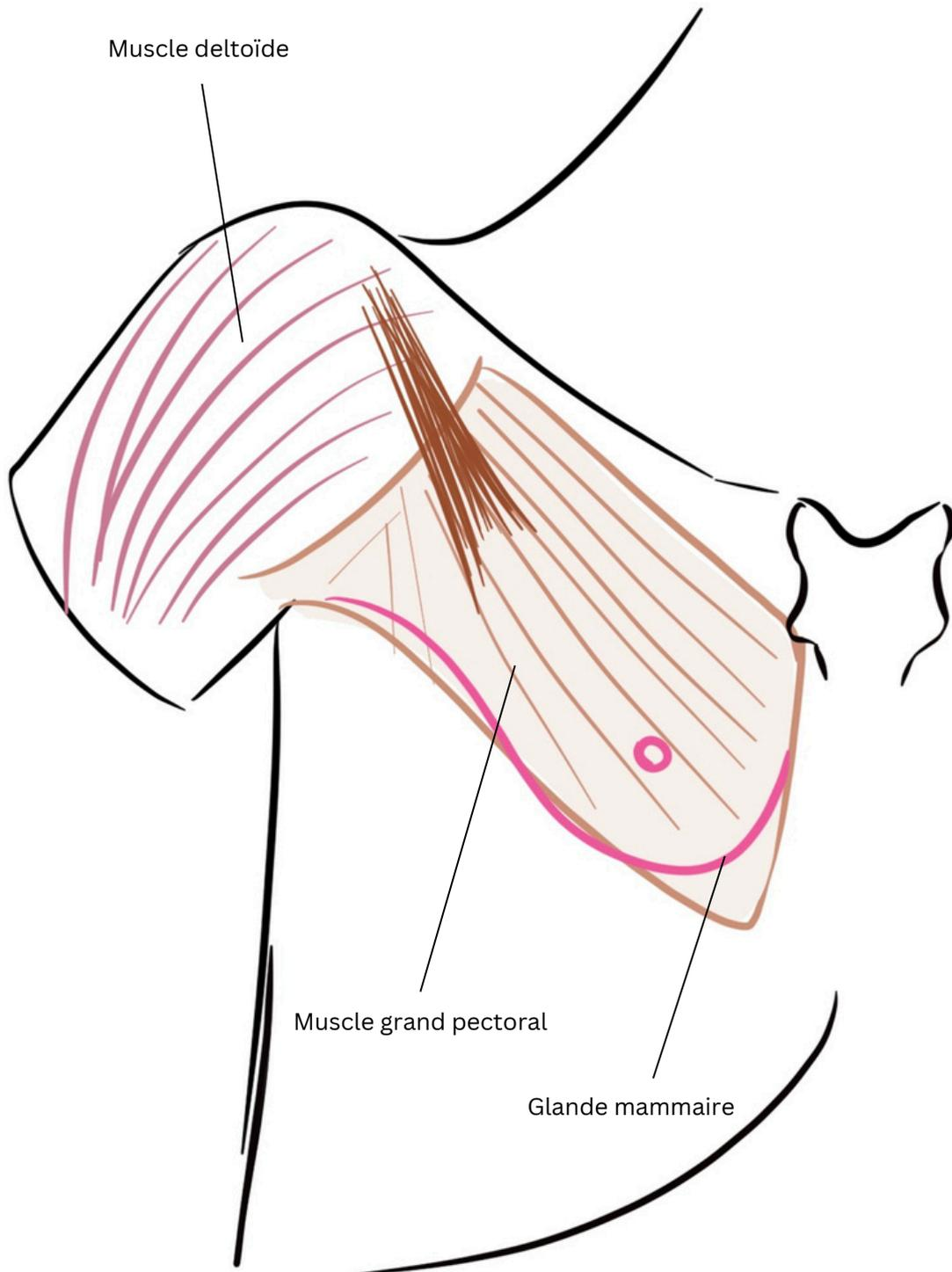

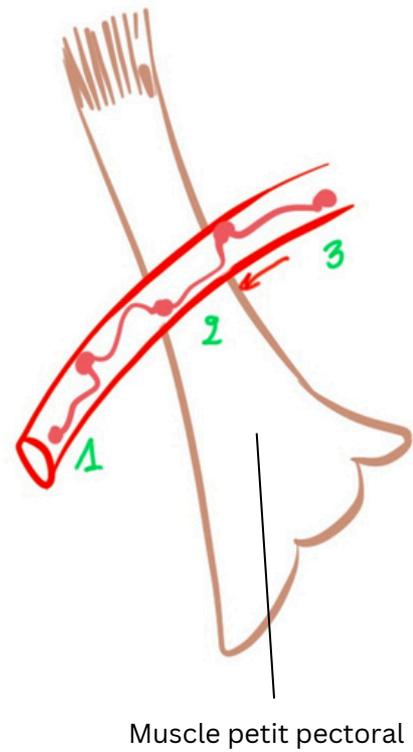

Étages de Berg :

1. Après le muscle
2. Sous le muscle
3. Avant le muscle

VUEDE



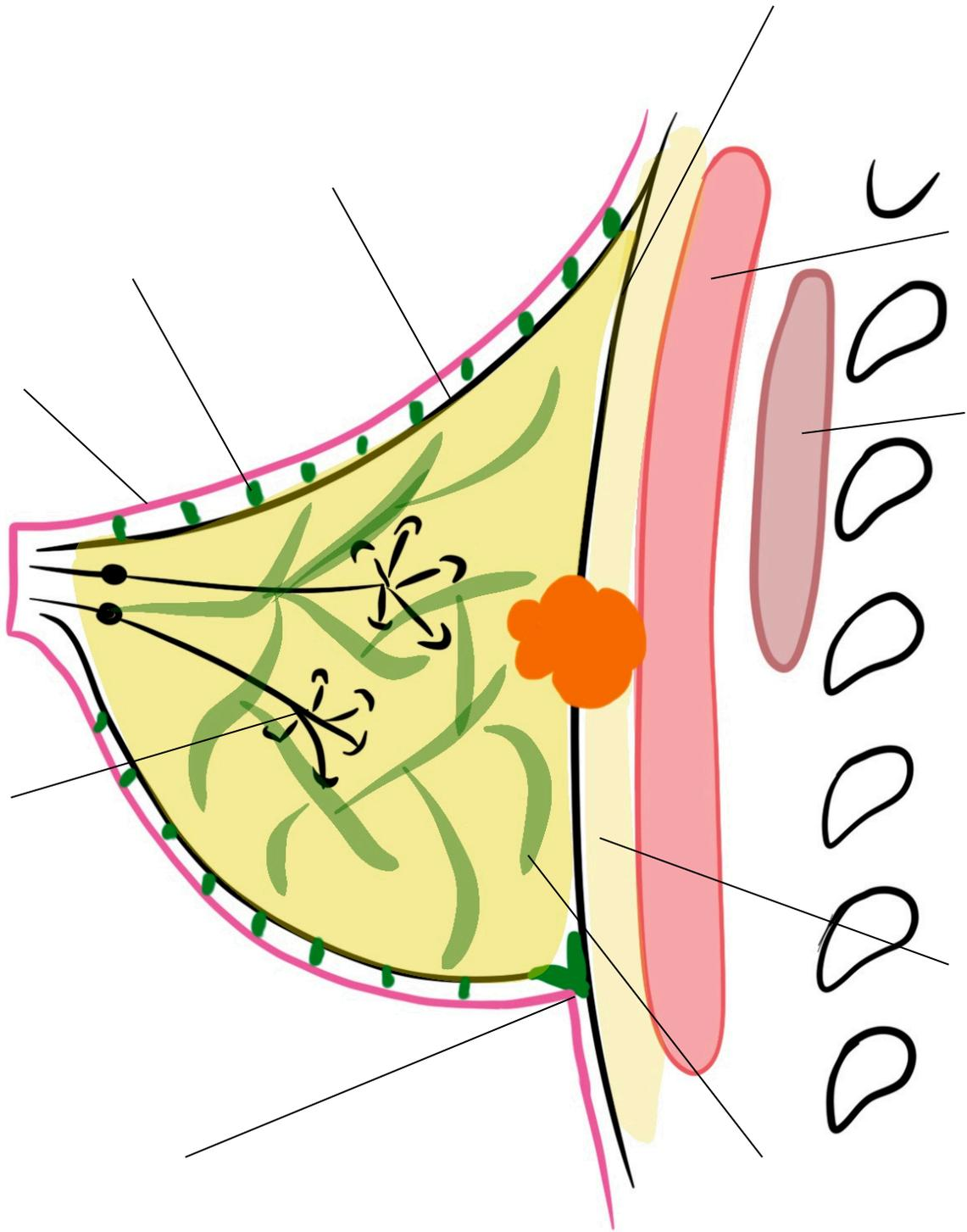

VUE LATÉRALE DE LA GLANDE MAMMAIRE



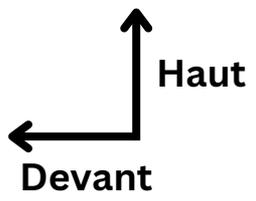

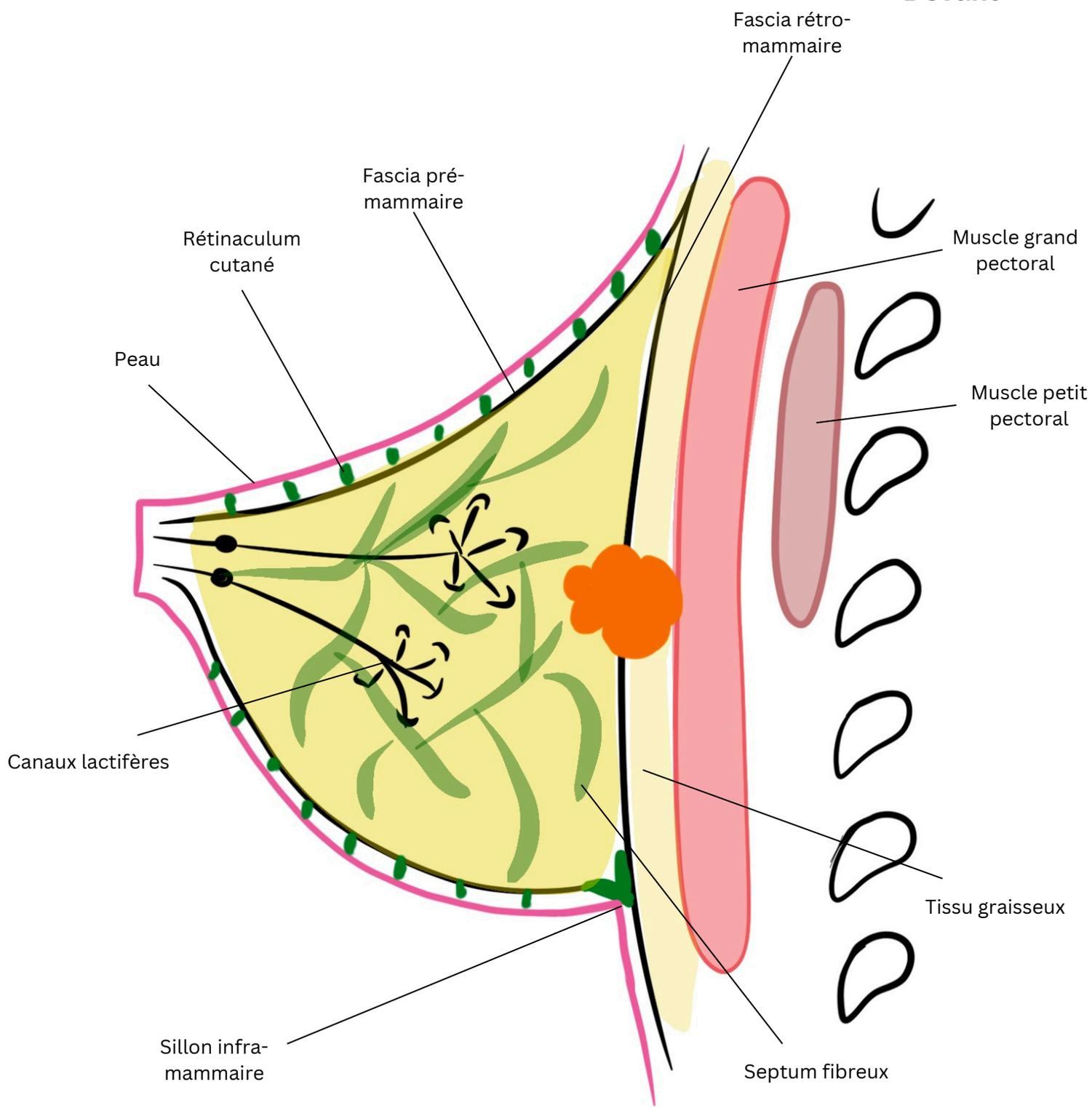

VUEDU PETIT BASSIN



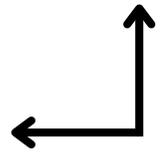

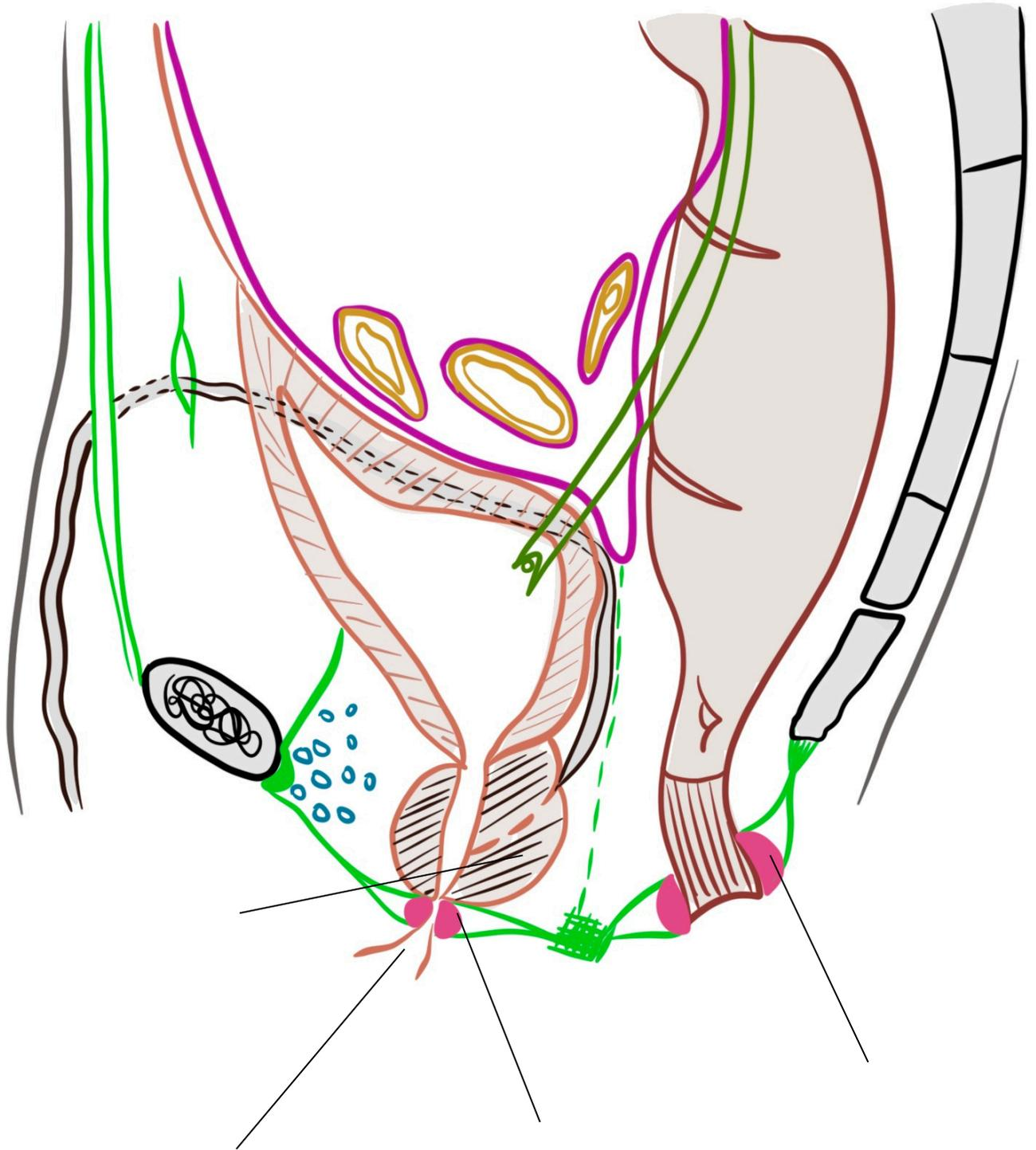

VUE LATÉRALE DU PETIT BASSIN MASCULIN



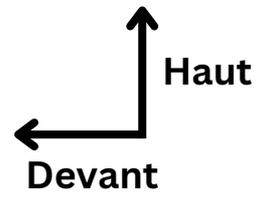

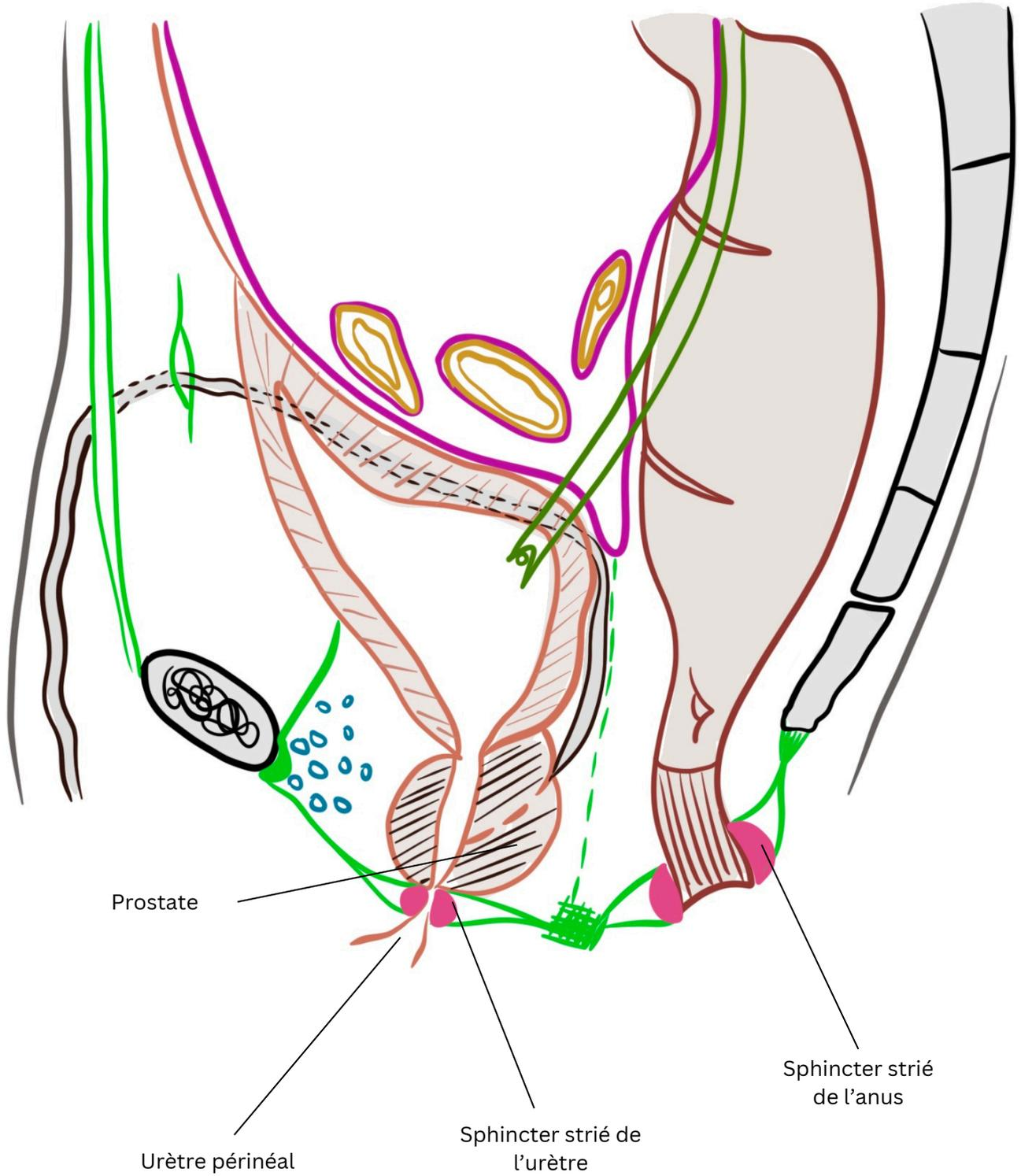

VUEDE LA



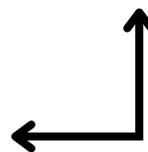

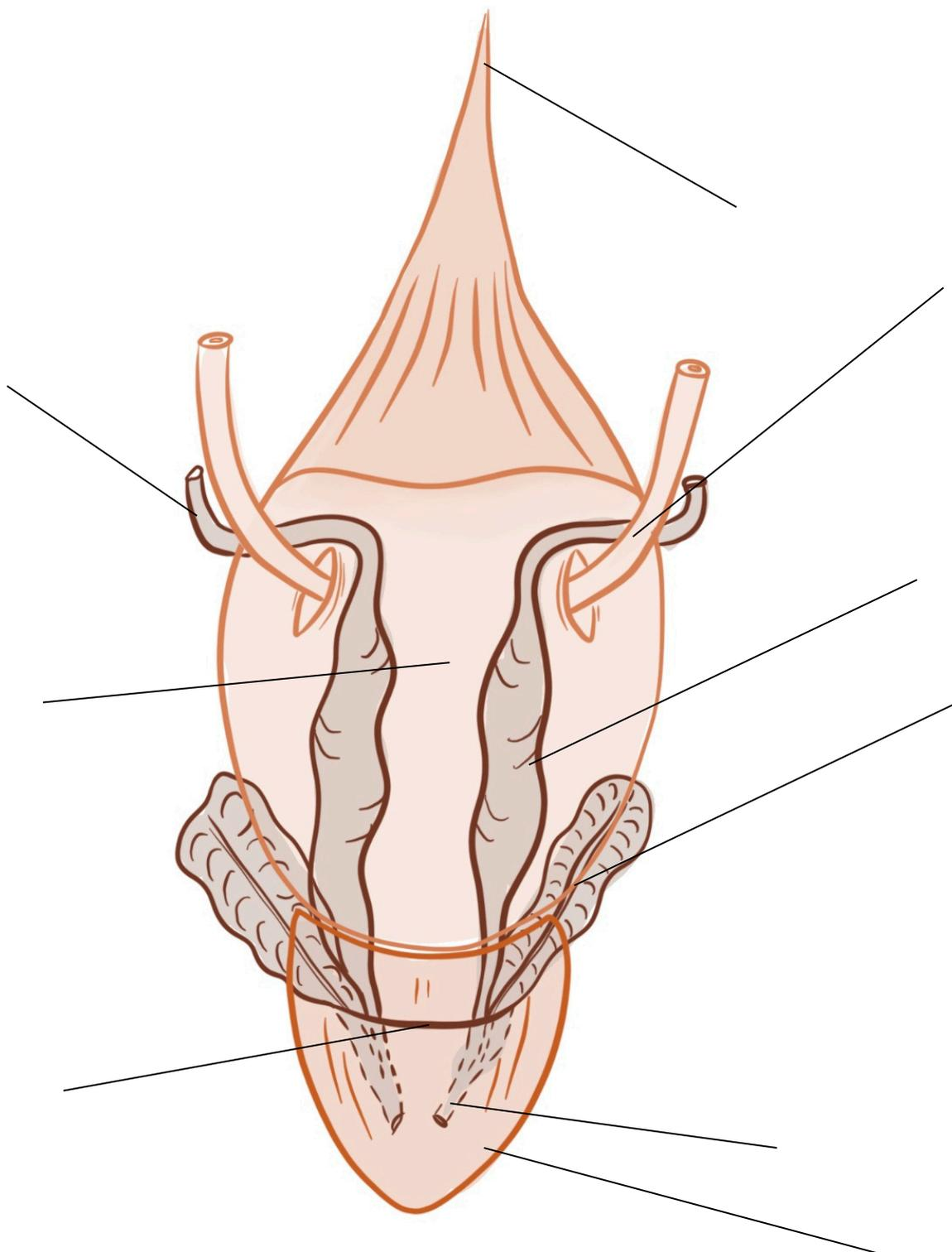

VUE POSTÉRIEURE DE LA VESSIE



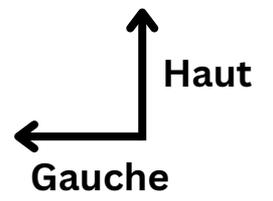

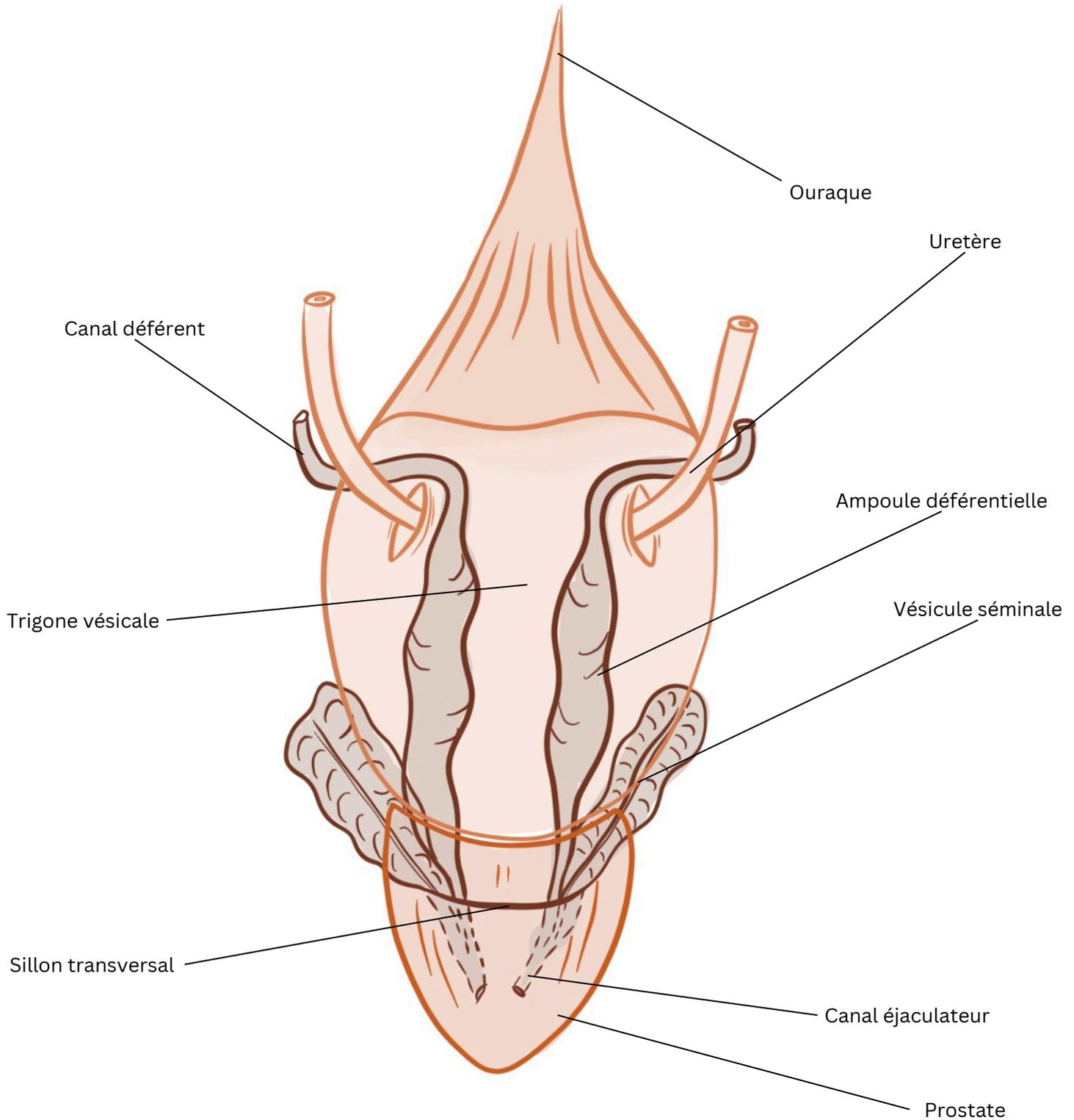

VUEDE LA



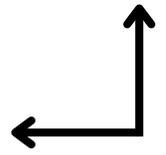

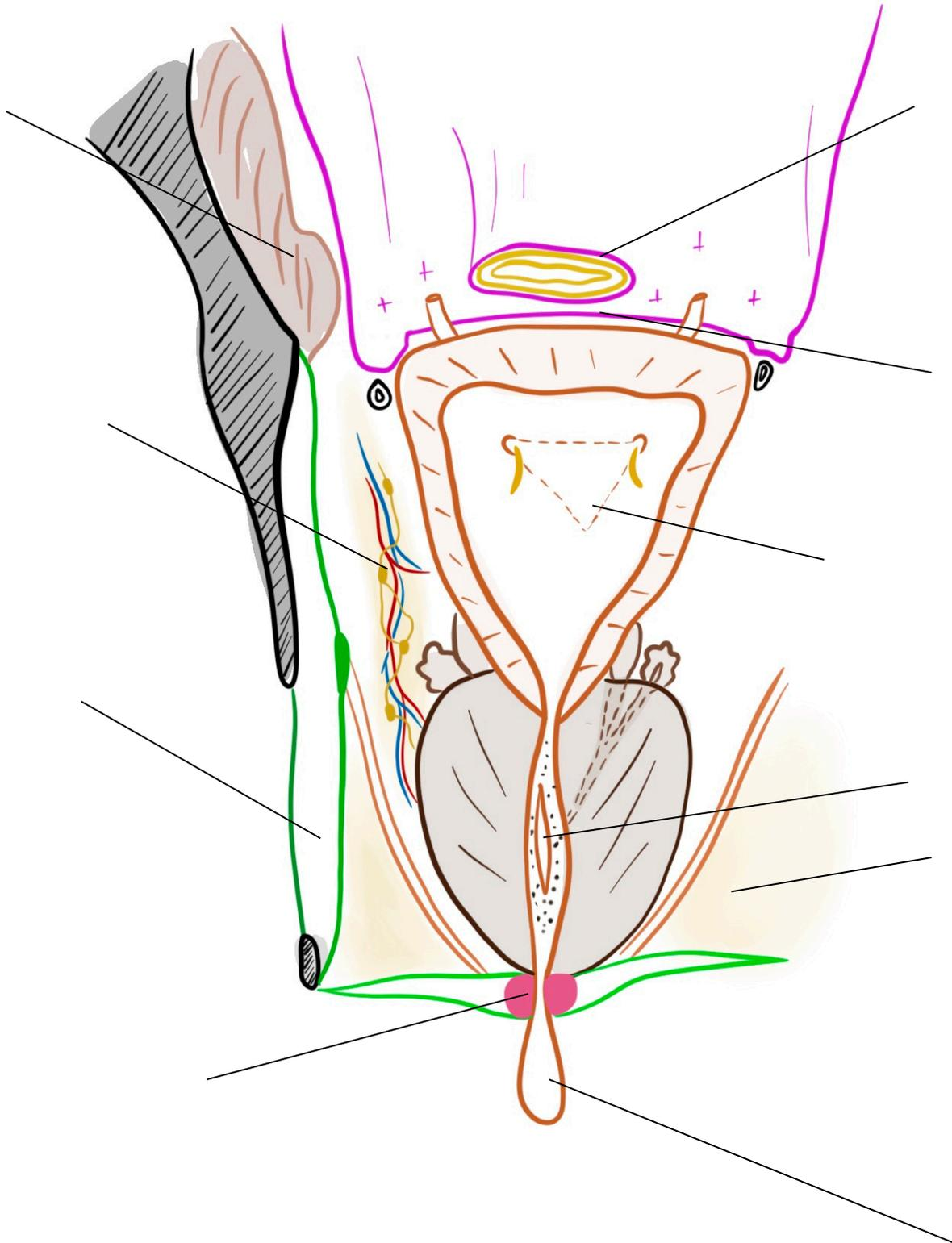

VUE FRONTALE DE LA PROSTATE



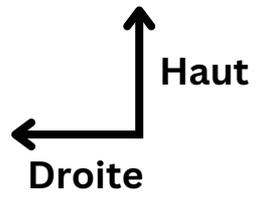

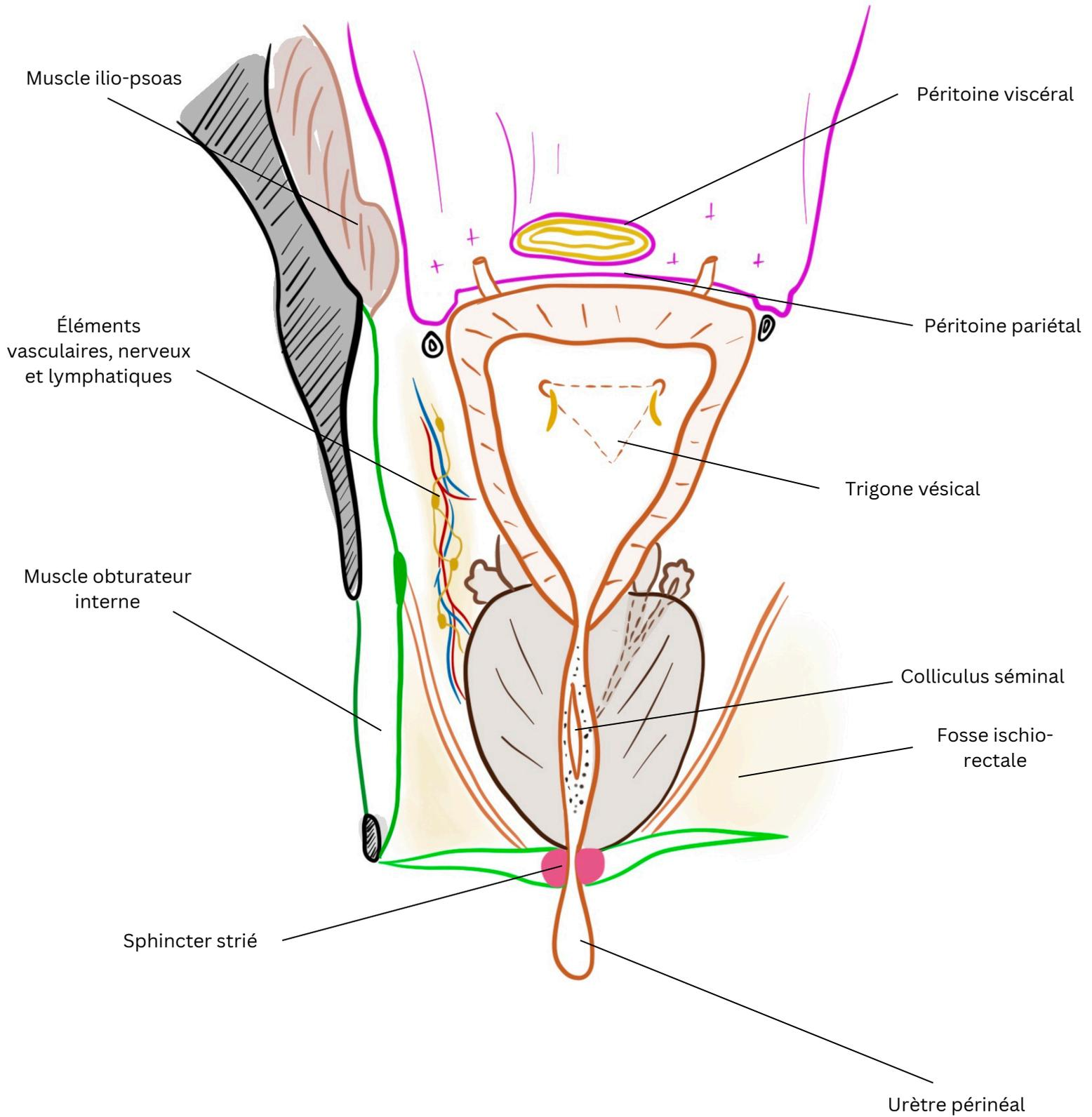

COUPEDES



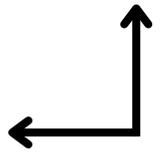

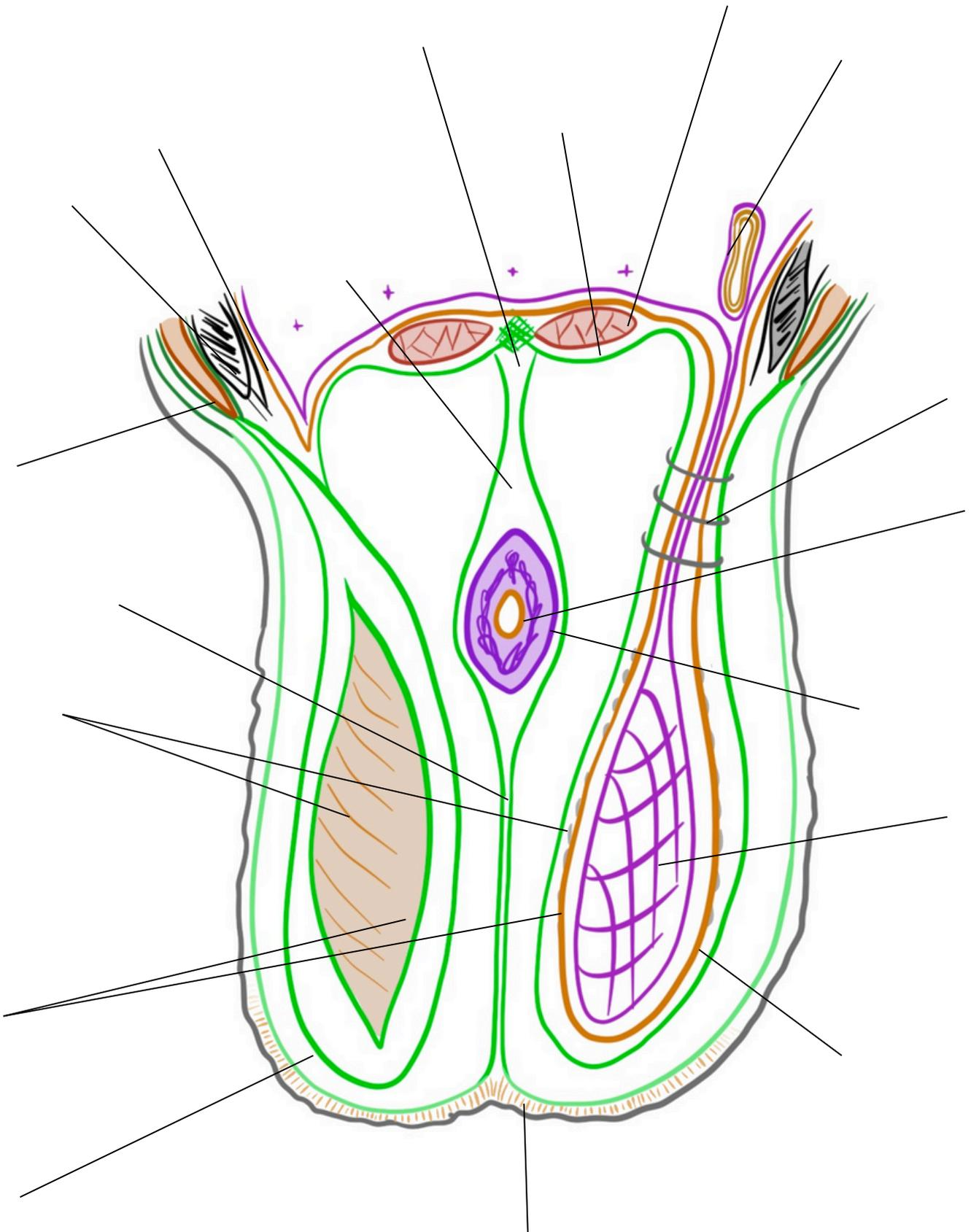

COUPE FRONTALE DES BOURSES



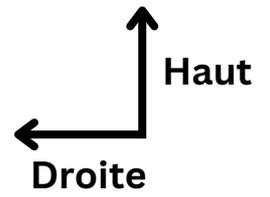

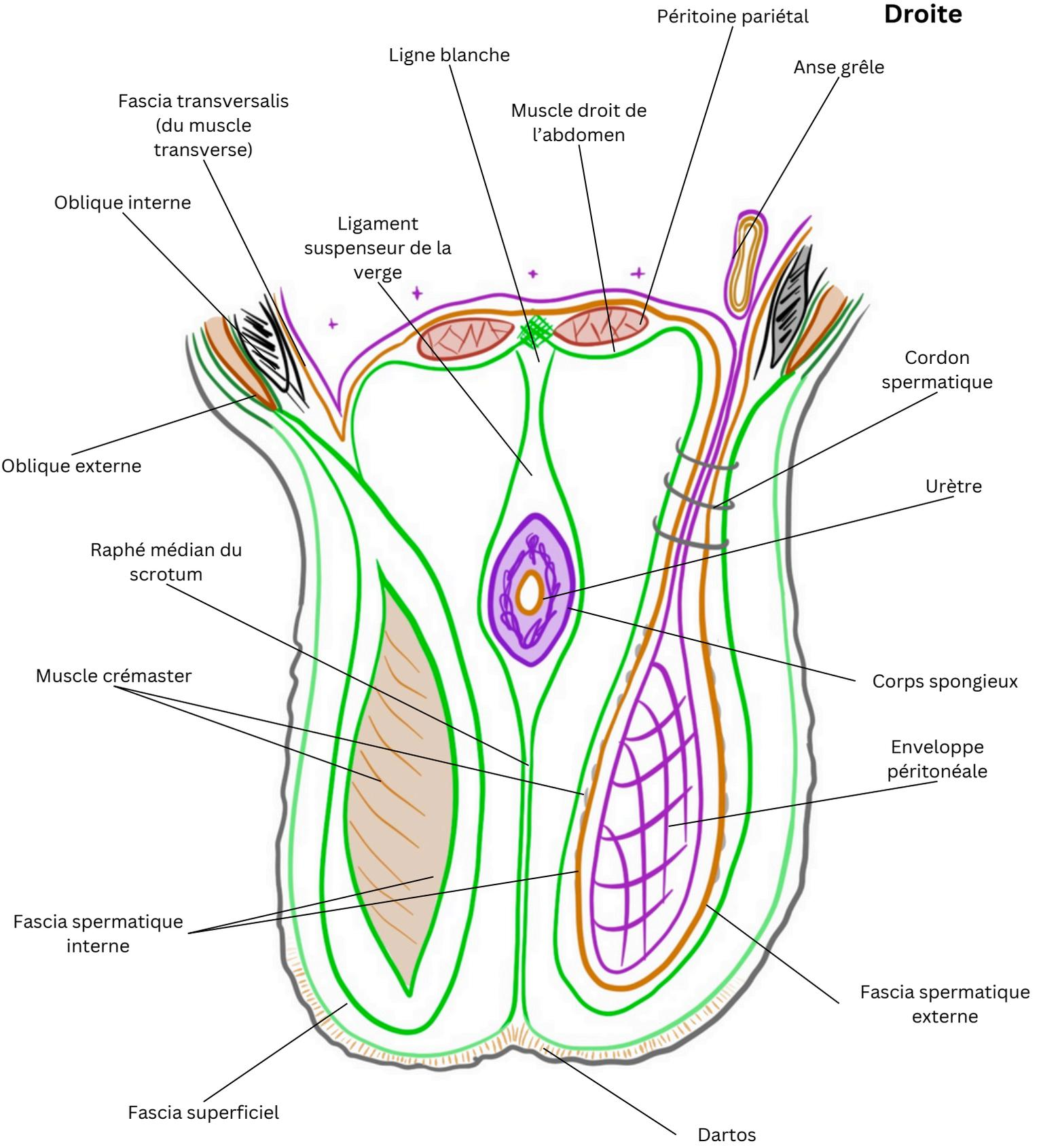

MORPHOLOGIEDU



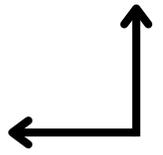

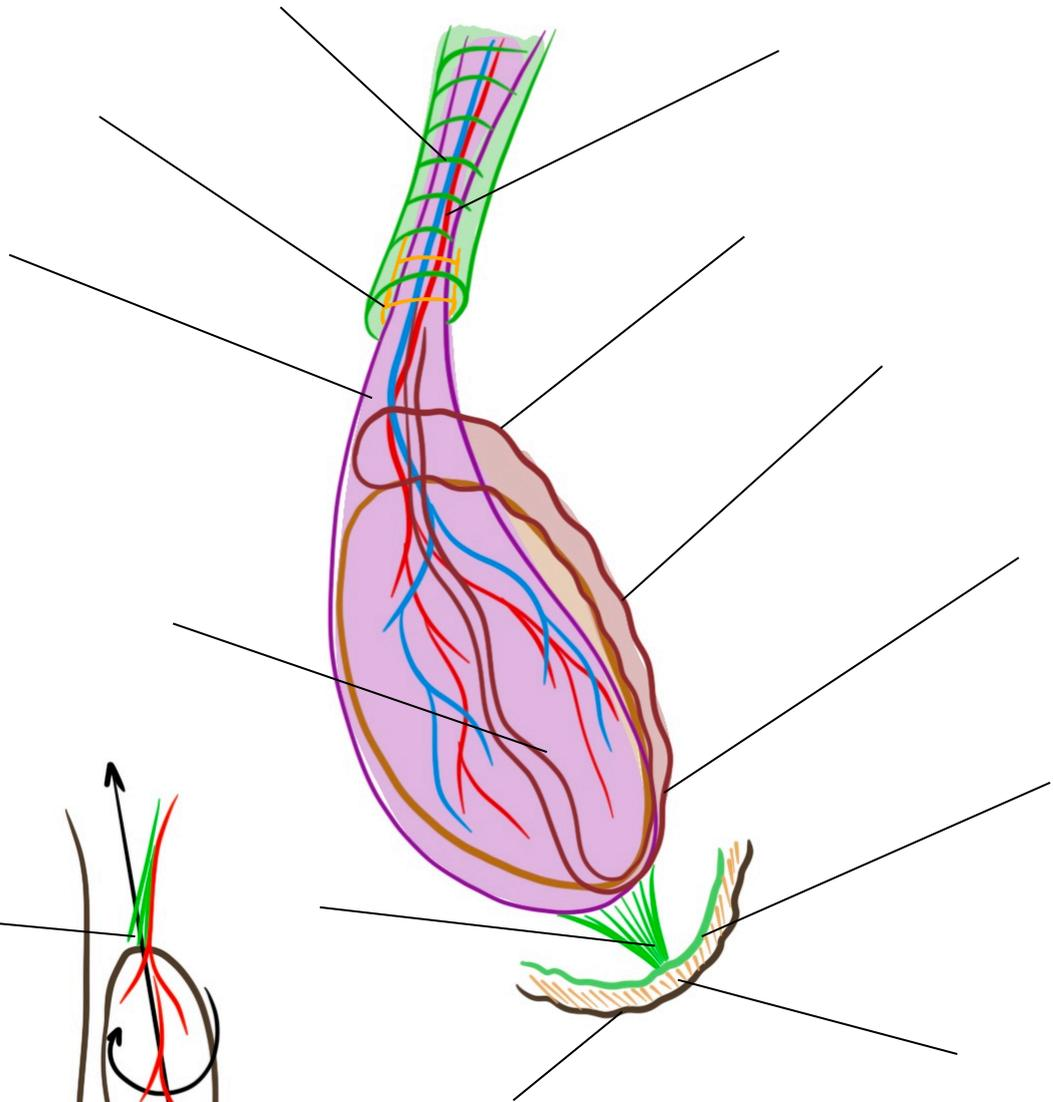

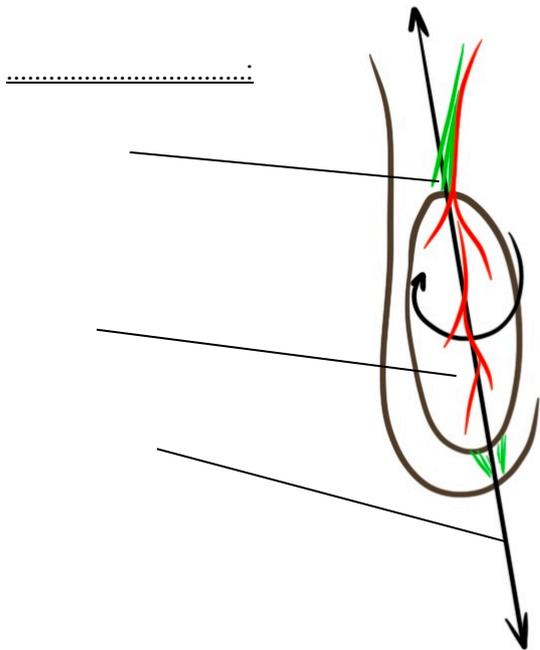

MORPHOLOGIE INTERNE DU TESTICULE



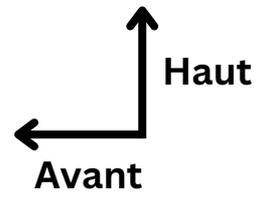

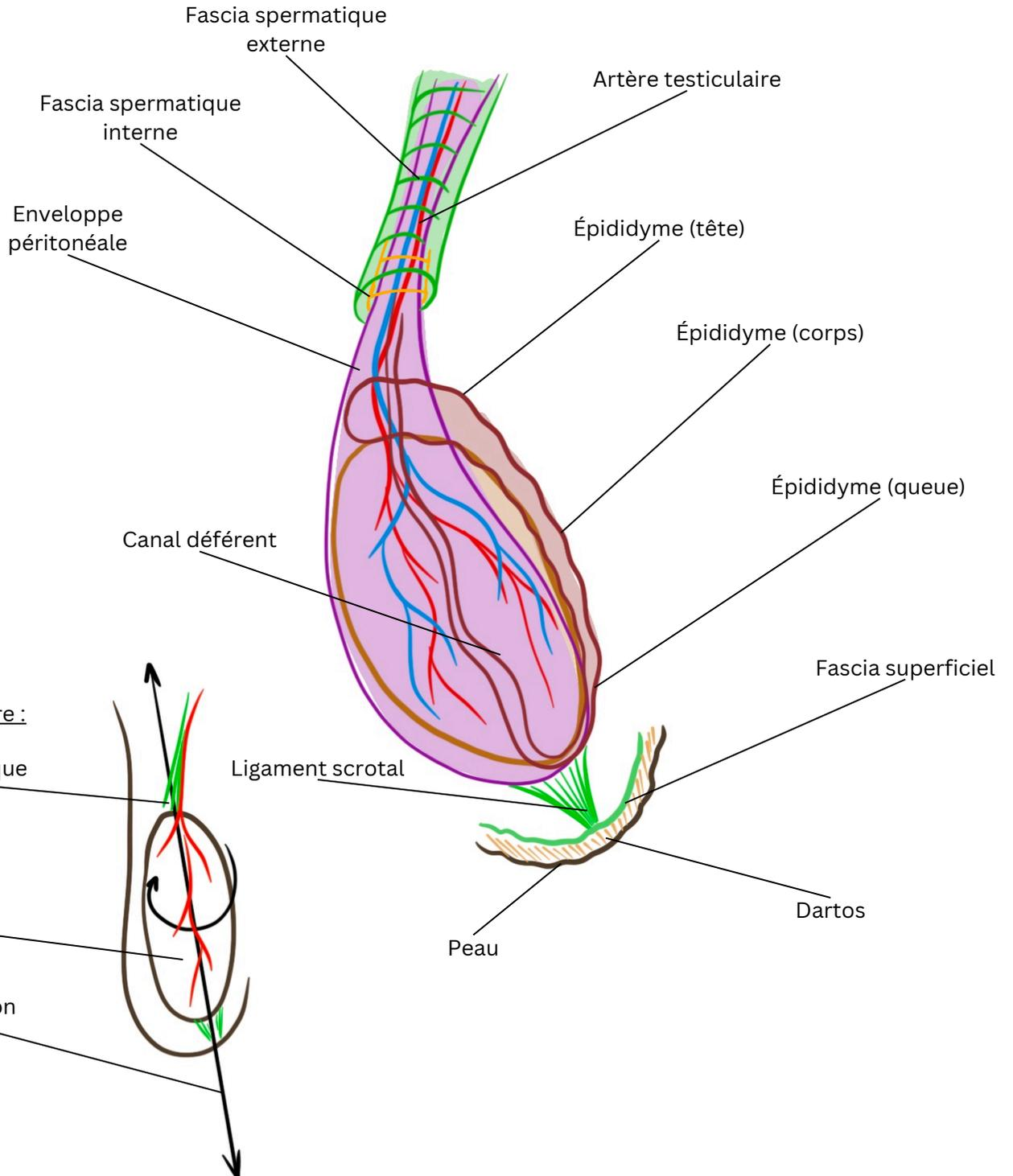

COUPEDE LA



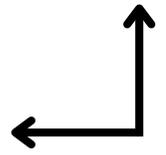

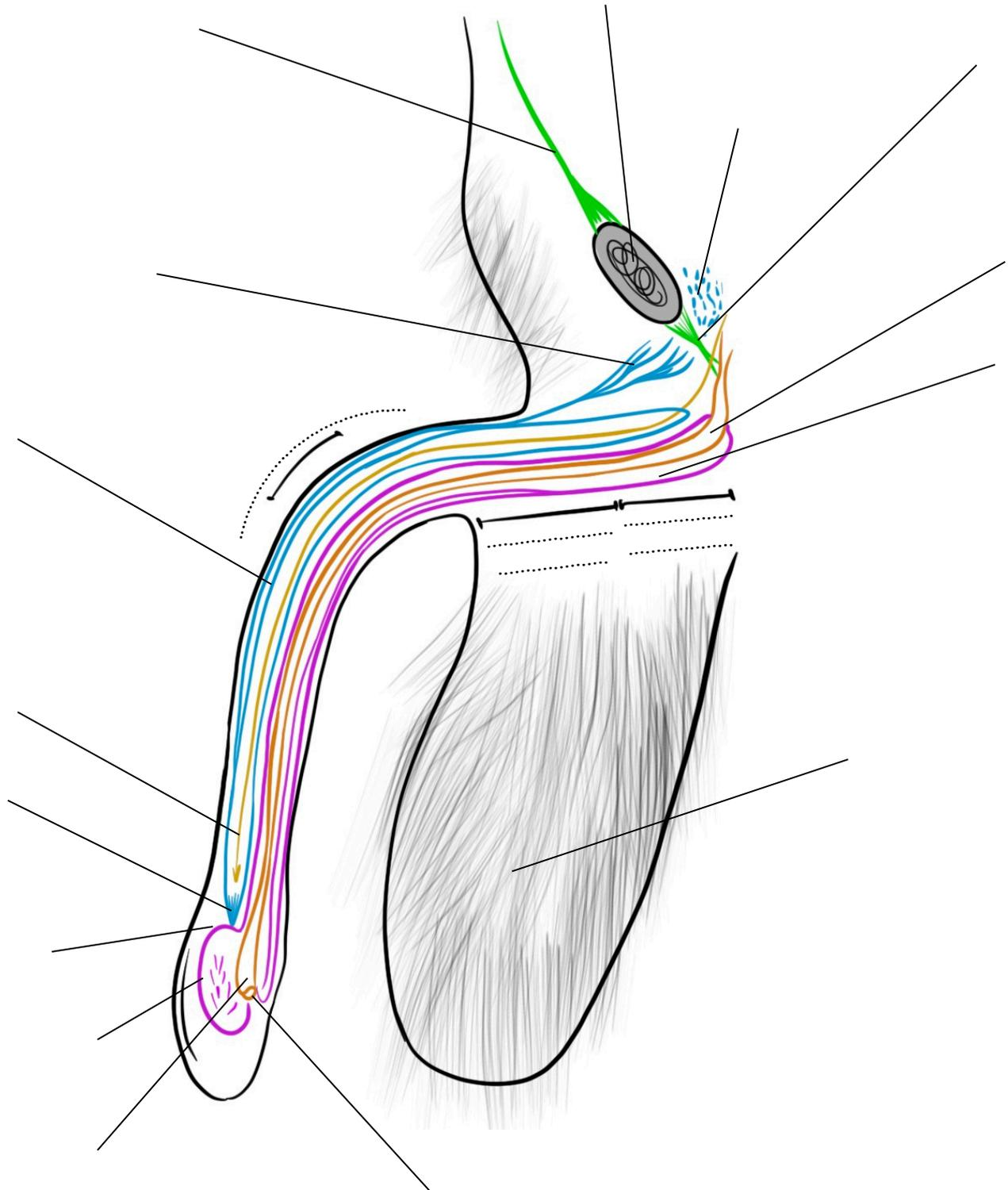

COUPE SAGITTALE DE LA VERGE



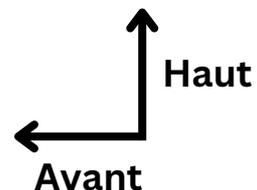

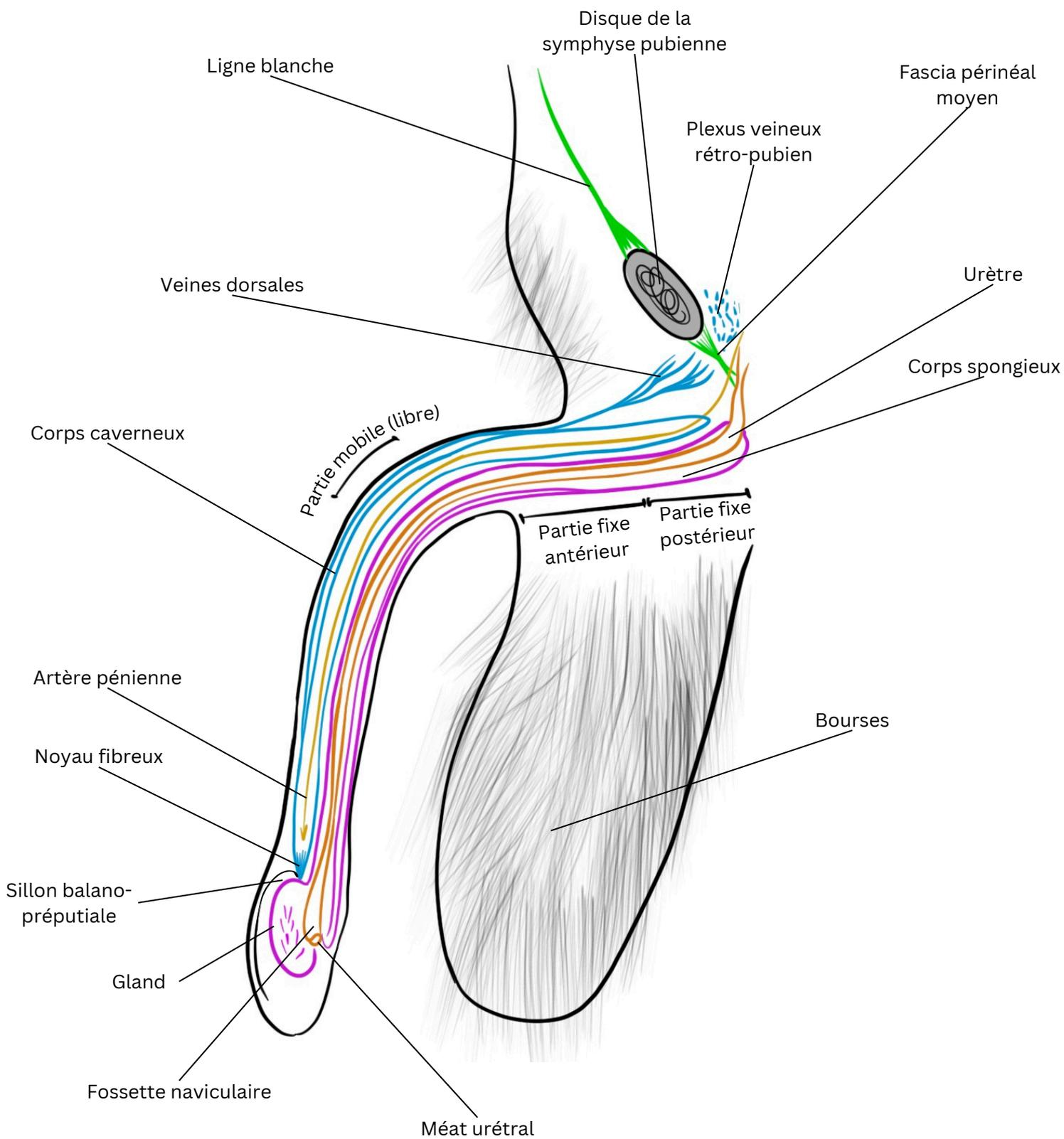

VUEDU



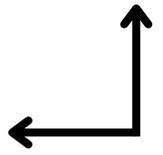

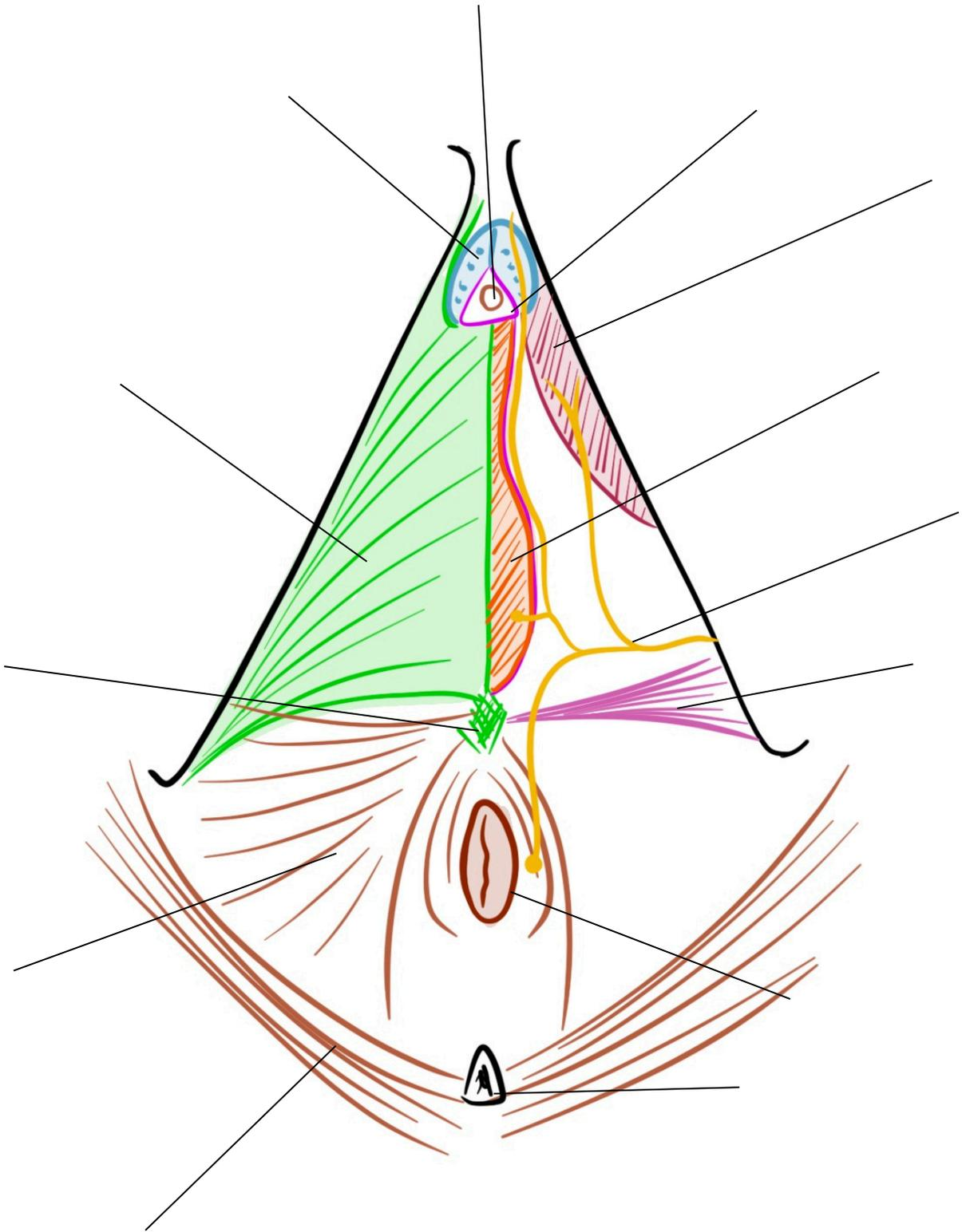

VUE INFÉRIEURE DU PÉNIS



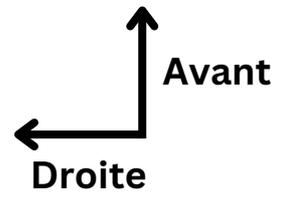

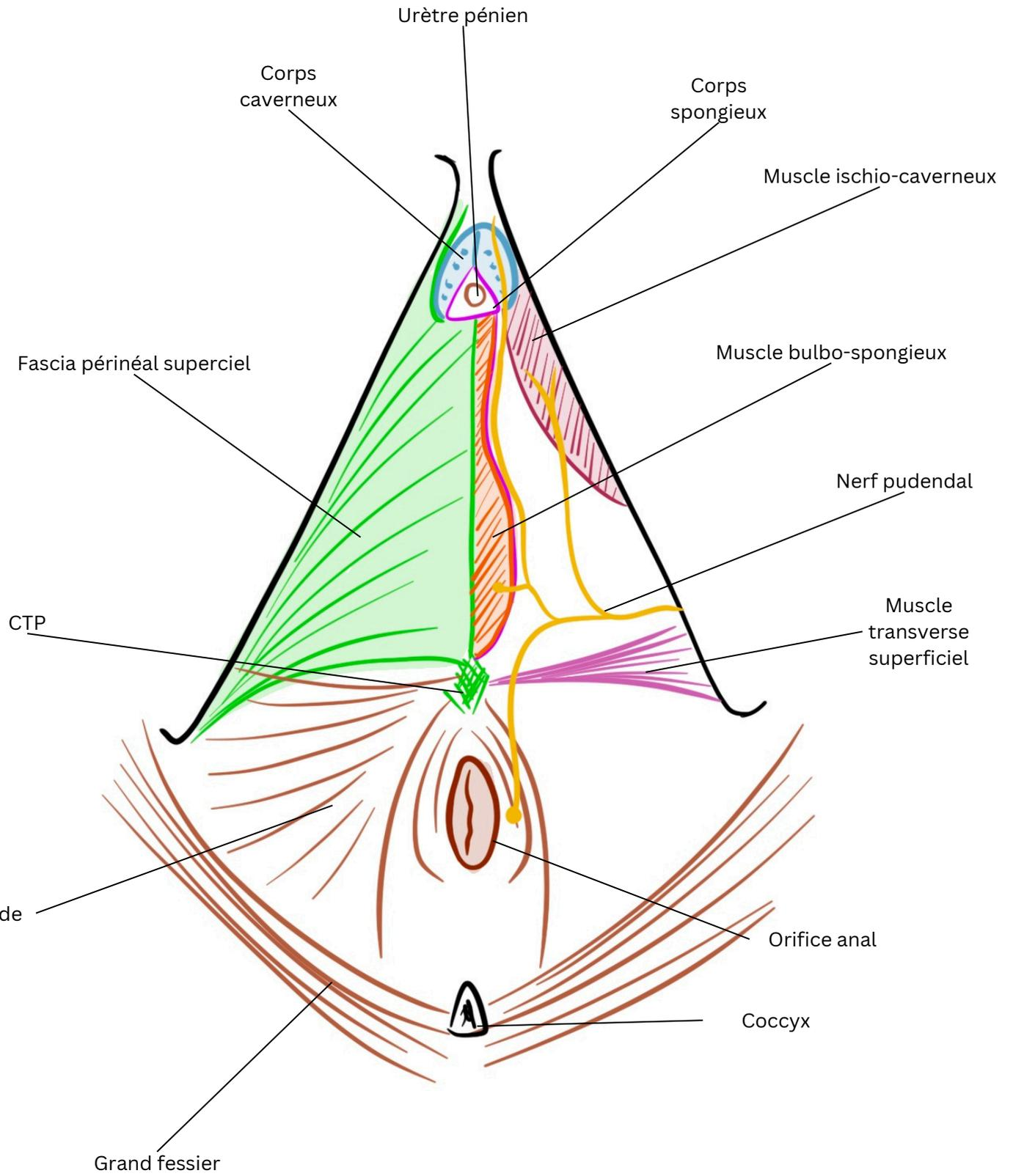

Un GRAND
merci à

Manon (RP Graph) pour les schémas
ET
Nathaël et Bêcem (RM Petit Bassin)
pour les annotations

Pour la réalisation de ce carnet