Carnet d'Anatomie

Petit Bassin



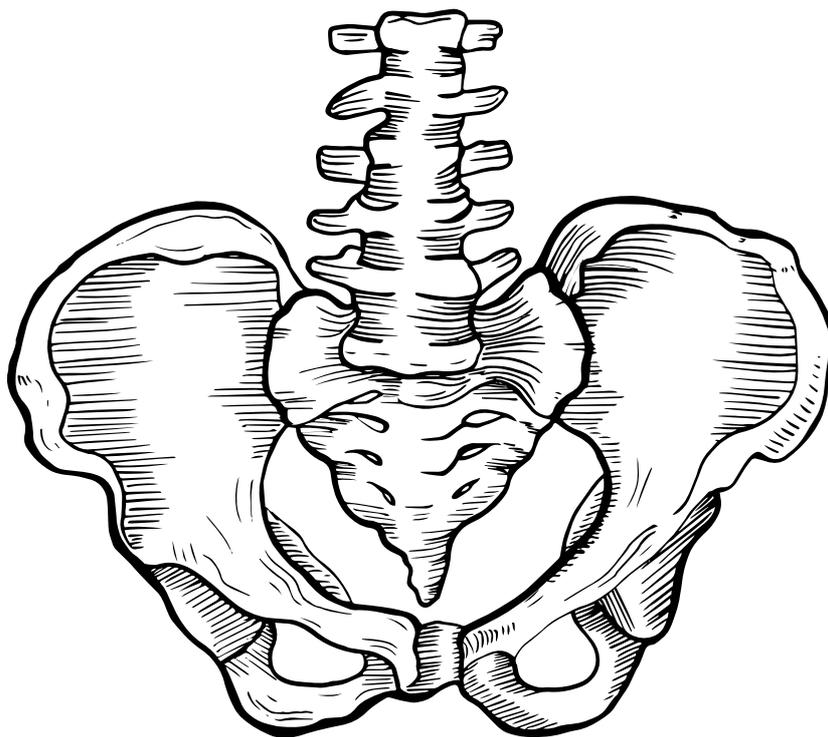

Sommaire:

- VUE LATÉRALE DE L'OS COXAL (p3)
- VUE MÉDIALE DE L'OS COXAL (p5)
- VUE ANTÉRIEURE ET POSTÉRIEURE DU SACRUM (p7)
- VUE LATÉRALE MÉDIALE DE L'OS COXAL (p9)
- VUE ANTÉRIEURE DU BASSIN (p11)
- VUE SUPÉRIEURE DU BASSIN (p13)
- VUE LATÉRALE MÉDIALE DES LIGAMENTS L'OS COXAL (p15)
- VUE LATÉRALE MÉDIALE DES MUSCLES DU PETIT BASSIN (p17)
- VUE LATÉRALE MÉDIALE DE L'INNERVATION DU PETIT BASSIN (p19)
- VUE FRONTALE DES ÉLÉMENTS VASCULAIRES DU PETIT BASSIN (p21)
- VUE MÉDIALE DE LA VASCULARISATION DU PETIT BASSIN (p23)
- VUE MÉDIALE DES MUSCLES DU PETIT BASSIN (MEA) (p25)
- DÉTROIT SUPERIEUR DU PETIT BASSIN (MEA) (p27)
- VUE SAGITTALE DES ORGANES DU PETIT-BASSIN (p29)
- VUE FRONTALE DE LA VESSIE ET DE SES RAPPORTS (p31)
- MORPHOLOGIE EXTERNE DE LA VESSIE (p33)
- MORPHOLOGIE INTERNE DE LA VESSIE (p35)
- VUE SAGITTALE DE L'APPAREIL SPHINCTÉRIEN VESICAL (p37)
- VUE SAGITTALE DE LA VASCULARISATION DE LA VESSIE (p39)
- VUE MÉDIALE DES DIFFÉRENTS RAPPORTS DE LA VESSIE (p41)
- VUE ANTERO-SUPERIEURE DES RAPPORTS DE LA VESSIE (p43)
- VUE FRONTALE DES RAPPORTS DE LA VESSIE (p45)
- VUE GYNÉCOLOGIQUE DE LA MORPHOLOGIE VULVAIRE (p47)
- MORPHOLOGIE MUSCULAIRE DE L'UTÉRUS (p49)
- VUE FRONTALE DU COL DE L'UTÉRUS (p51)
- VUE FRONTALE DE LA VASCULARISATION DE L'UTÉRUS ET DU VAGIN (p53)
- COUPE FRONTALE DU VAGIN ET DE SES STRUCTURES DE SOUTIEN (p55)
- VUE LATÉRALE MÉDIALE DU CANAL ANAL (p57)
- VUE ANTÉRIEURE ET MORPHOLOGIE INTERNE DU CANAL ANAL (P59)
- VUE FRONTALE DE LA VASCULARISATION DE L'AMPOULE RECTALE ET DU CANAL ANAL (p61)

VUE LATÉRALE DE L'OS COXAL

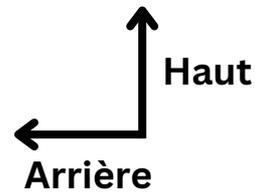

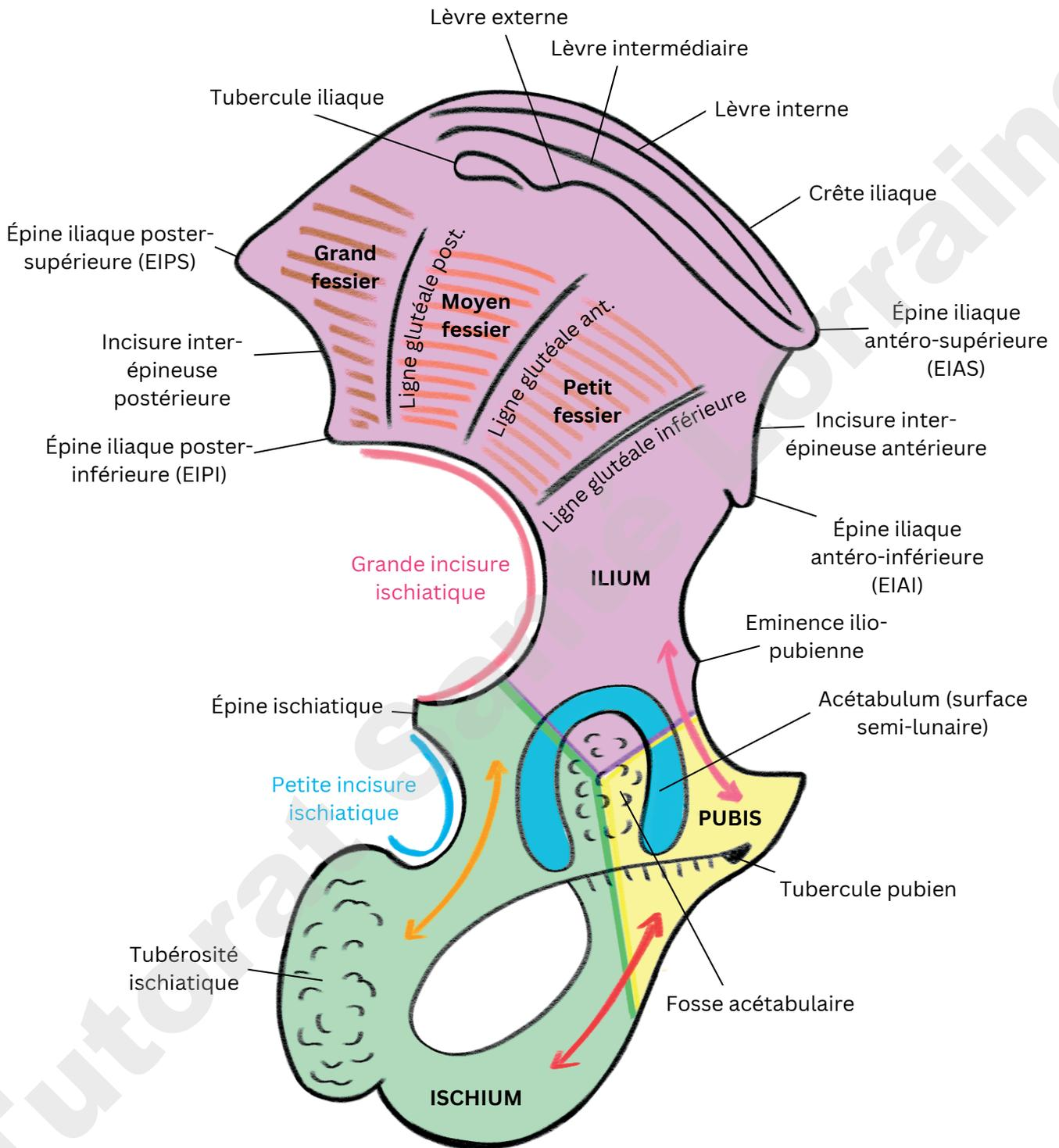

- Branche ischio-pubienne
- Branche ilio-pubienne
- Branche ilio-ischiatique

VUE DE L'OS



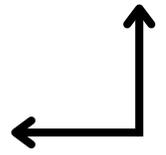

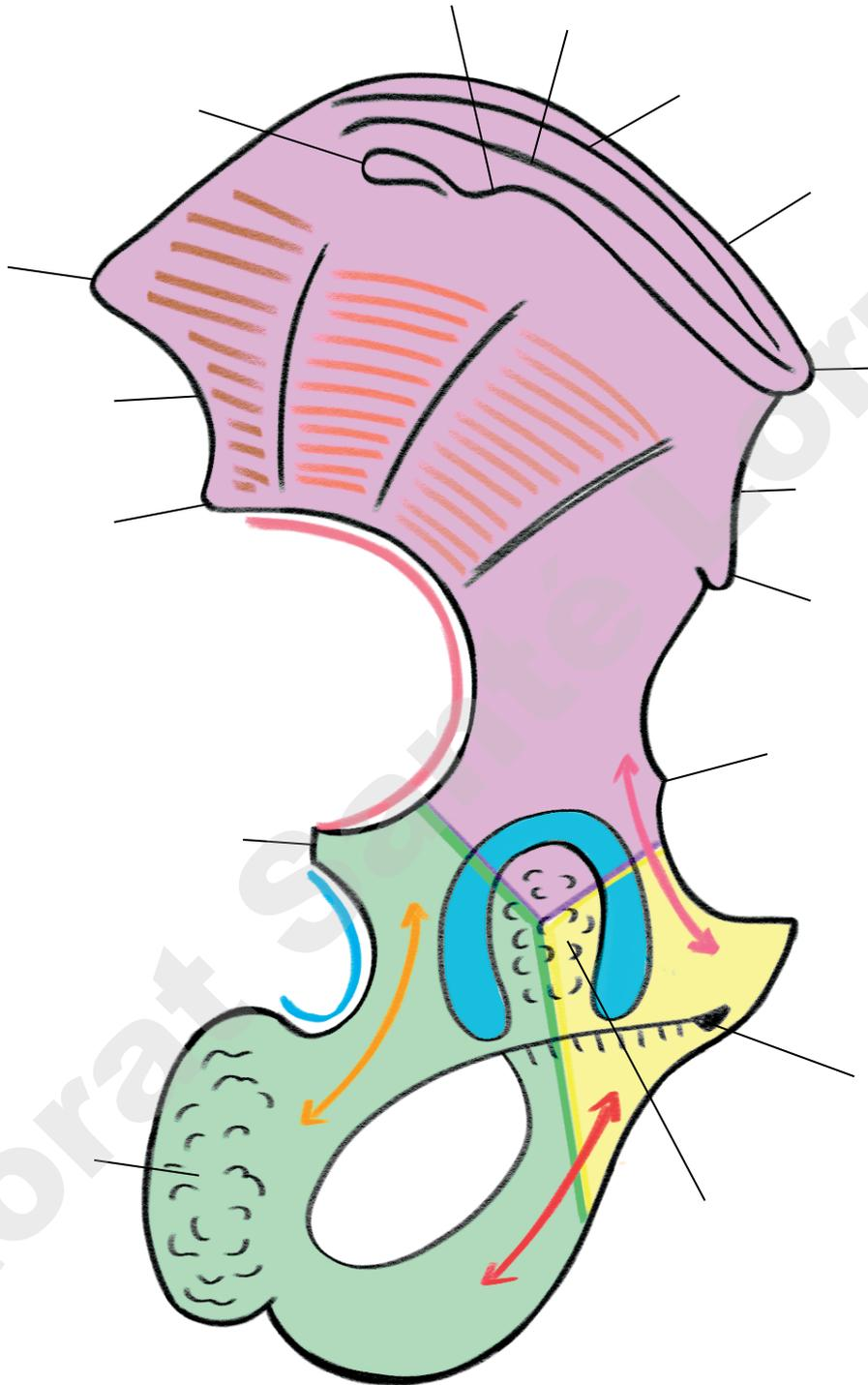

VUE MÉDIALE DE L'OS COXAL



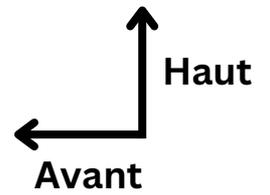

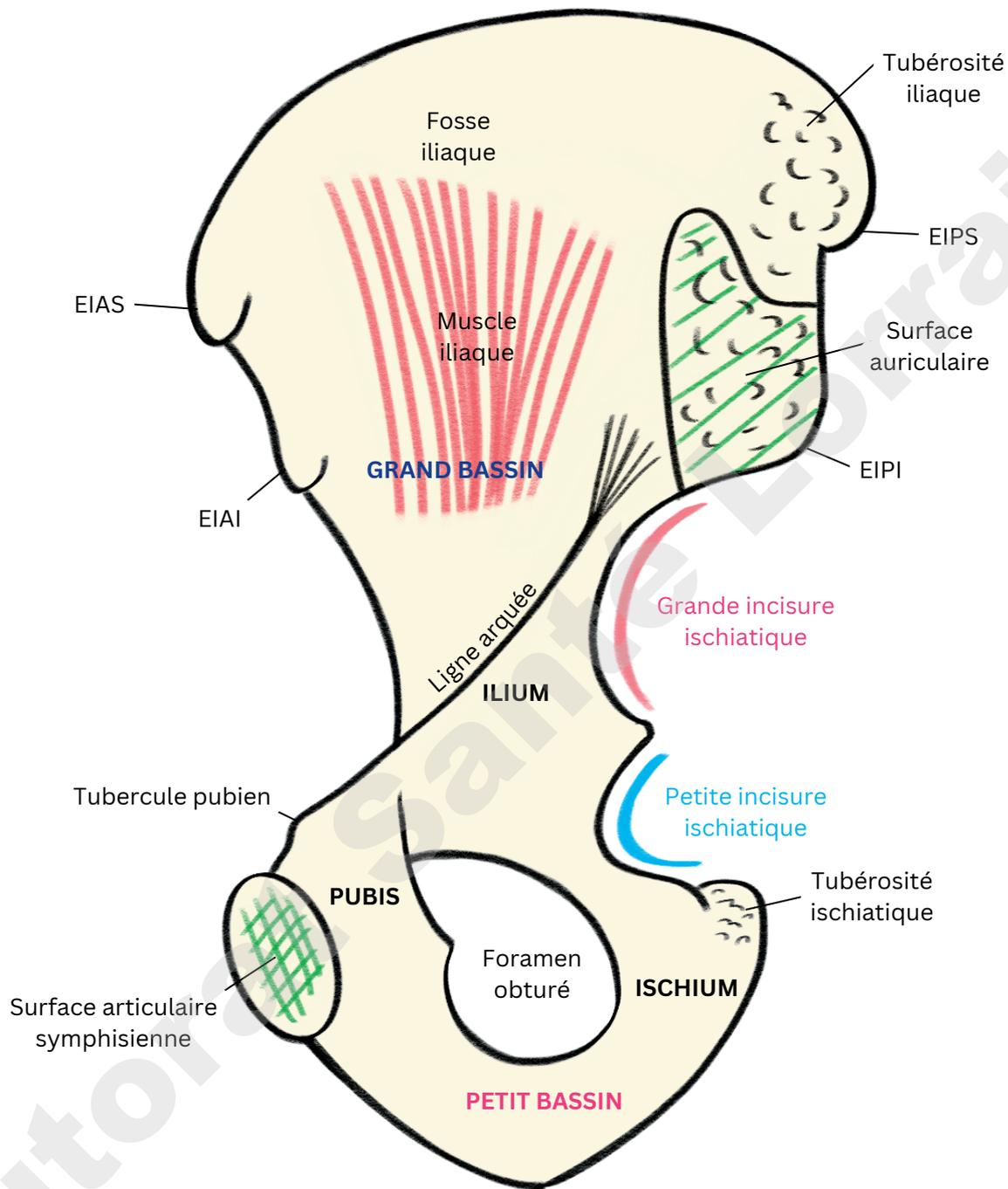

VUE DE L'OS



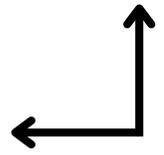

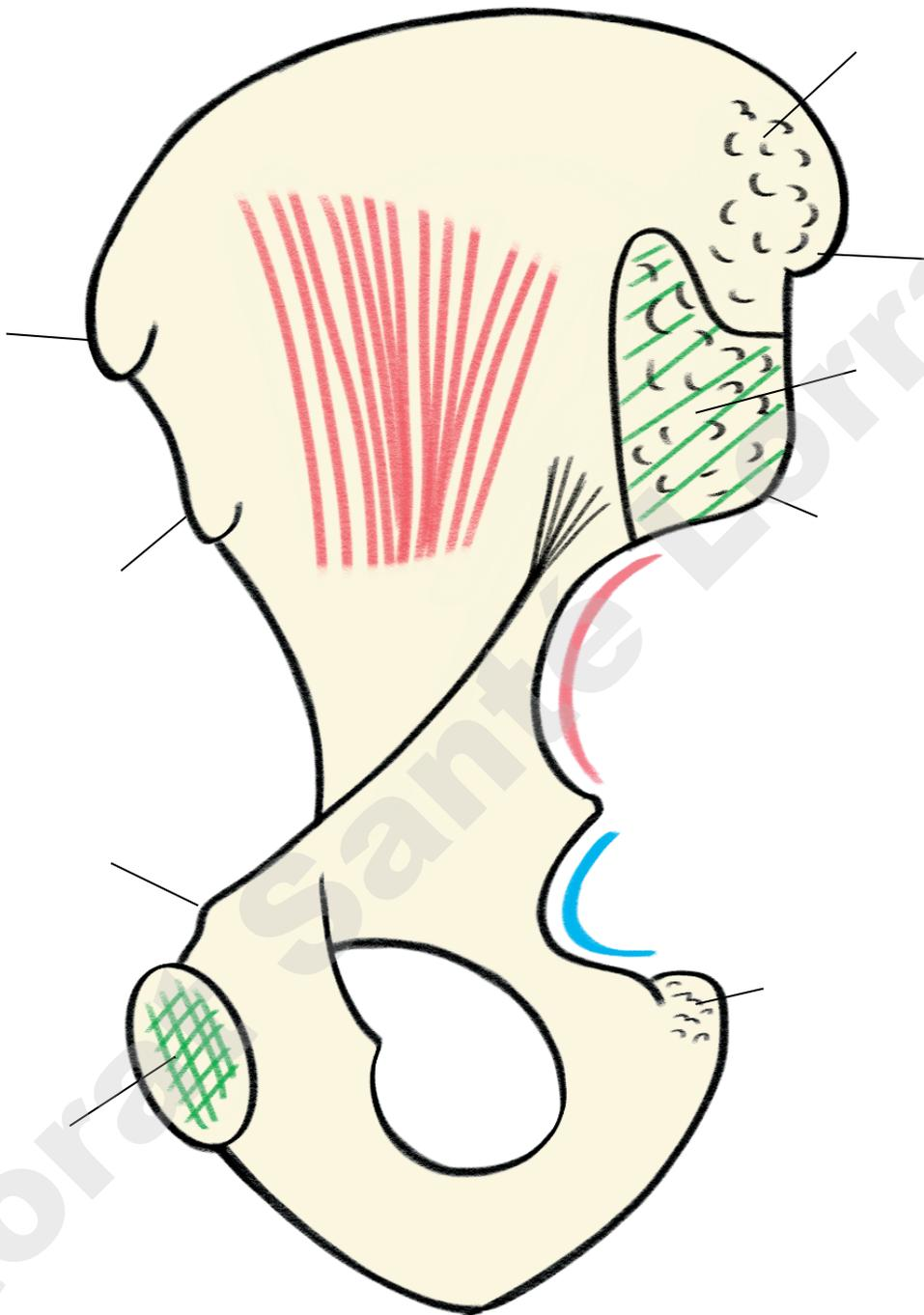

VUE ANTÉRIEURE DU SACRUM



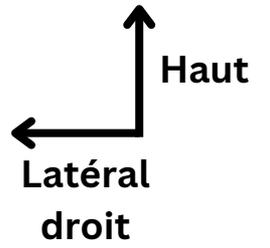

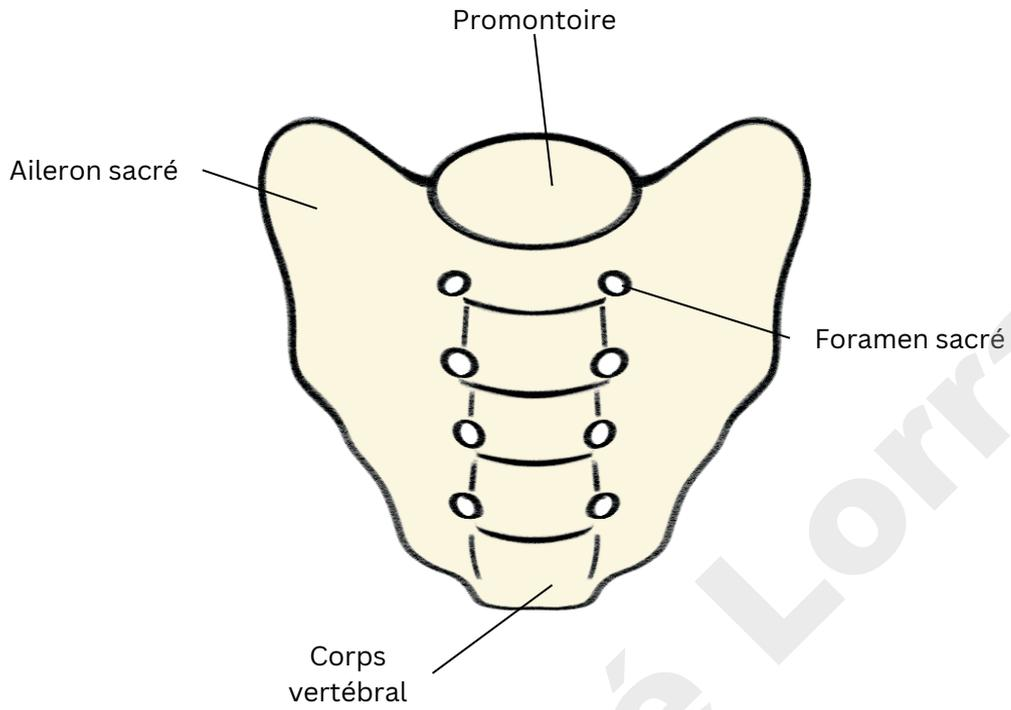

VUE POSTÉRIEURE DU SACRUM



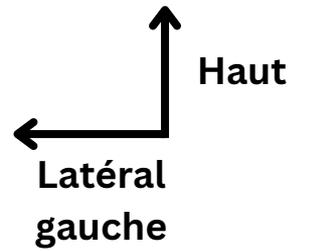

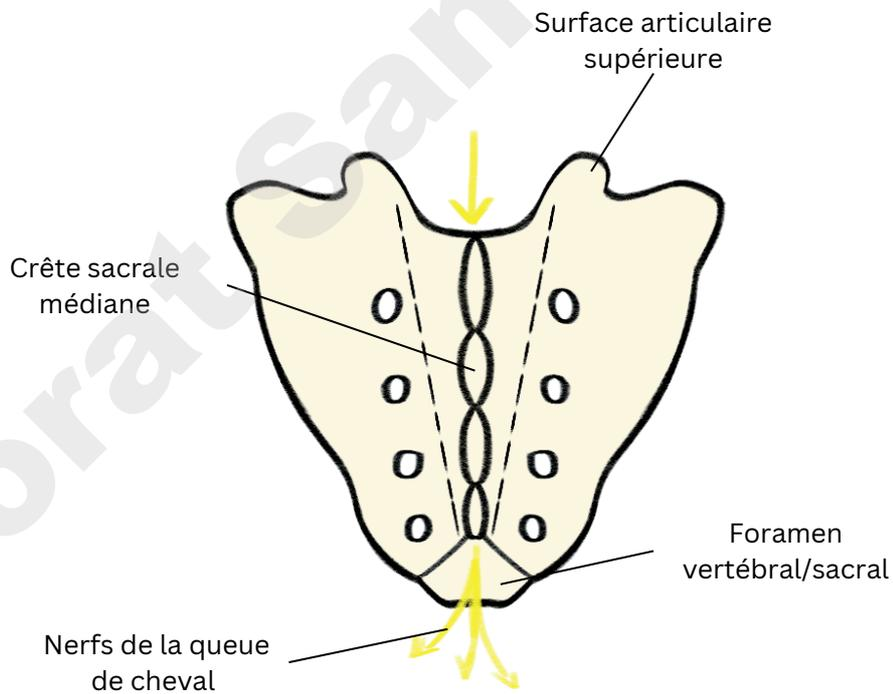

VUE DU SACRUM



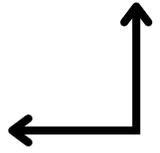

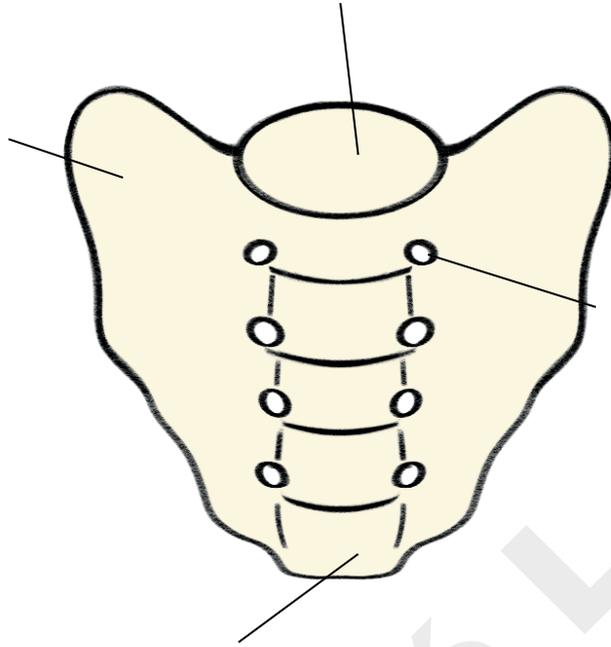

VUE DU SACRUM

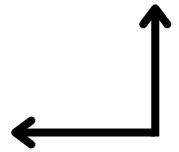

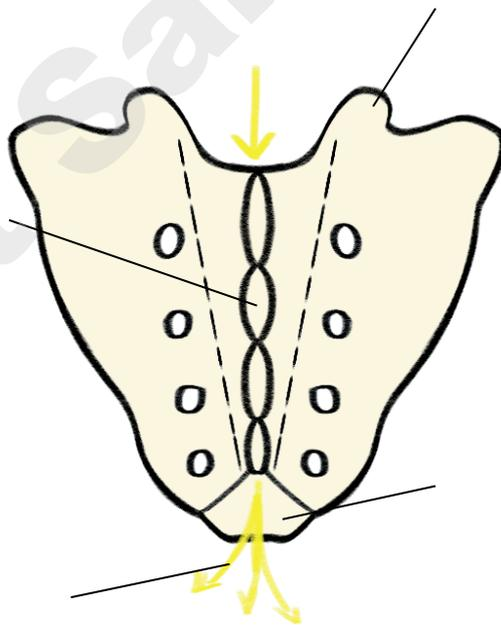

VUE LATÉRALE MÉDIALE DE L'OS COXAL

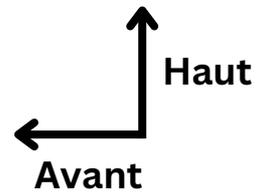

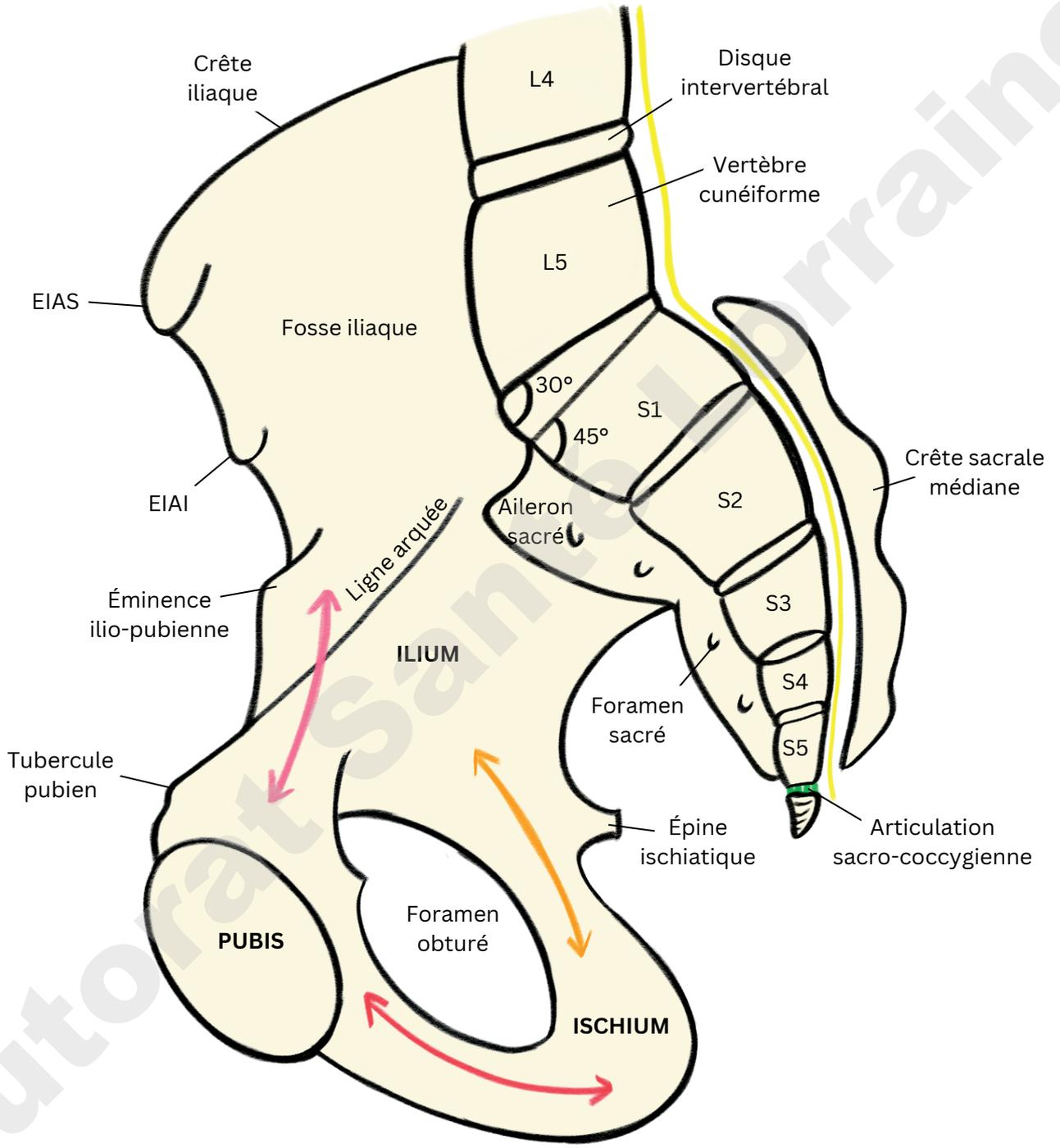

-   Branche ischio-pubienne
-   Branche ilio-pubienne
-   Branche ilio-ischiatique

VUE DE L'OS

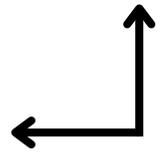

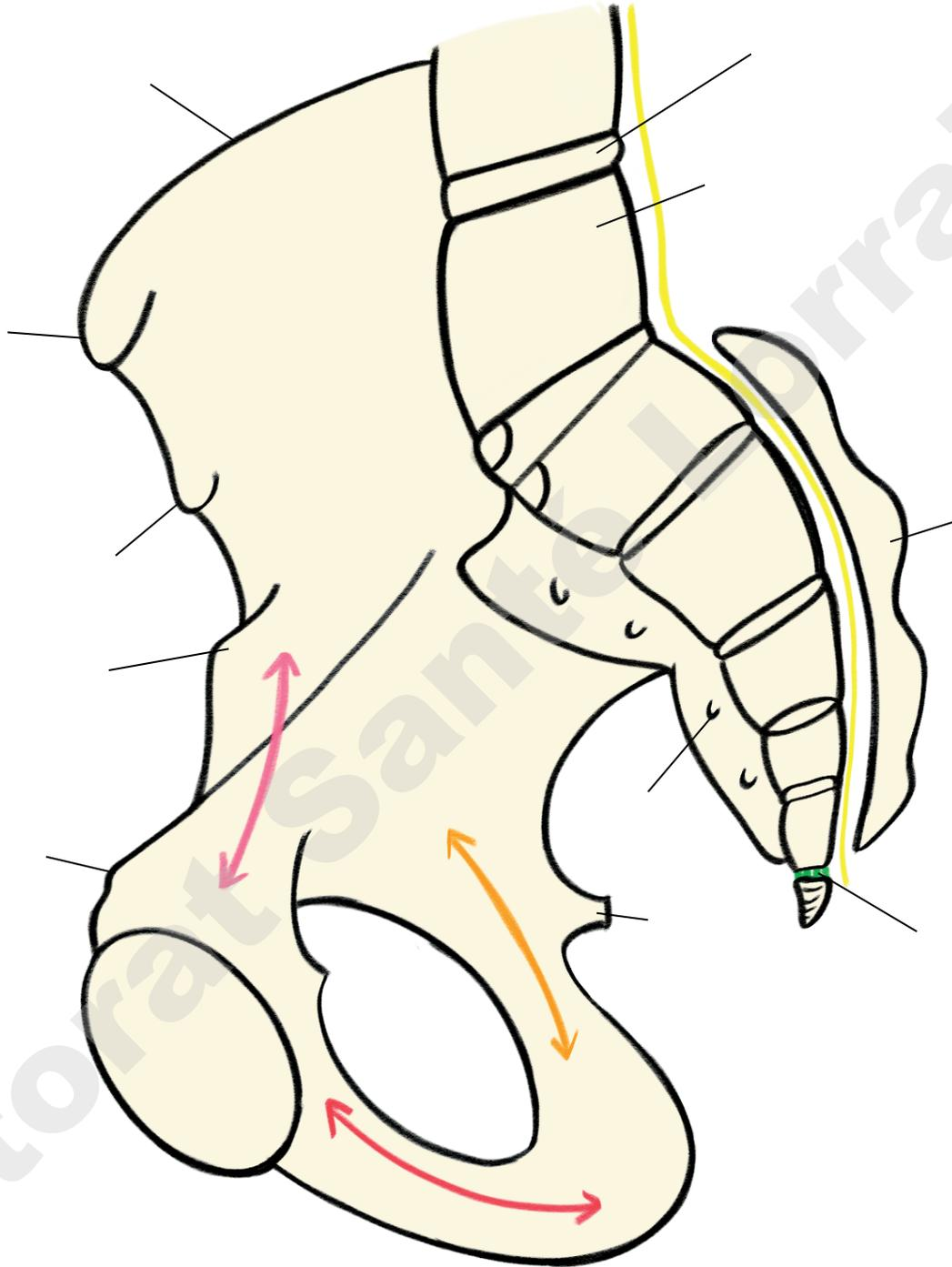

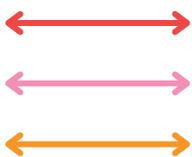

VUE ANTÉRIEURE DU BASSIN



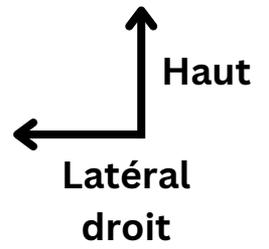

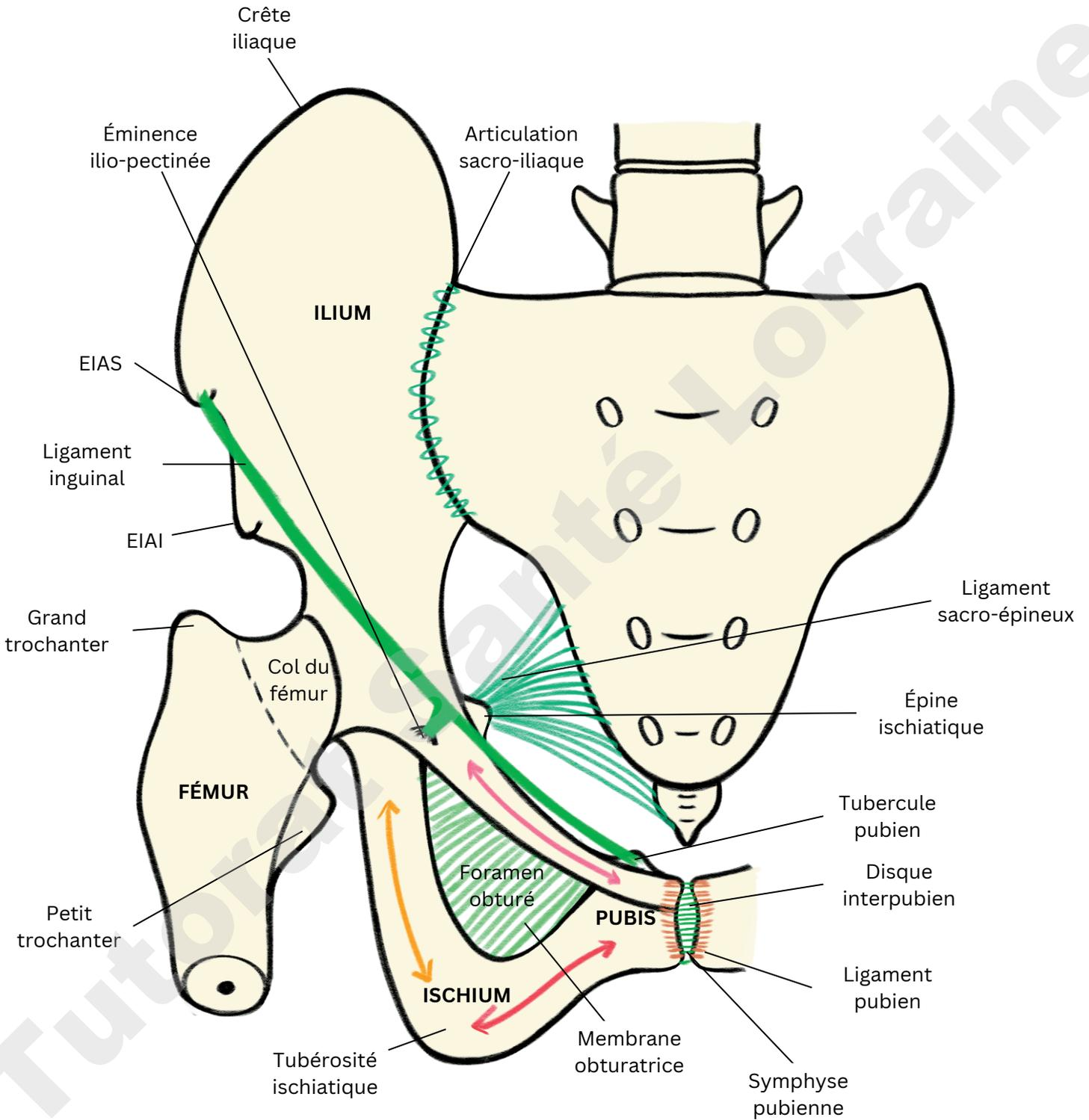

-   Branche ischio-pubienne
-   Branche ilio-pubienne
-  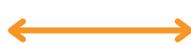 Branche ilio-ischiatique

VUE SUPÉRIEURE DU BASSIN

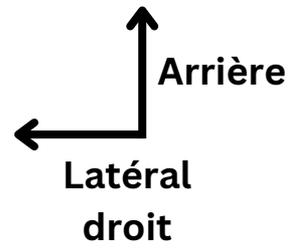

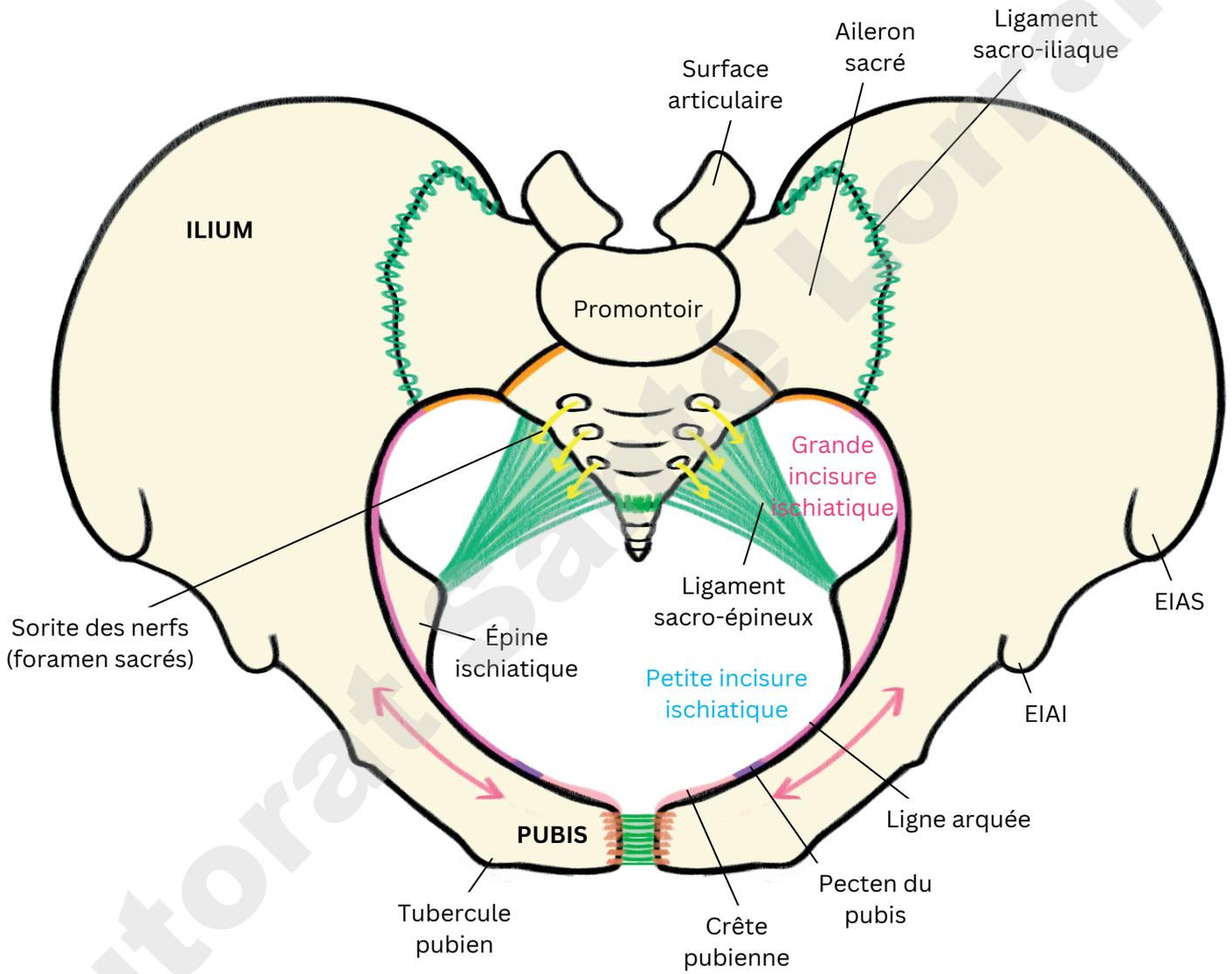

↔ Branche ilio-pubienne

VUE..... DU BASSIN



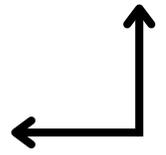

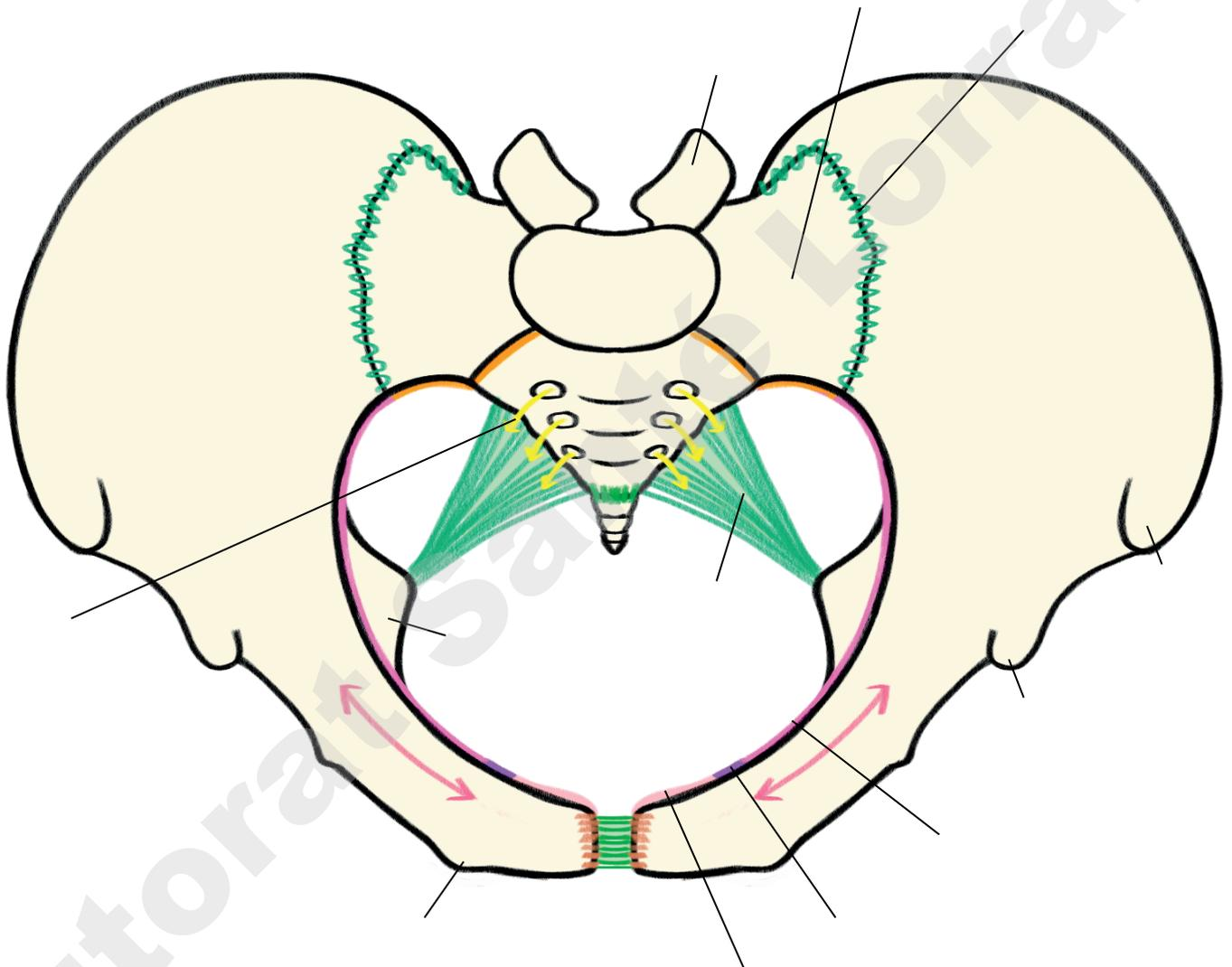

VUE LATÉRALE MÉDIALE DES LIGAMENTS DE L'OS COXAL



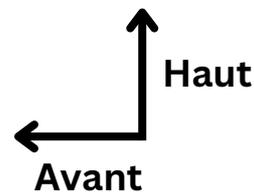

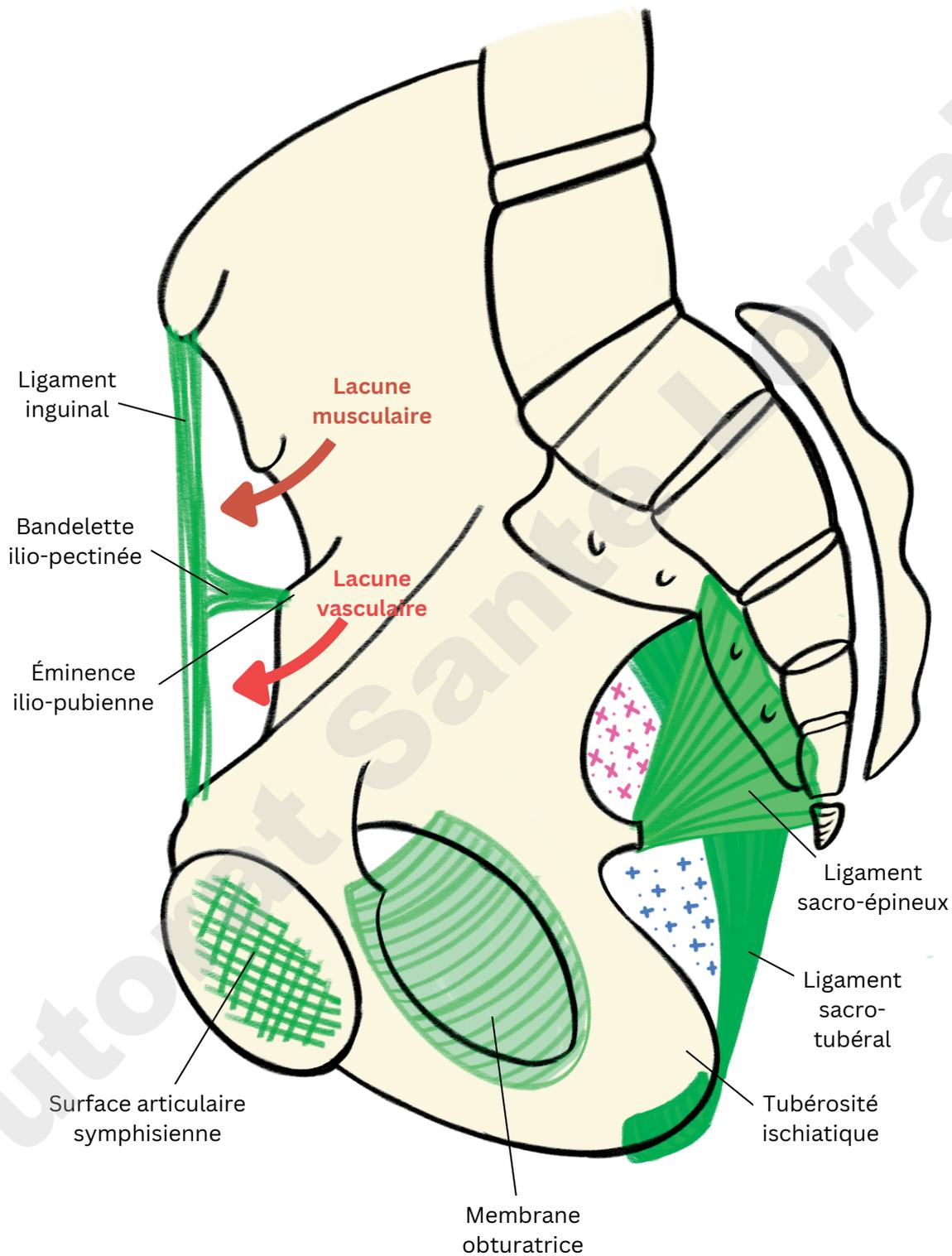

VUE DES DE L'OS



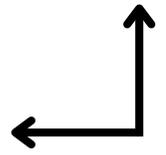

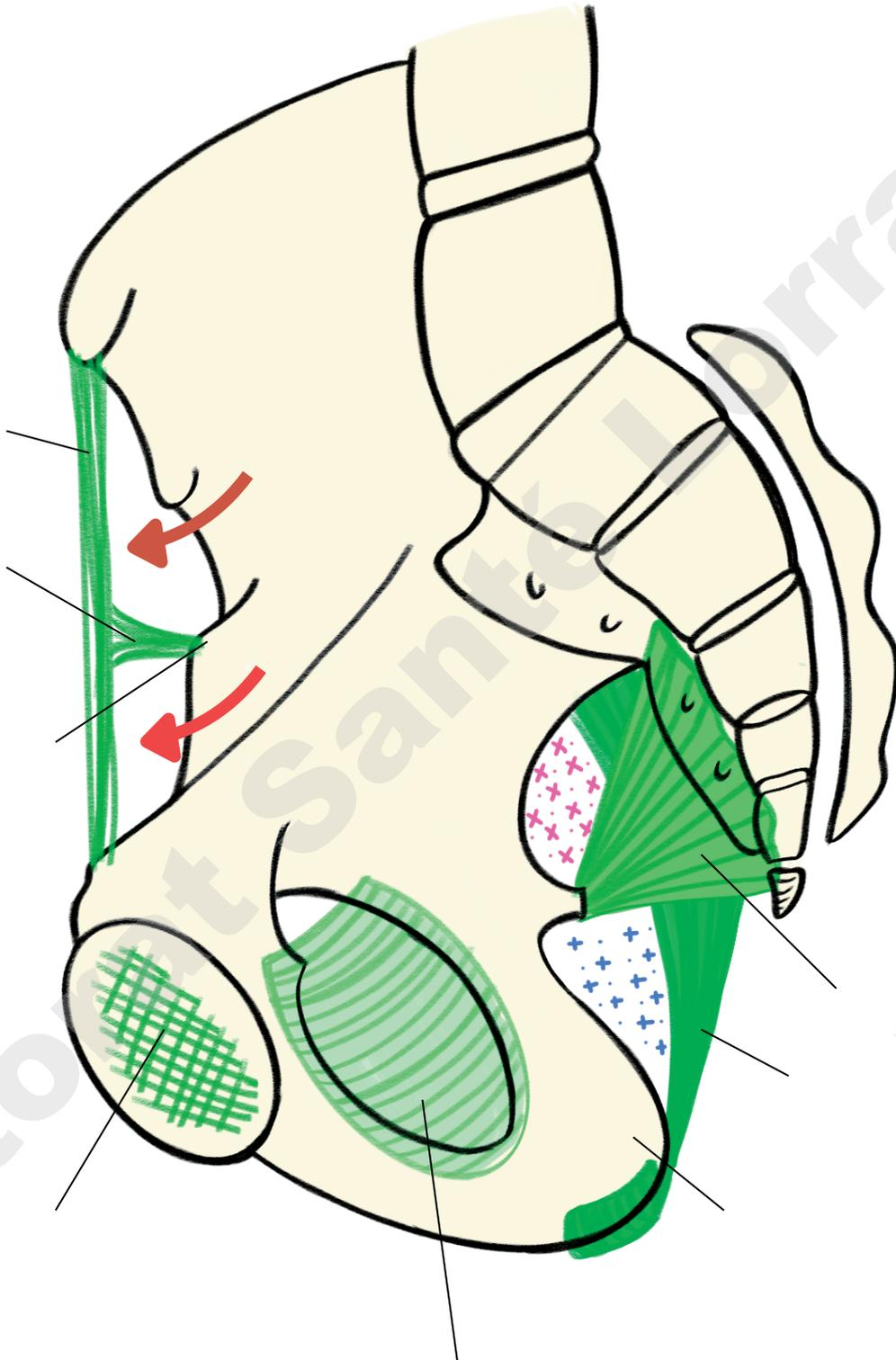

VUE LATÉRALE MÉDIALE DES MUSCLES DU PETIT BASSIN



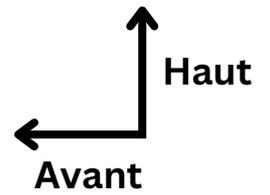

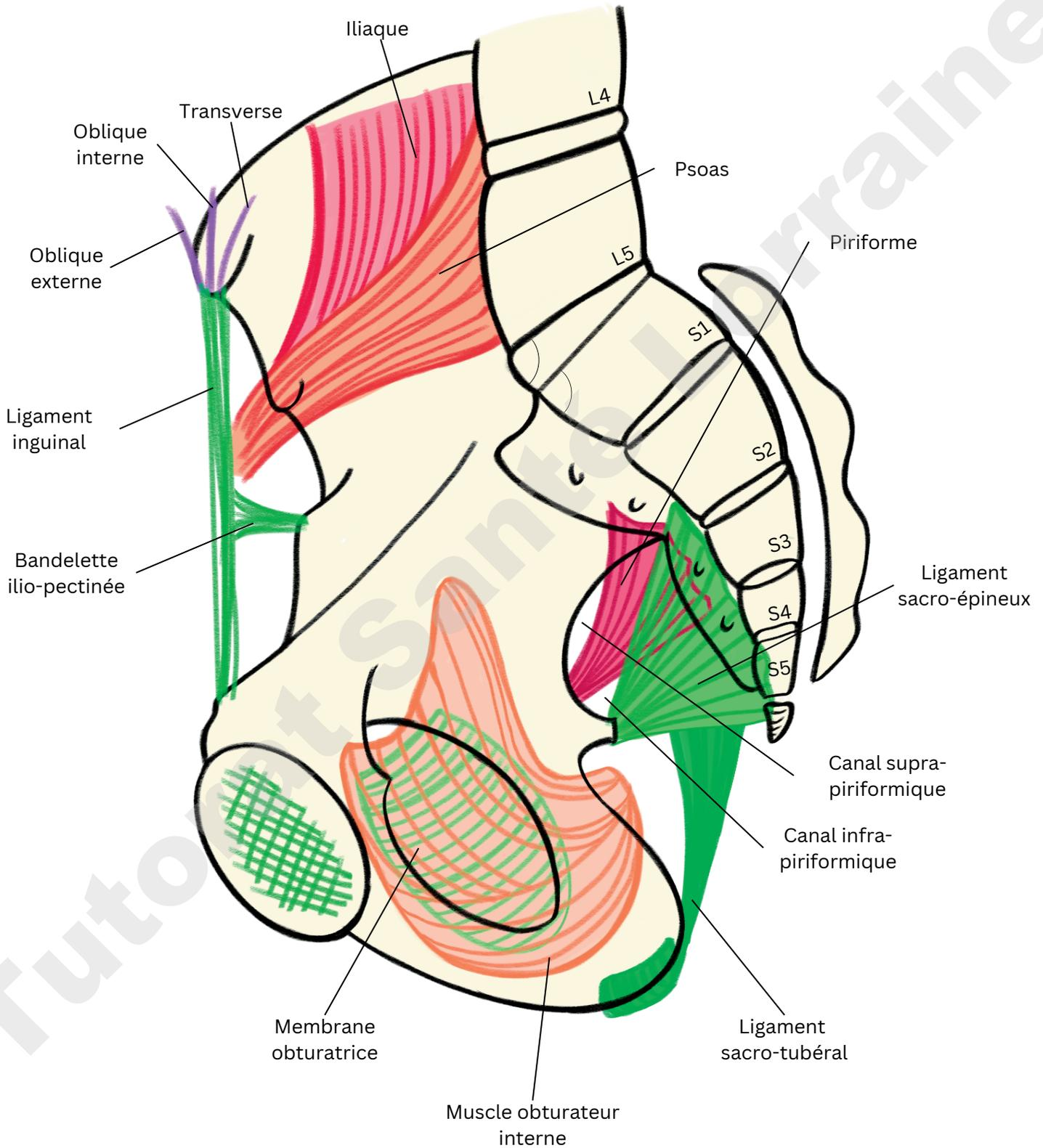

VUE DES DU



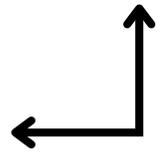

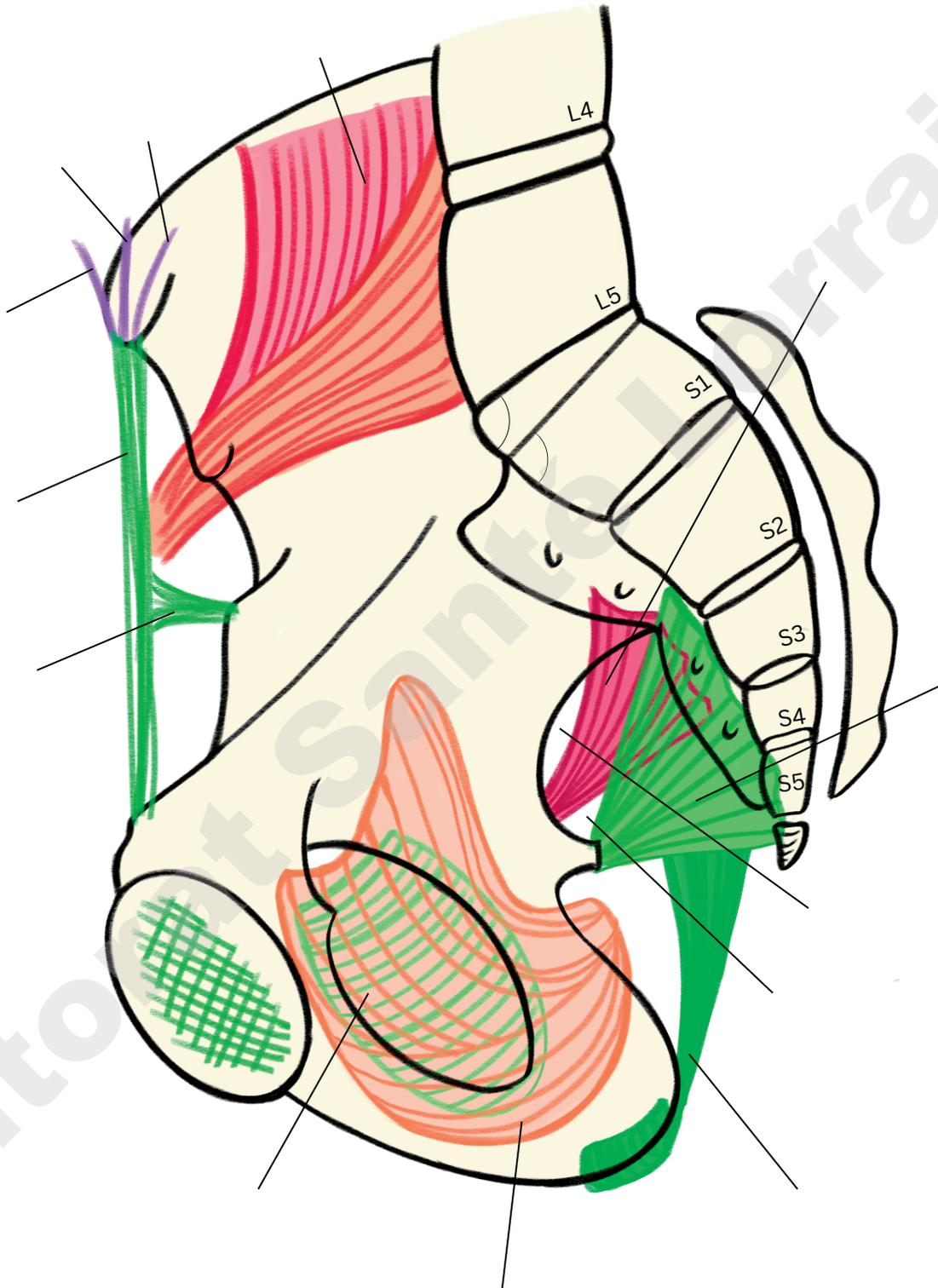

VUE LATÉRALE MÉDIALE DE L'INNERVATION DU PETIT BASSIN



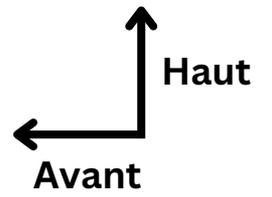

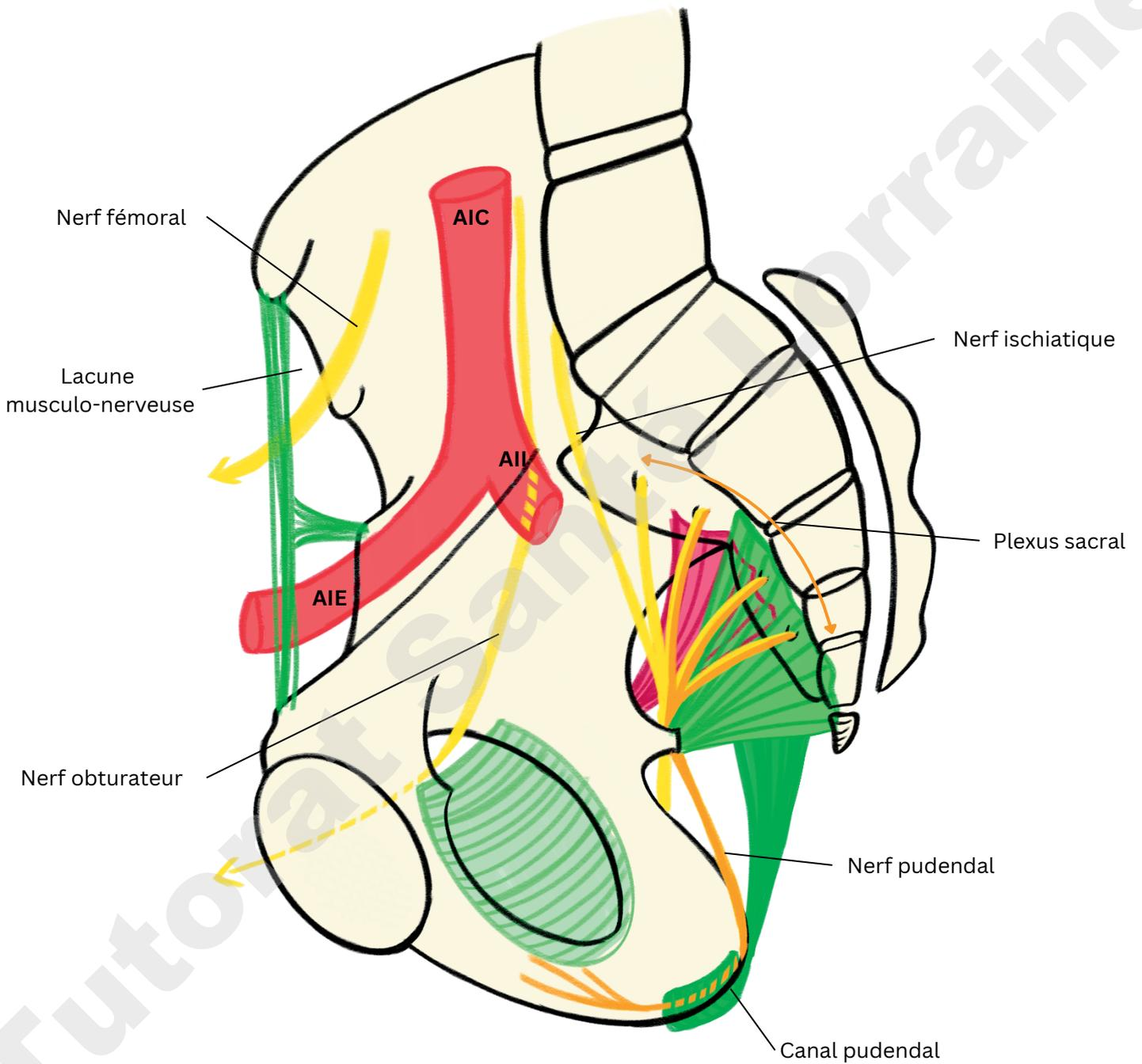

VUE DE L'..... DU PETIT BASSIN



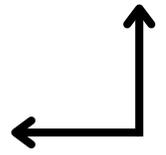

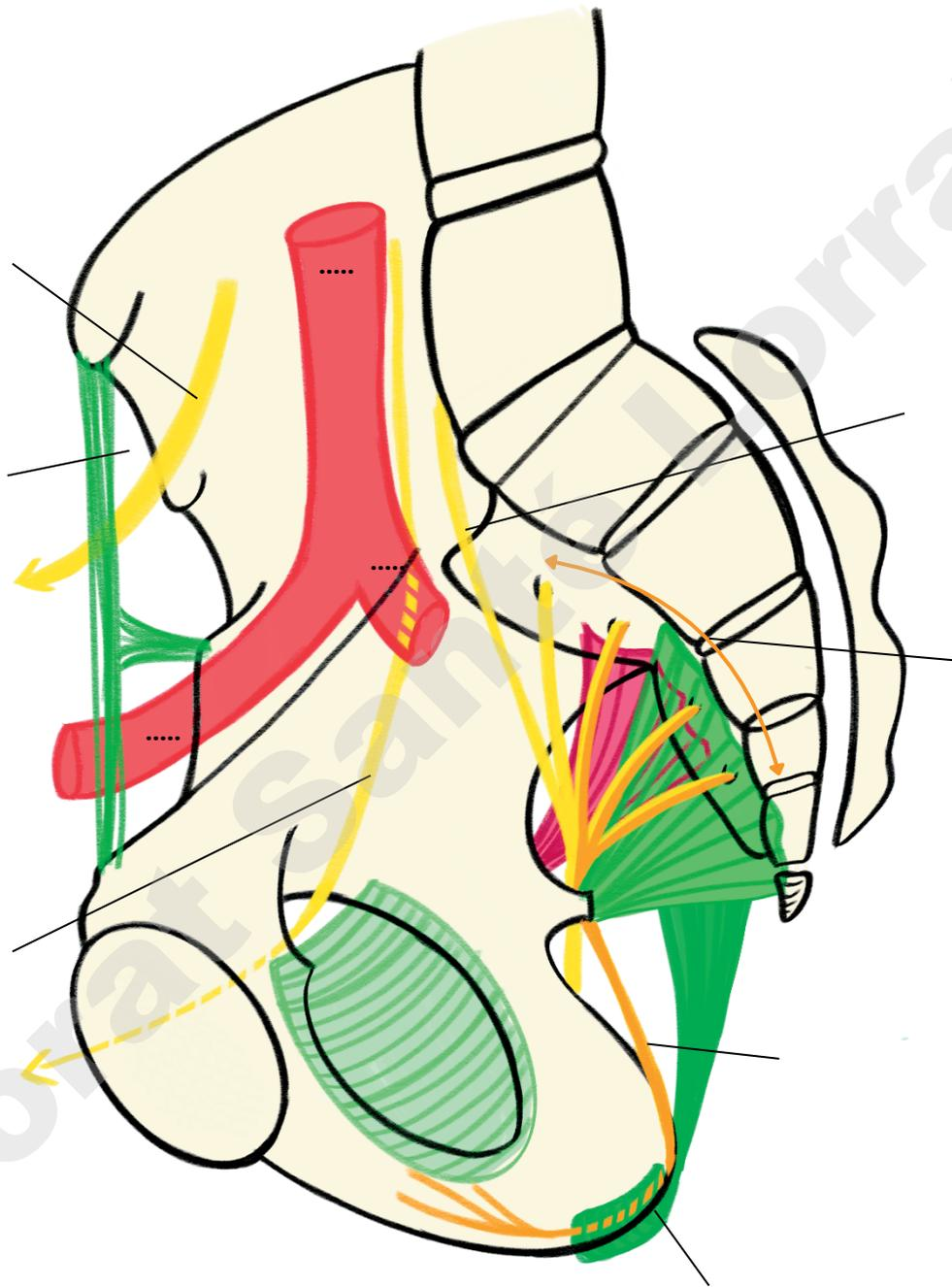

VUE FRONTALE DES ÉLÉMENTS VASCULAIRES DU PETIT BASSIN



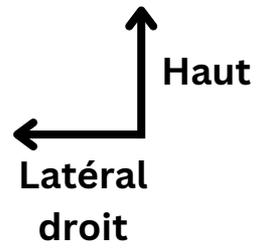

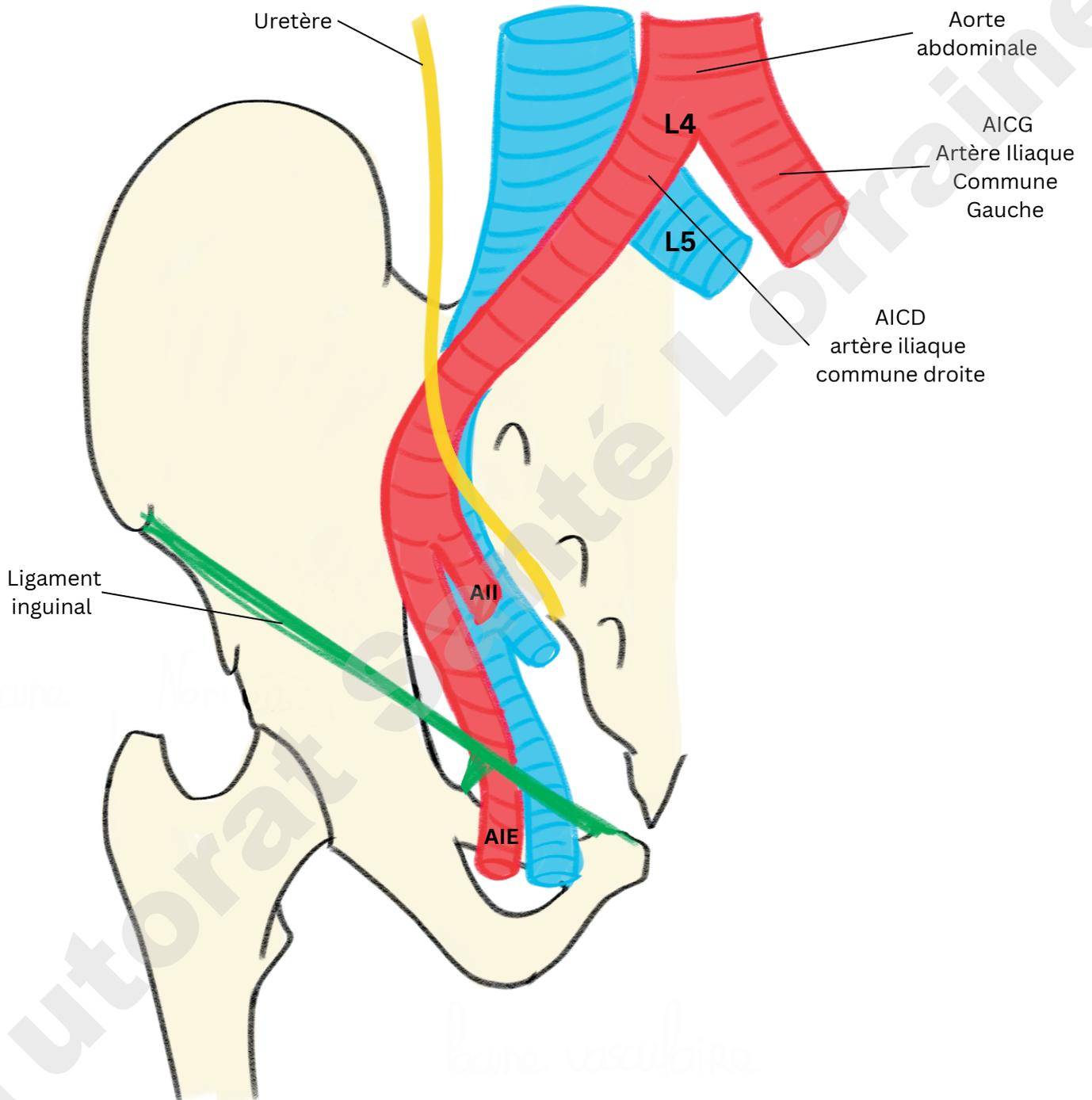

VUE DES DU PETIT BASSIN



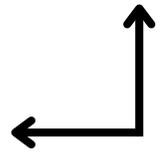

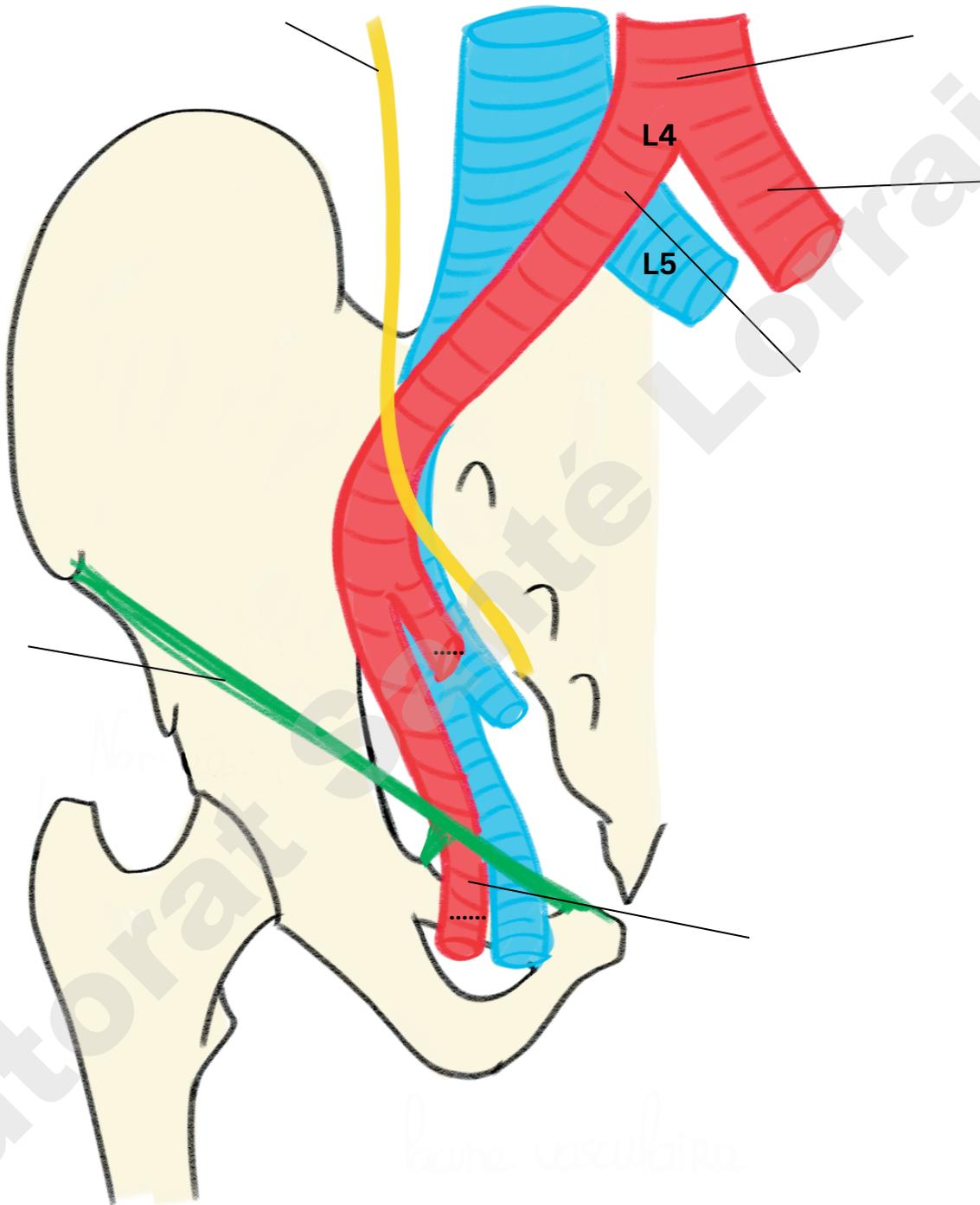

VUE MÉDIALE DE LA VASCULARISATION DU PETIT BASSIN



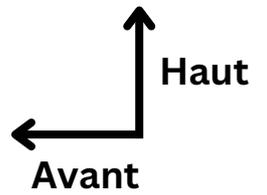

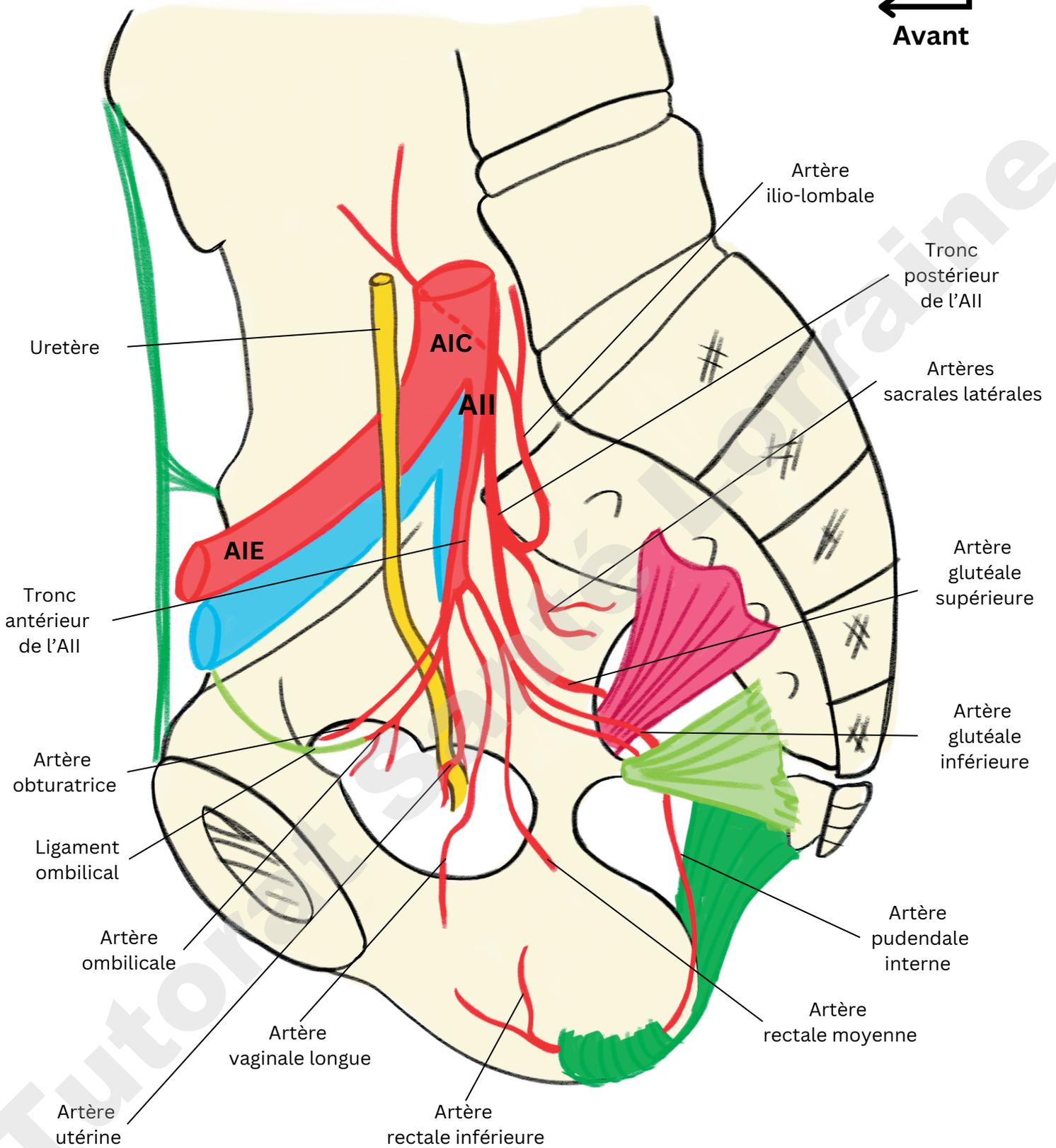

VUE DE LA DU PETIT BASSIN



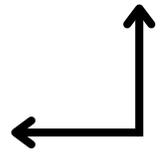

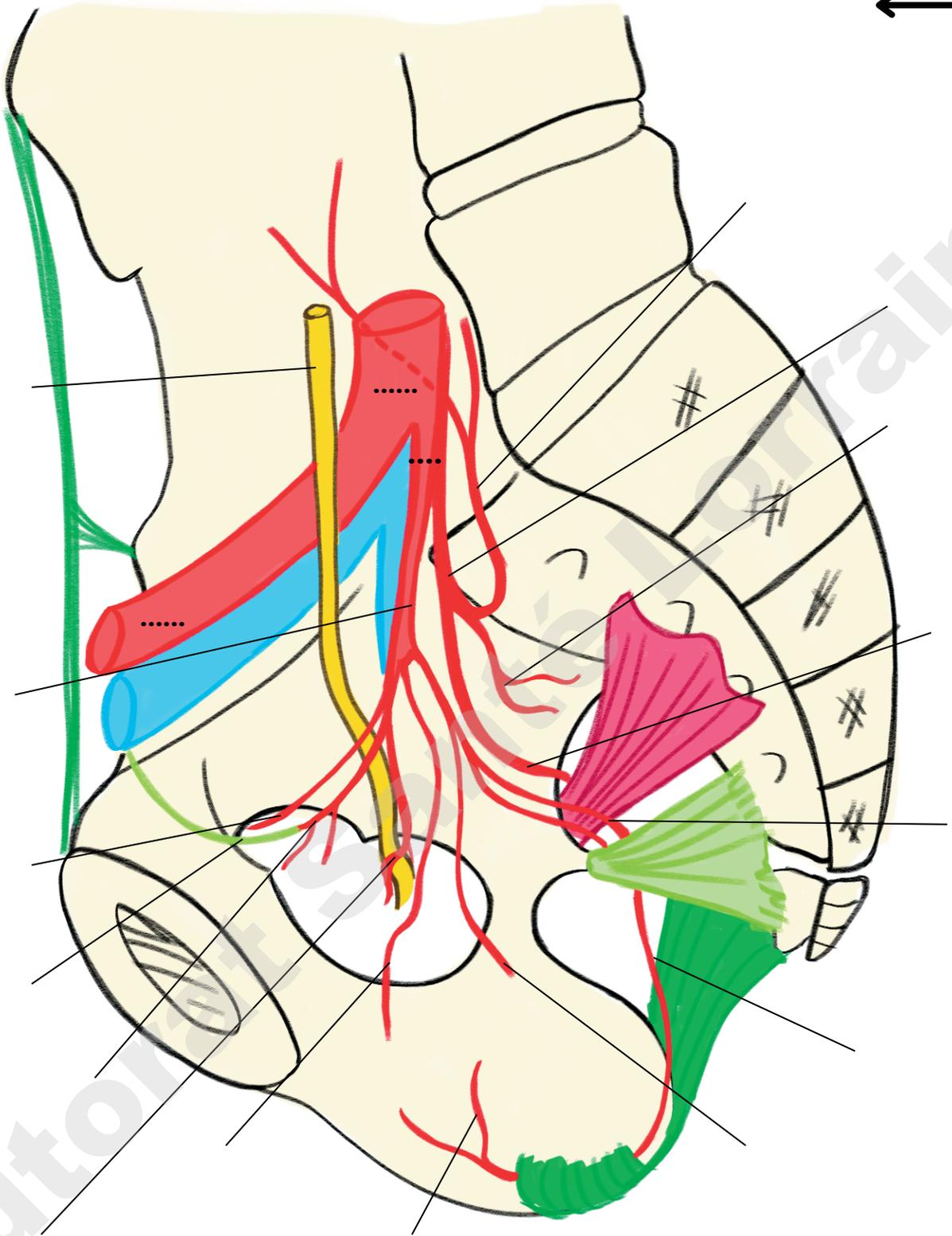

VUE MÉDIALE DES MUSCLES DU PETIT BASSIN (MEA)



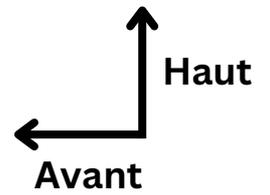

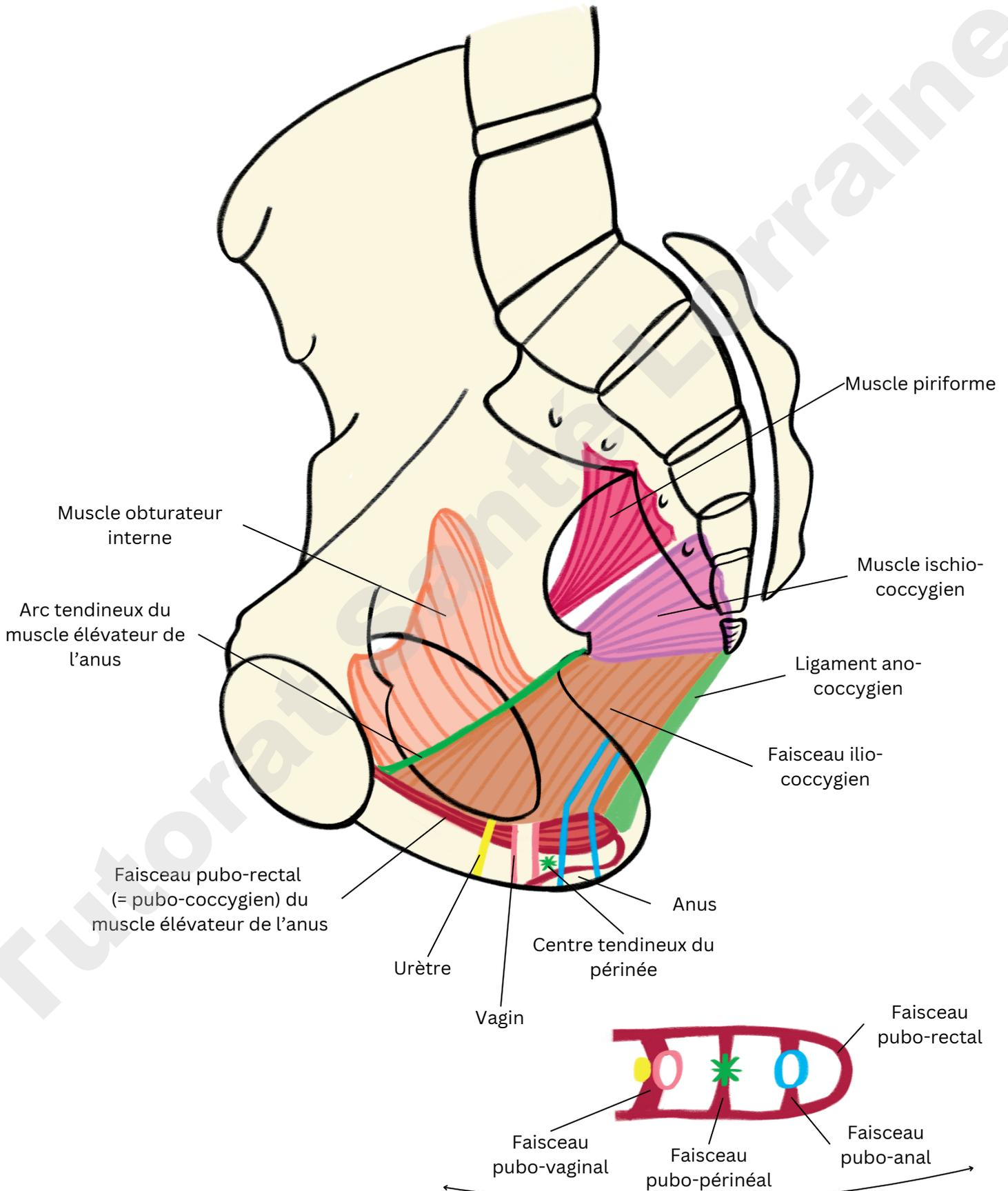

VUE DES DU PETIT BASSIN



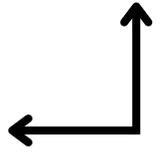

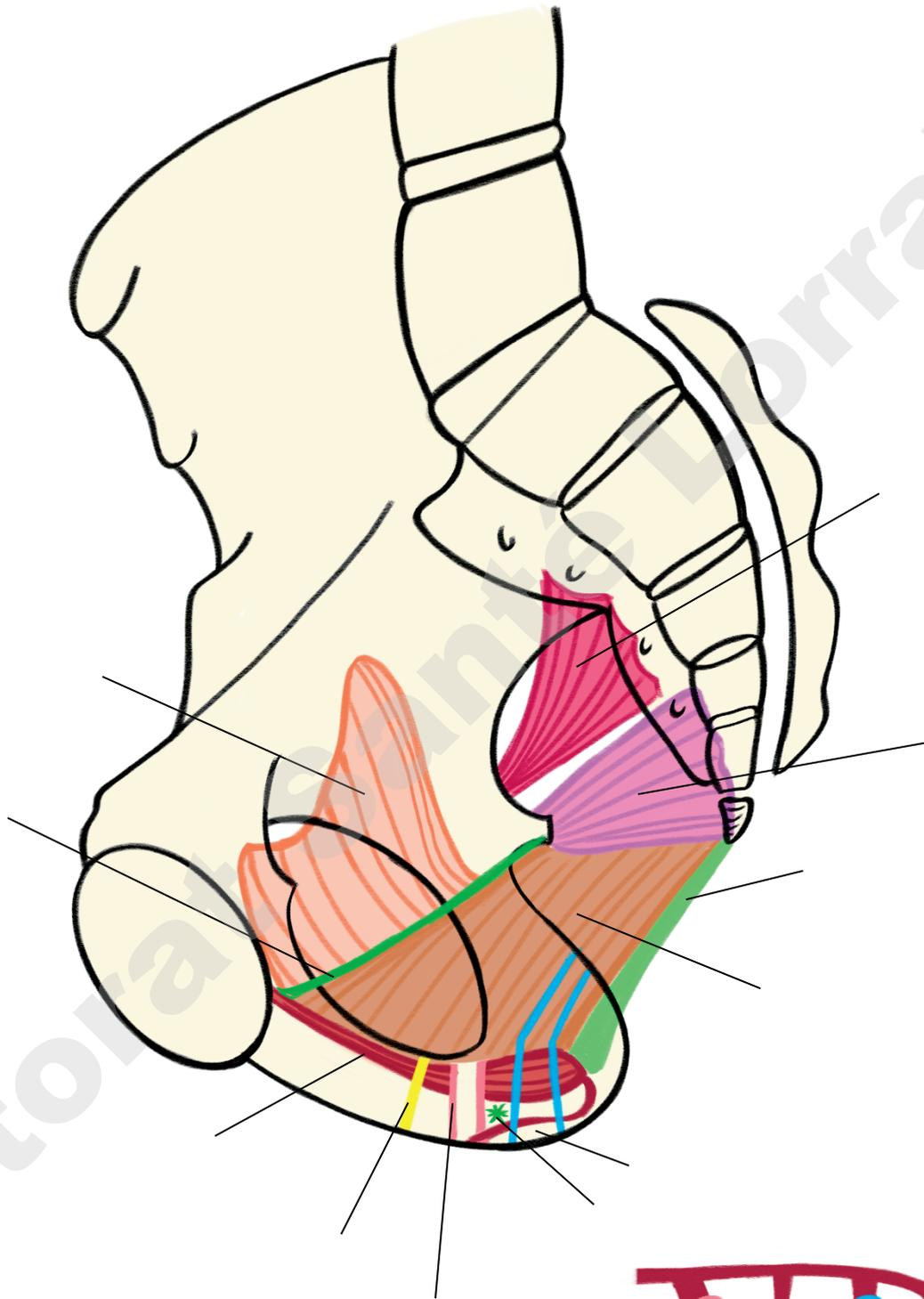

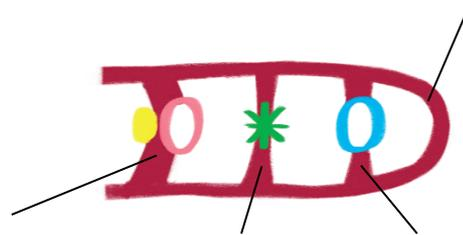

DÉTROIT SUPERIEUR DU PETIT BASSIN (MEA)



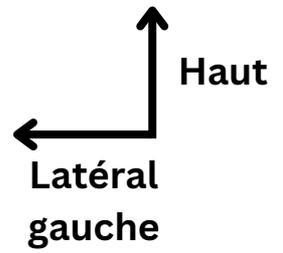

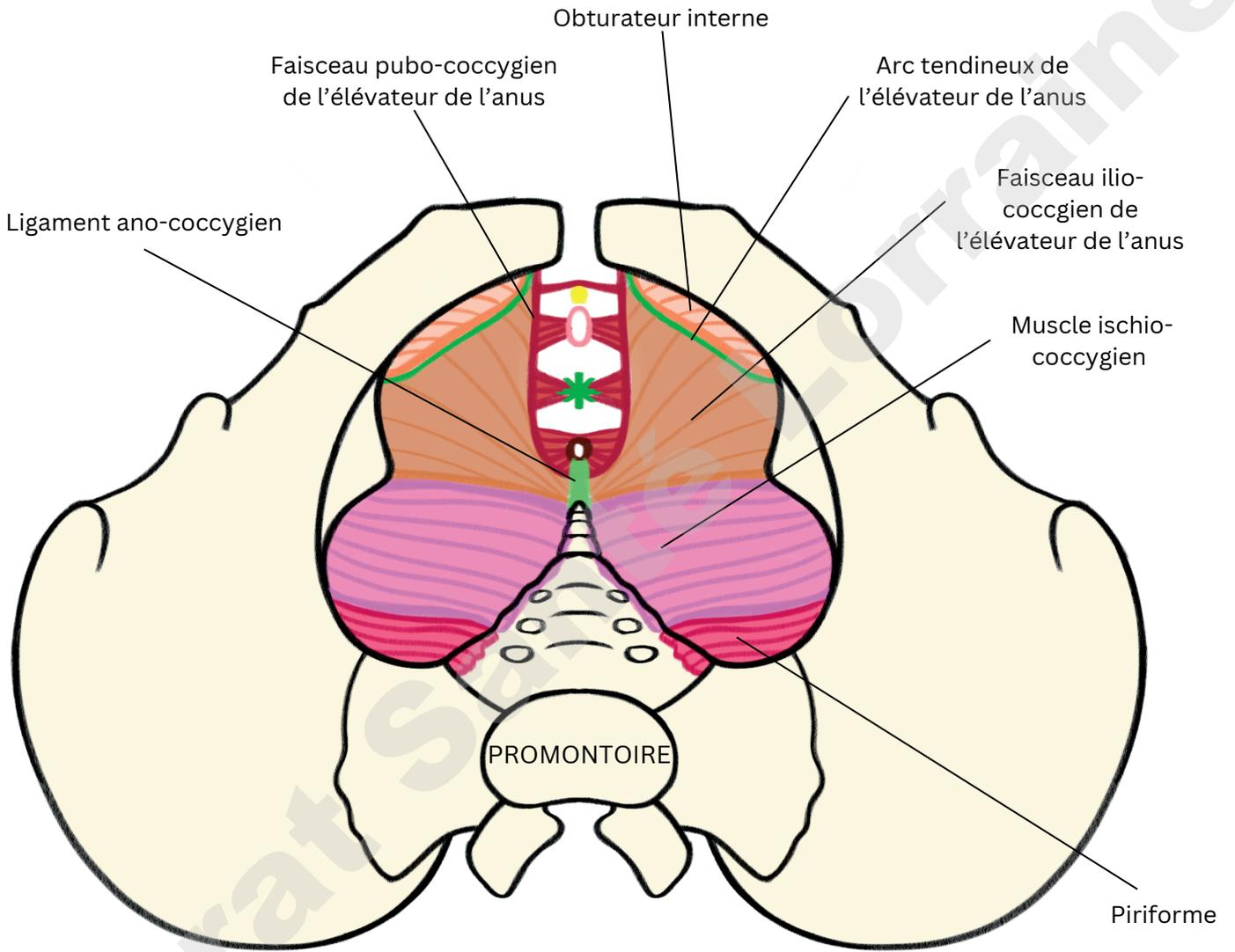

..... DU PETIT BASSIN(.....)



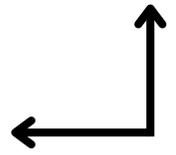

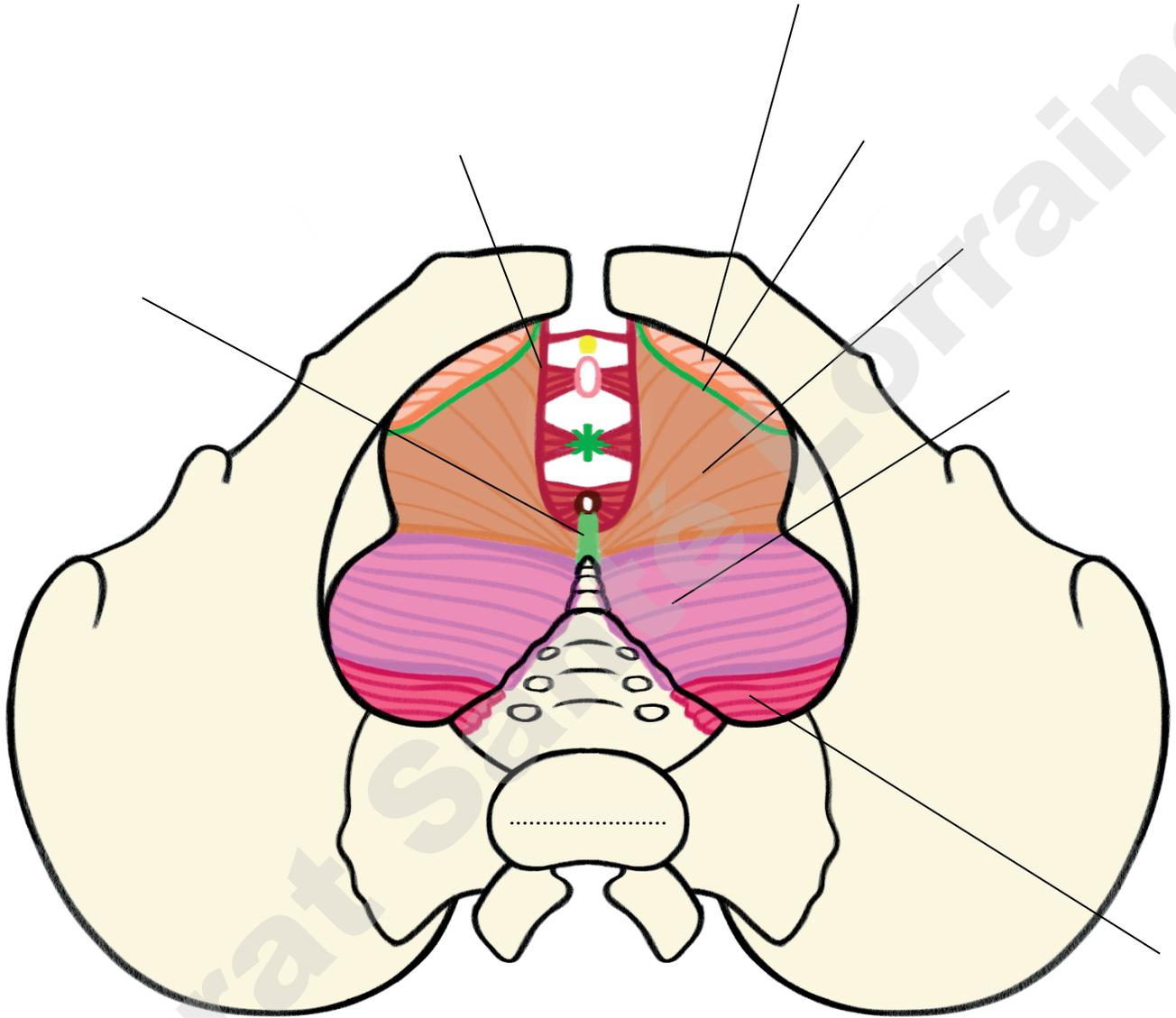

VUE SAGITTALE DES ORGANES DU PETIT-BASSIN



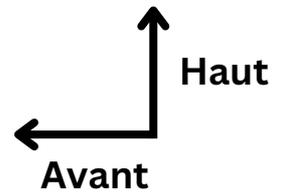

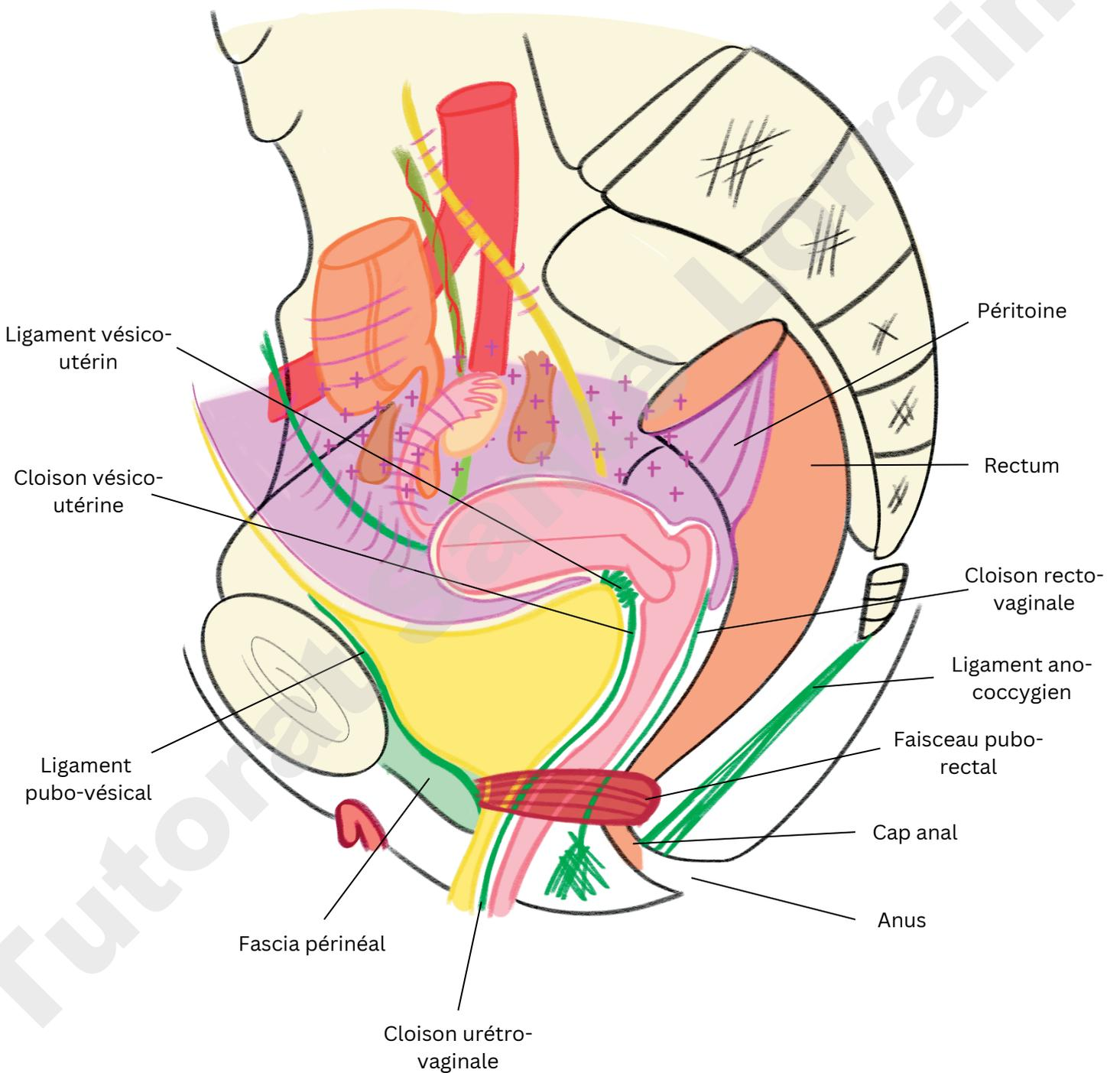

VUE DU PETIT-BASSIN

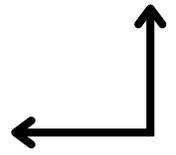

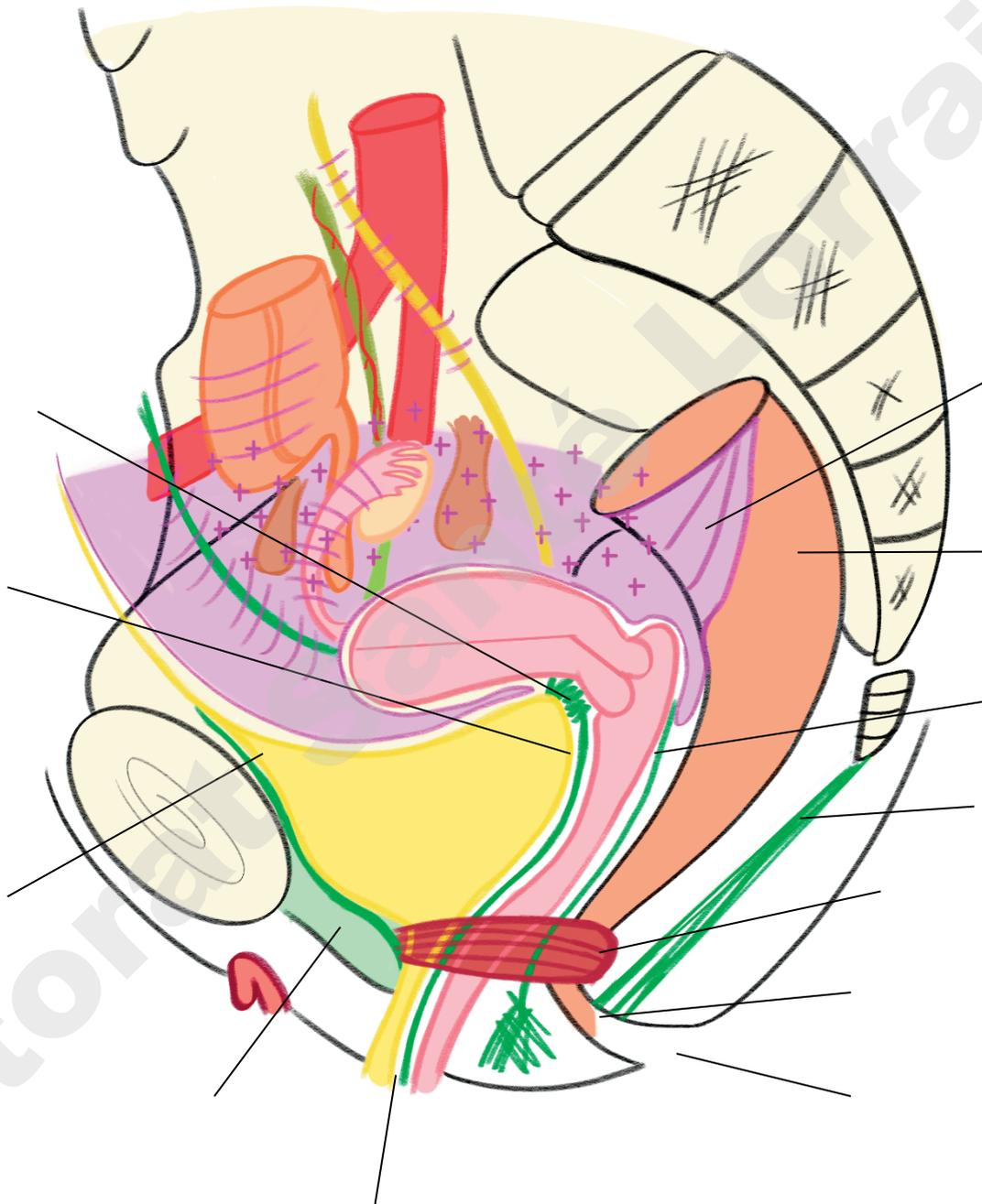

VUE FRONTALE DE LA VESSIE ET DE SES RAPPORTS

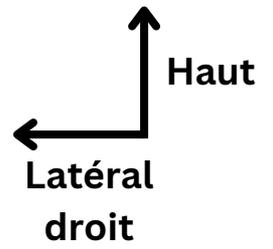

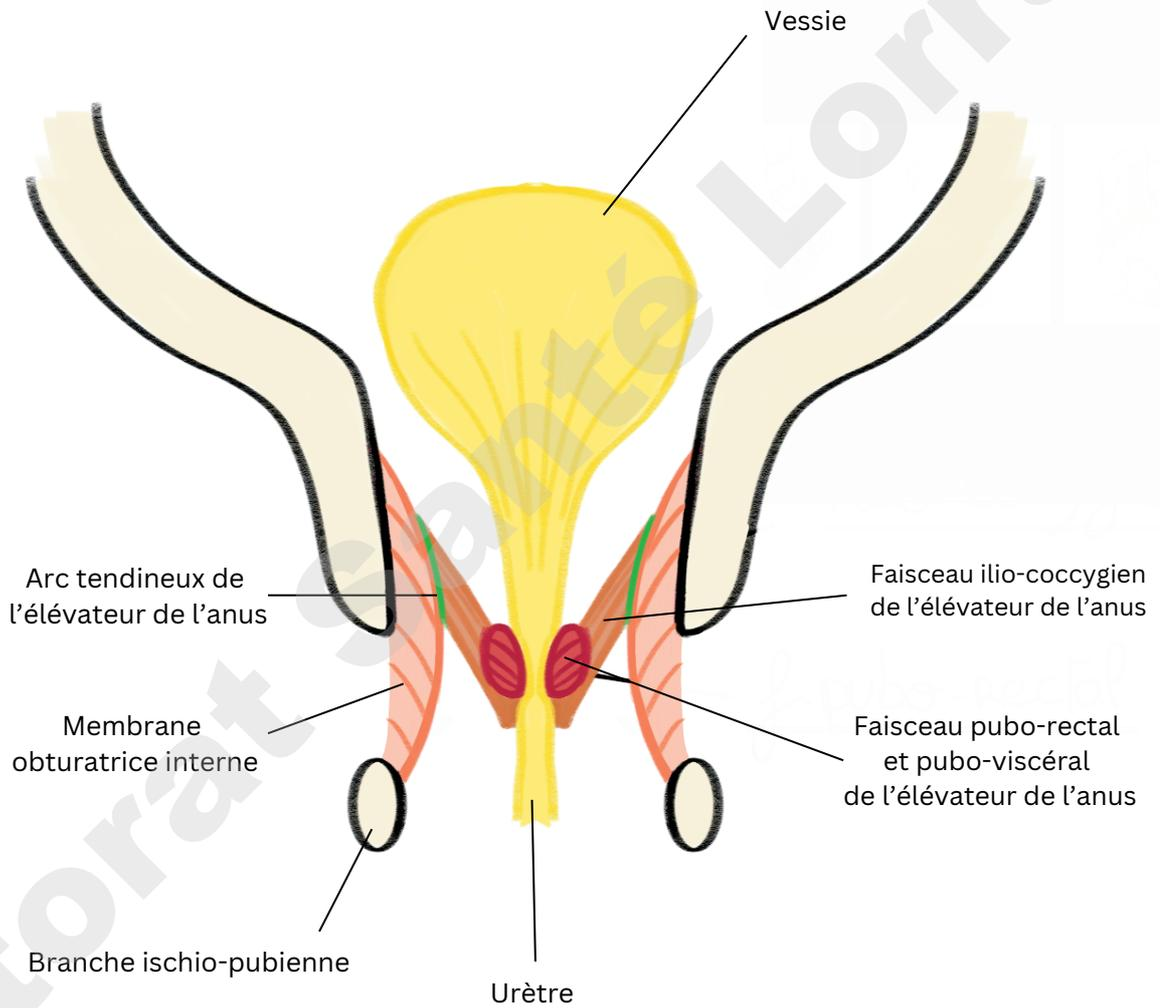

VUE DE LA VESSIE ET DE SES RAPPORTS

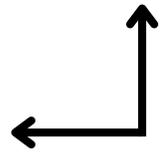

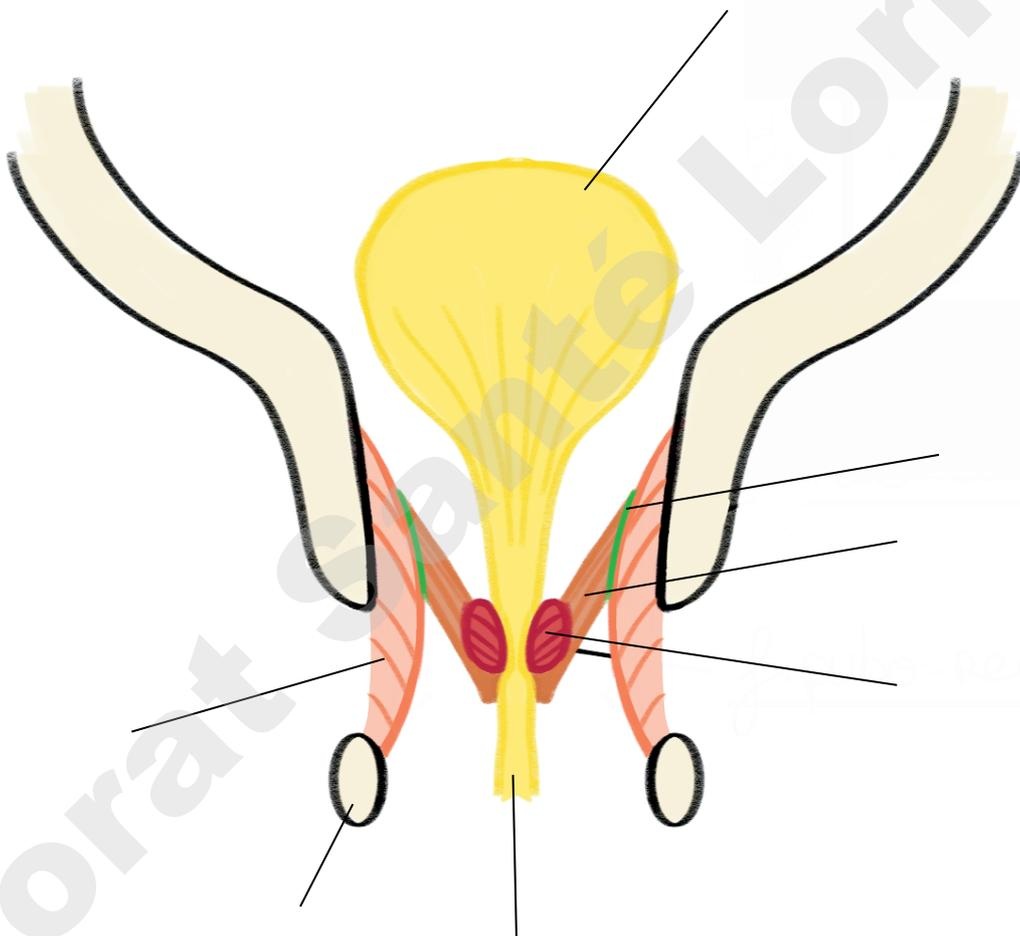

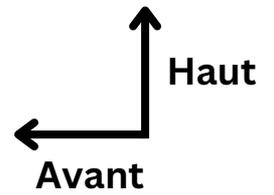

MORPHOLOGIE EXTERNE DE LA VESSIE

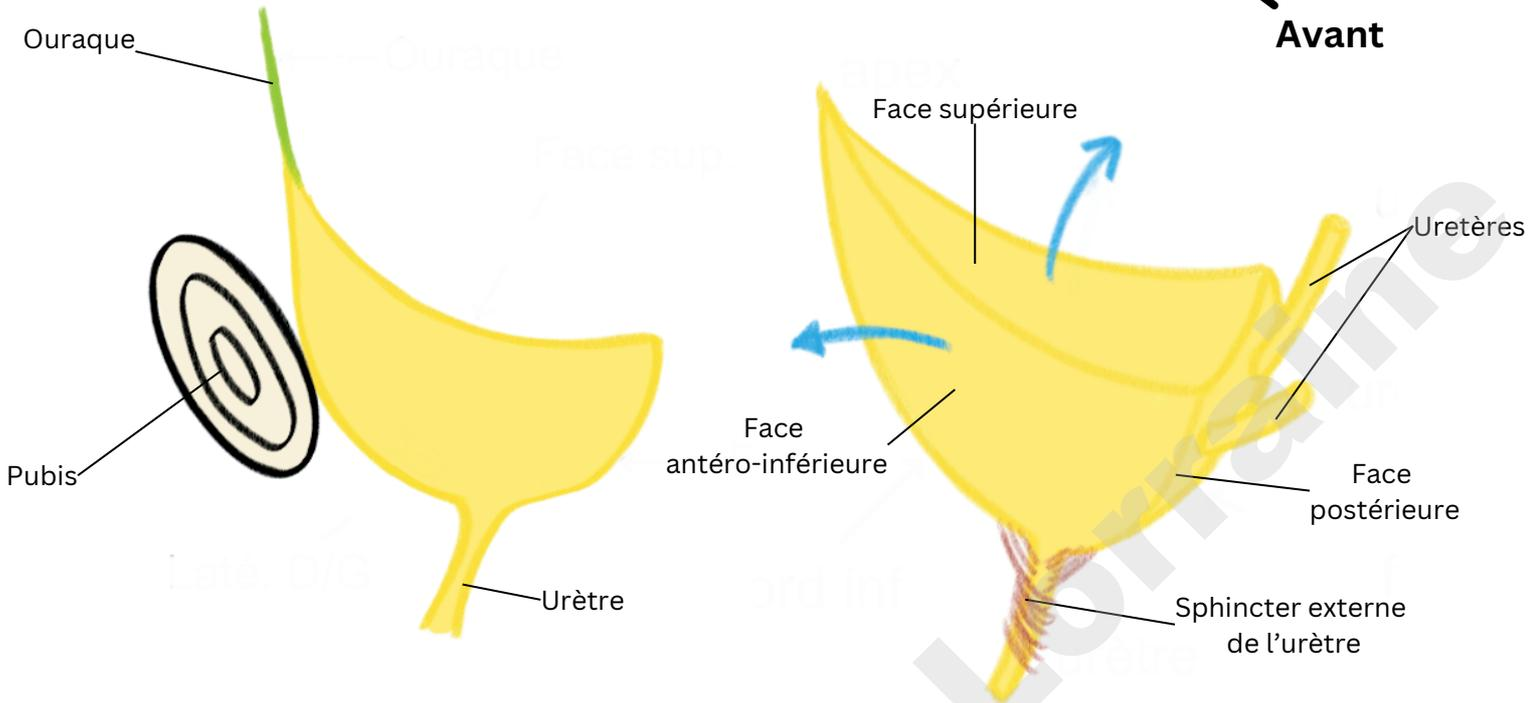

ACTION DES SPHINCTERS LORS D'UNE VIDANGE DE VESSIE

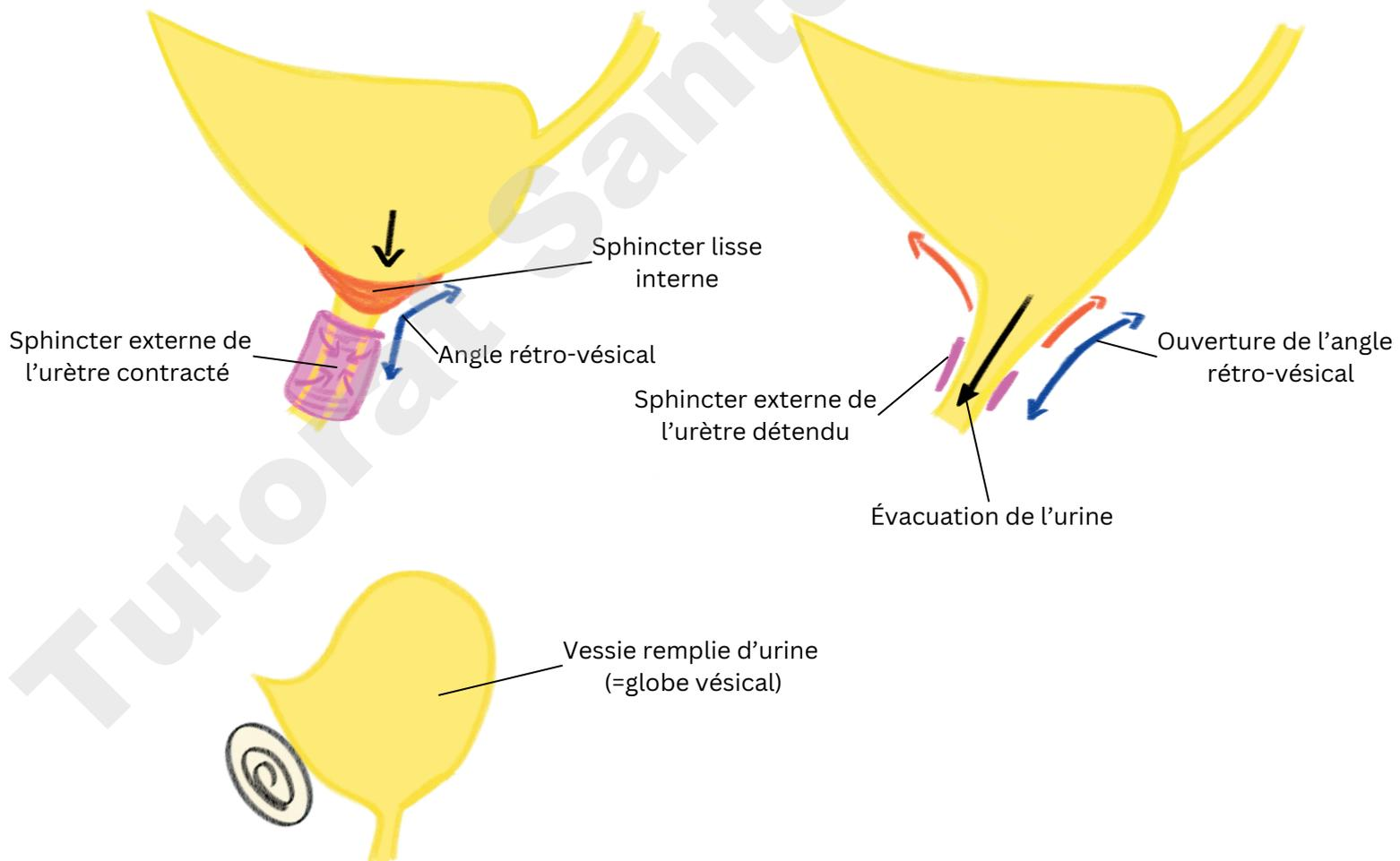

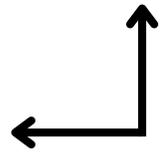

MORPHOLOGIE DE LA VESSIE



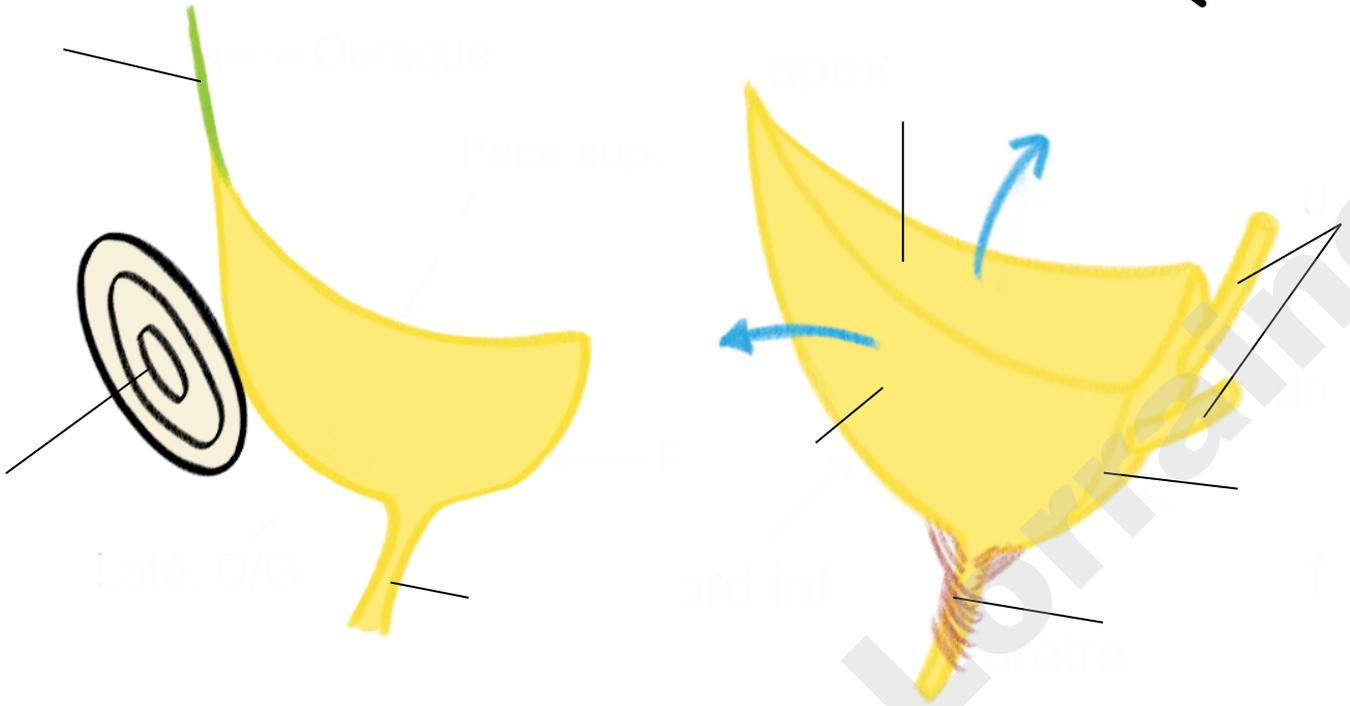

ACTION DES LORS D'UNE DE VESSIE



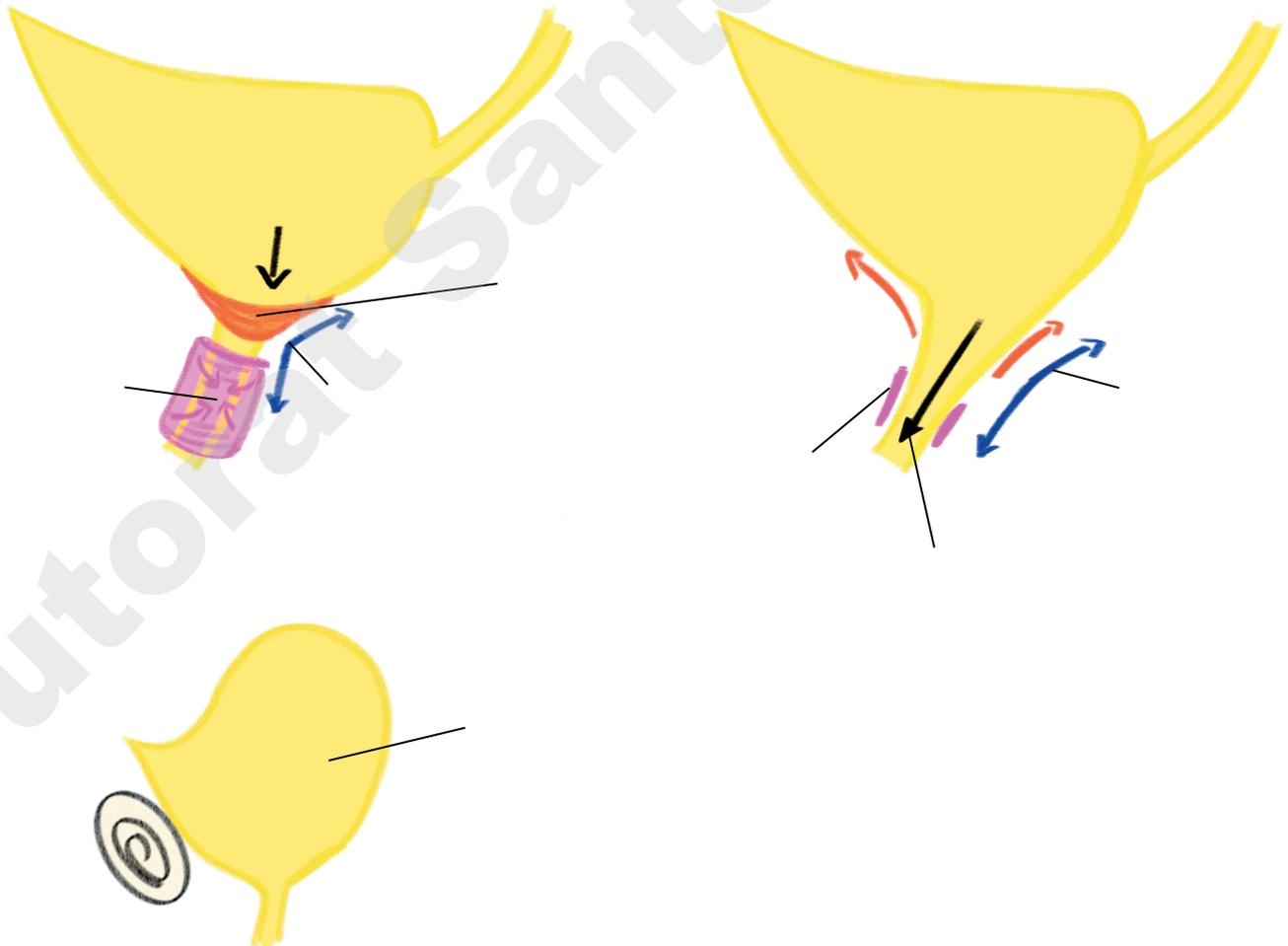

MORPHOLOGIE INTERNE DE LA VESSIE



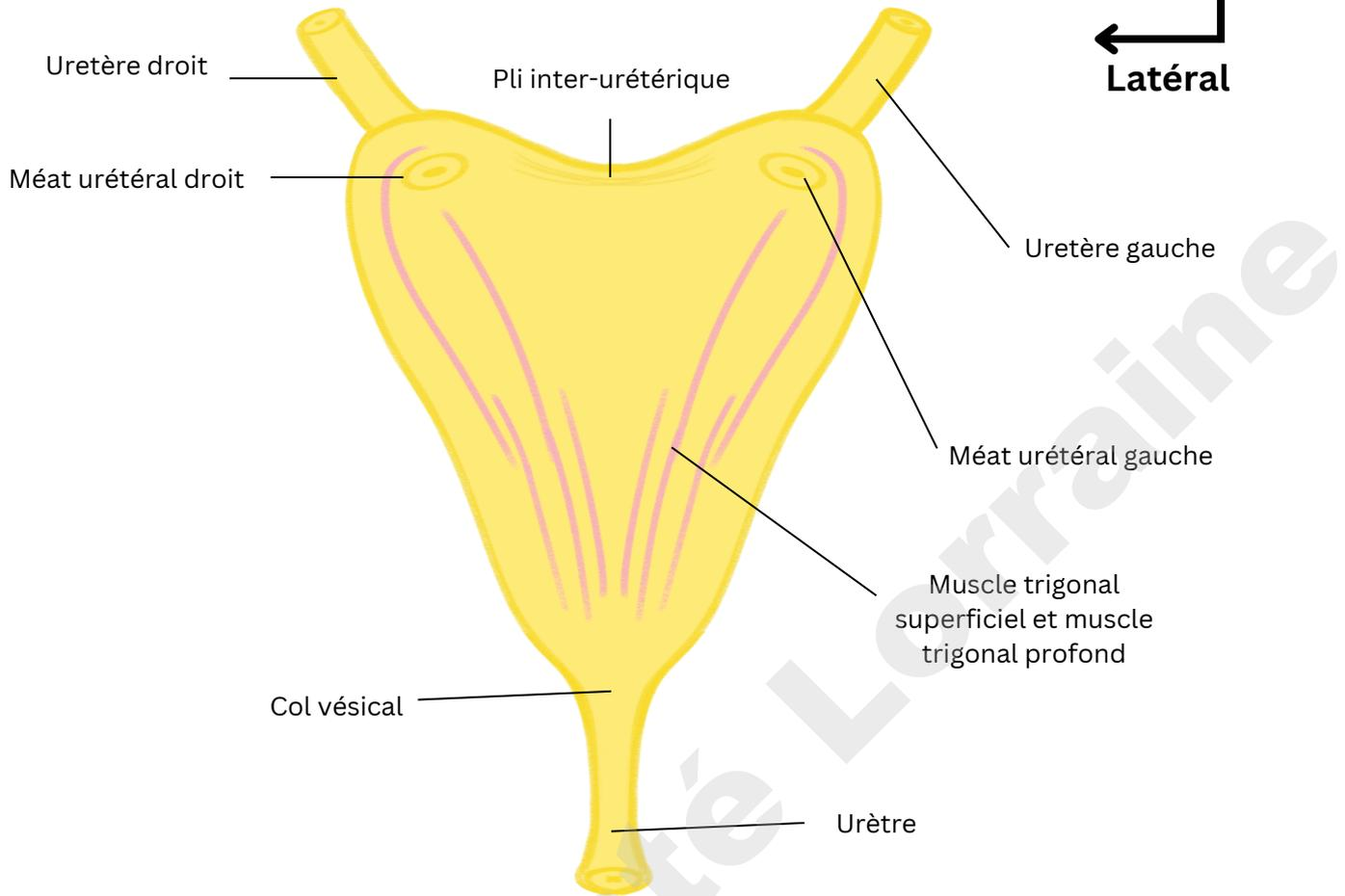

FONCTIONNEMENT DE LA CHICANE DE L'URETÈRE



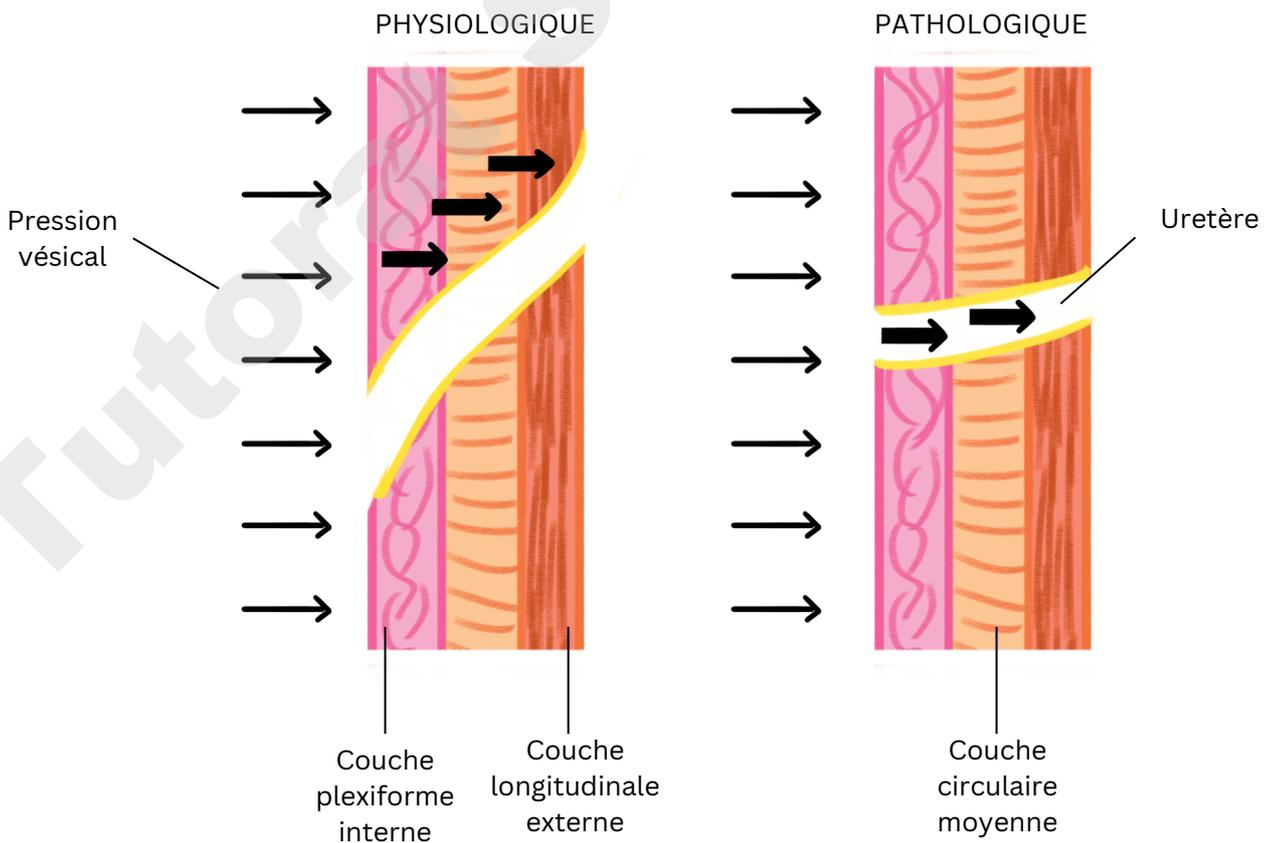

MORPHOLOGIE DE LA



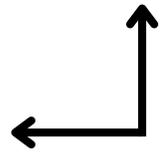

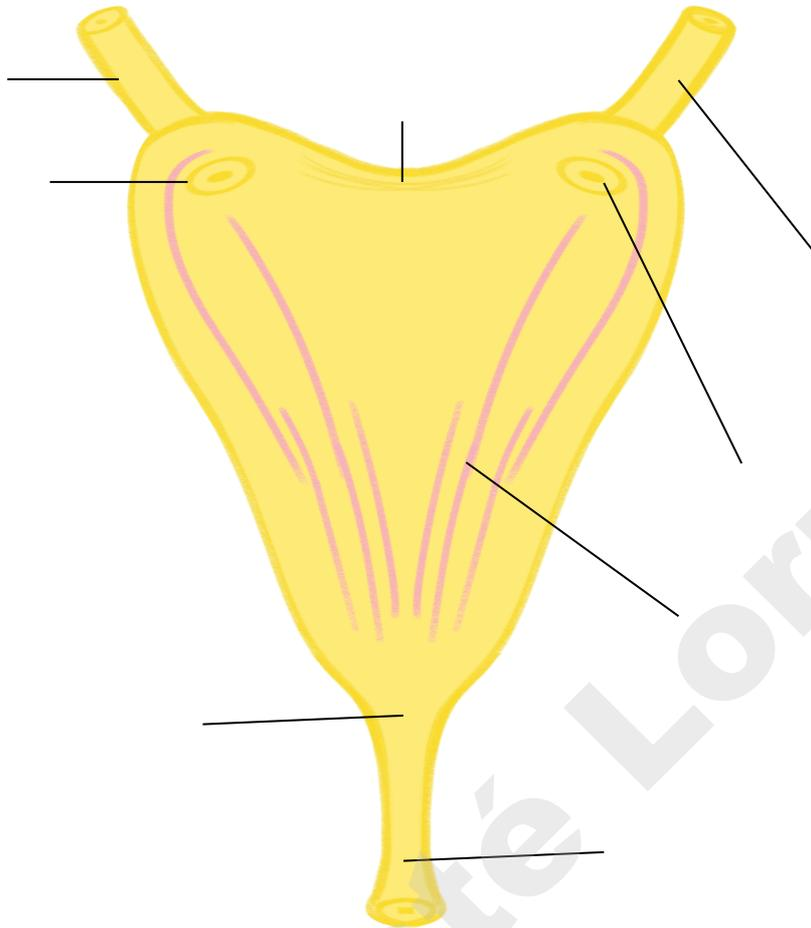

FONCTIONNEMENT DE LA DE



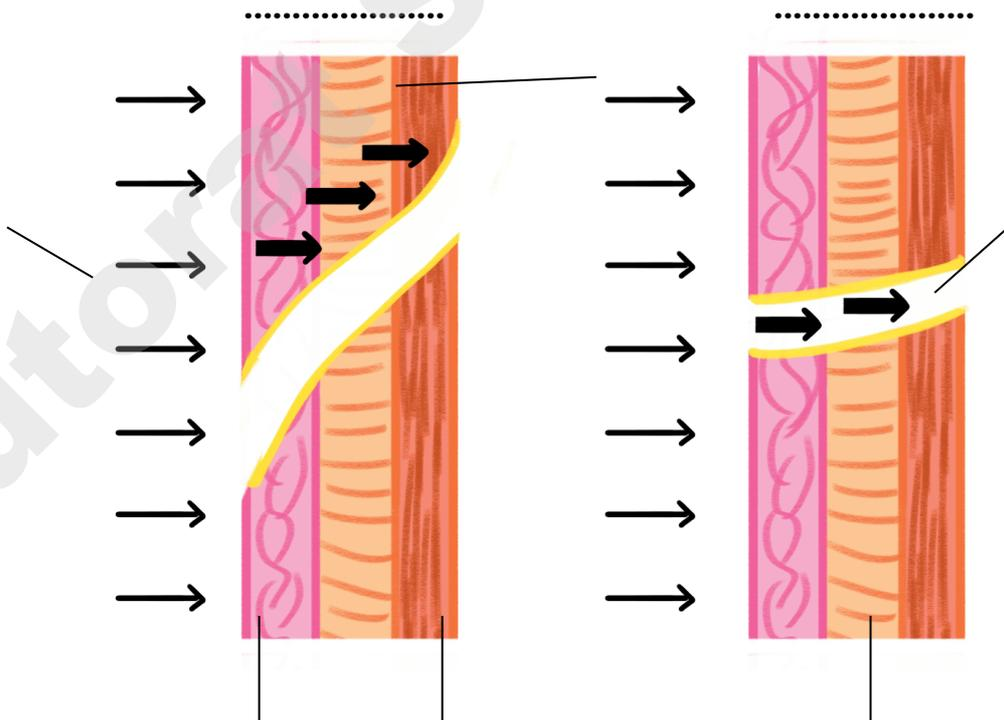

VUE SAGITTALE DE L'APPAREIL SPHINCTÉRIEN VESICAL

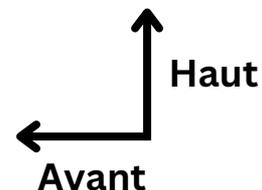

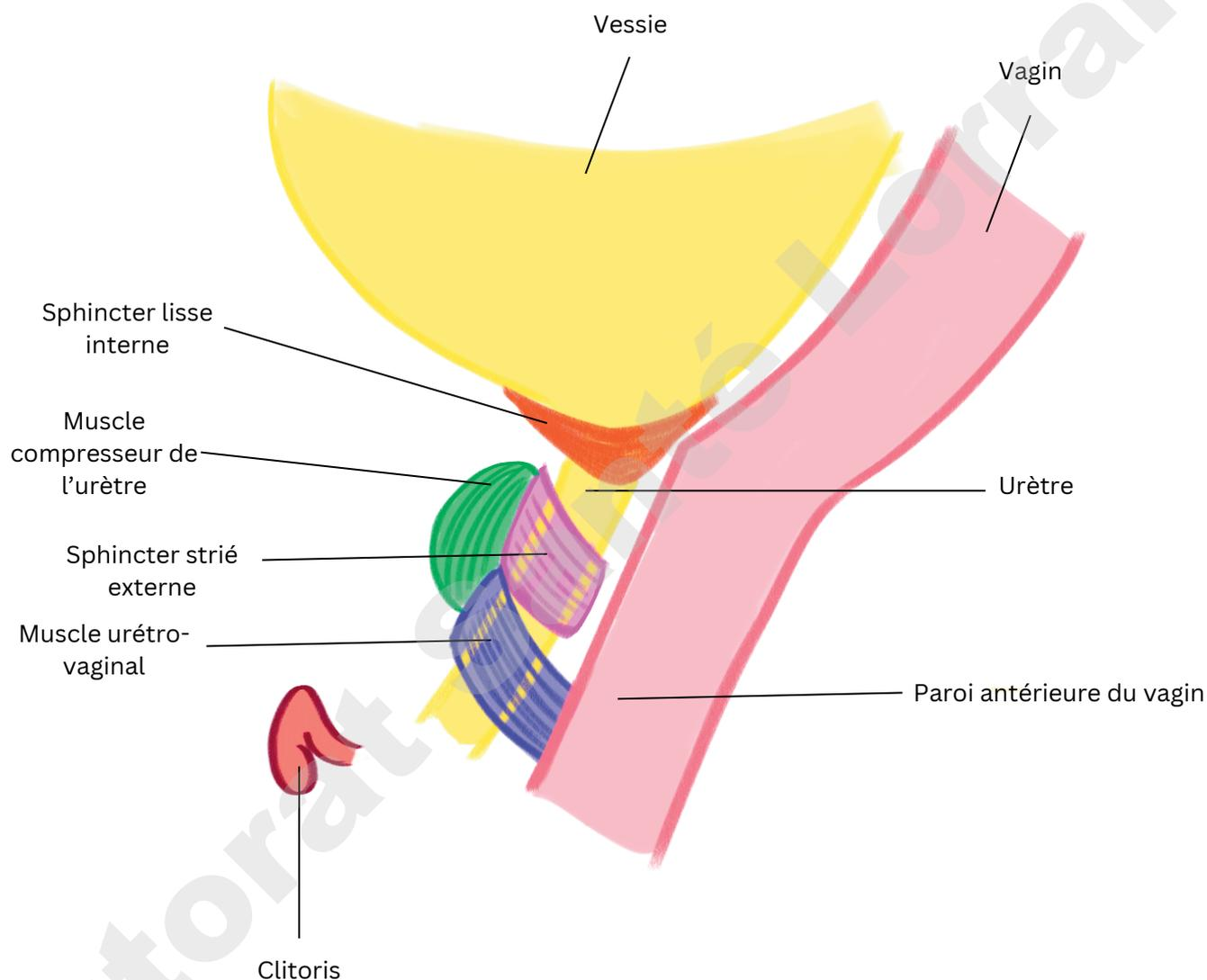

VUE DE L'APPAREIL SPHINCTÉRIEN VESICAL

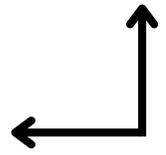

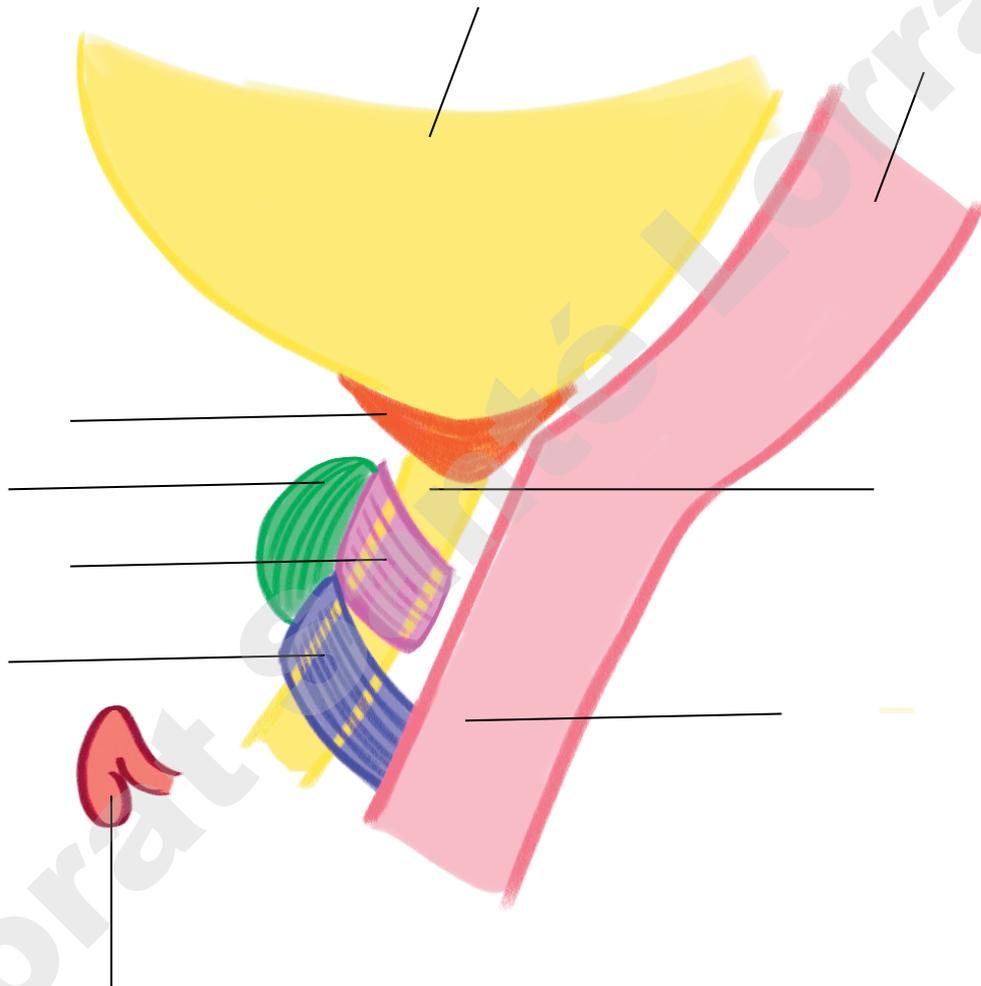

Tutorat Santé Lorraine

VUE SAGITTALE DE LA VASCULARISATION DE LA VESSIE



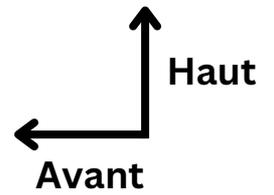

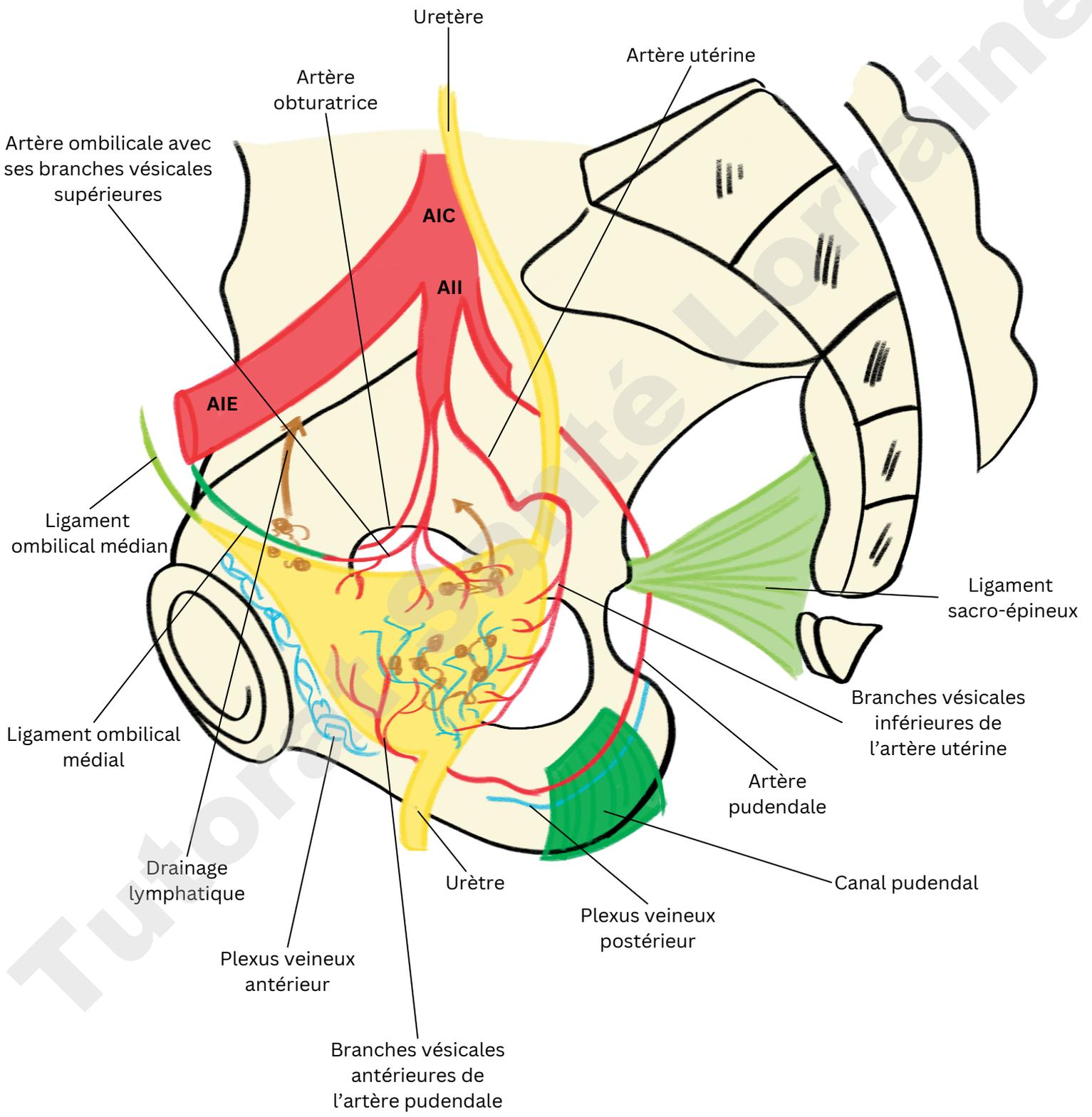

VUE DE LA DE LA



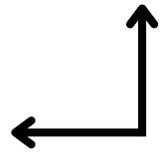

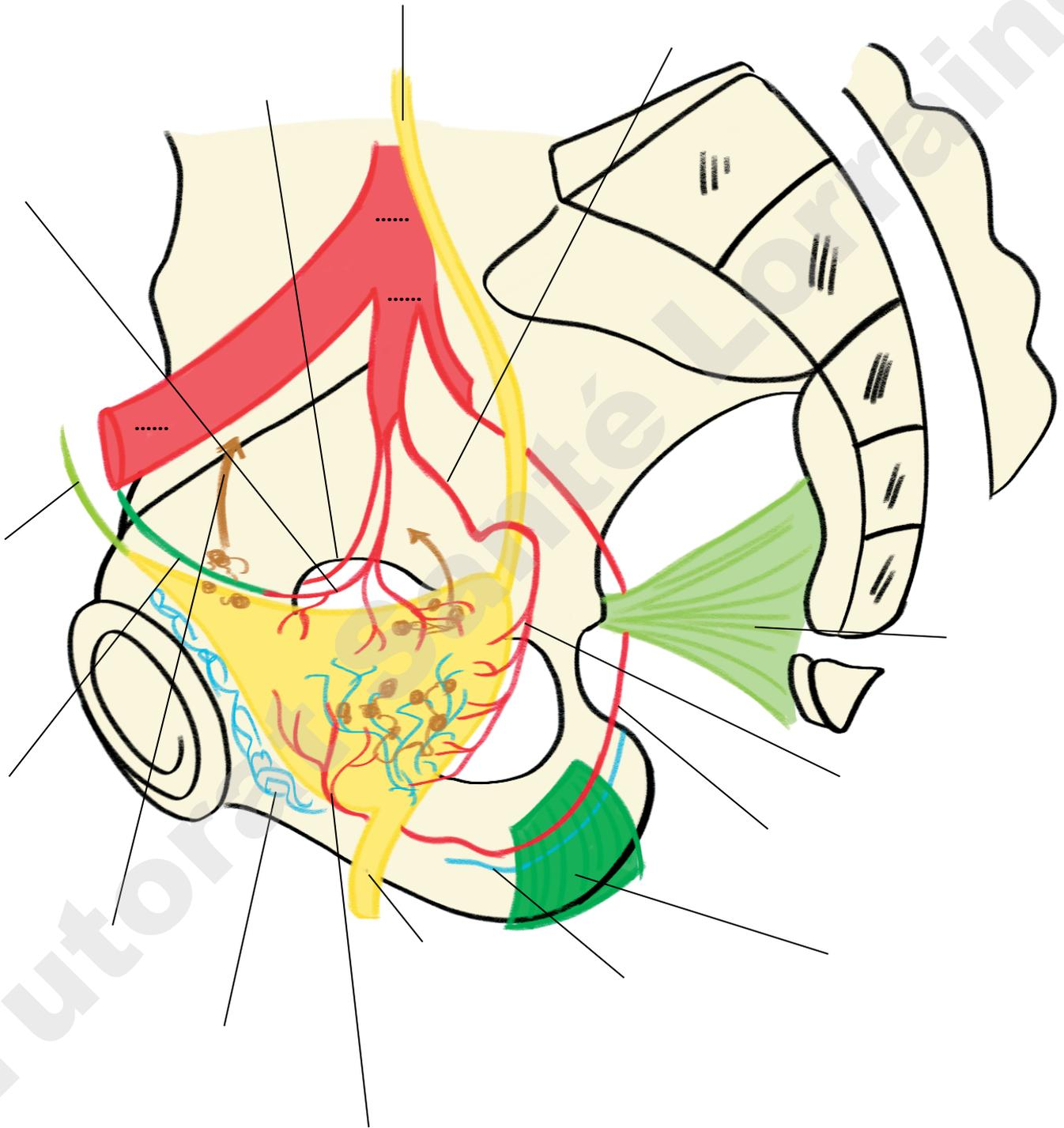

VUE MÉDIALE DES DIFFÉRENTS RAPPORTS DE LA VESSIE



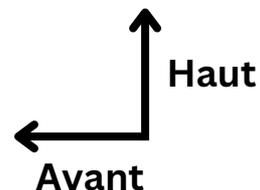

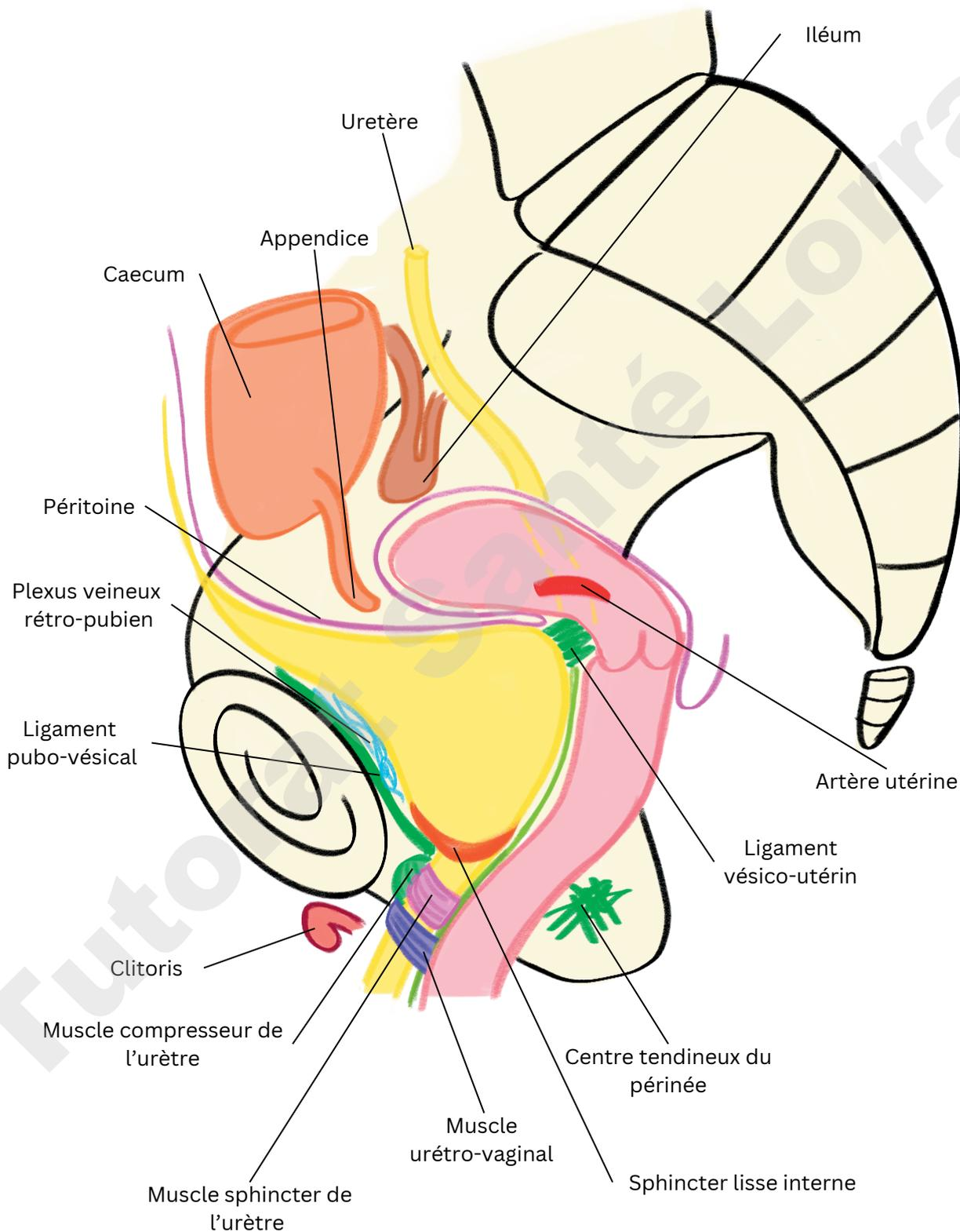

VUE DES DIFFÉRENTS DE LA VESSIE



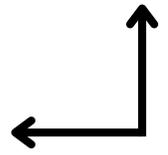

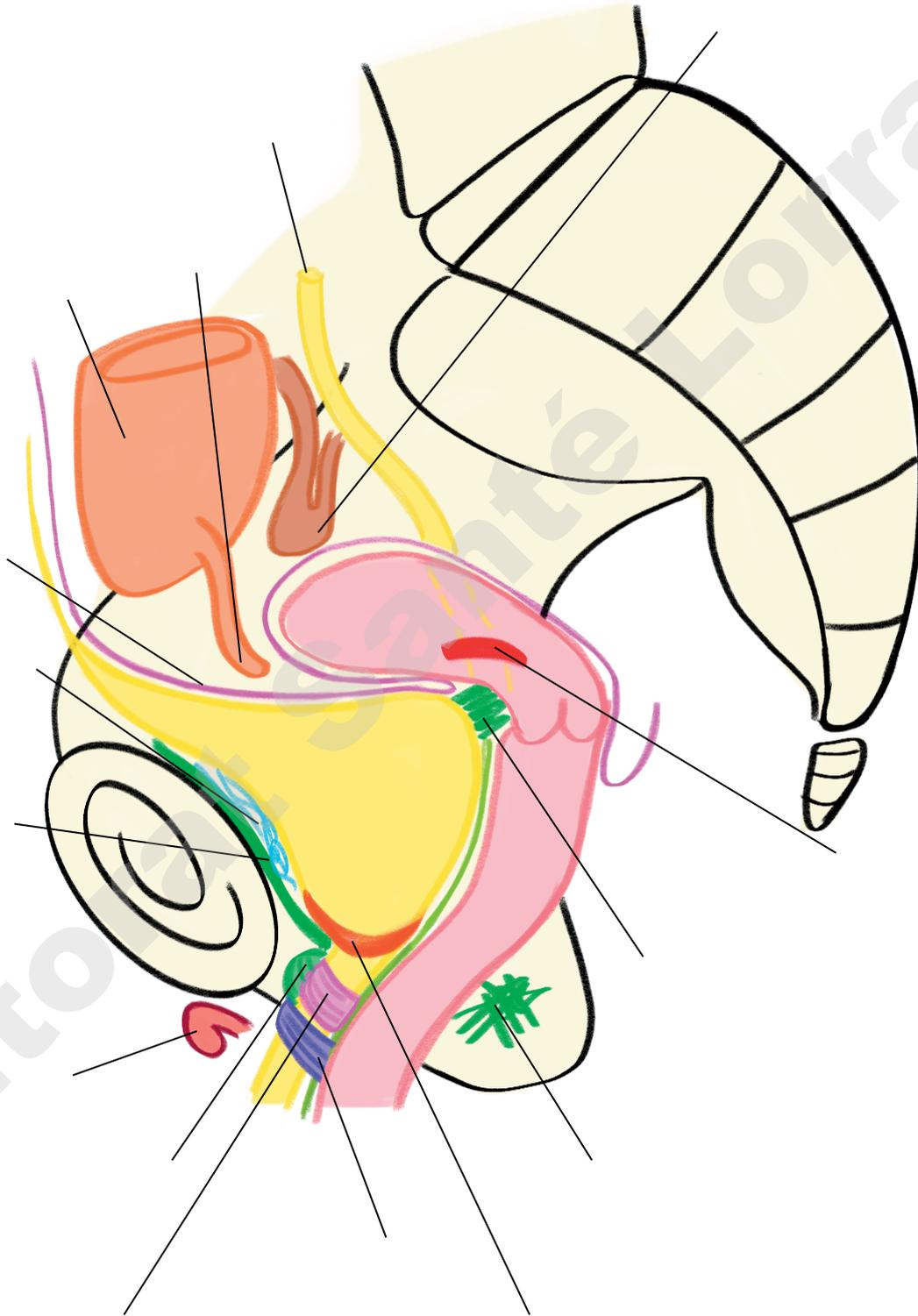

VUE ANTERO-SUPERIEURE DES RAPPORTS DE LA VESSIE



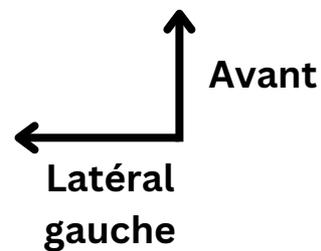

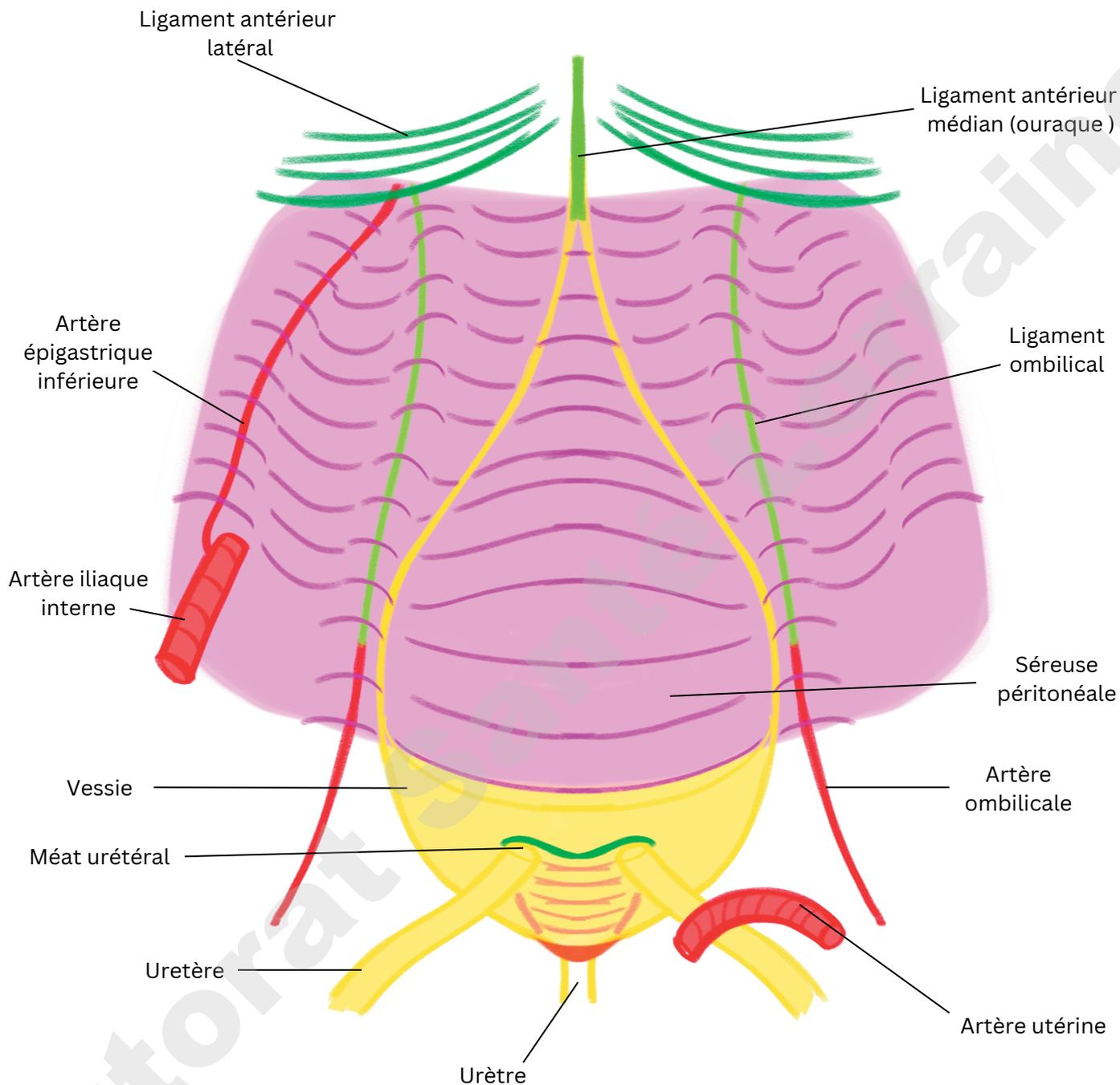

VUE DES RAPPORTS DE LA VESSIE



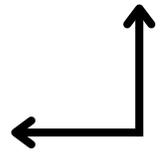

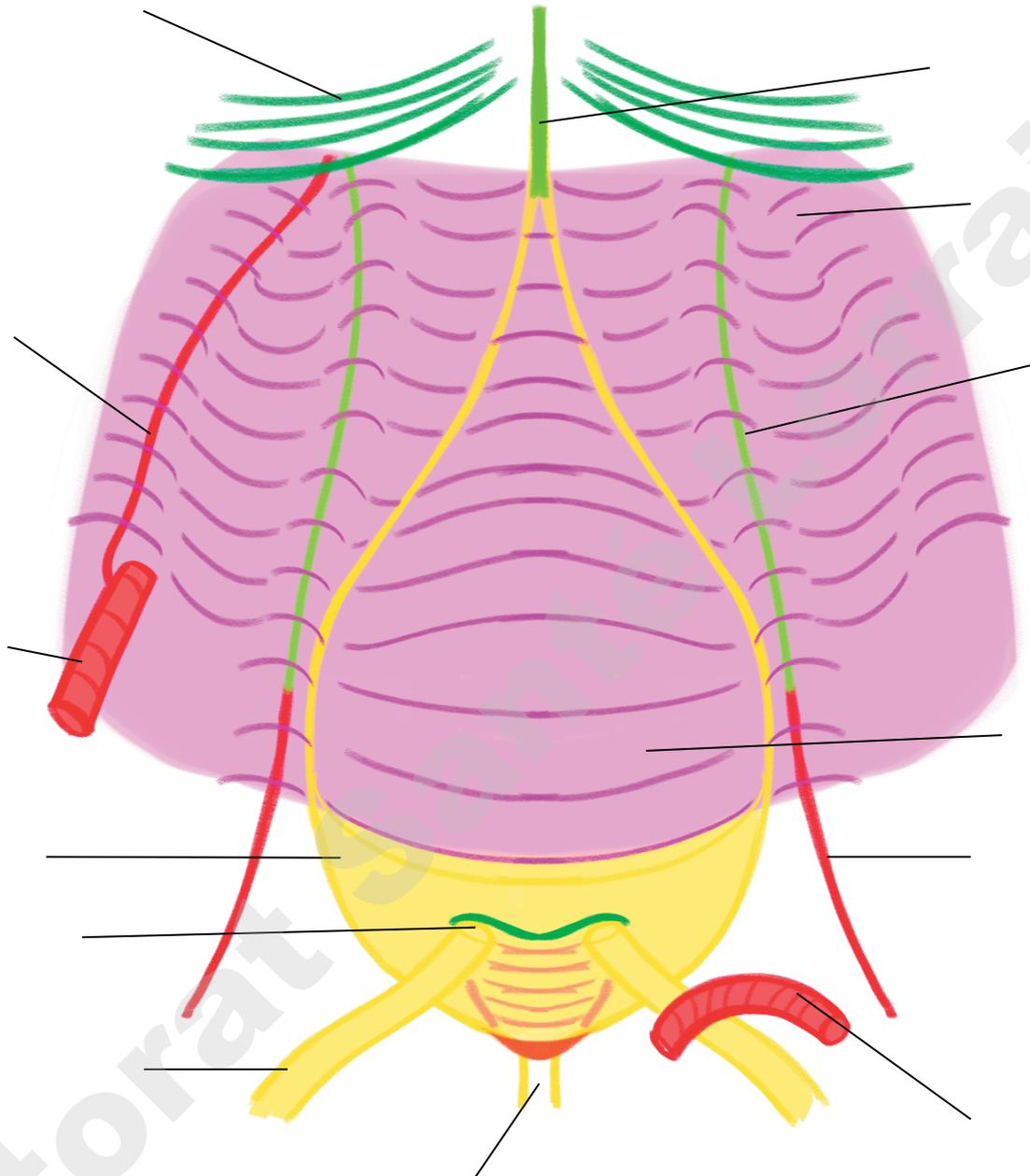

VUE FRONTALE DES RAPPORTS DE LA VESSIE



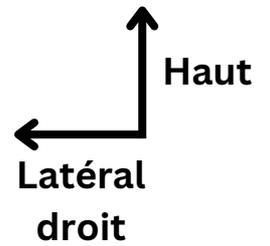

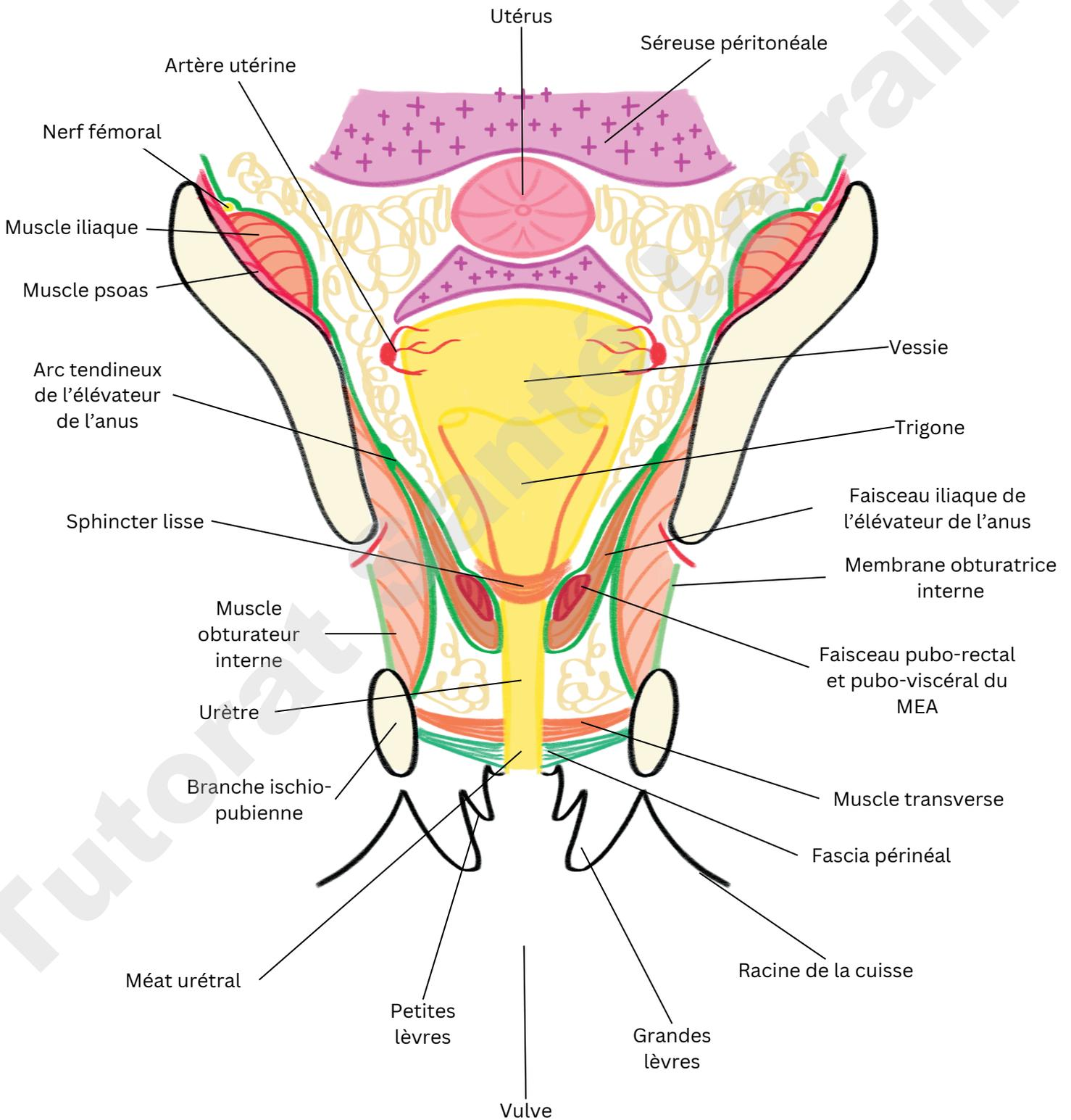

VUE DES RAPPORTS DE LA VESSIE



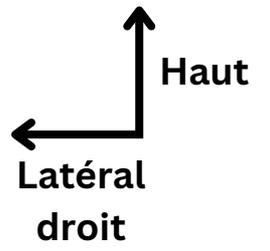

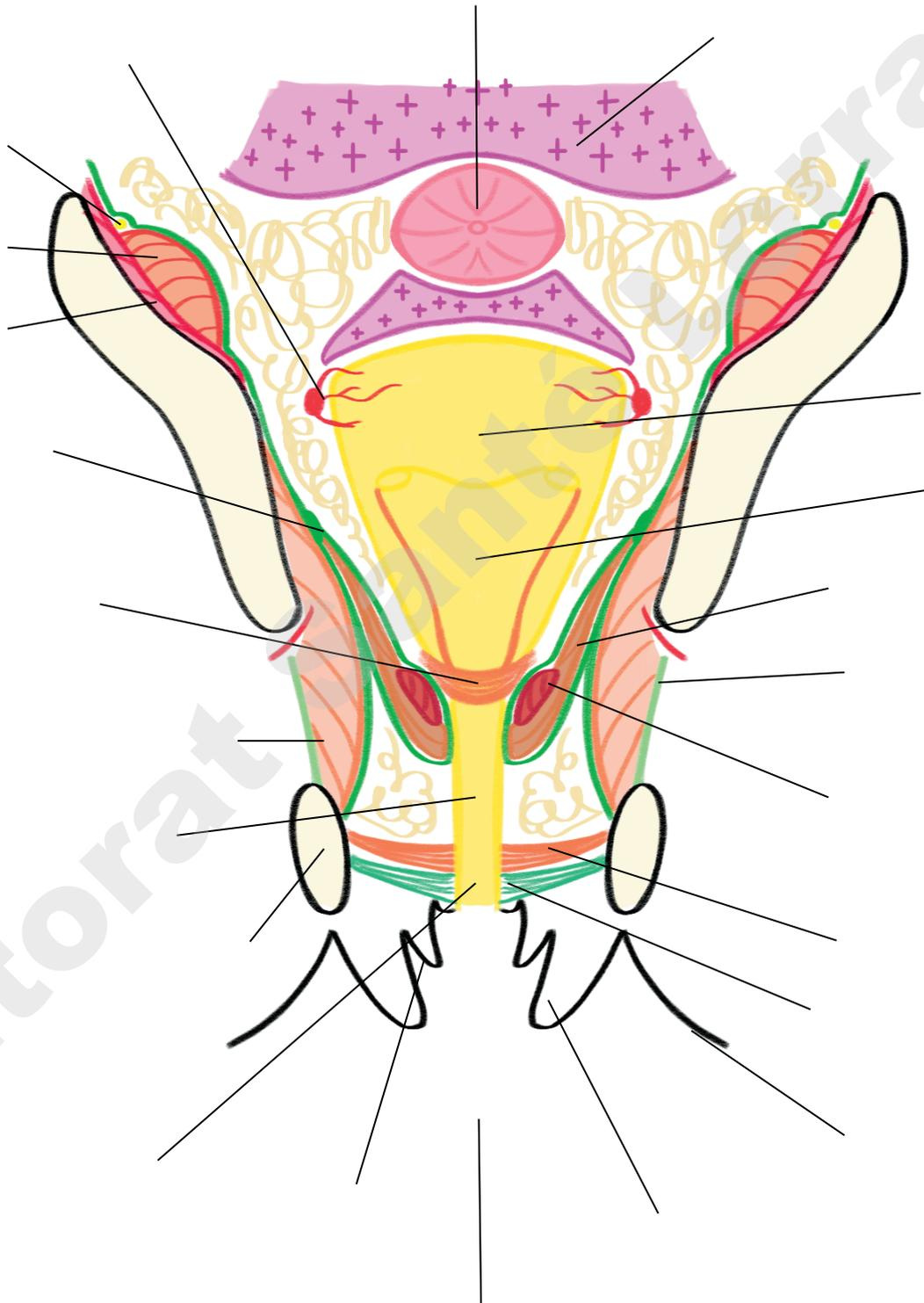

VUE GYNÉCOLOGIQUE DE LA MORPHOLOGIE VULVAIRE



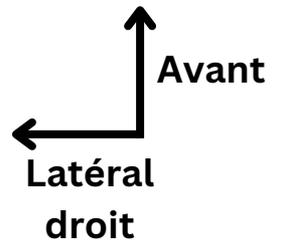

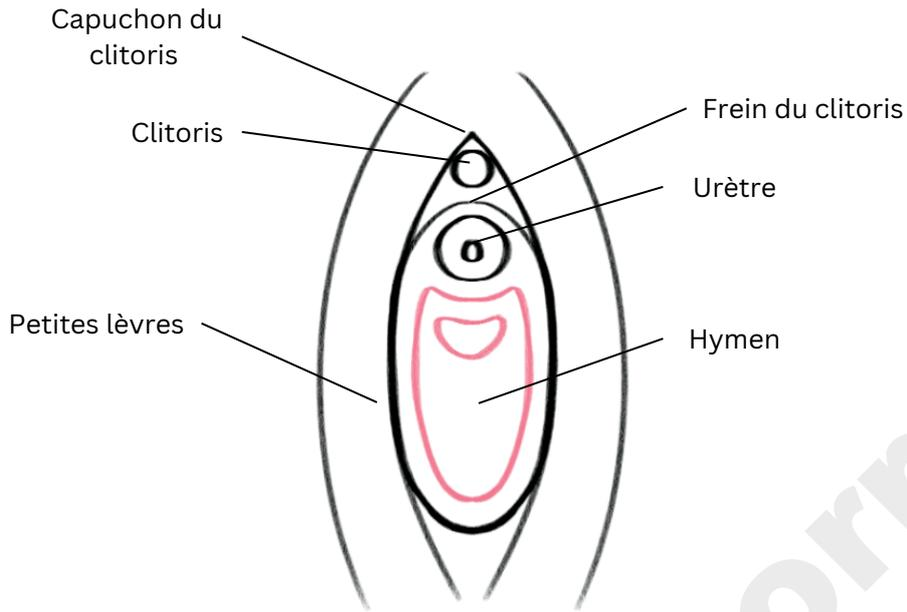

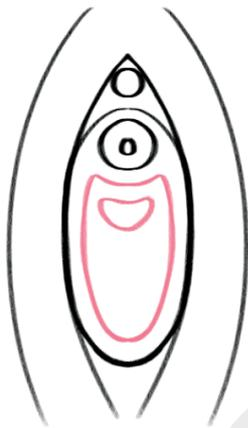

Hymen semi-lunaire



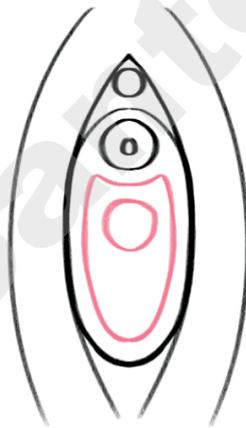

Hymen annulaire



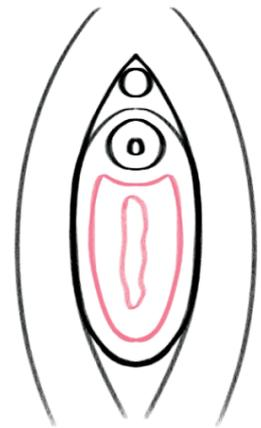

Hymen labié



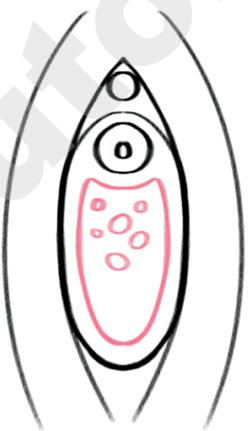

Hymen cribriforme



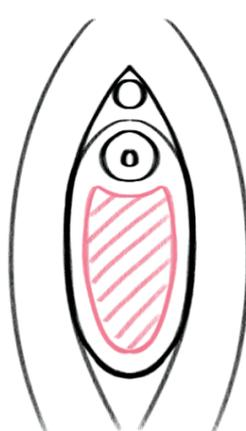

Hymen non-perforé



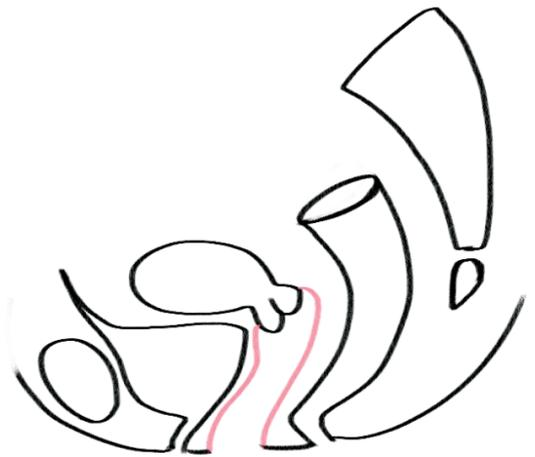

VUE DE LA



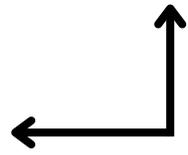

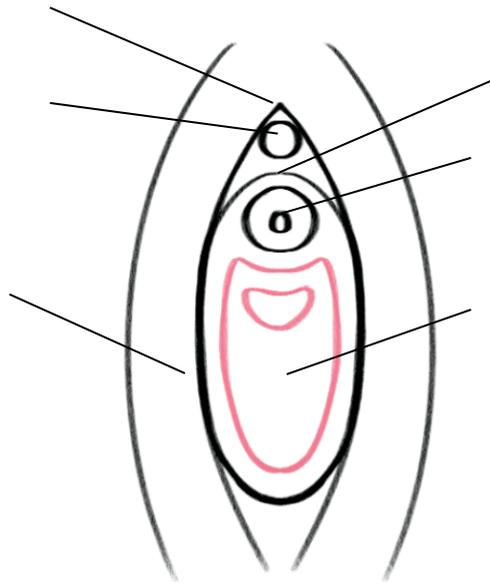

.....



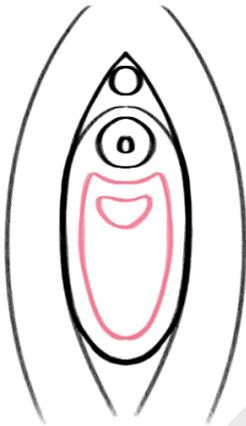

.....
.....



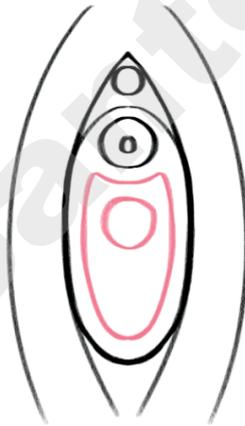

.....
.....



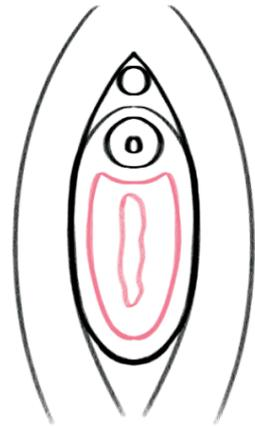

.....
.....



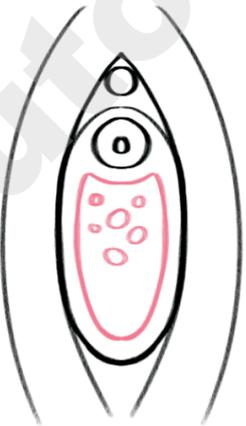

.....
.....



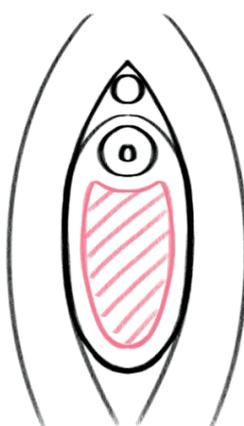

.....
.....



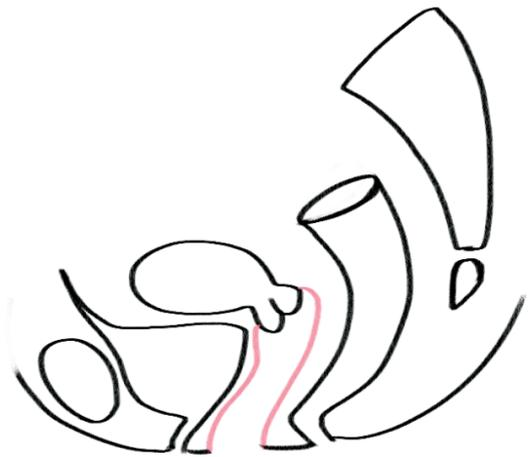

MORPHOLOGIE MUSCULAIRE DE L'UTÉRUS



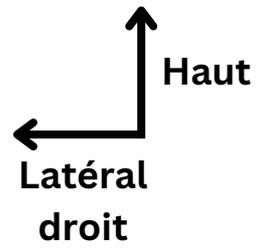

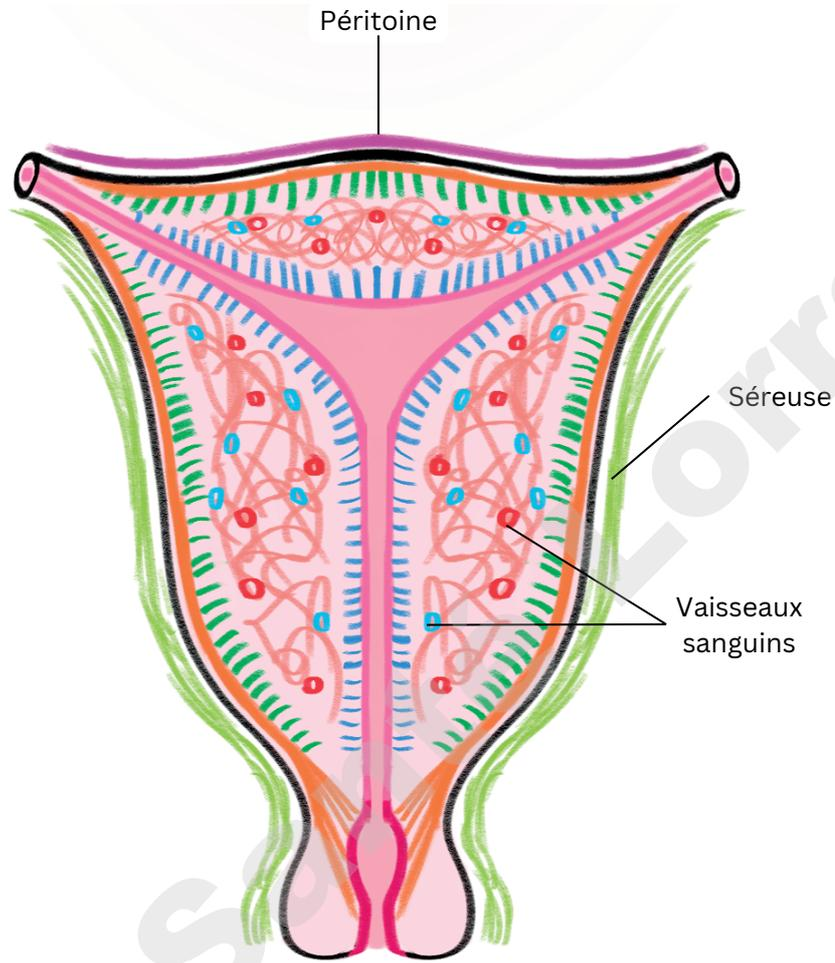

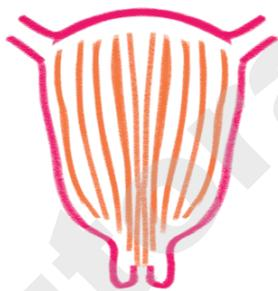

Sous-séreuse longitudinale externe



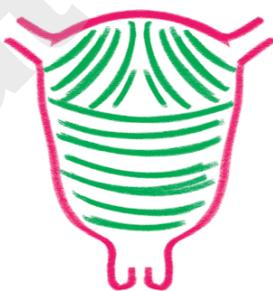

Supra-vasculaire circulaire externe



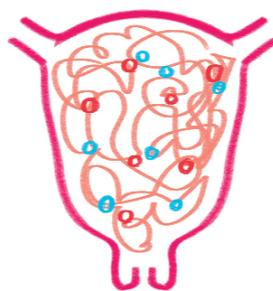

Vasculaire plexiforme/ fibres entrecroisées

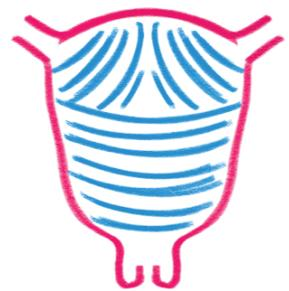

Sous-muqueuse circulaire interne

EXTÉRIEUR

INTÉRIEUR

MORPHOLOGIE DE L'UTÉRUS



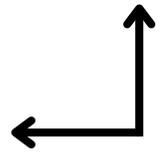

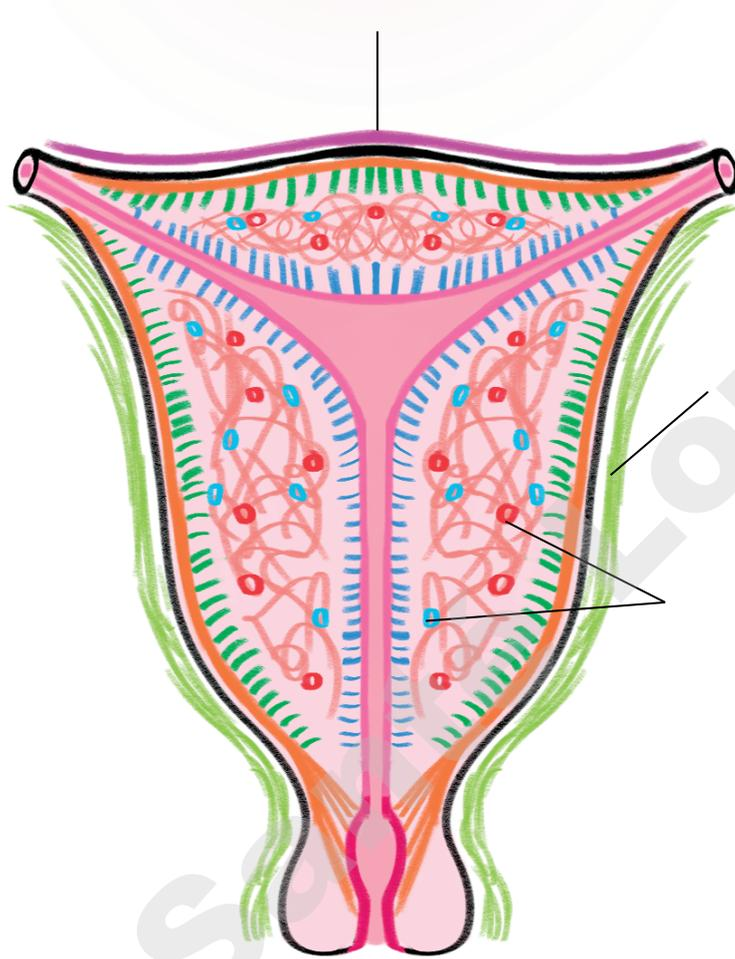

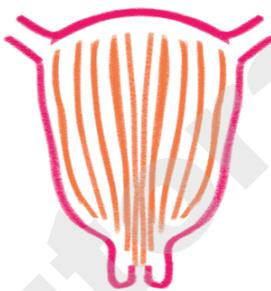

longitudinale
externe



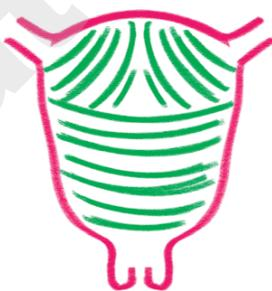

circulaire

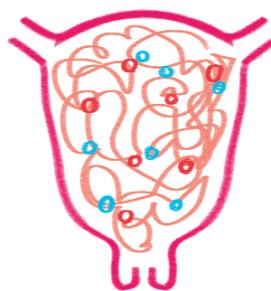

fibres
entrecroisées

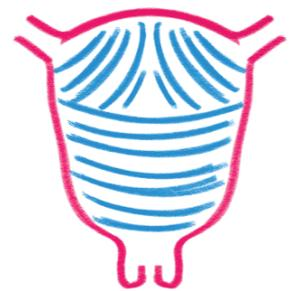

circulaire

VUE FRONTALE DU COL DE L'UTÉRUS



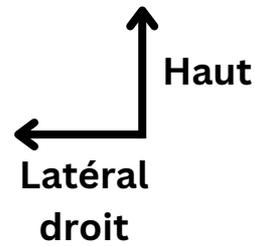

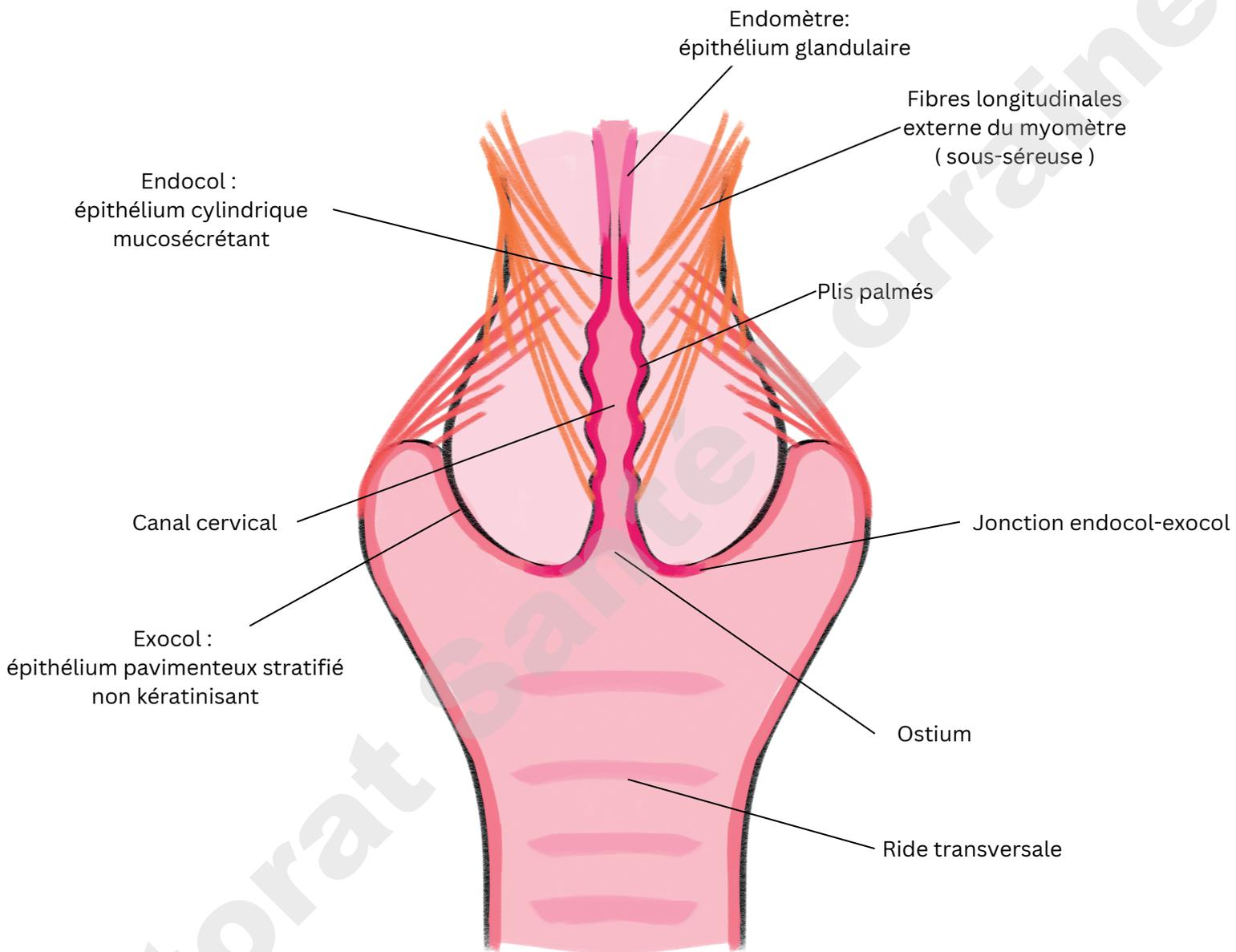

VUE DU



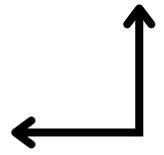

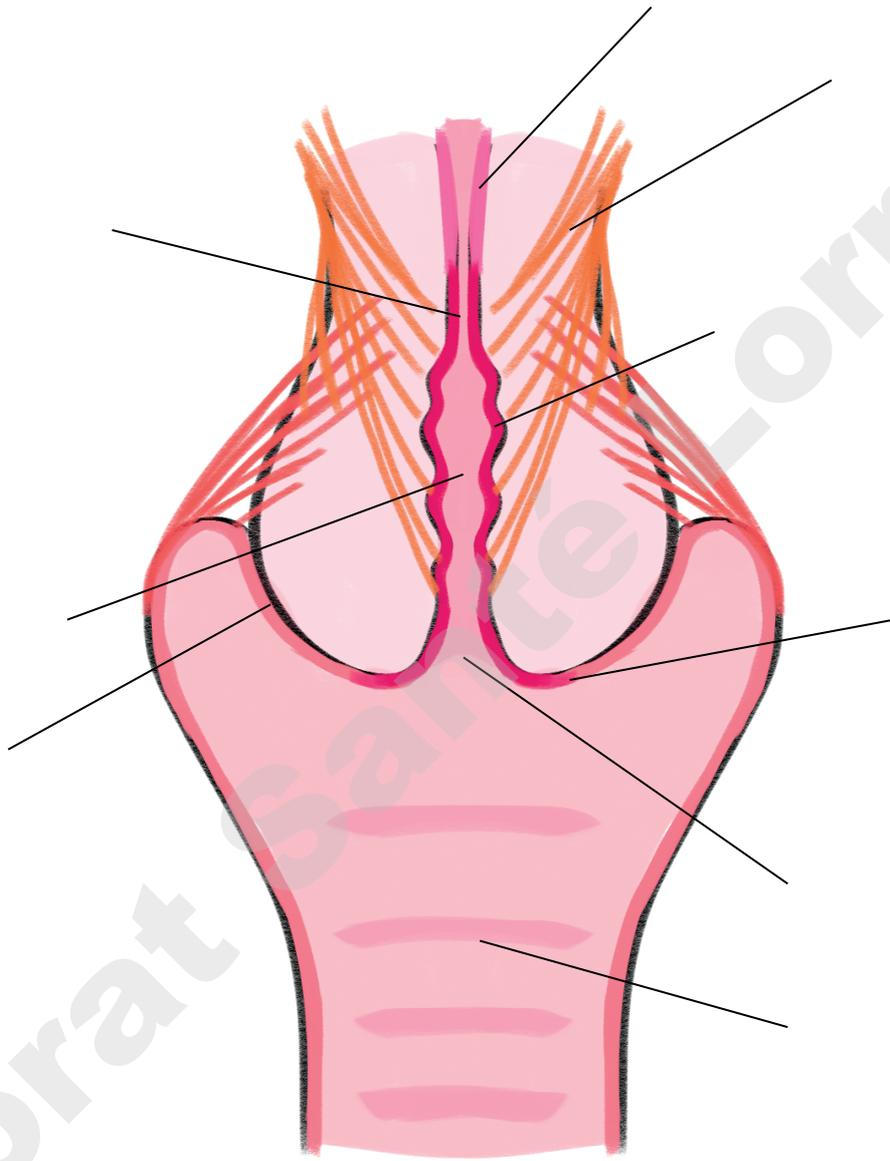

VUE FRONTALE DE LA VASCULARISATION DE L'UTÉRUS ET DU VAGIN

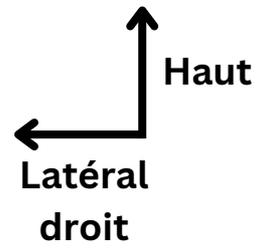

VUE ANTÉRIEURE



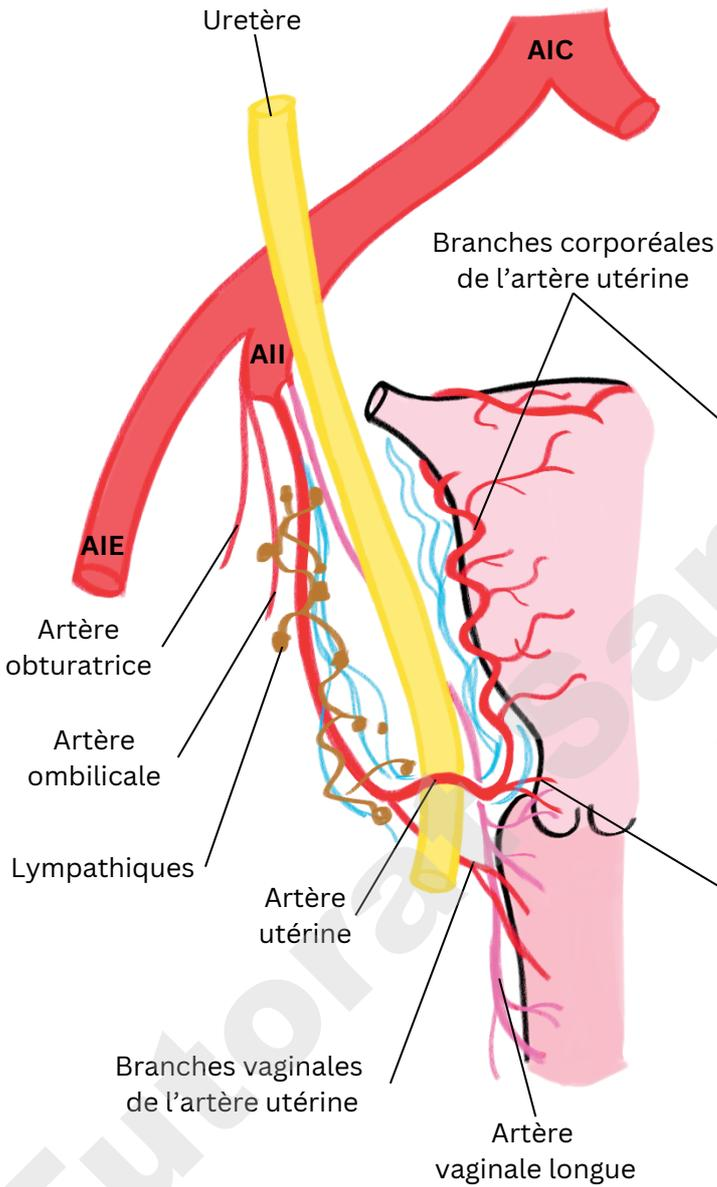

VUE POSTÉRIEURE

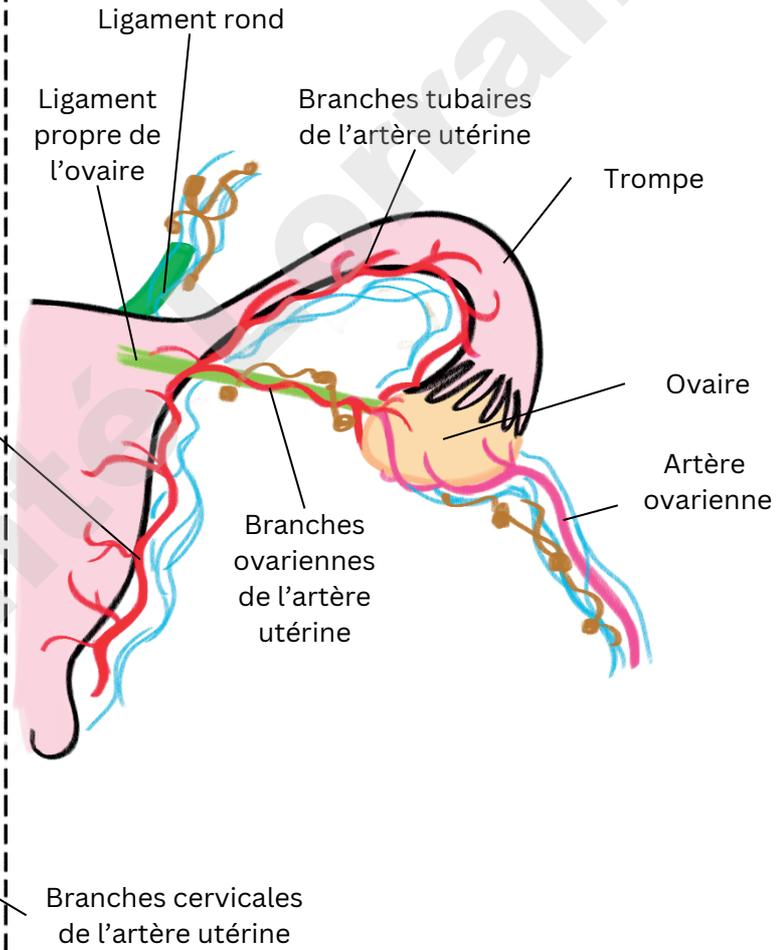

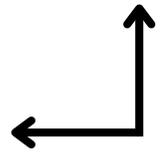

VUE DE LA DE L'.....
ET DU

VUE

VUE



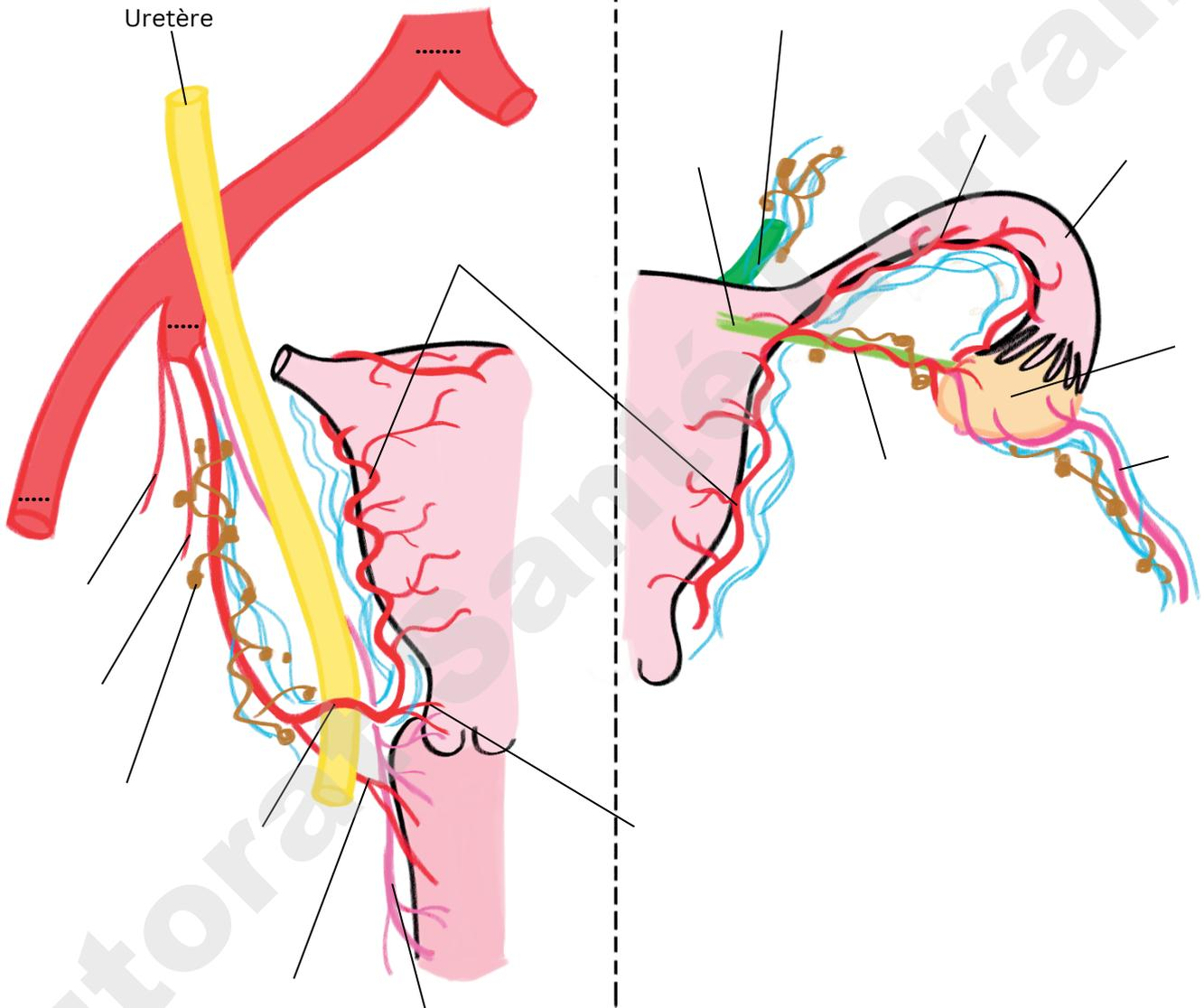

COUPE FRONTALE DU VAGIN ET DE SES STRUCTURES DE SOUTIEN



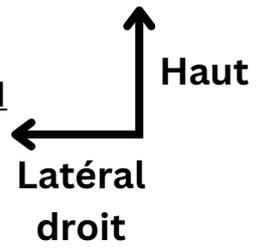

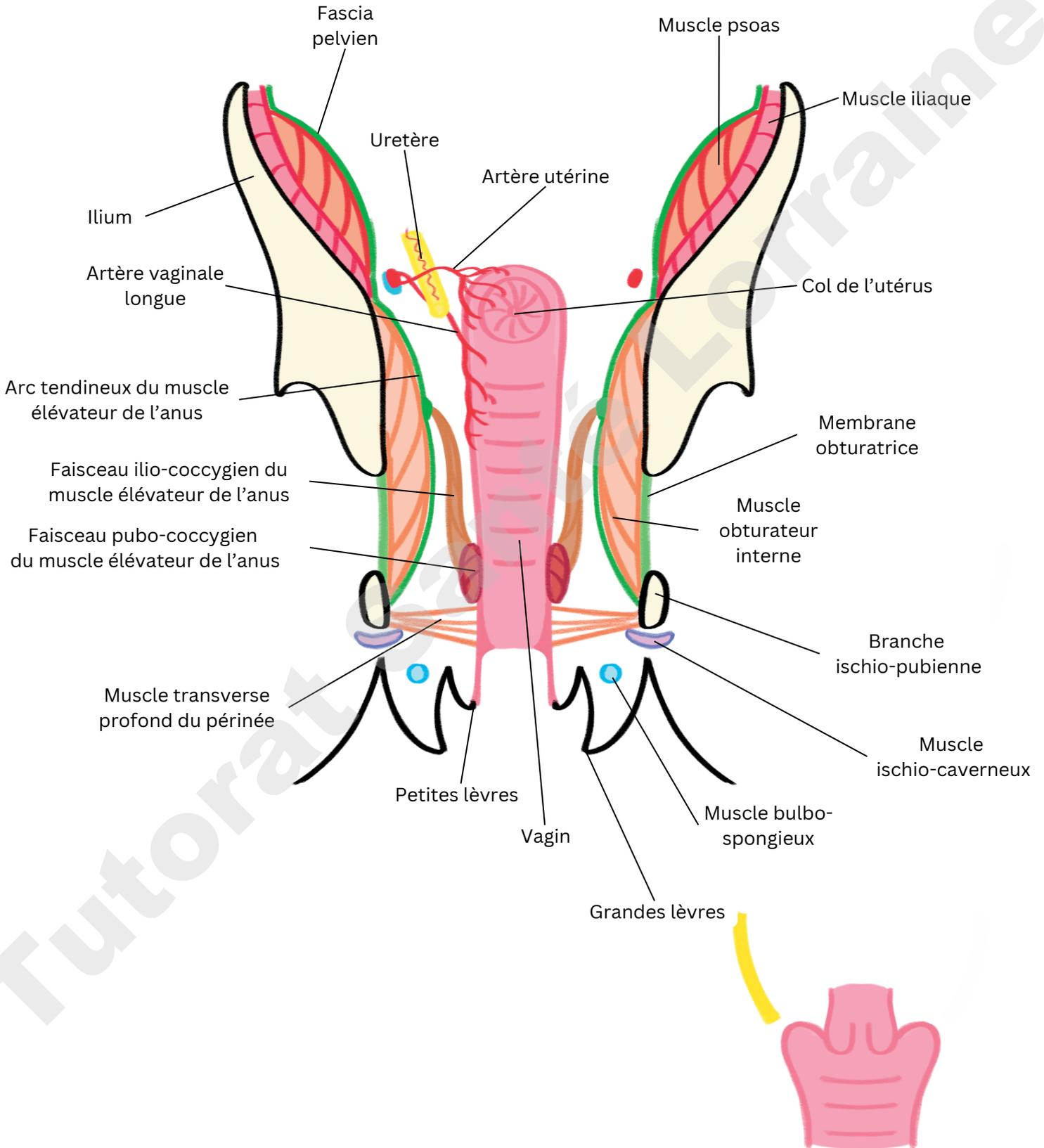

COUPE DU ET DE



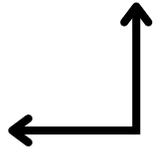

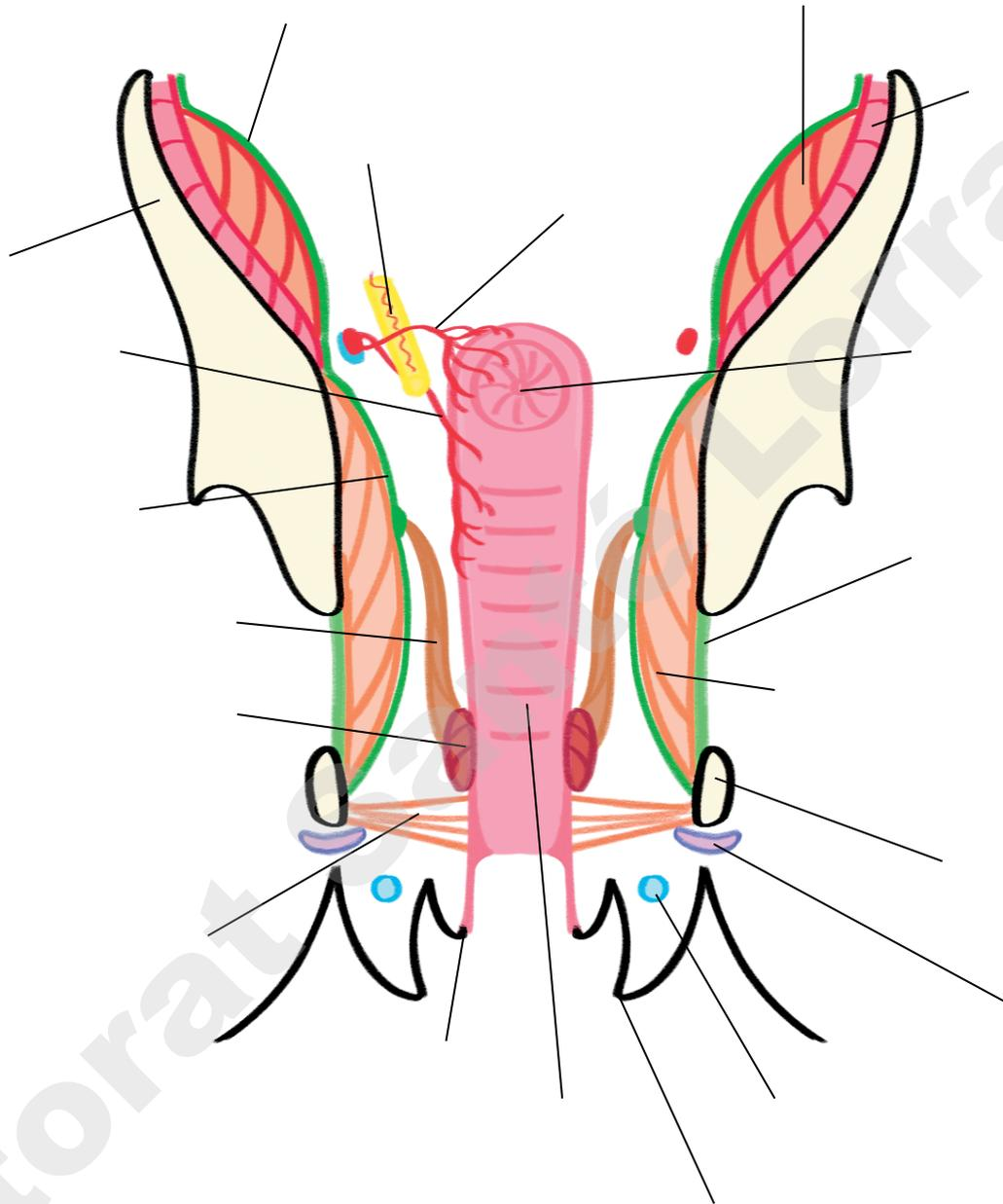

VUE LATÉRALE MÉDIALE DU CANAL ANAL



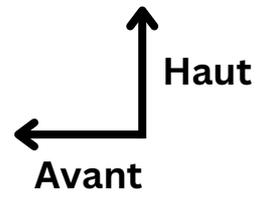

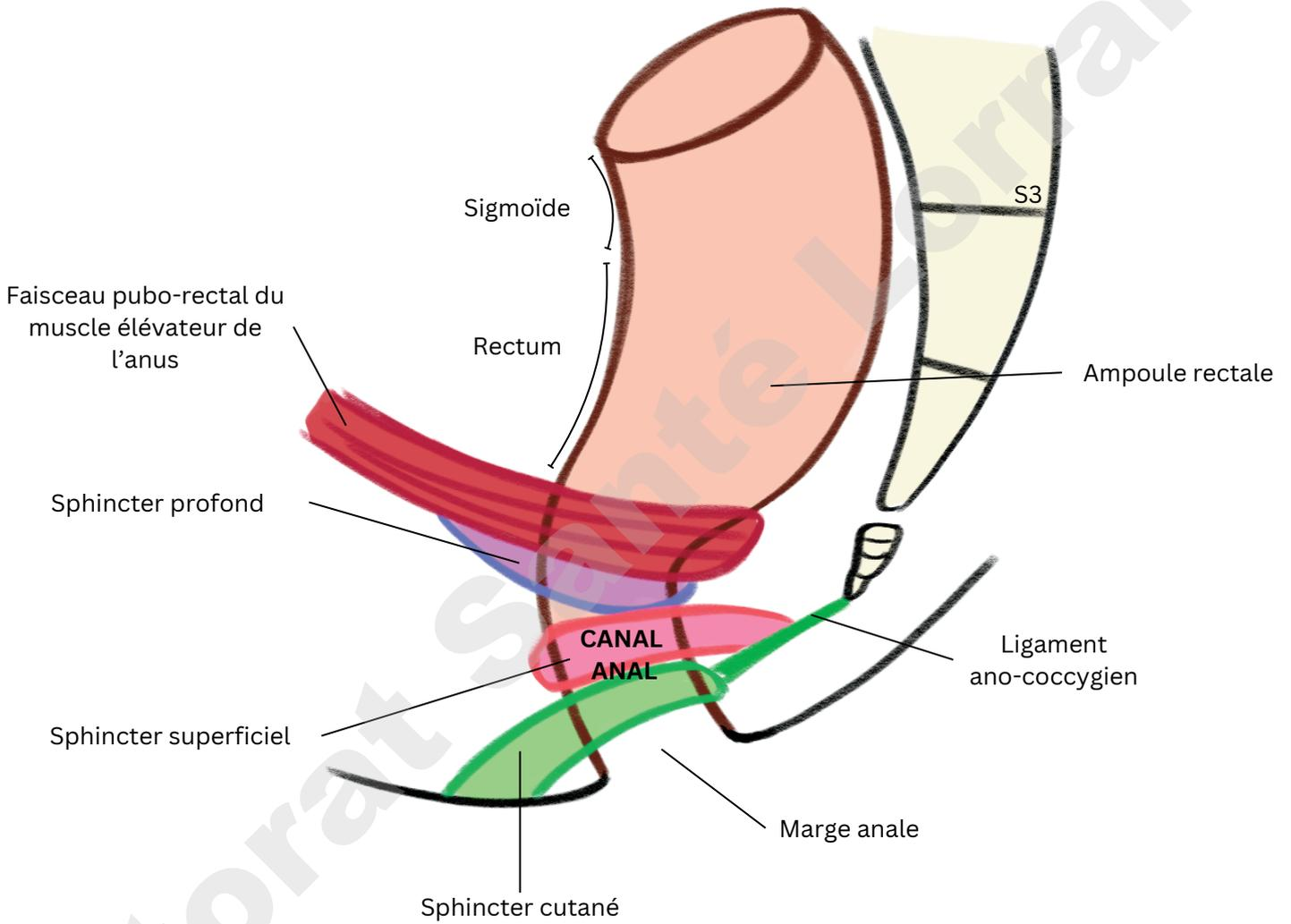

VUE DU



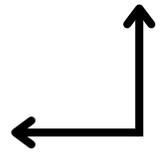

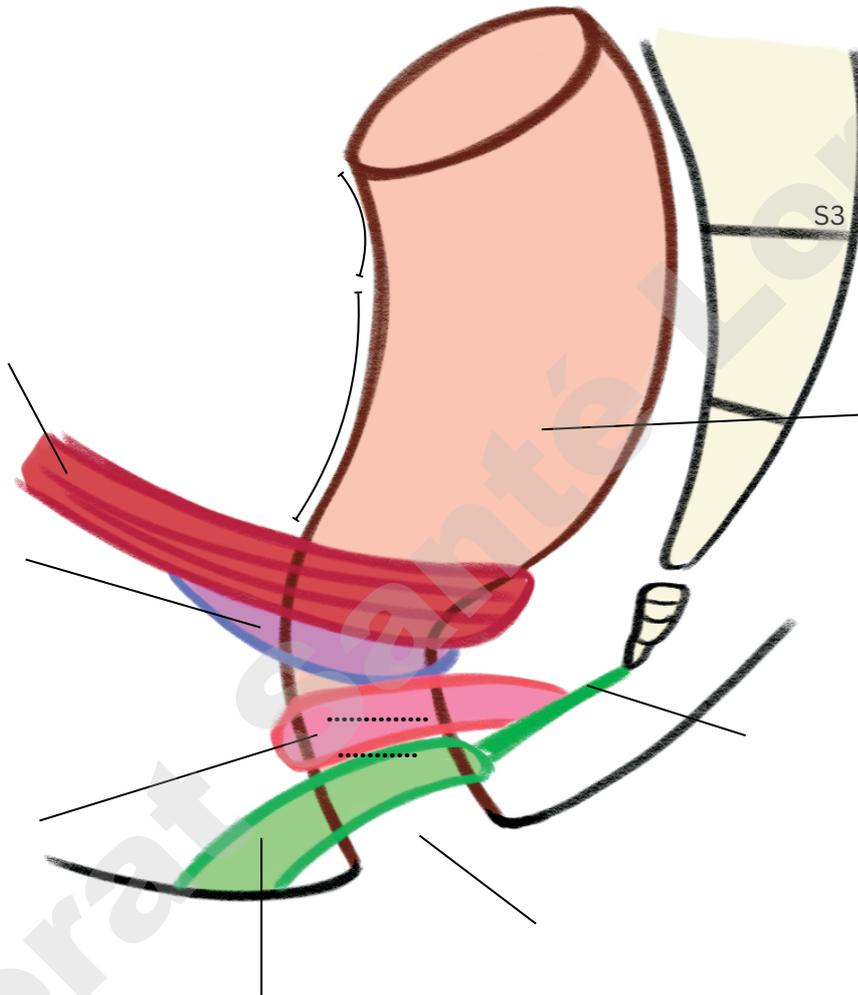

VUE ANTÉRIEURE ET MORPHOLOGIE INTERNE DU CANAL ANAL



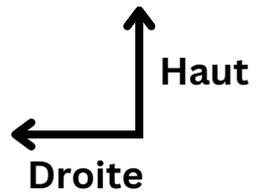

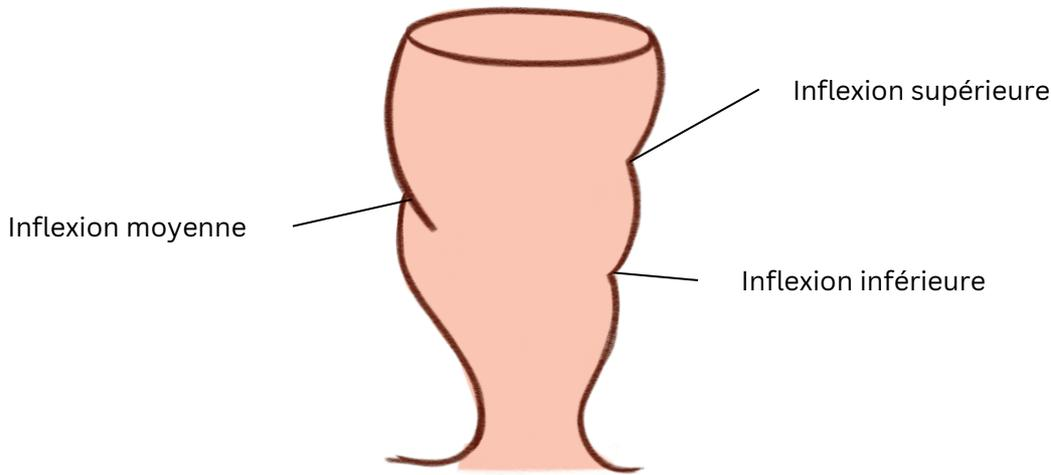

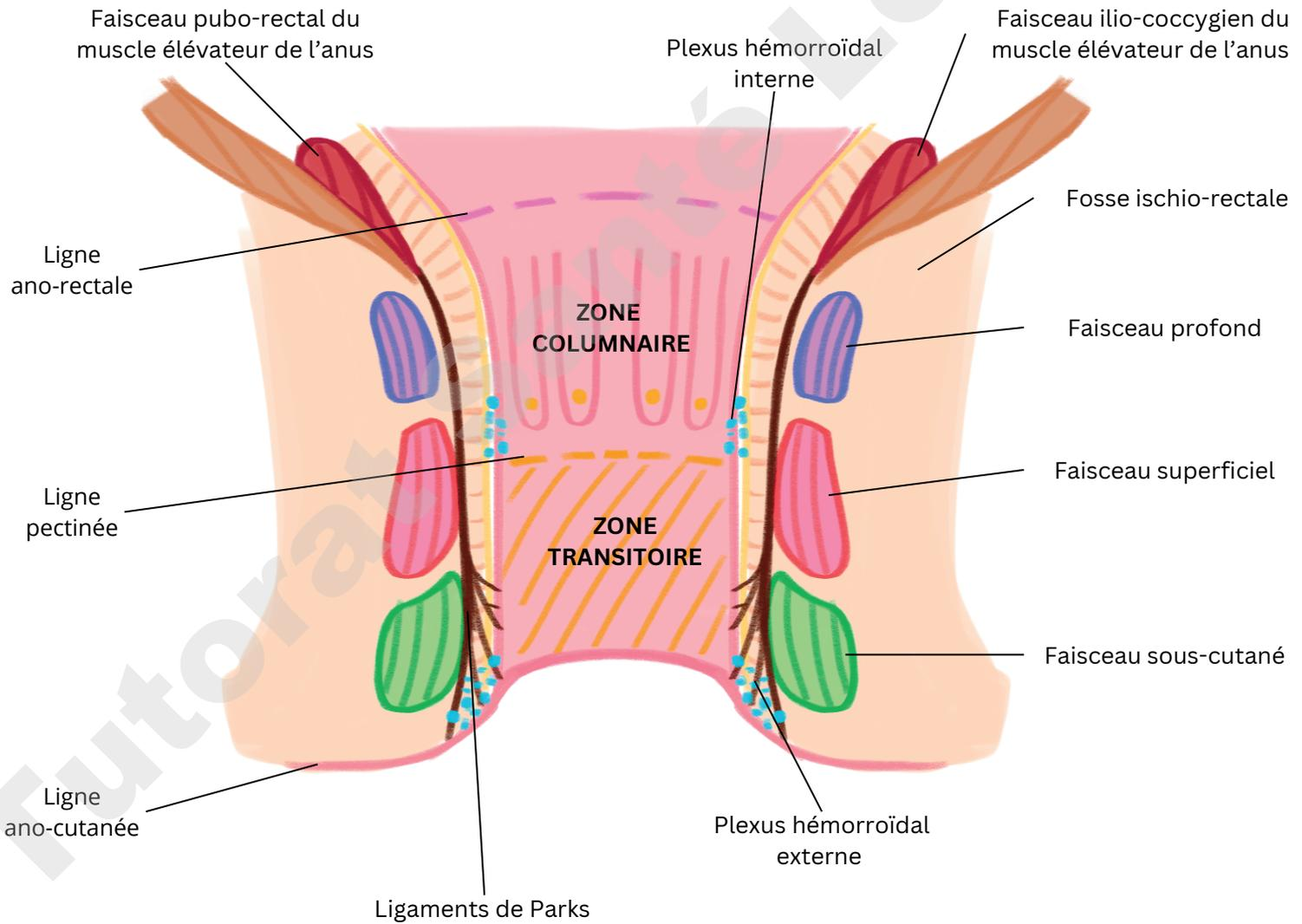

VUEET MORPHOLOGIE INTERNE DU



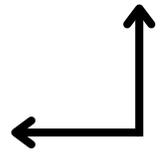

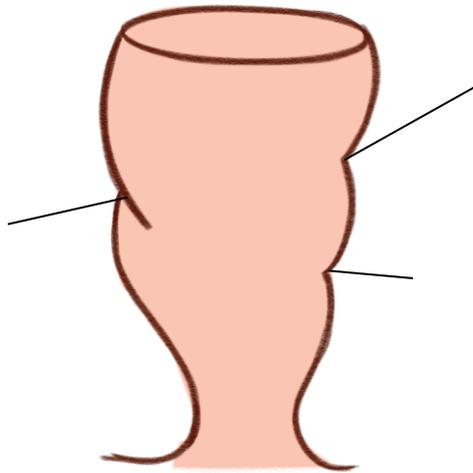

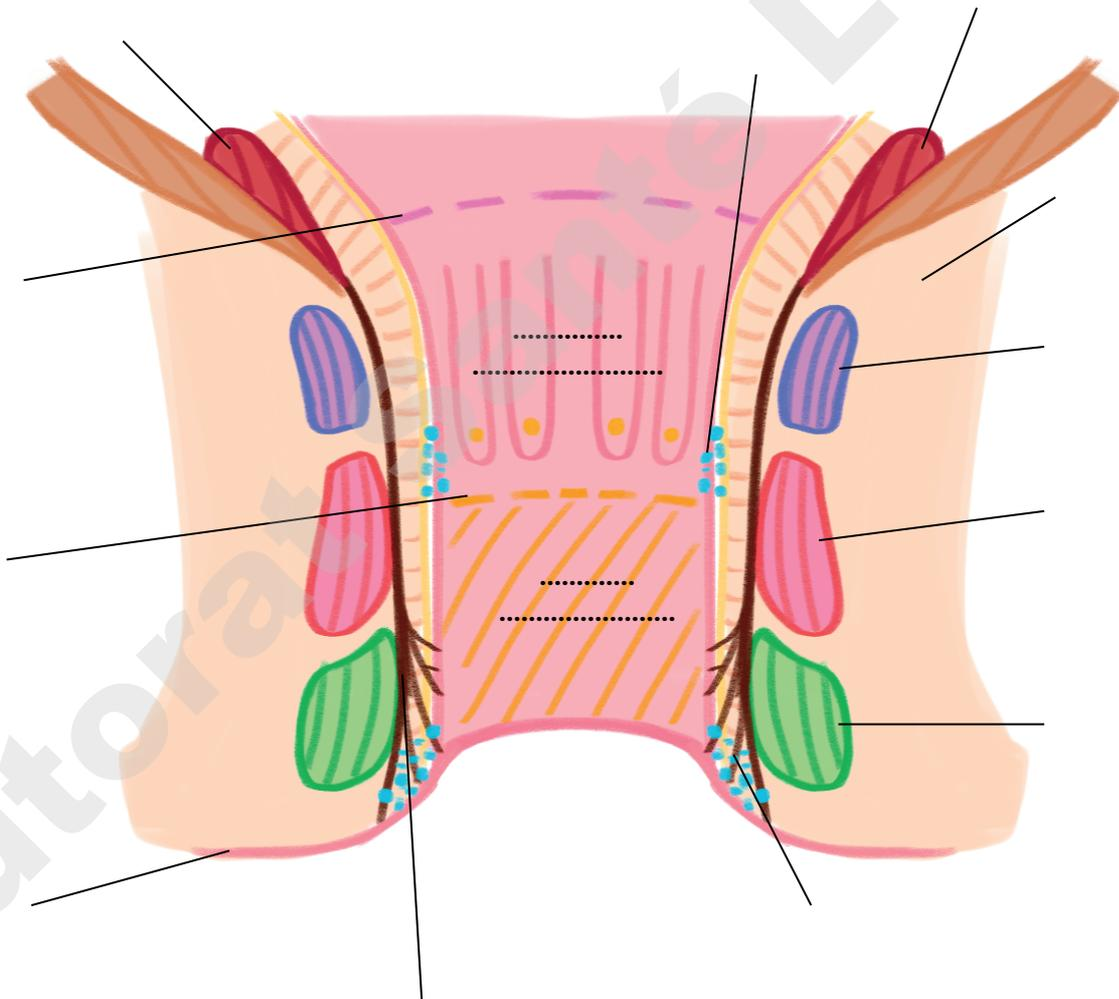

VUE FRONTALE DE LA VASCULARISATION DE L'AMPOULE RECTALE ET DU CANAL ANAL



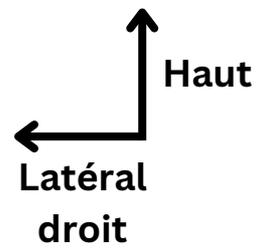

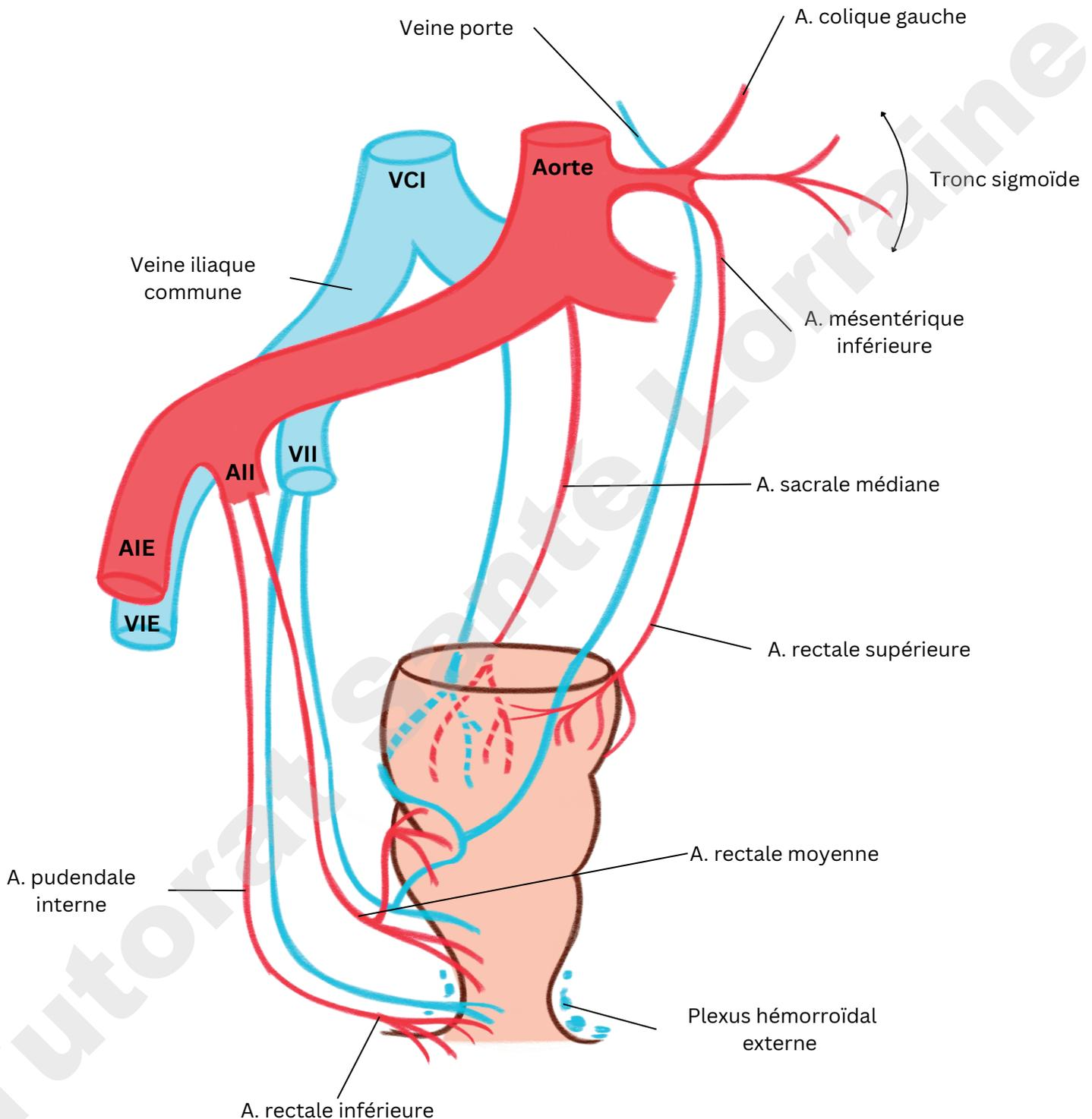

- AIE** : Artère Iliaque Externe
- AII** : Artère Iliaque Interne
- VCI** : Veine Cave Inférieure
- VII** : Veine Iliaque Interne
- VIE** : Veine Iliaque Externe



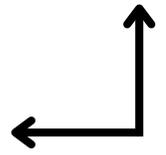

VUE DE LA VASCULARISATION DE
L'..... ET DU





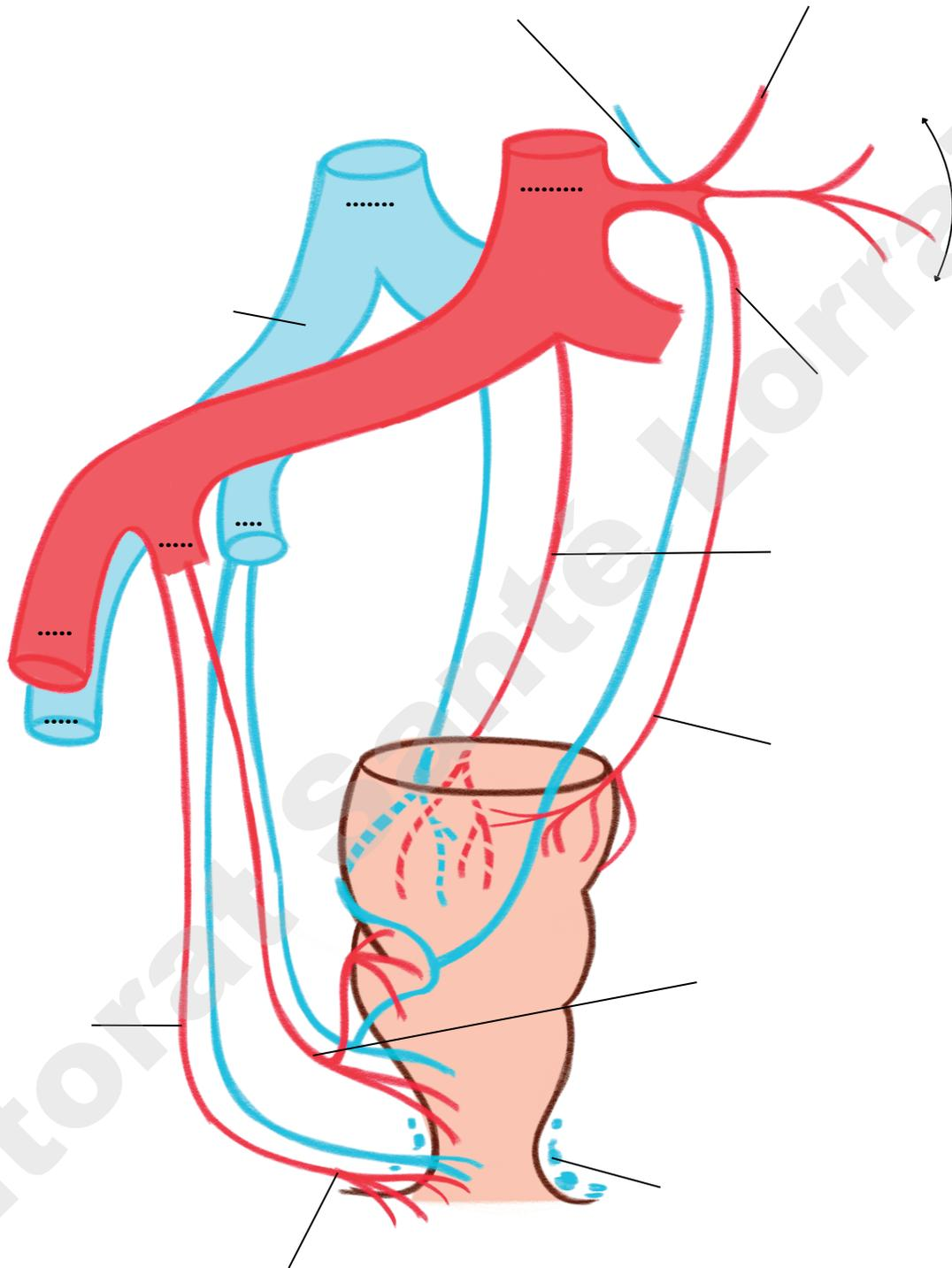

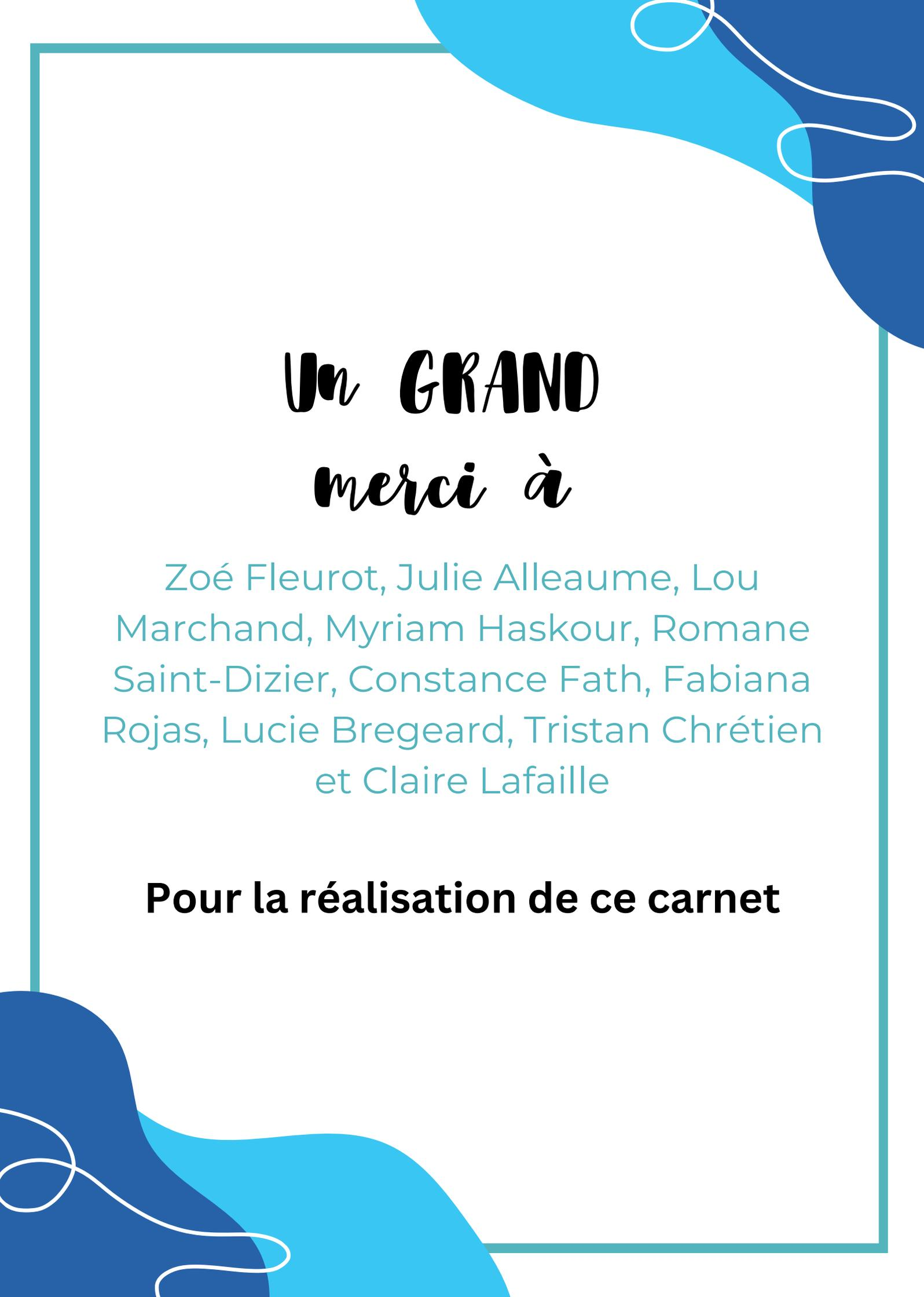

Un GRAND
merci à

Zoé Fleurot, Julie Alleaume, Lou Marchand, Myriam Haskour, Romane Saint-Dizier, Constance Fath, Fabiana Rojas, Lucie Bregeard, Tristan Chrétien et Claire Lafaille

Pour la réalisation de ce carnet